



Zytologiefortbildung

Fall 1

Klinik: Pat. 39 Jahre, LP 4 Wochen

Aktuell: /

Vorbefunde: HPV pos. 16 vor 12 Monate



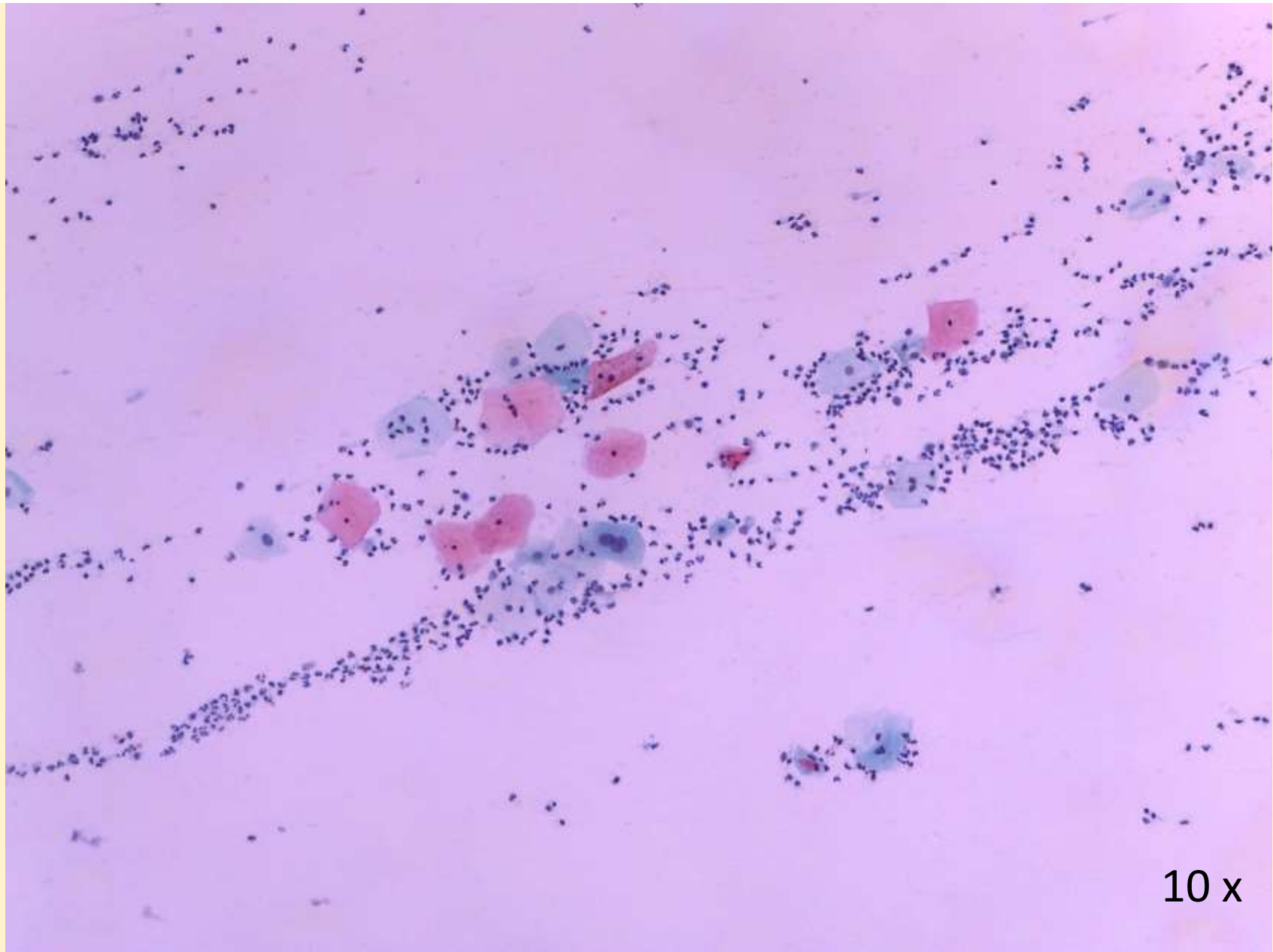

10 x



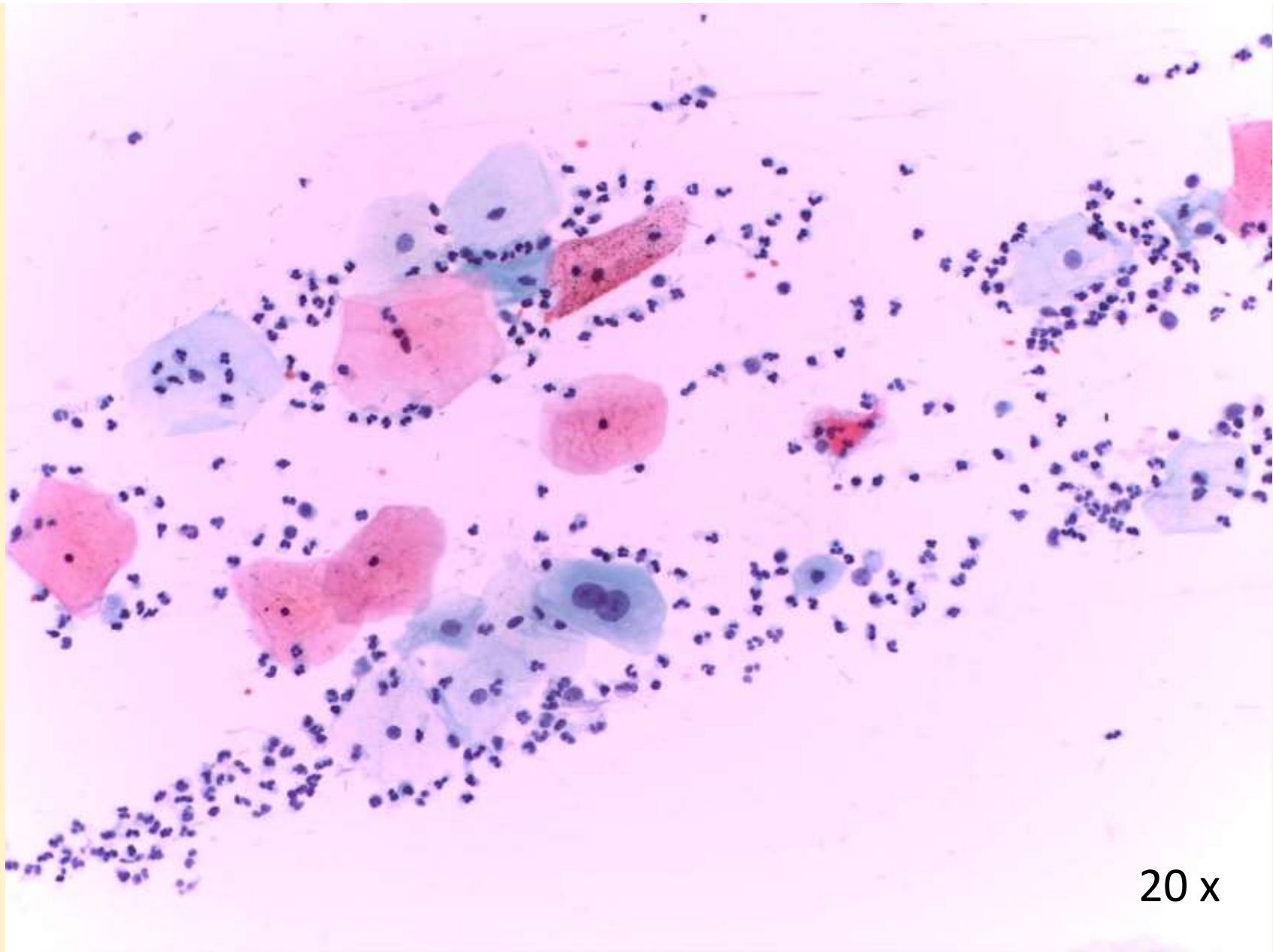

20 x



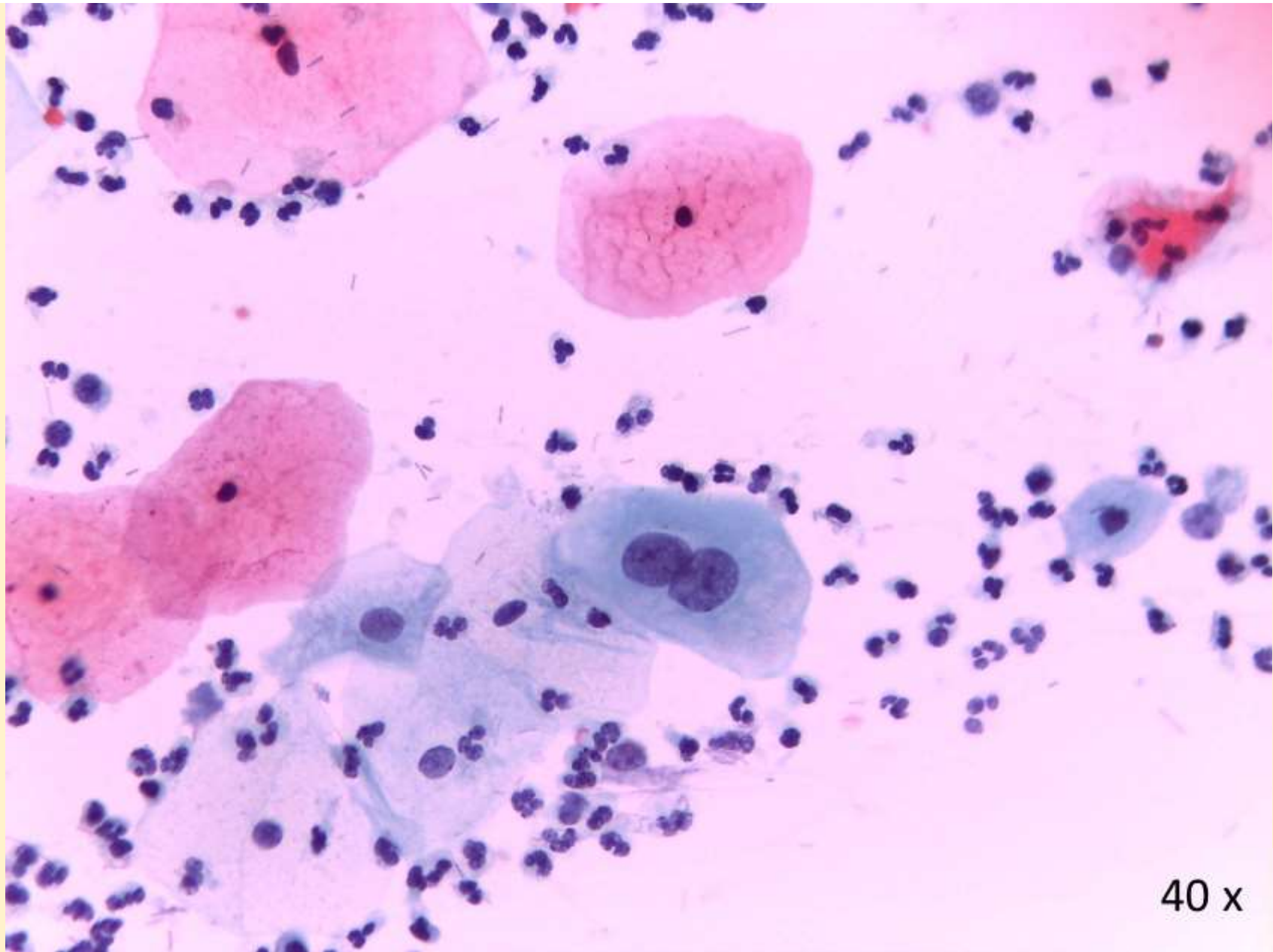

40 x



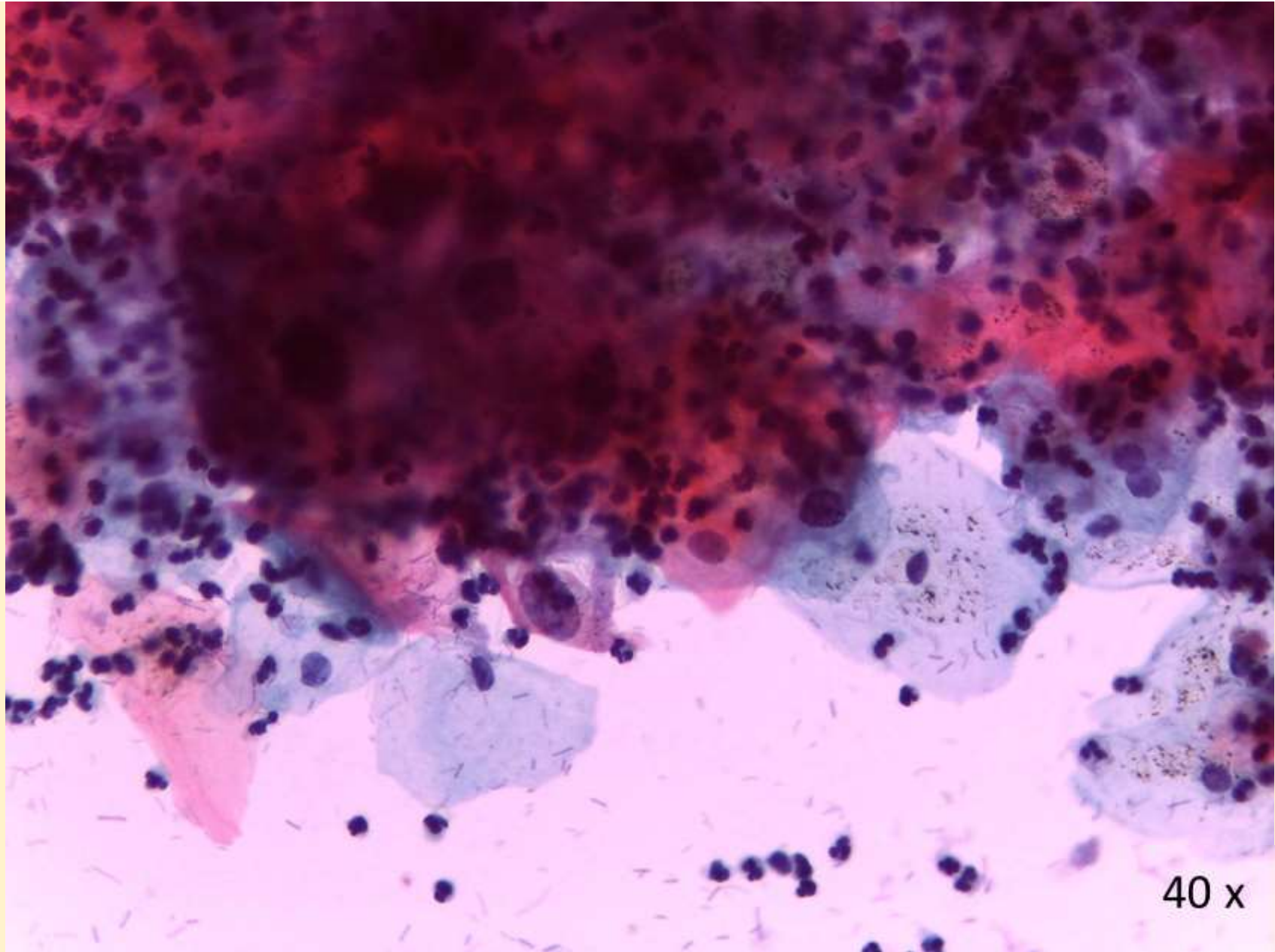

40 x



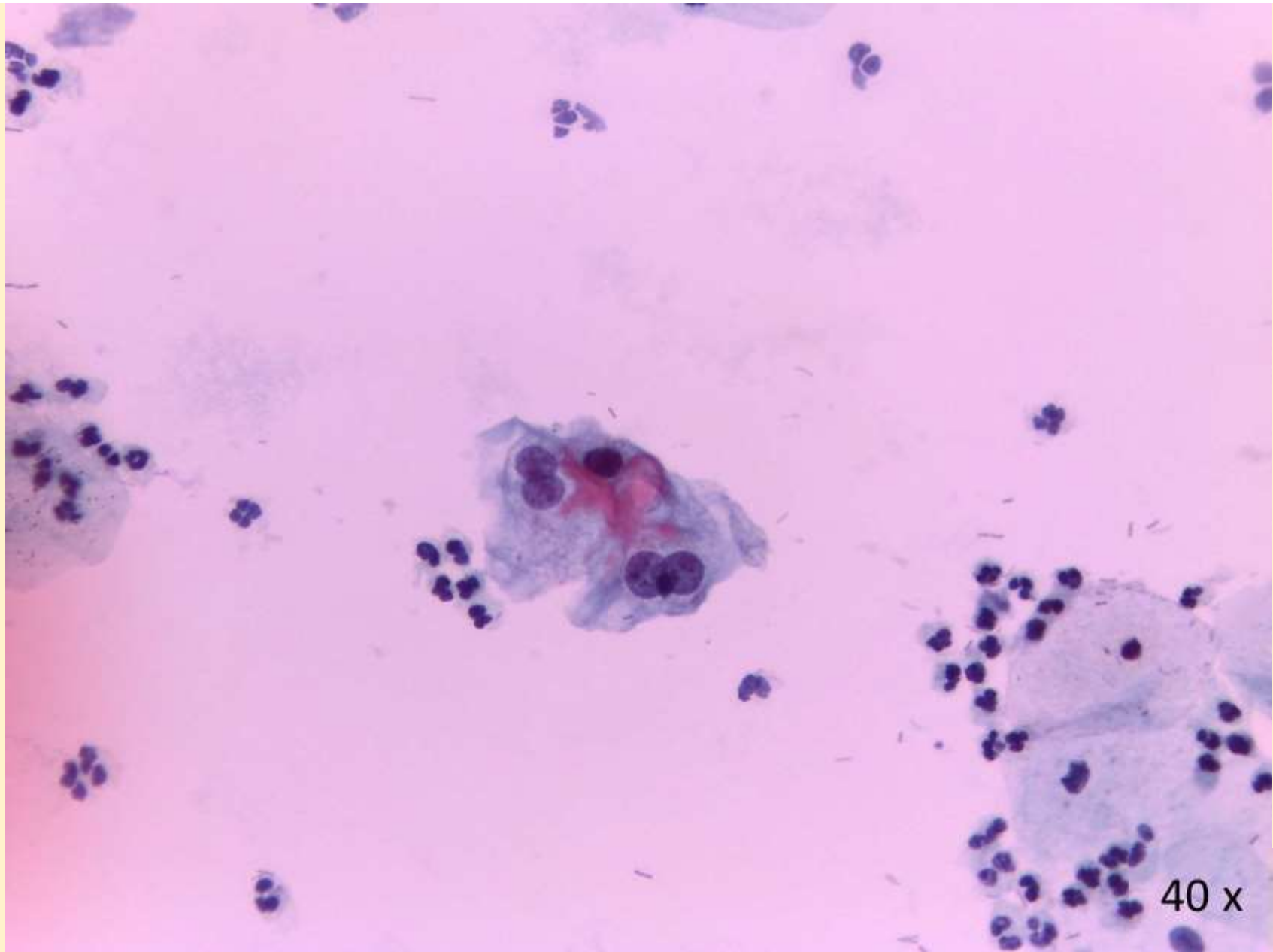

40 x



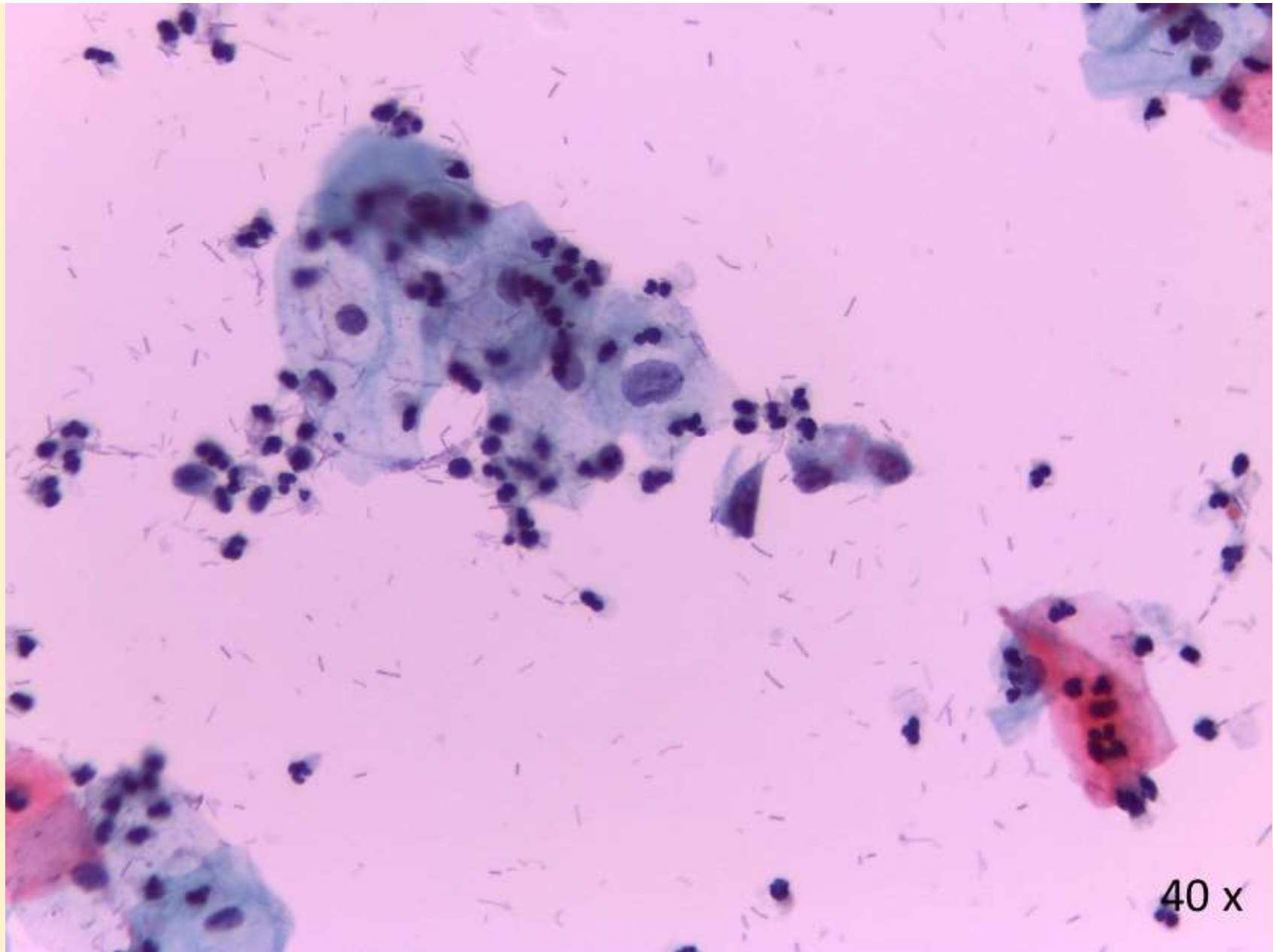

40 x



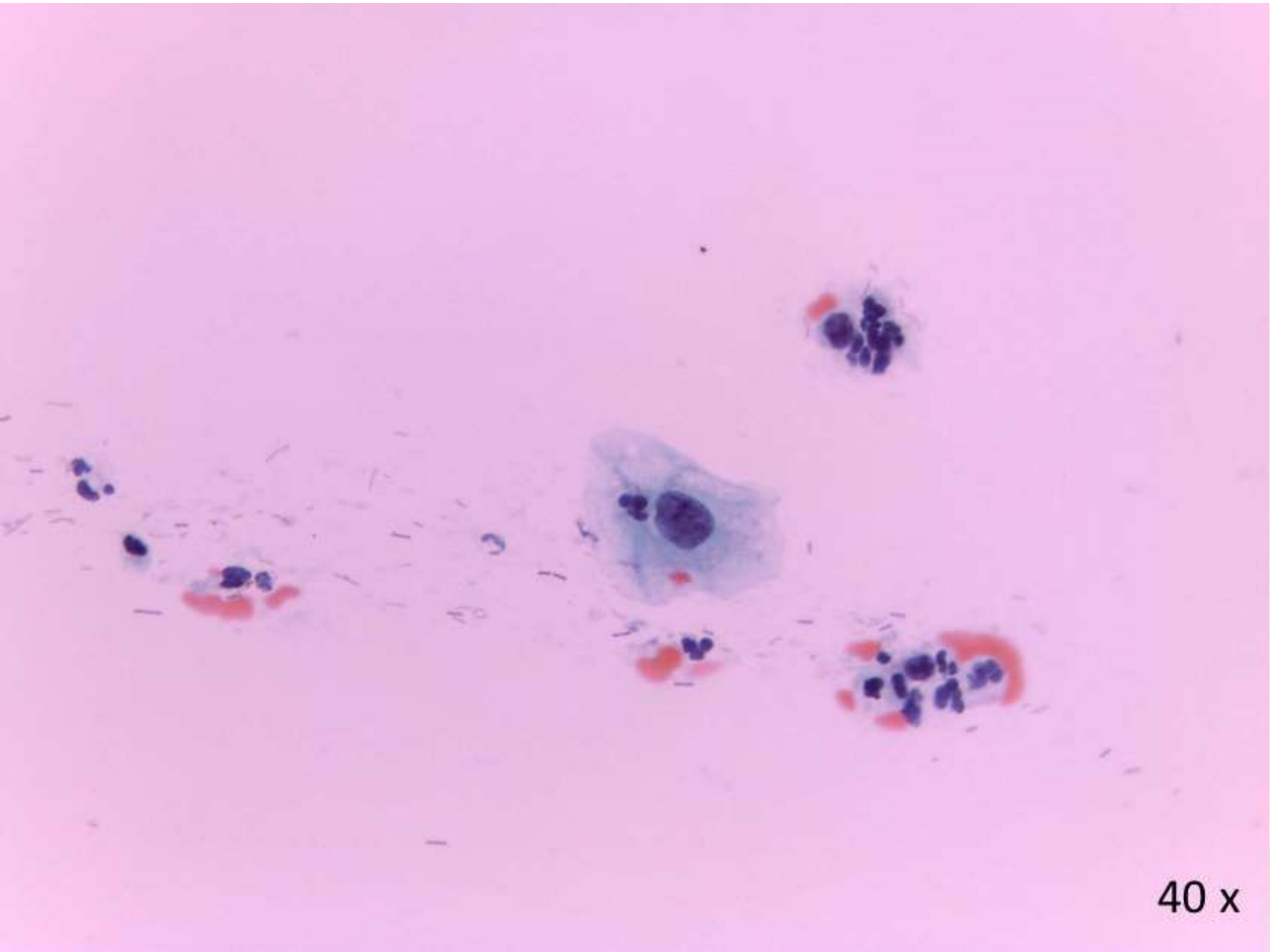

40 x

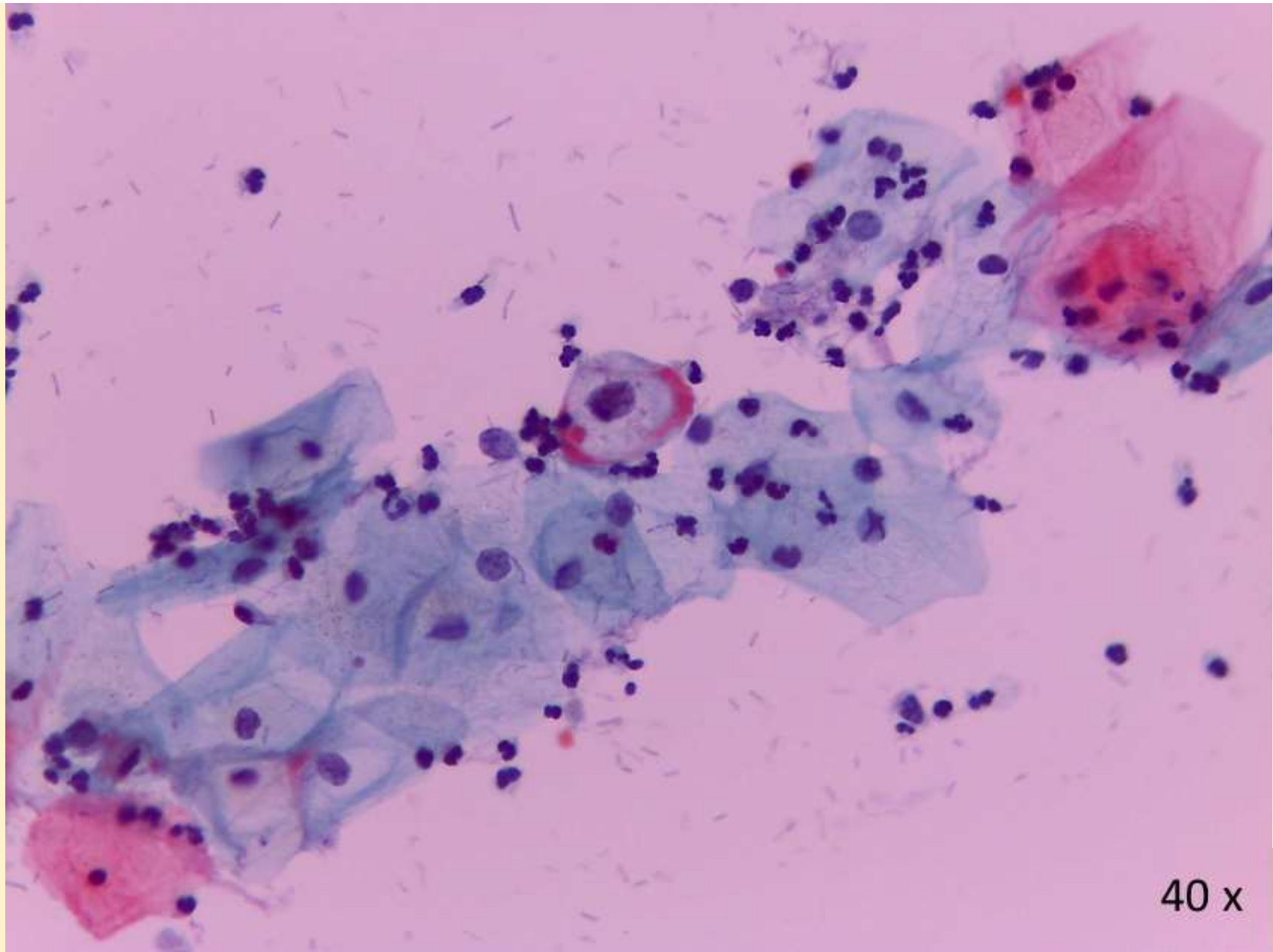

40 x



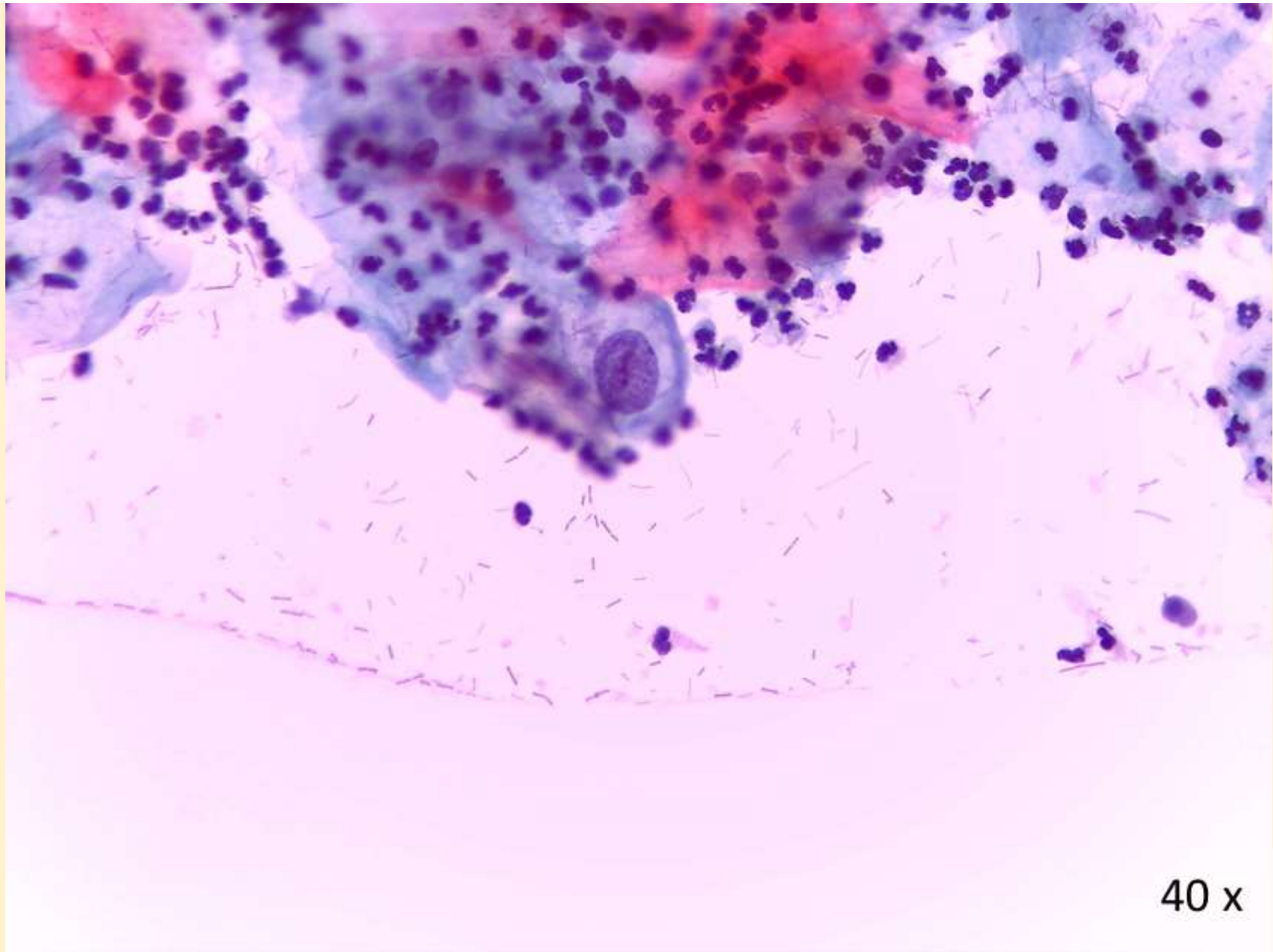

40 x





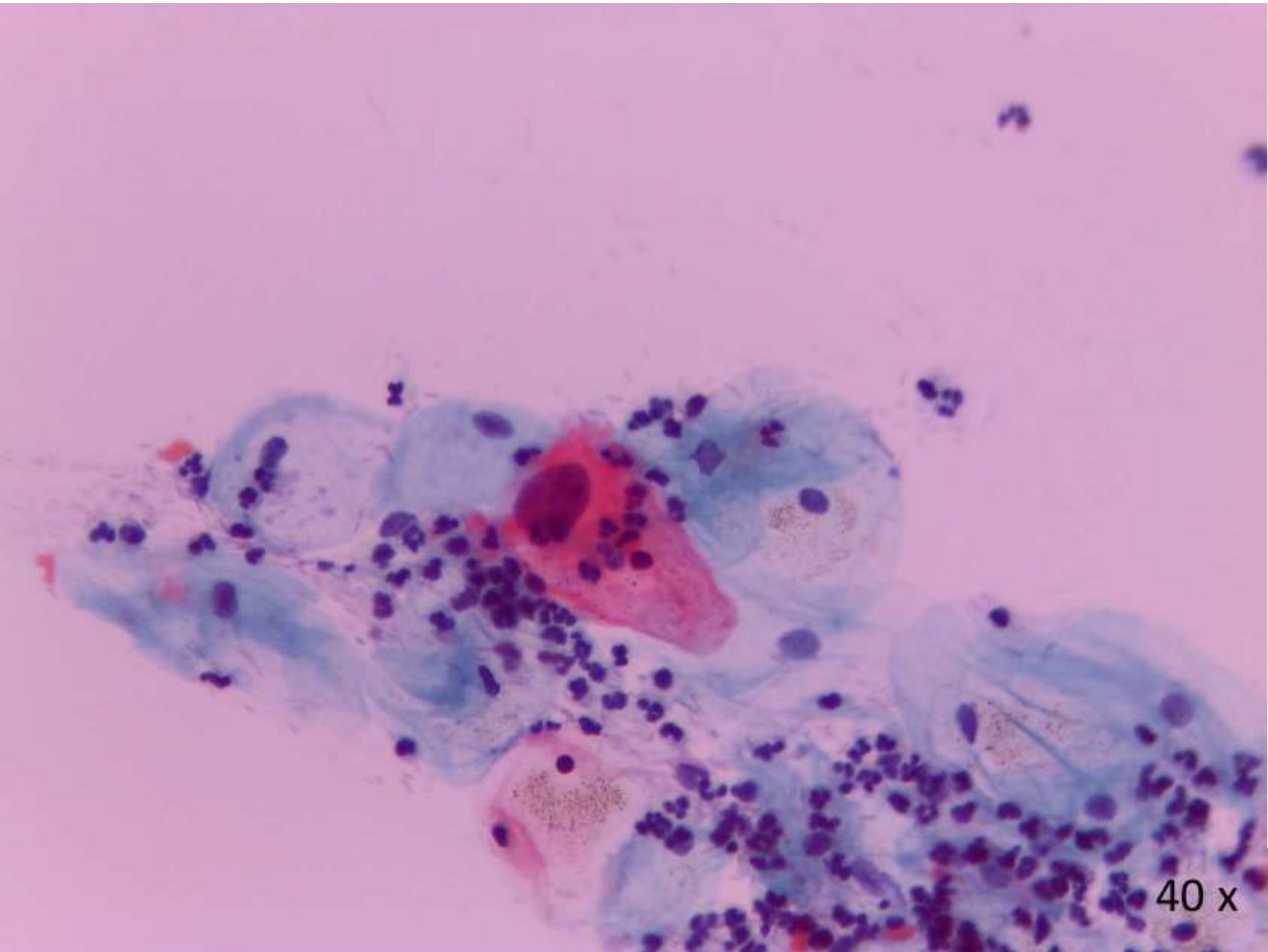

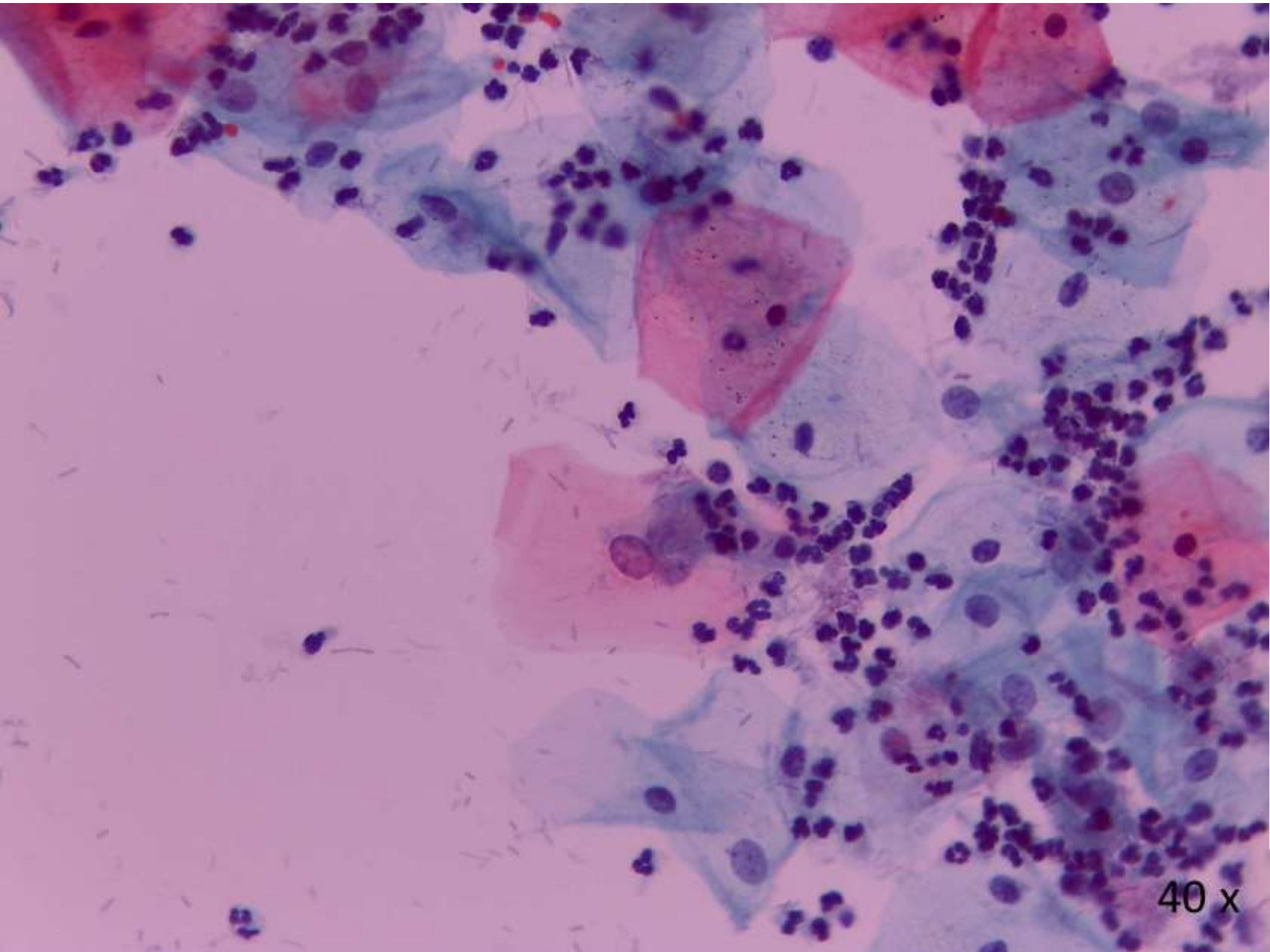

40 x

Fall 2

Klinik: Pat. 80 Jahre

Aktuell : /

Vorbefunde: /



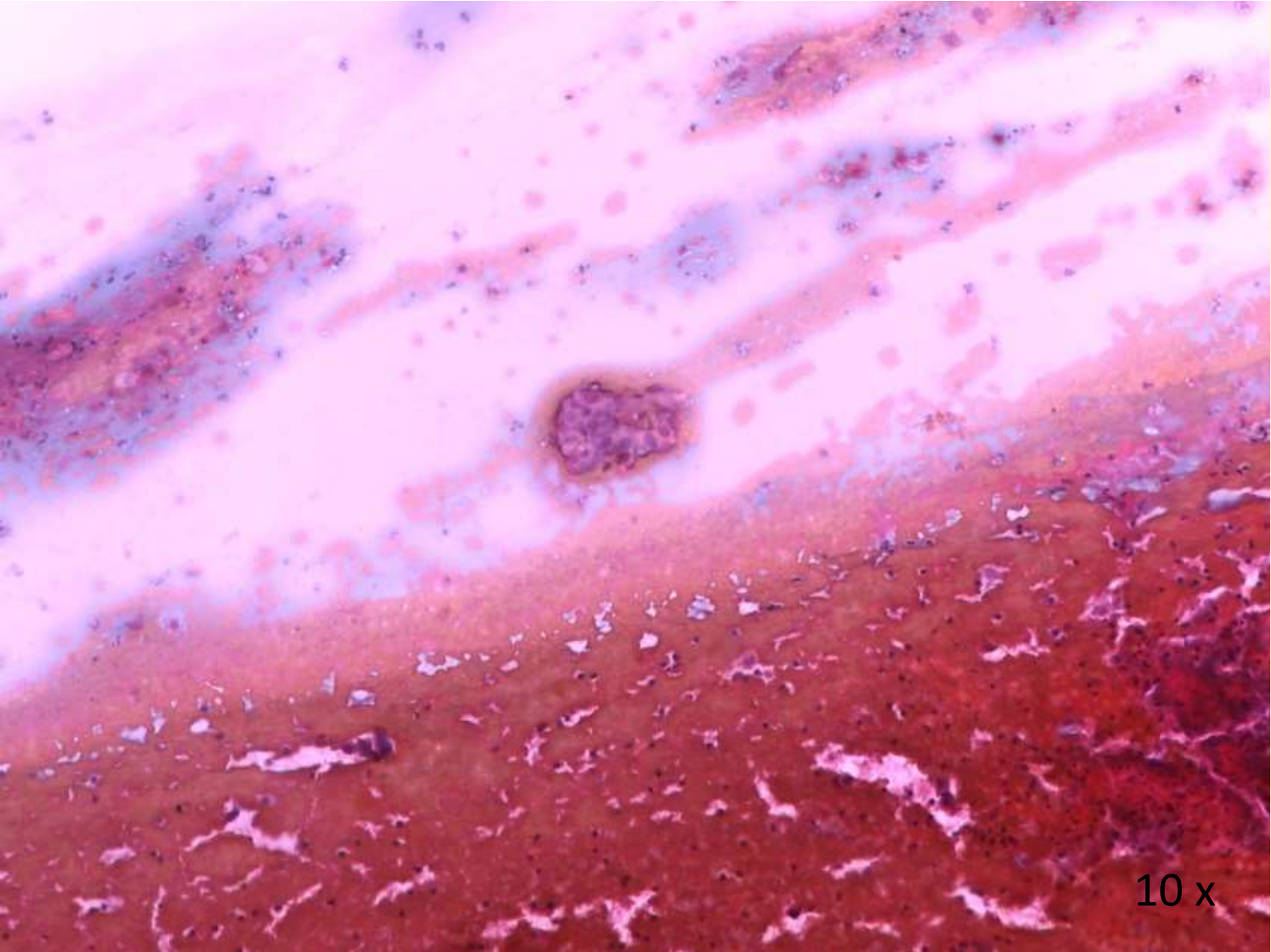

10 x



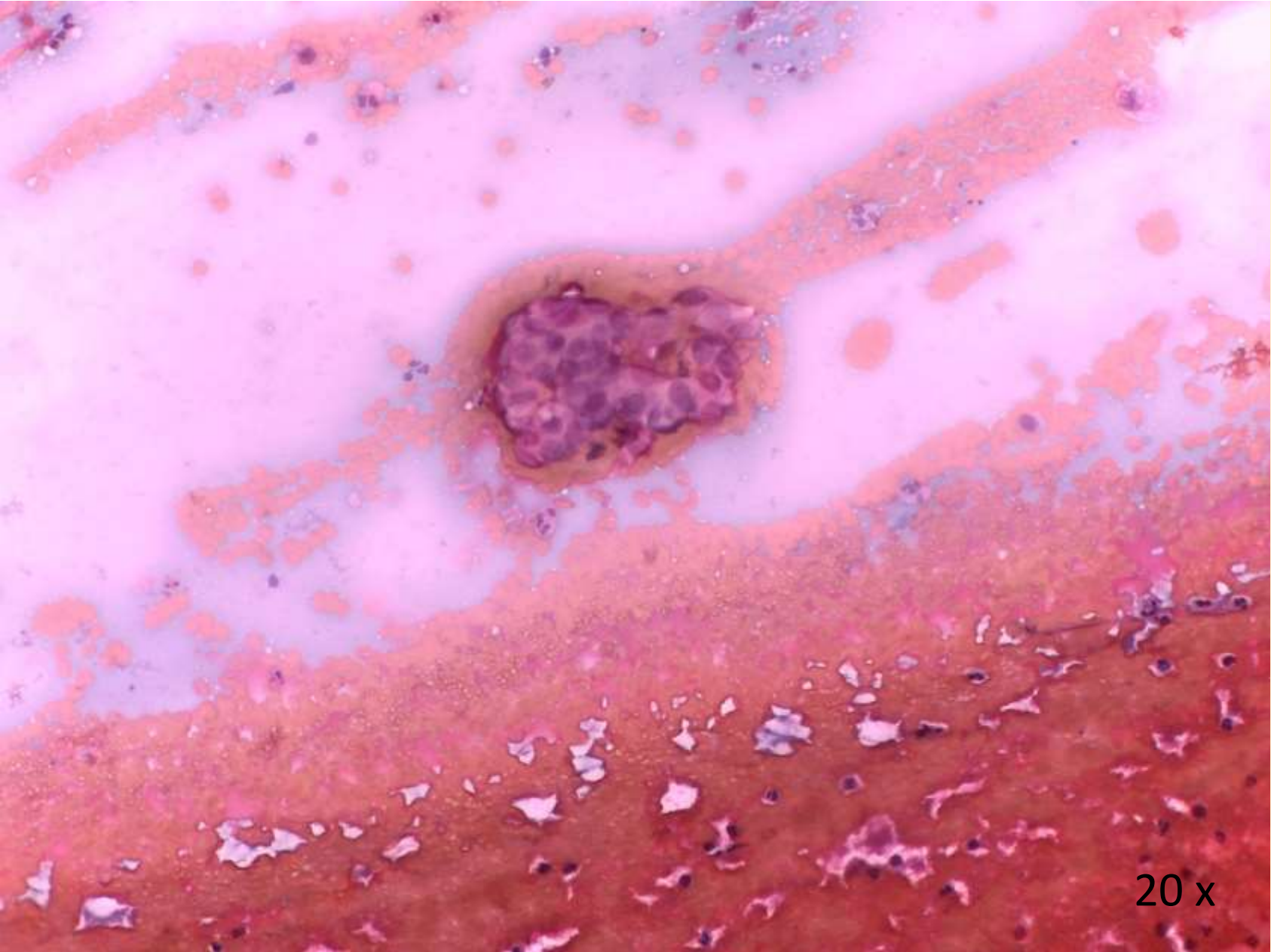

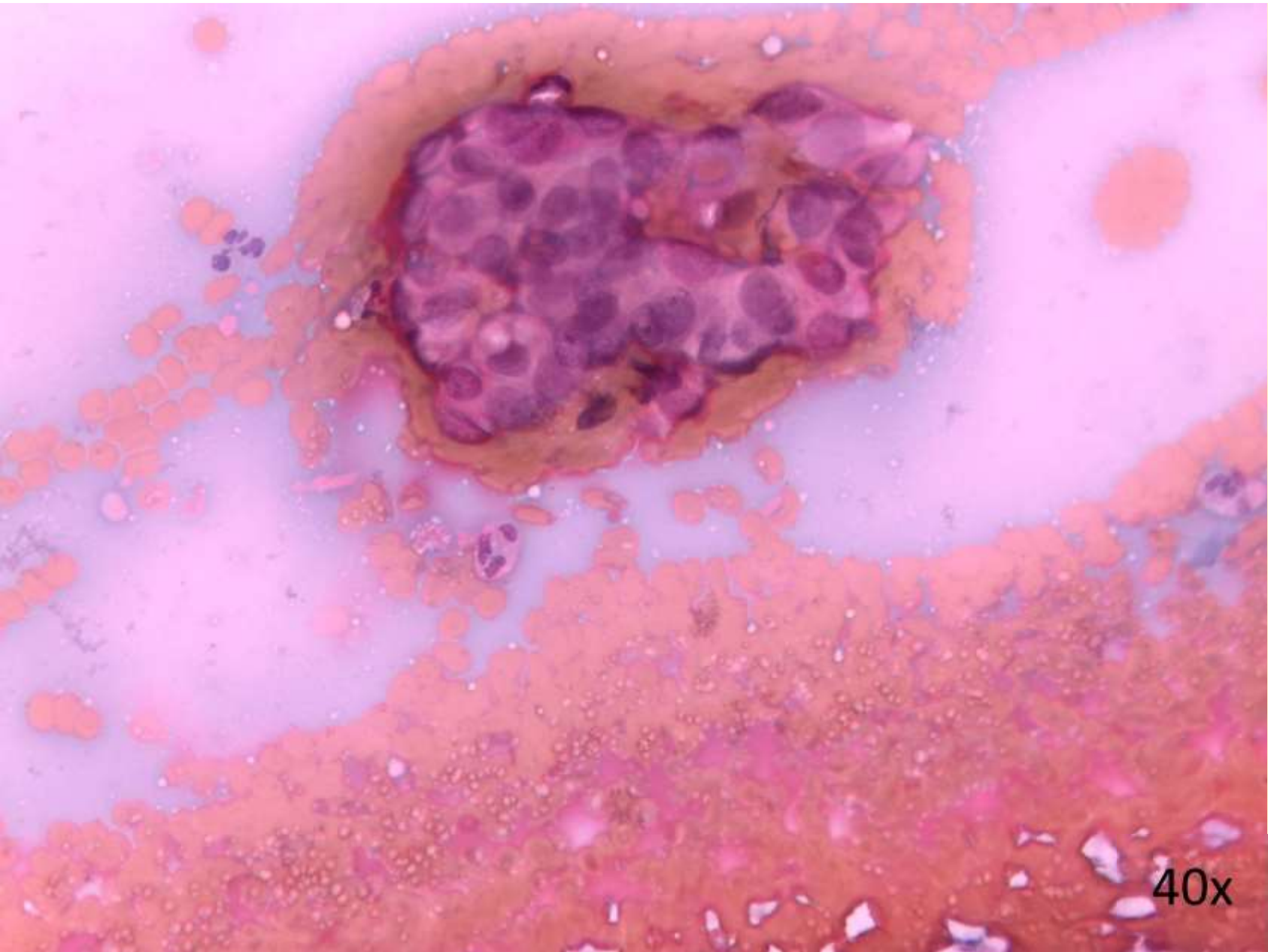

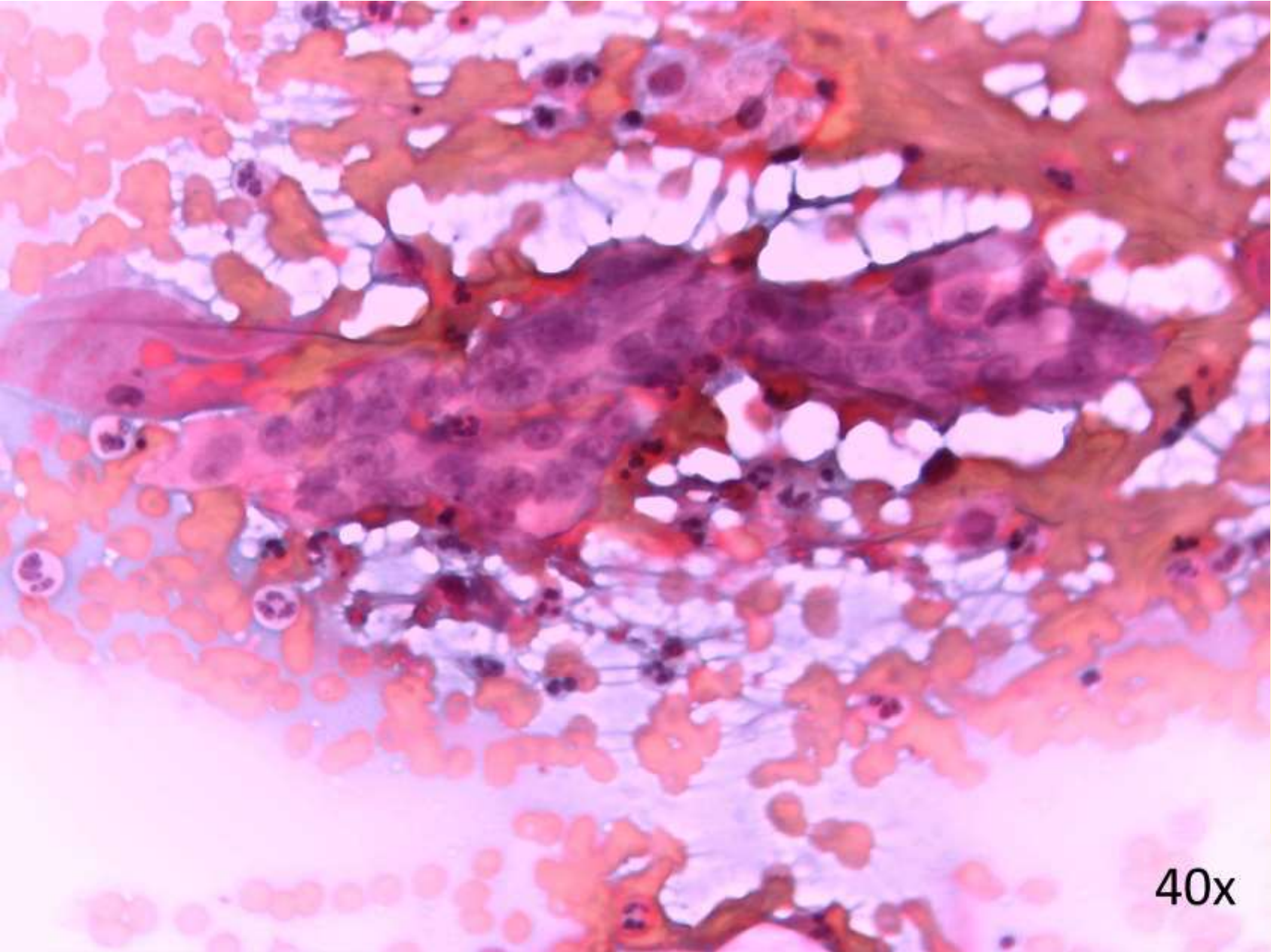

40x



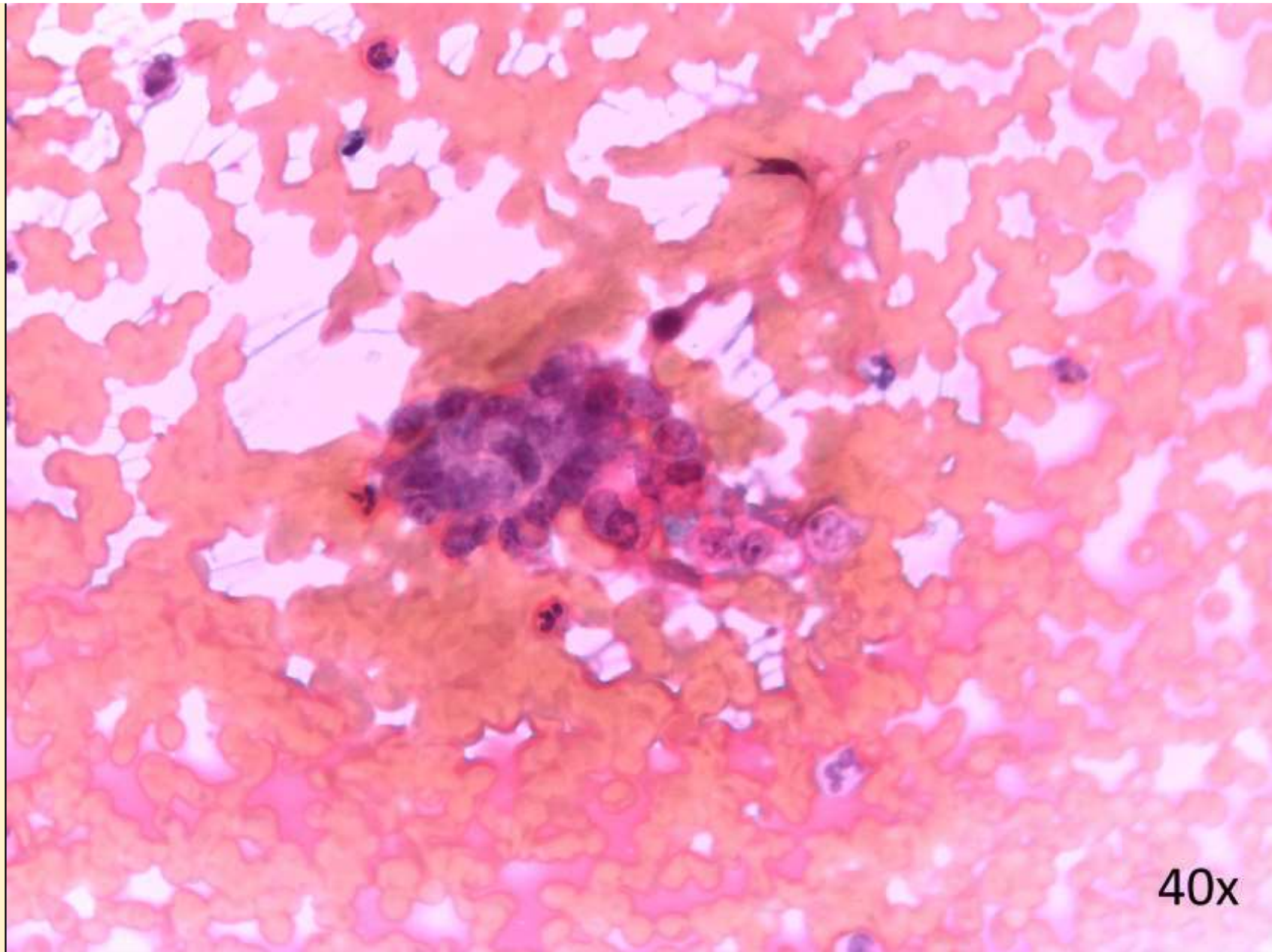

40x



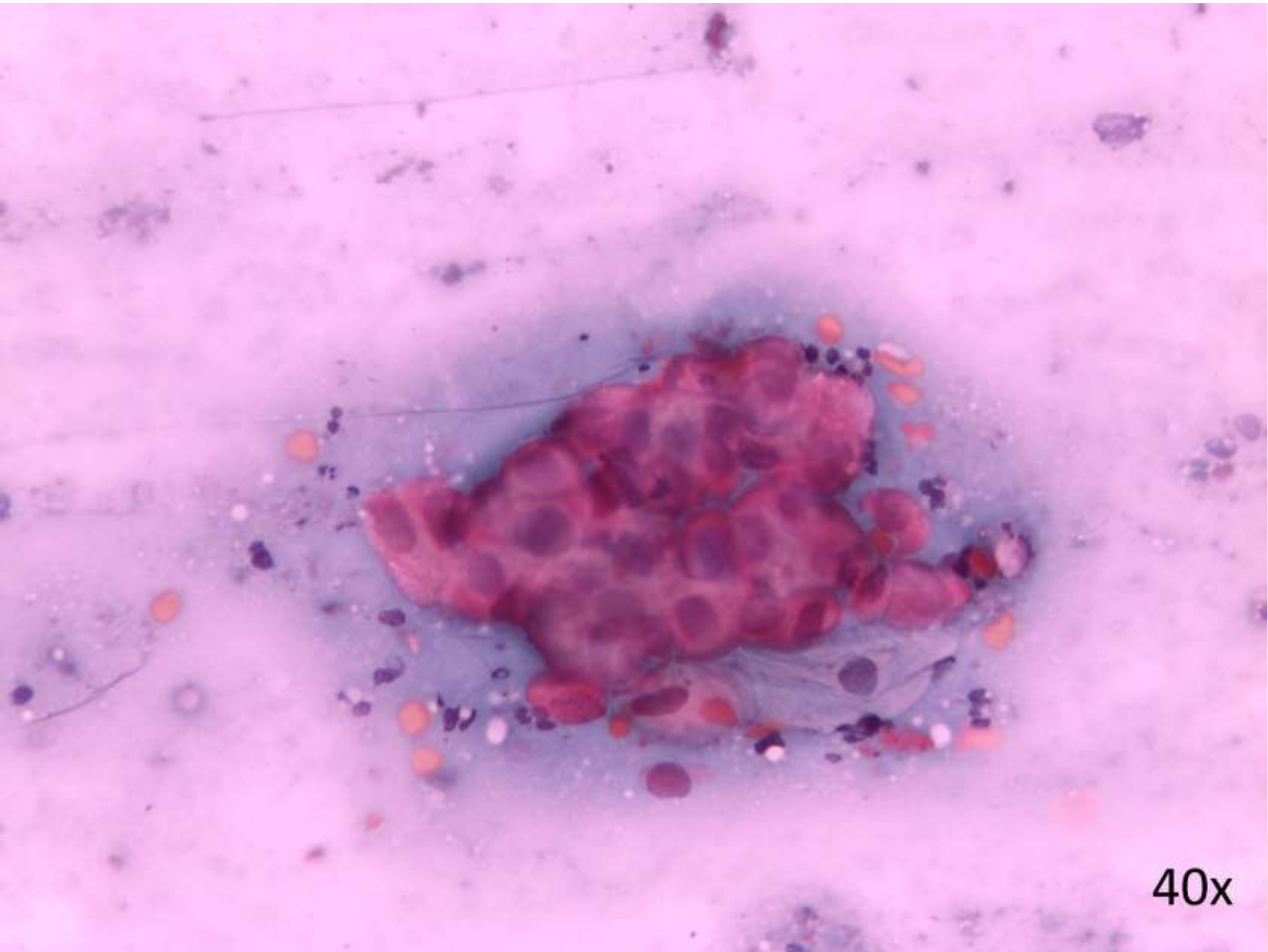

40x

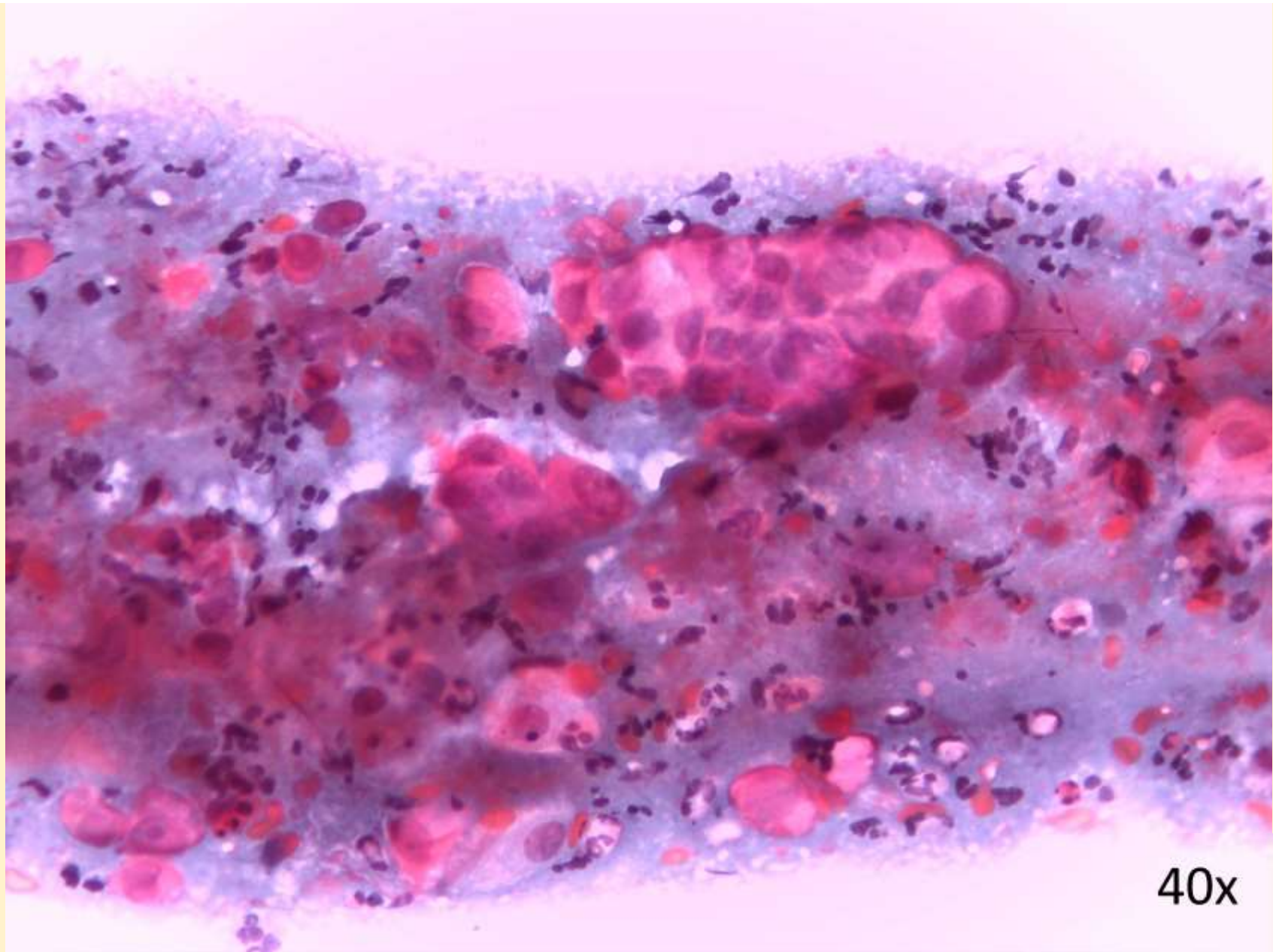

40x

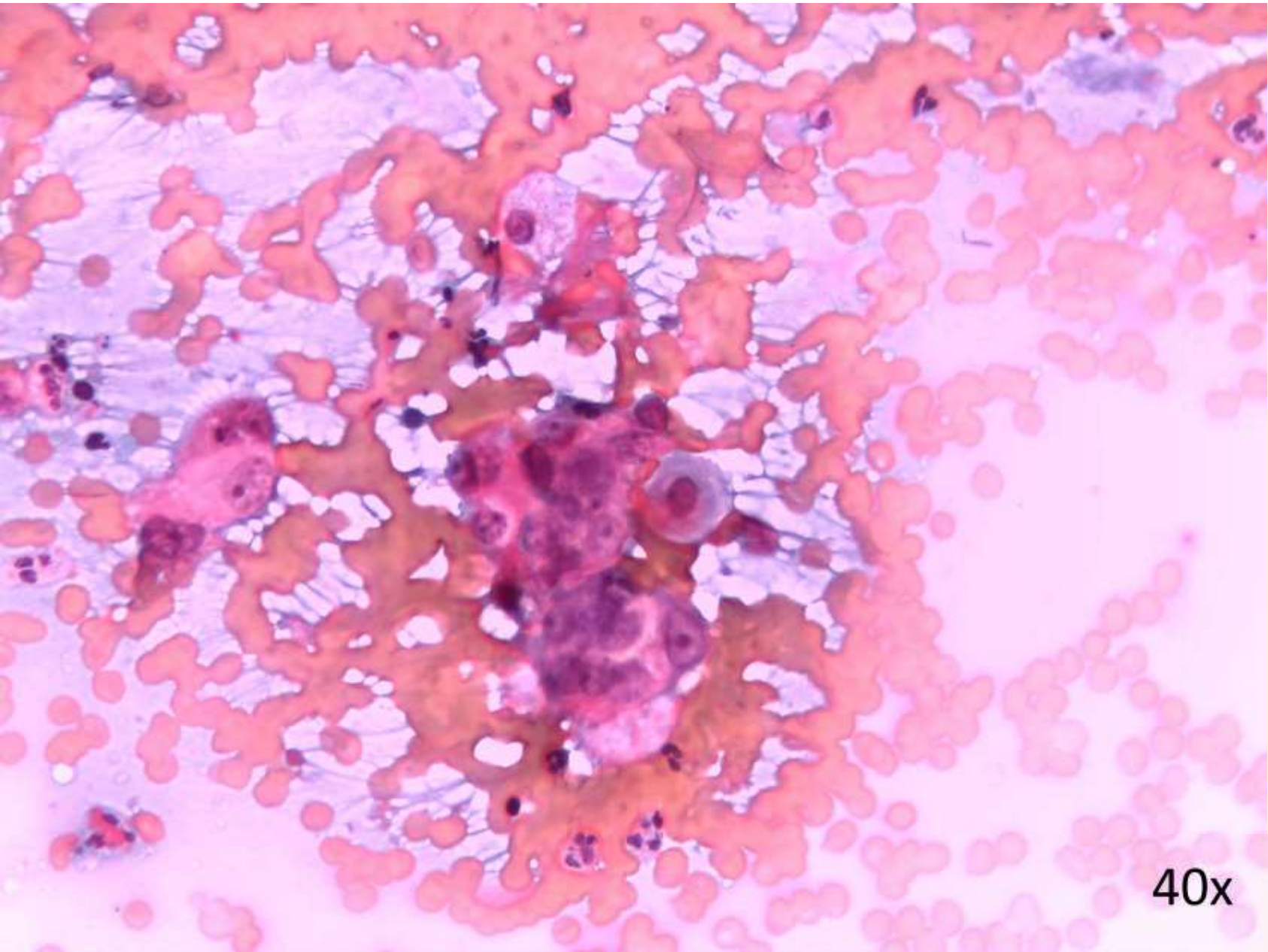

40x





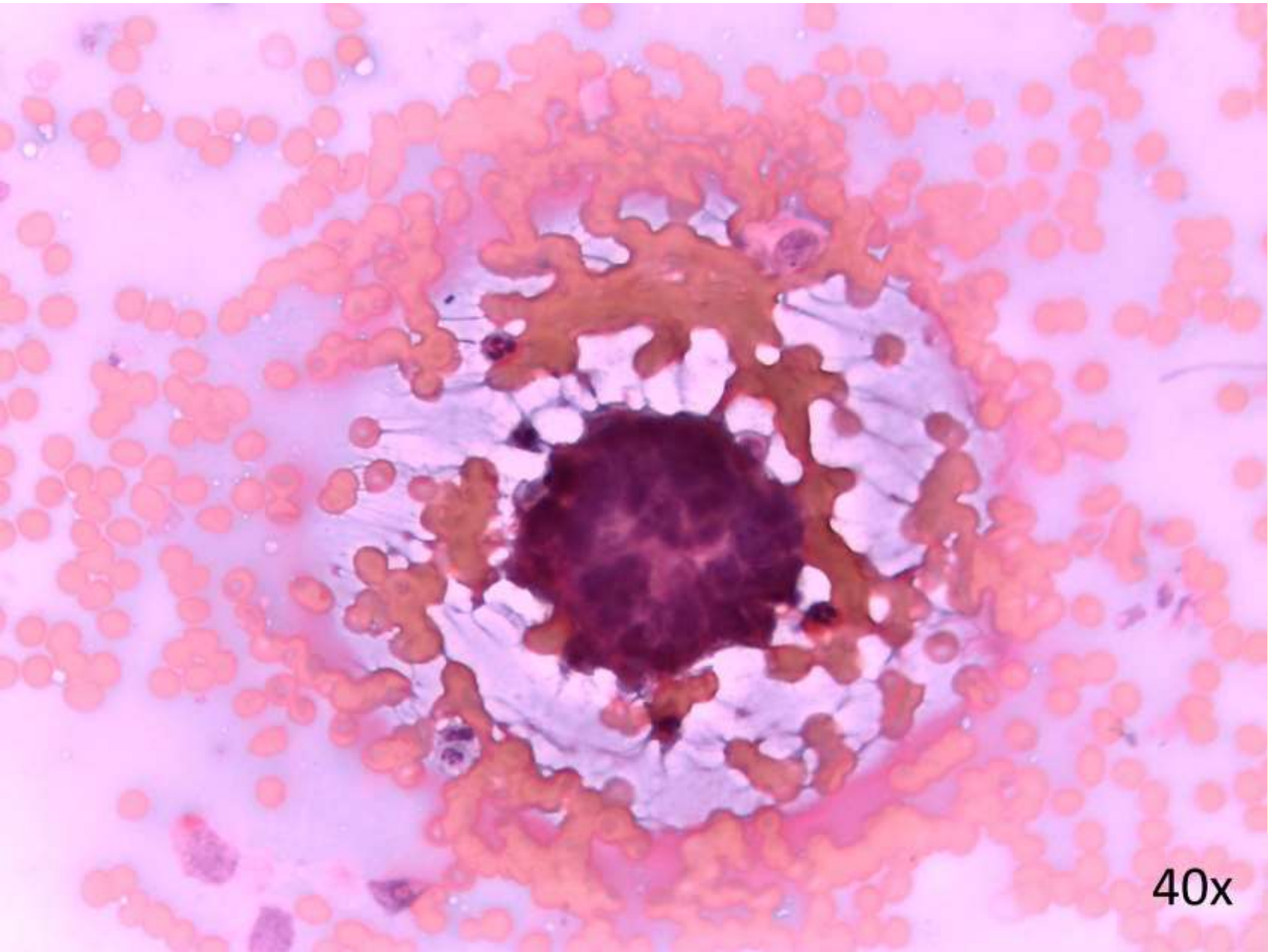

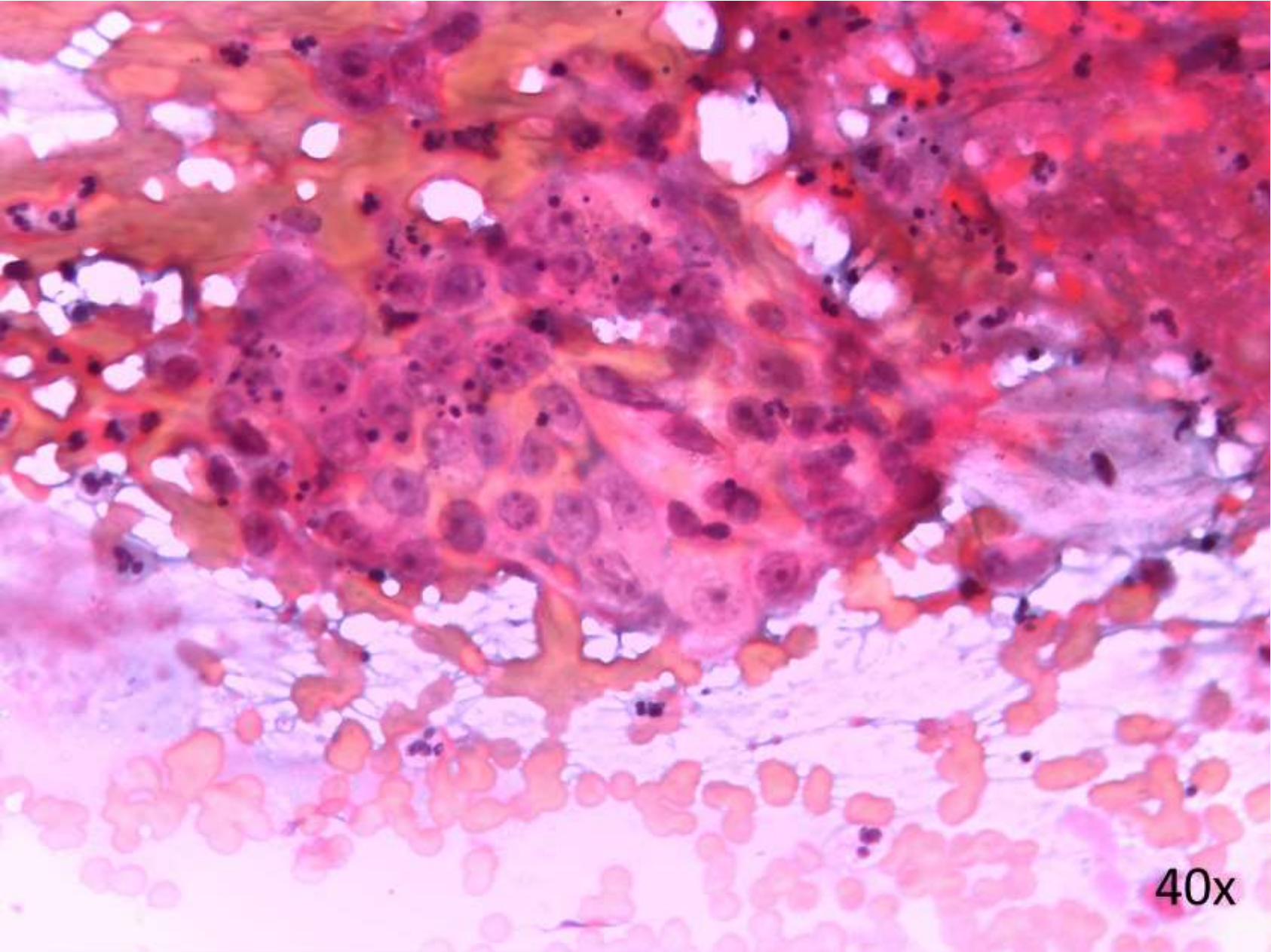

40x



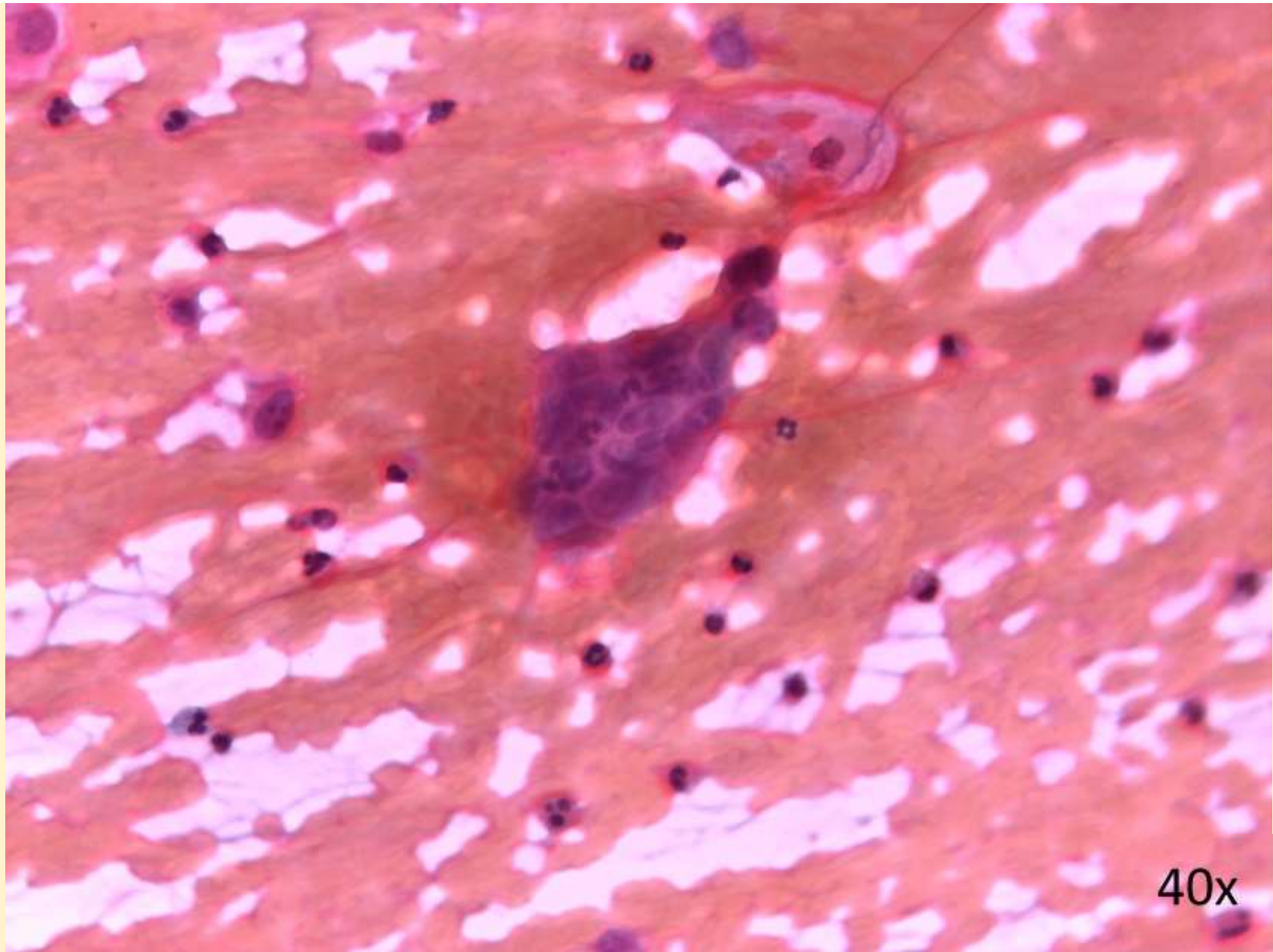

40x

Fall 3

Klinik: Pat. 42 Jahre

Aktuell: /

Vorbefunde: /



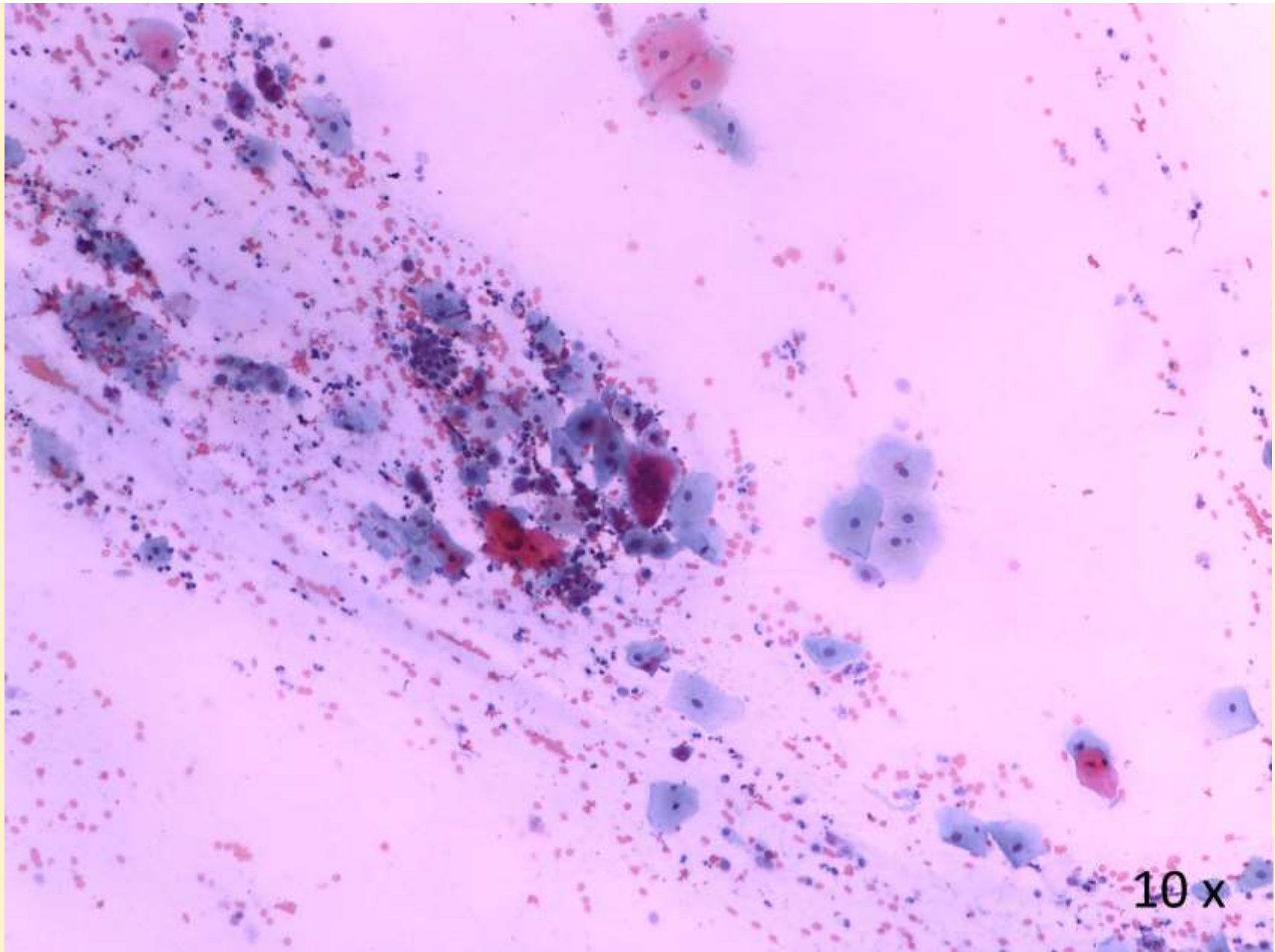

10 x



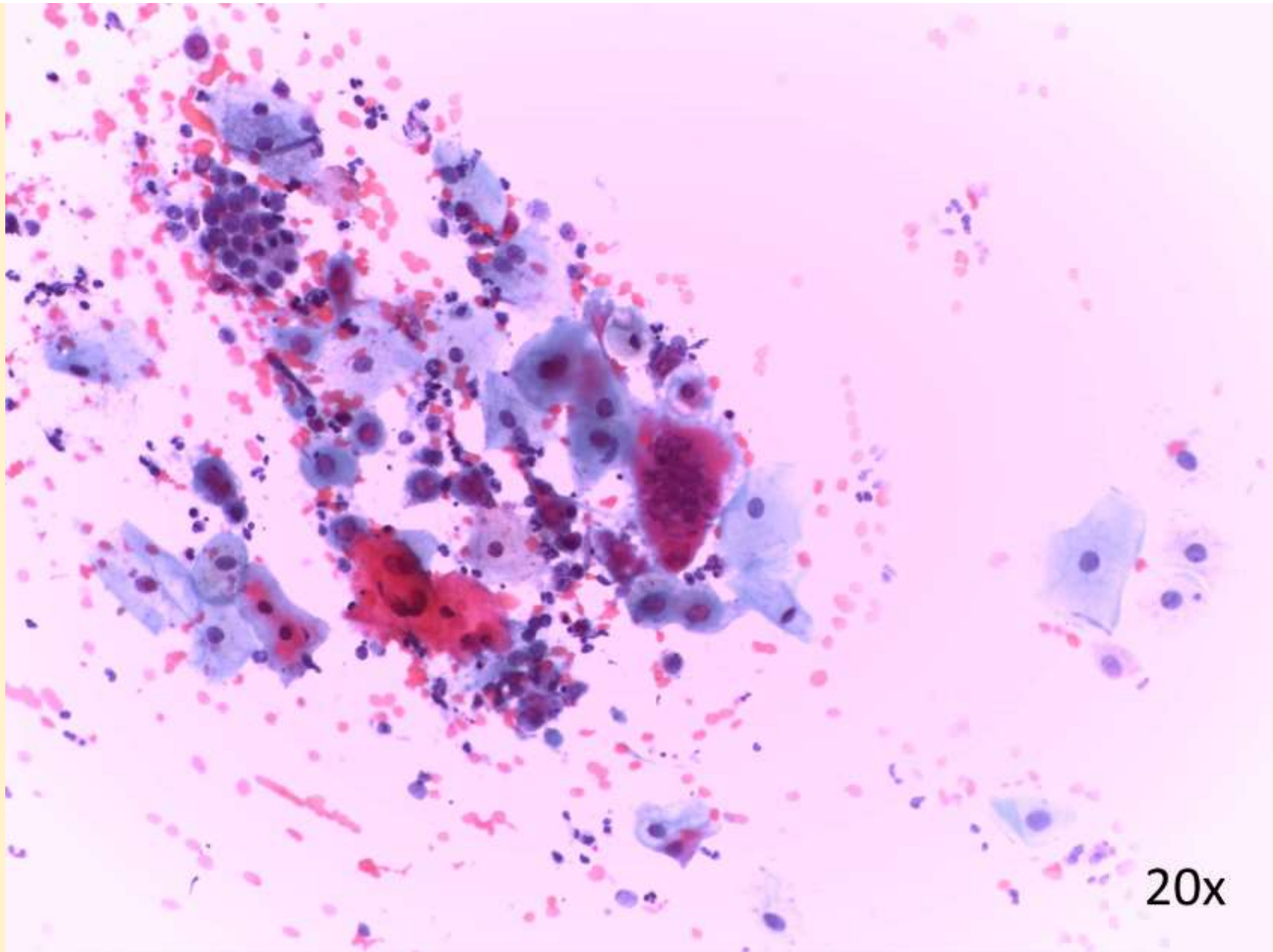

20x



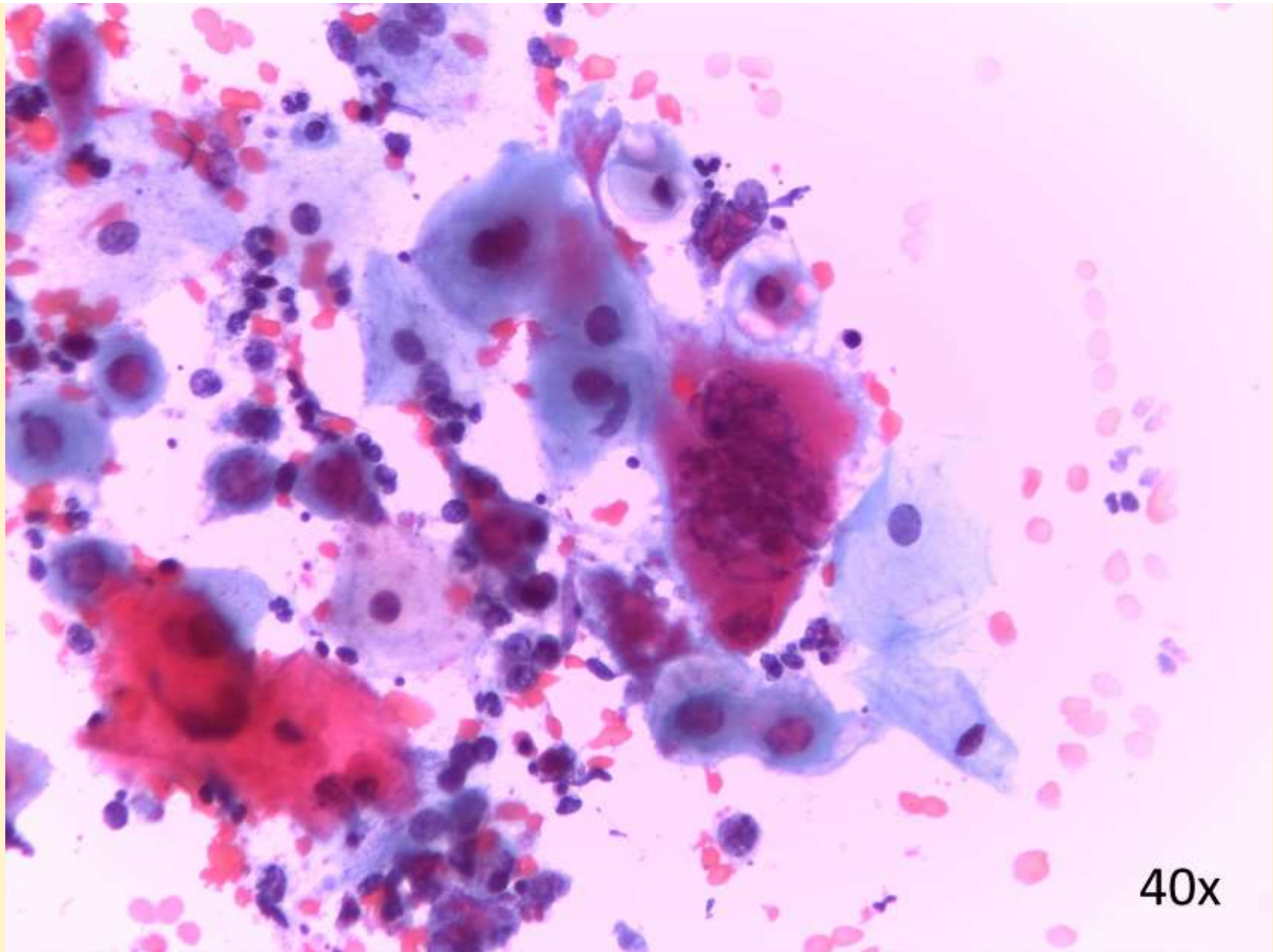

40x



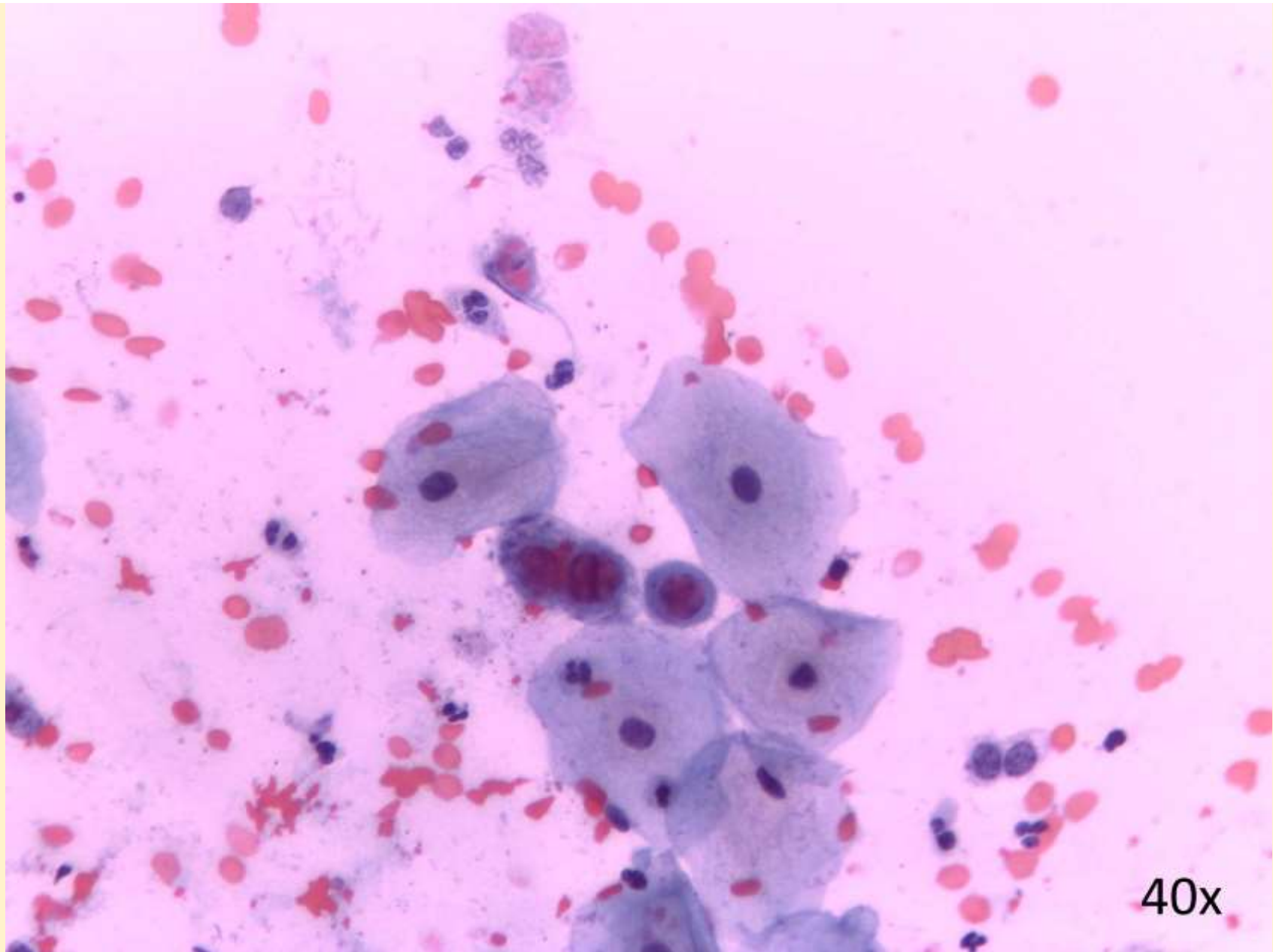

40x



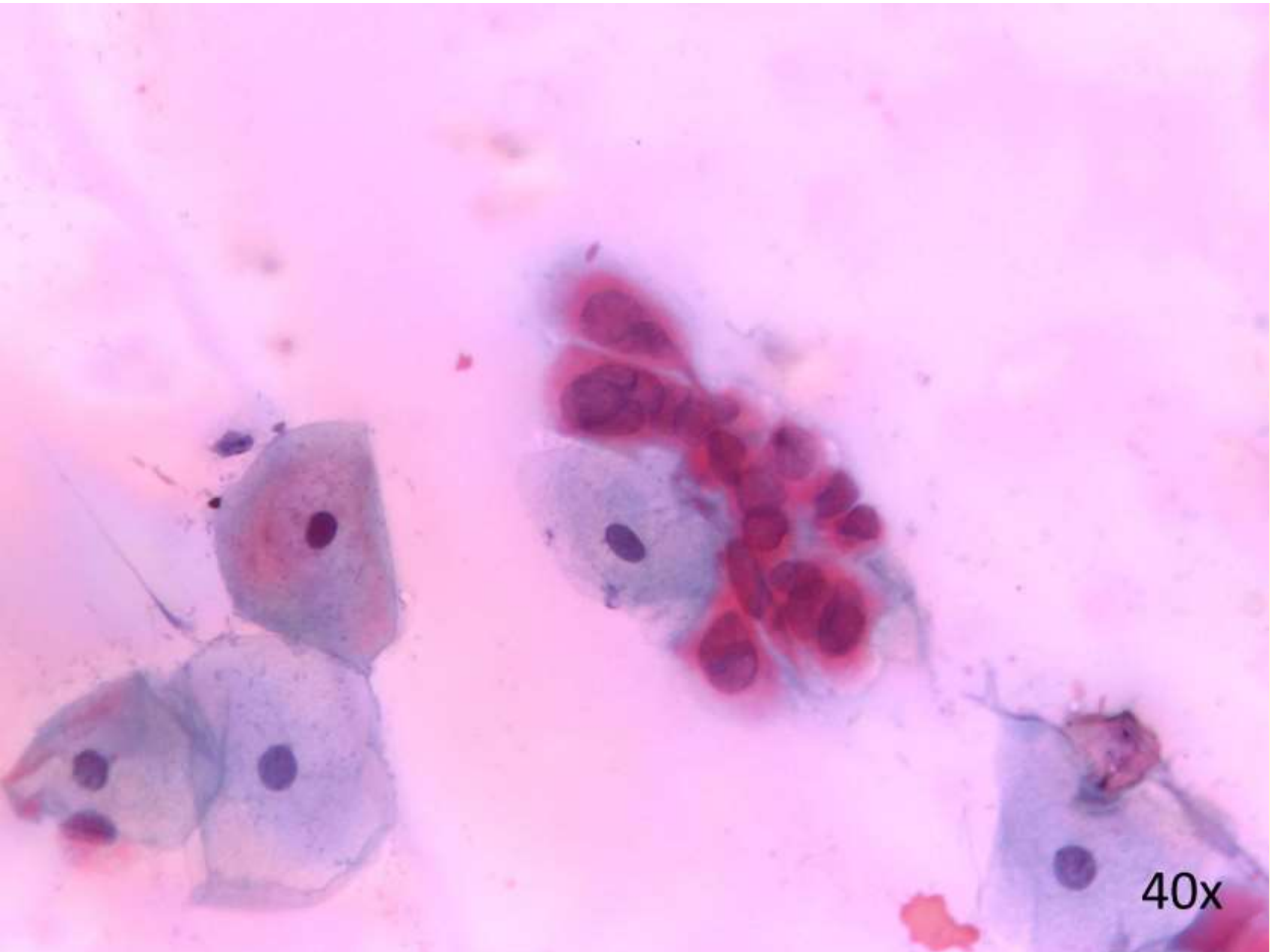

40x



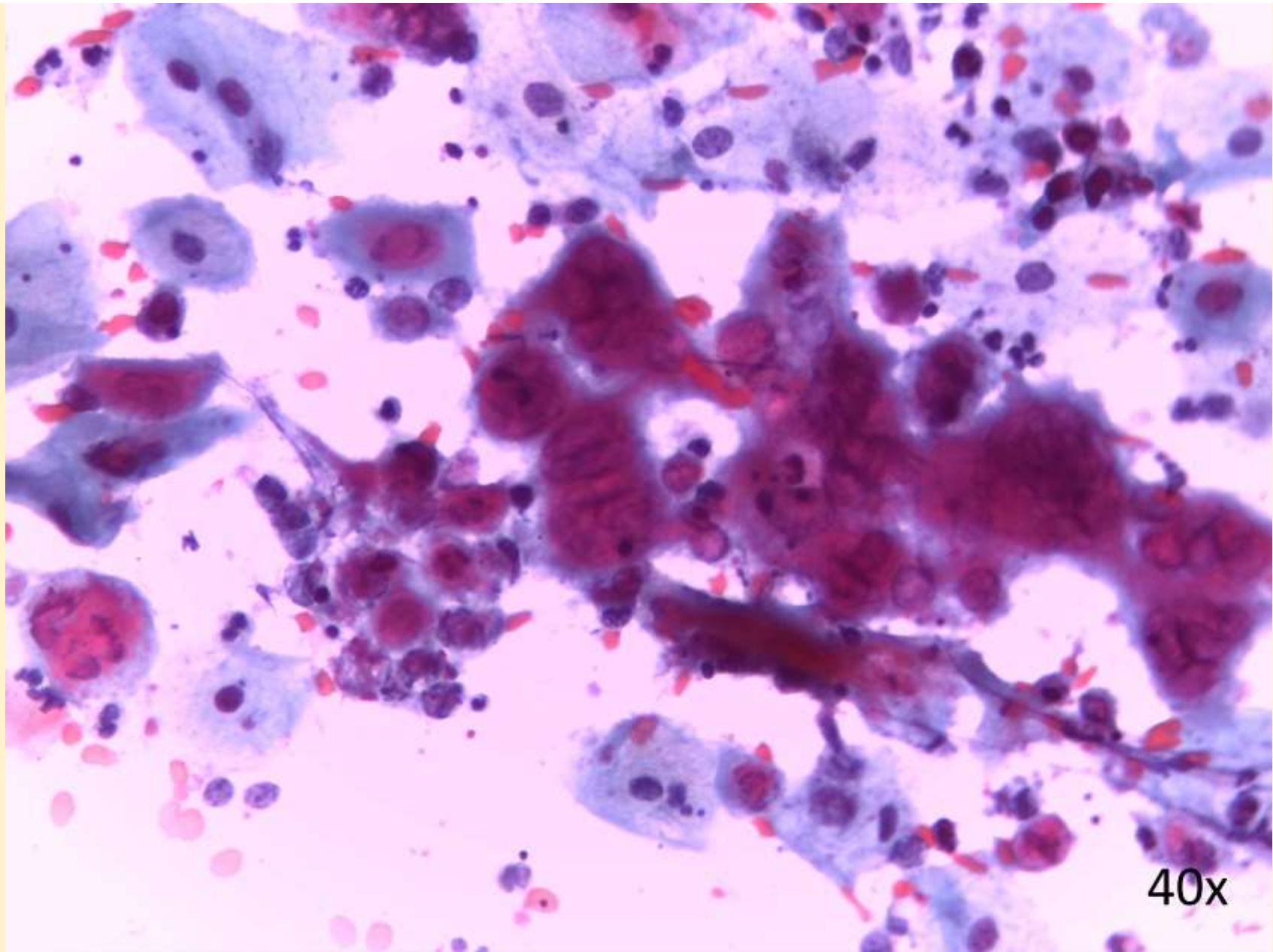

40x



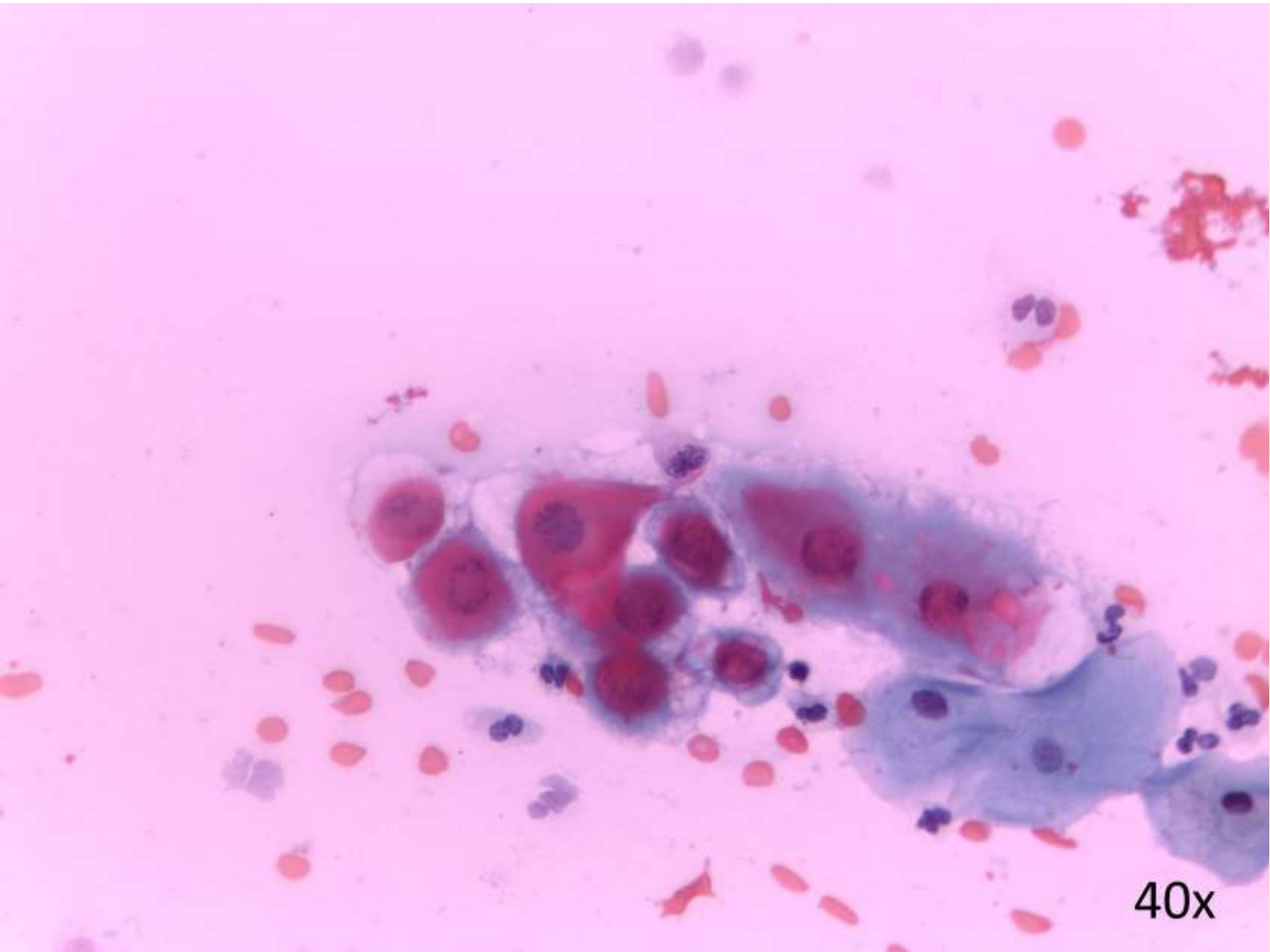

40x



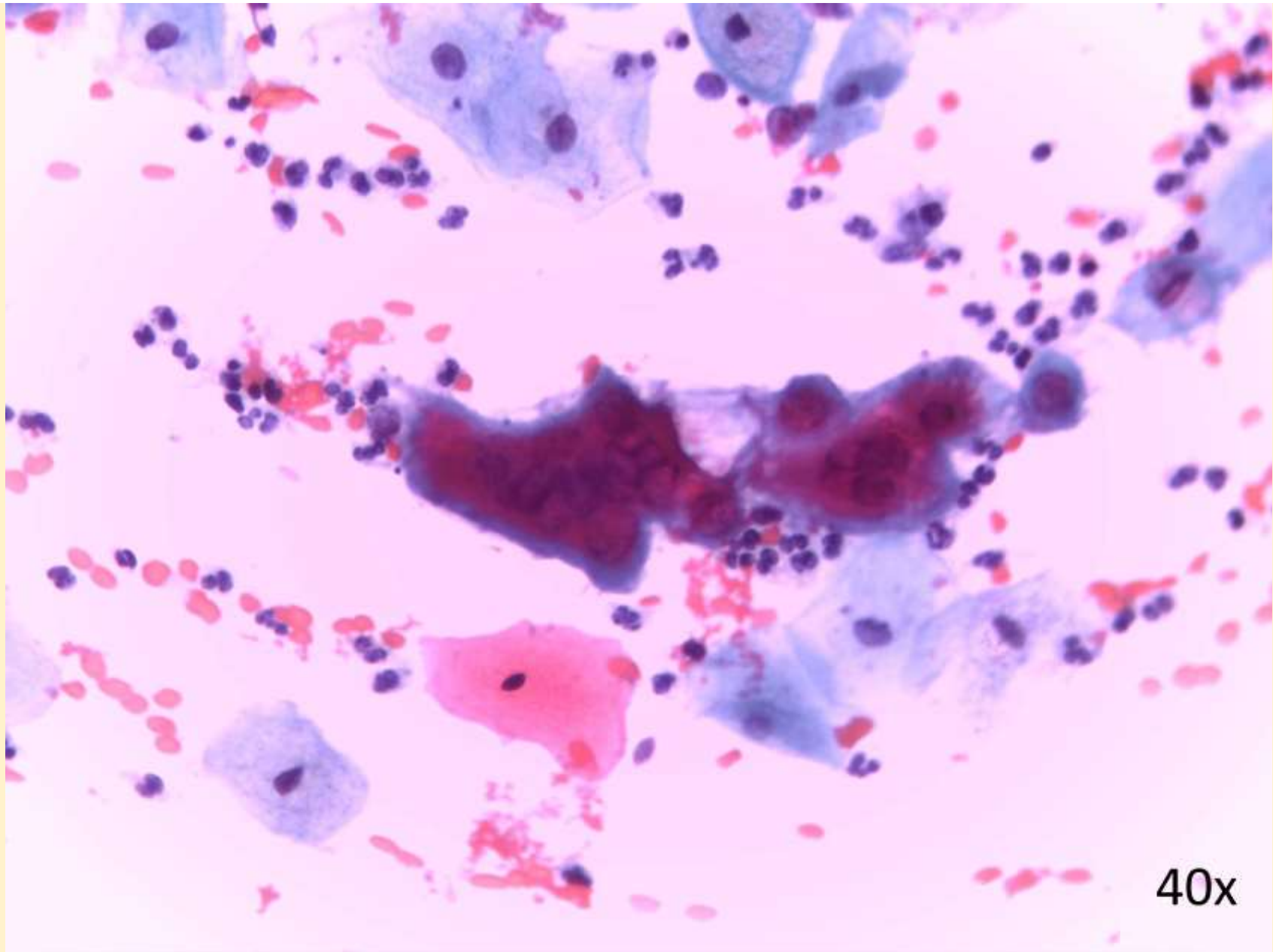

40x



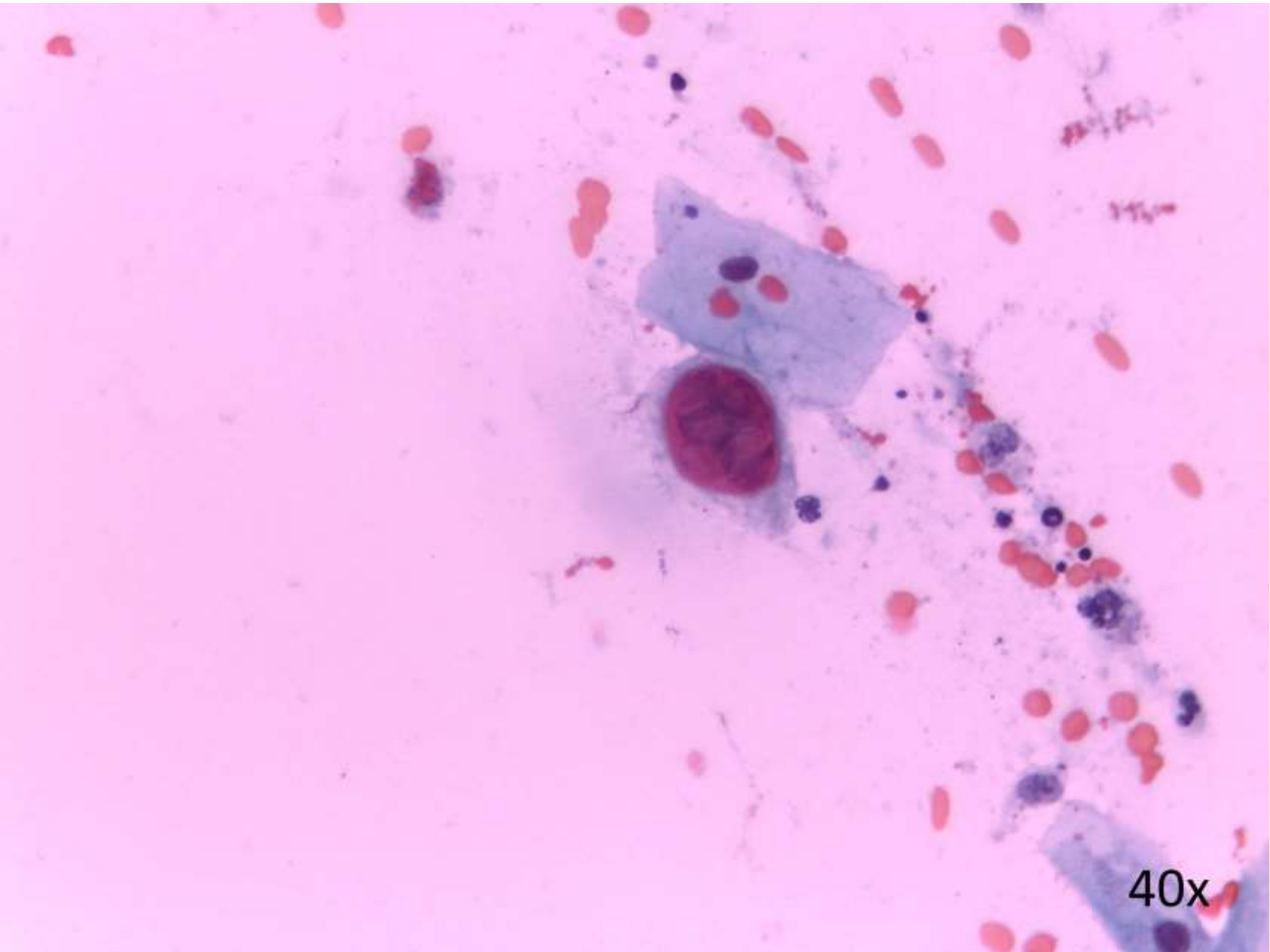

40x



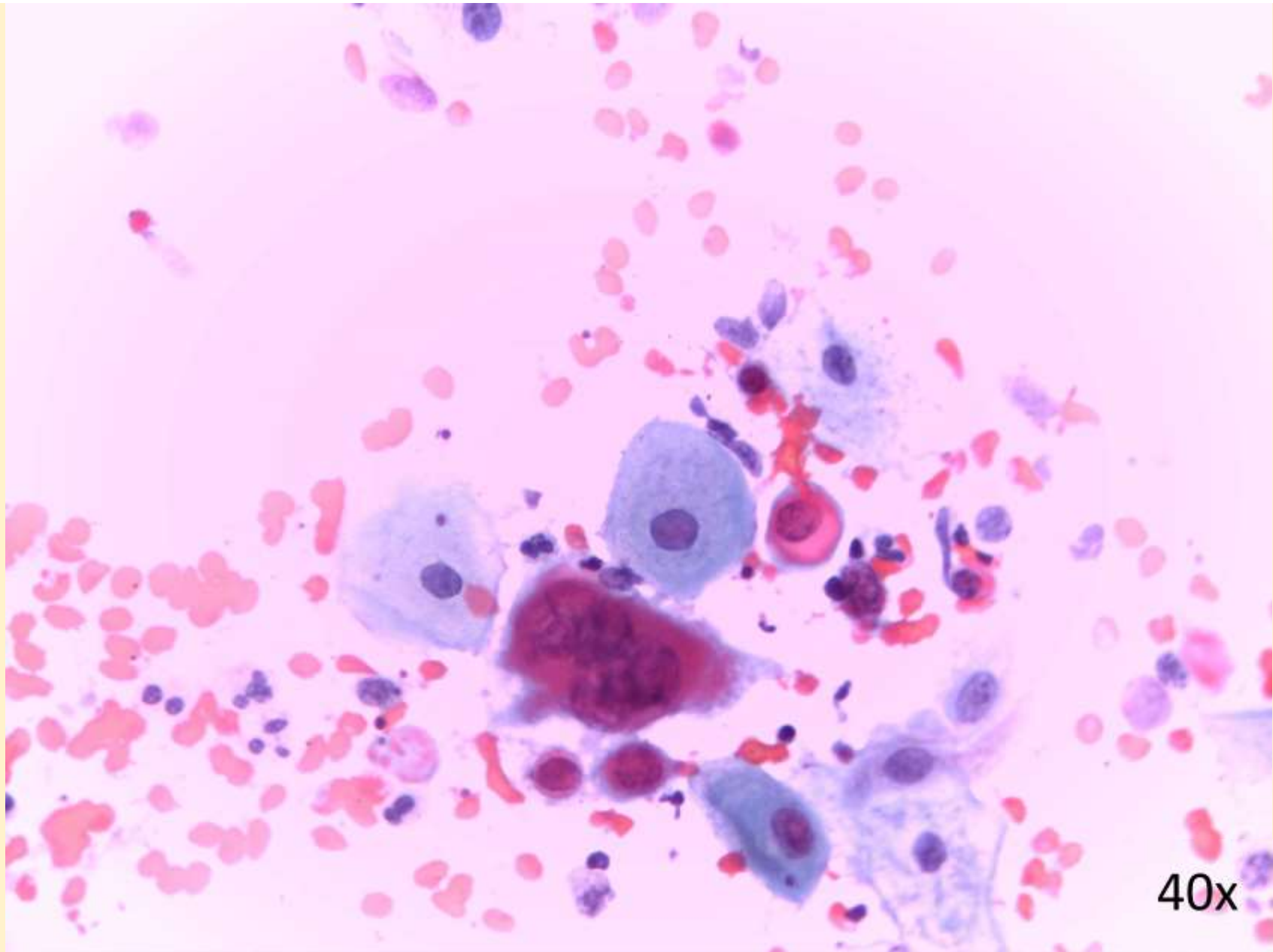

40x



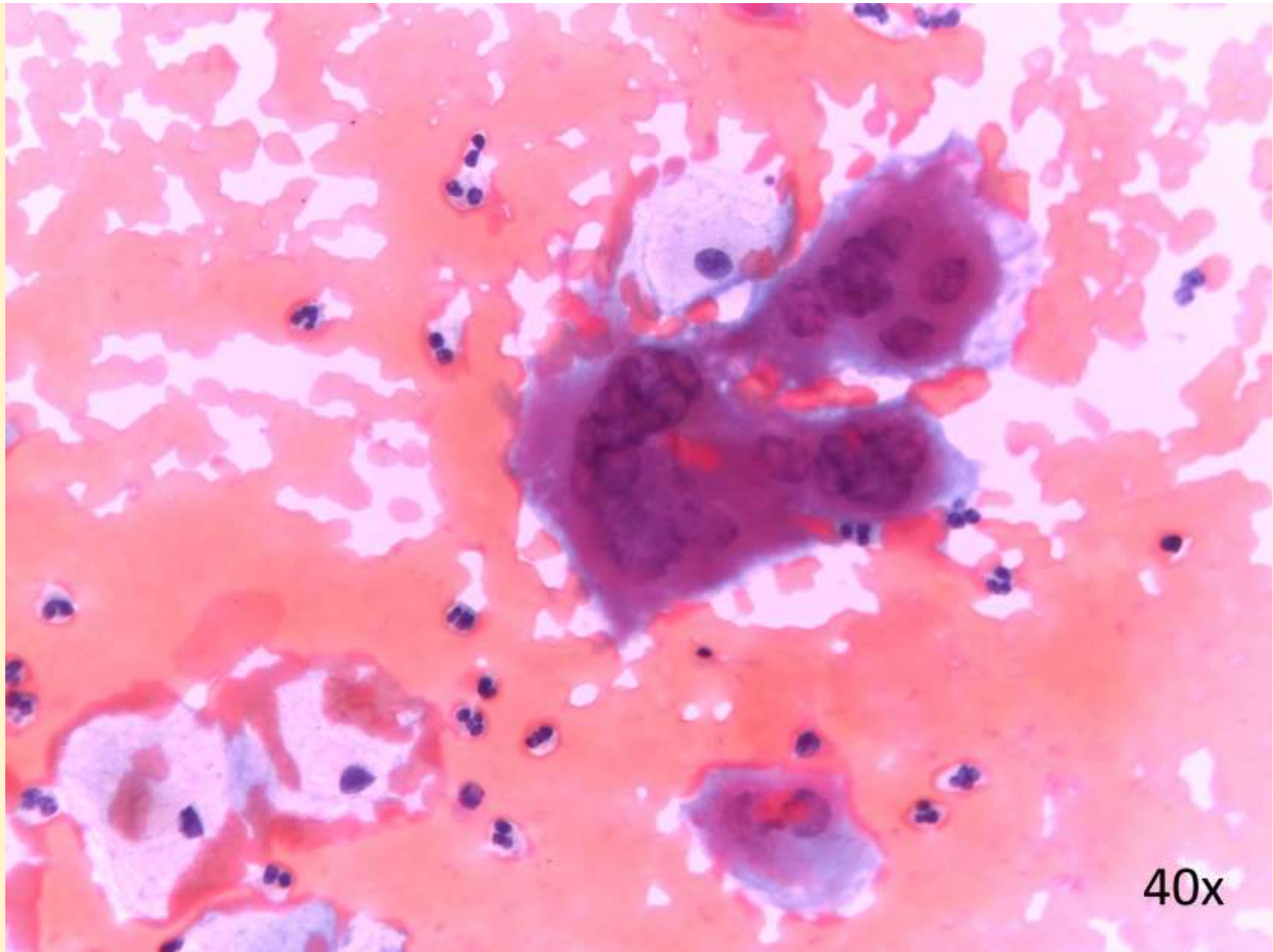

40x



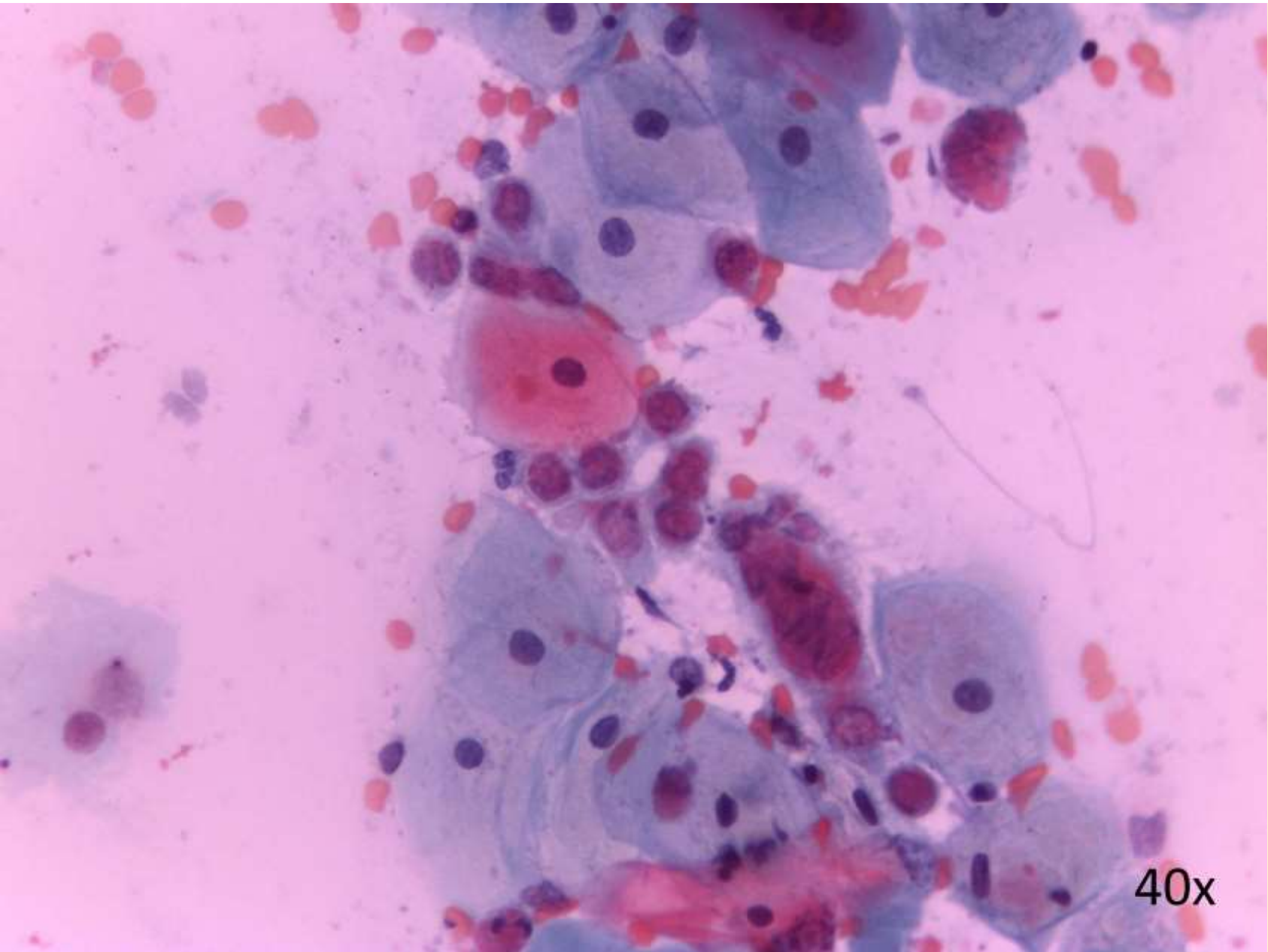

40x

Fall 4

Klinik: Pat. 65 Jahre

Aktuell: /

Vorbefunde: /



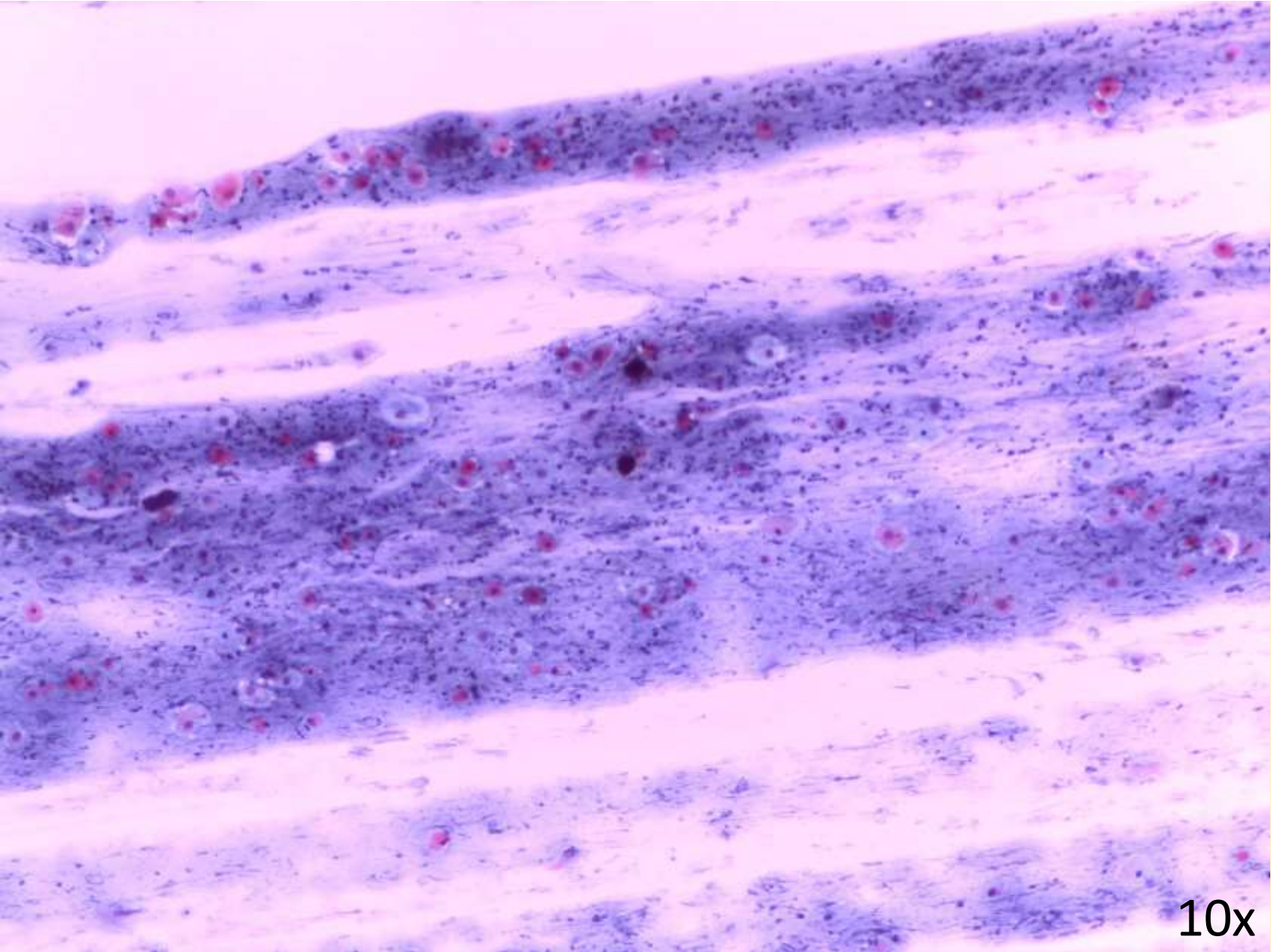

10x



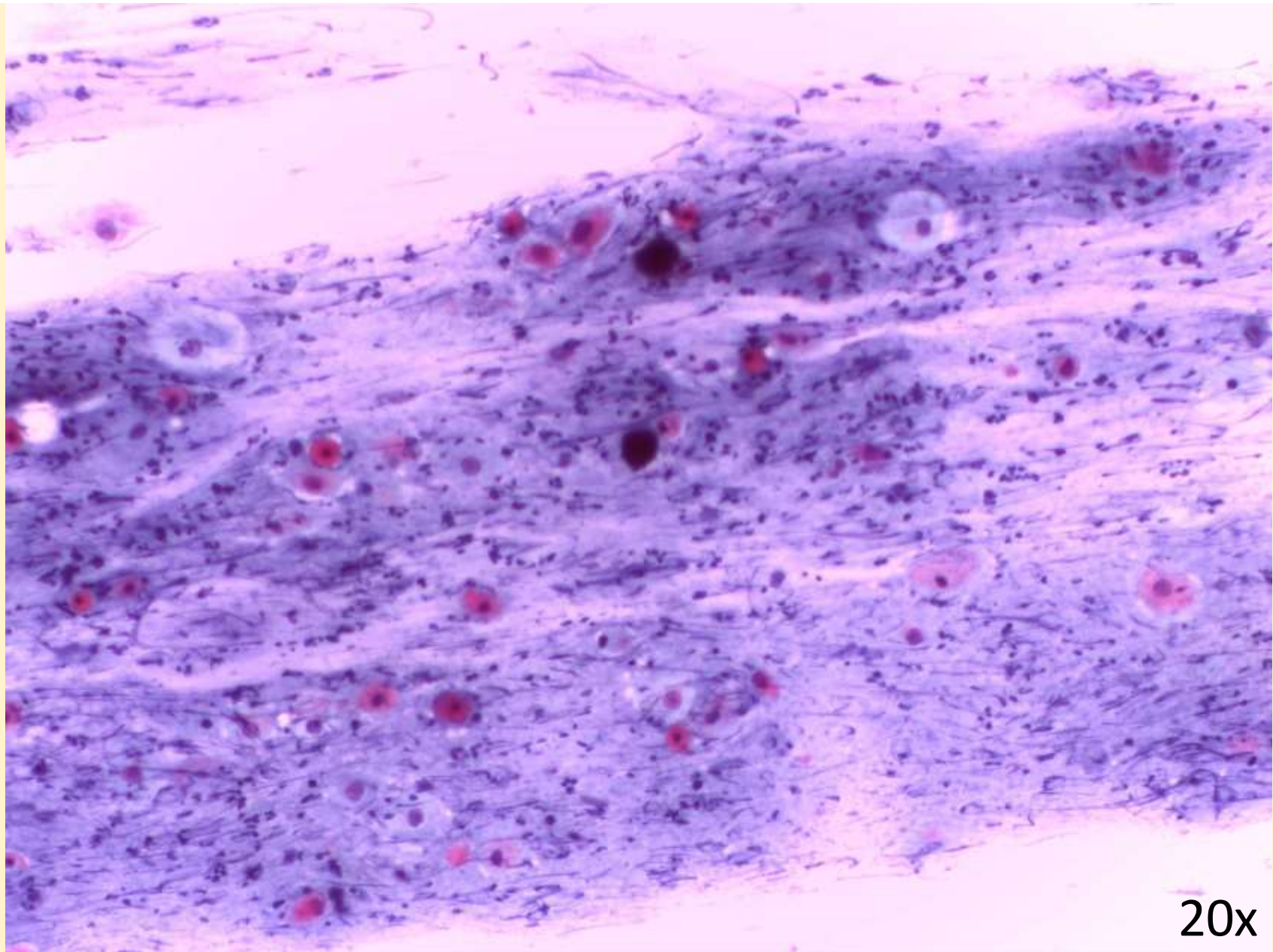

20x



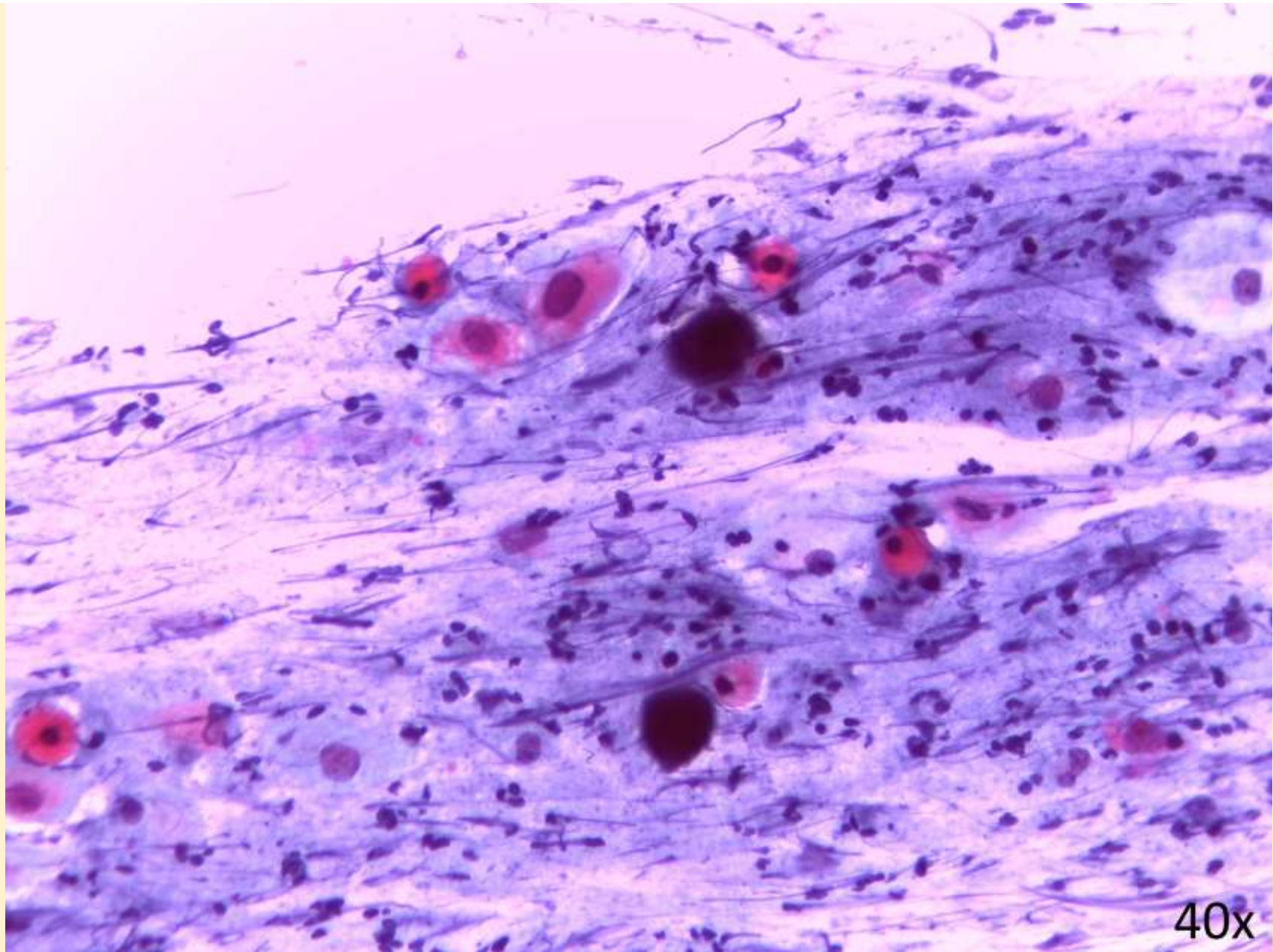

40x



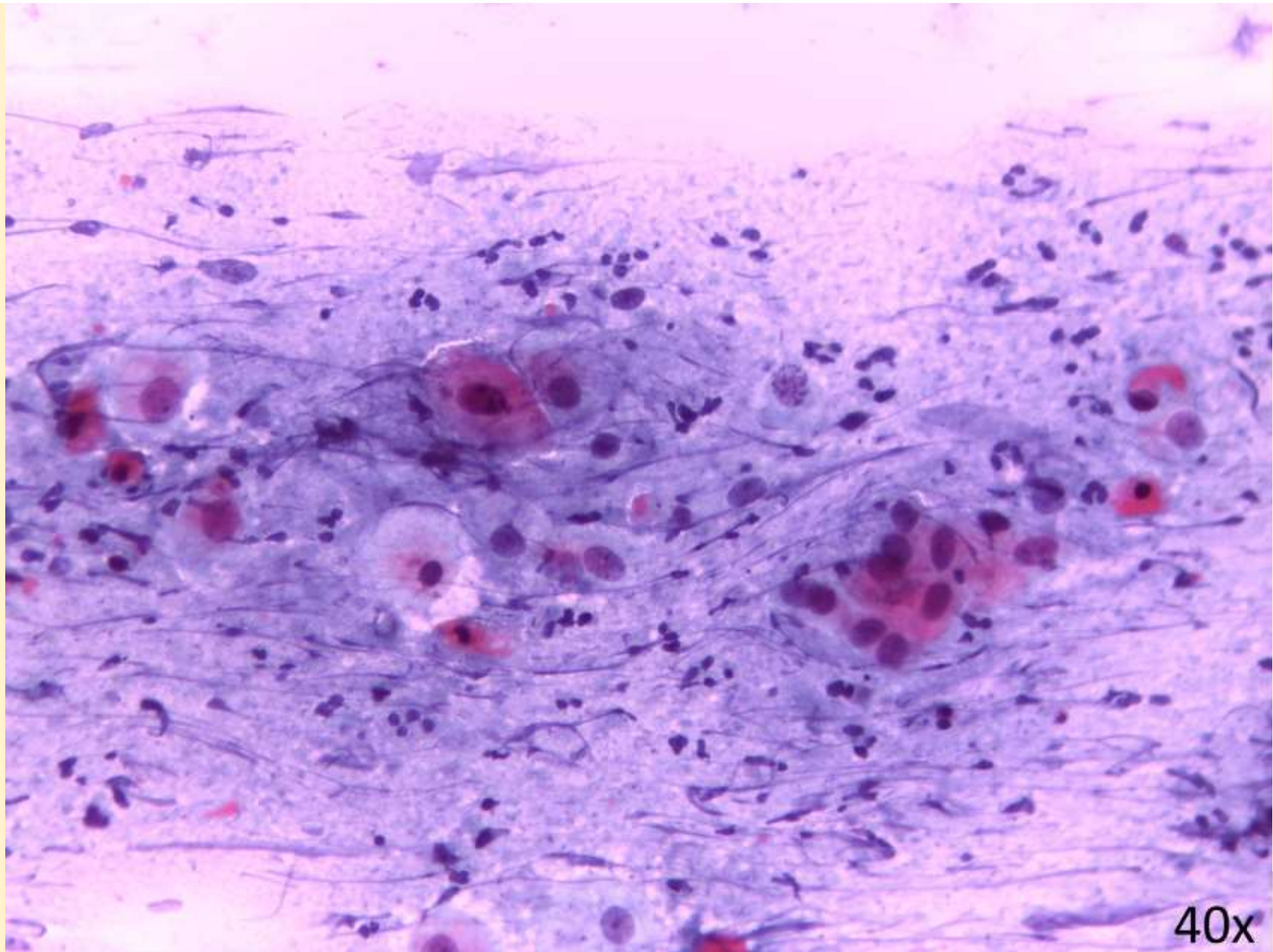

40x



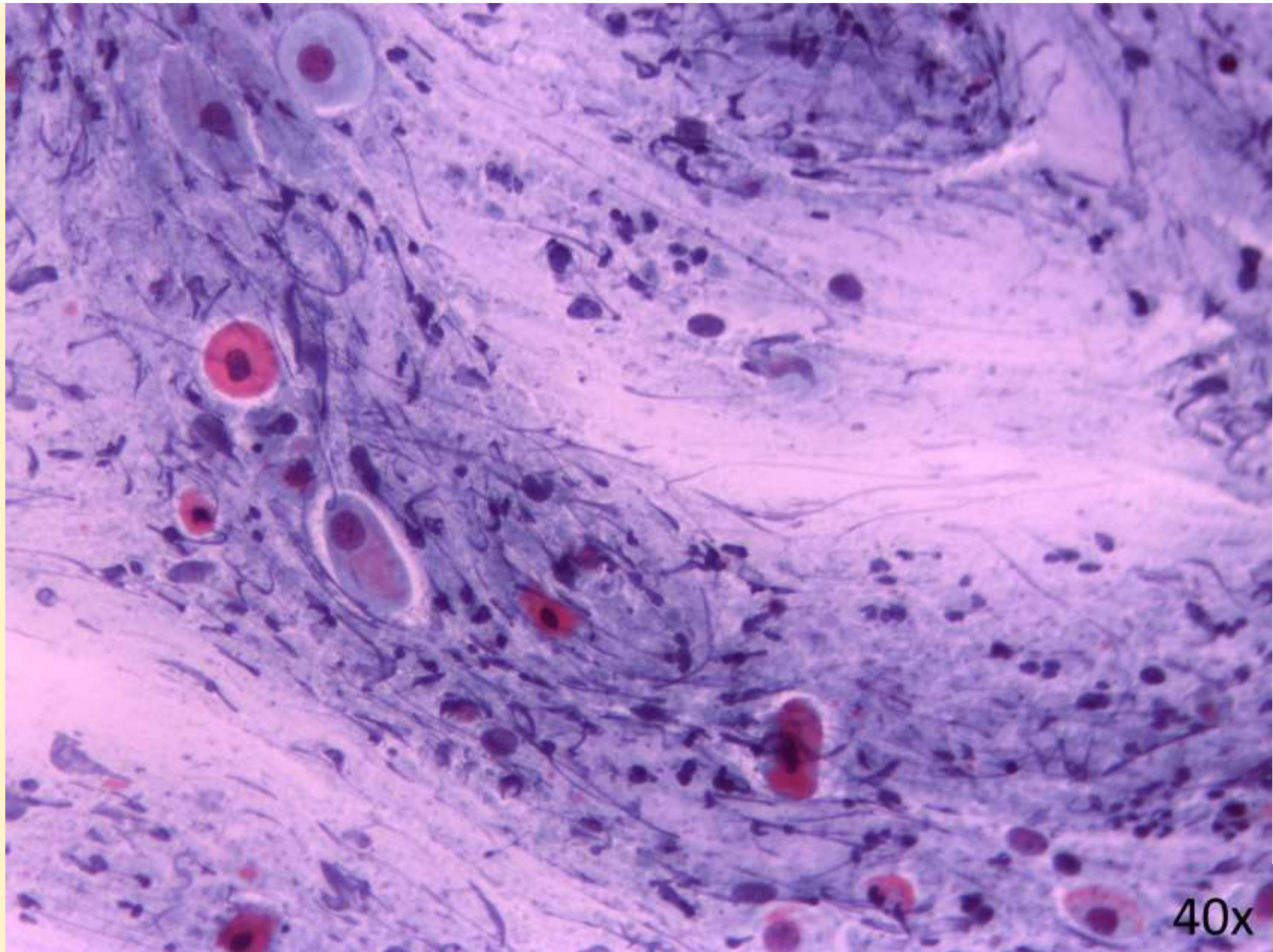

40x



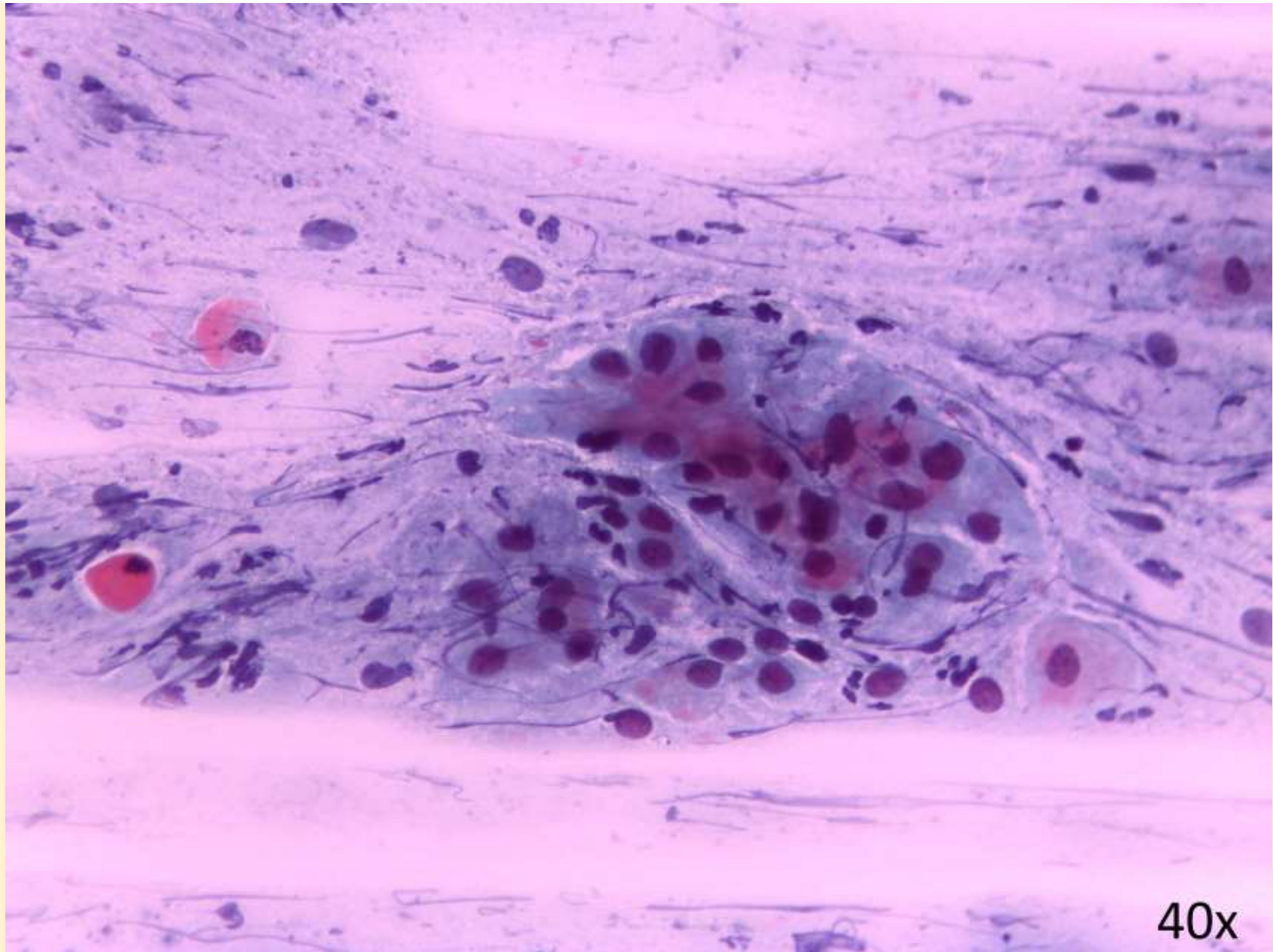

40x



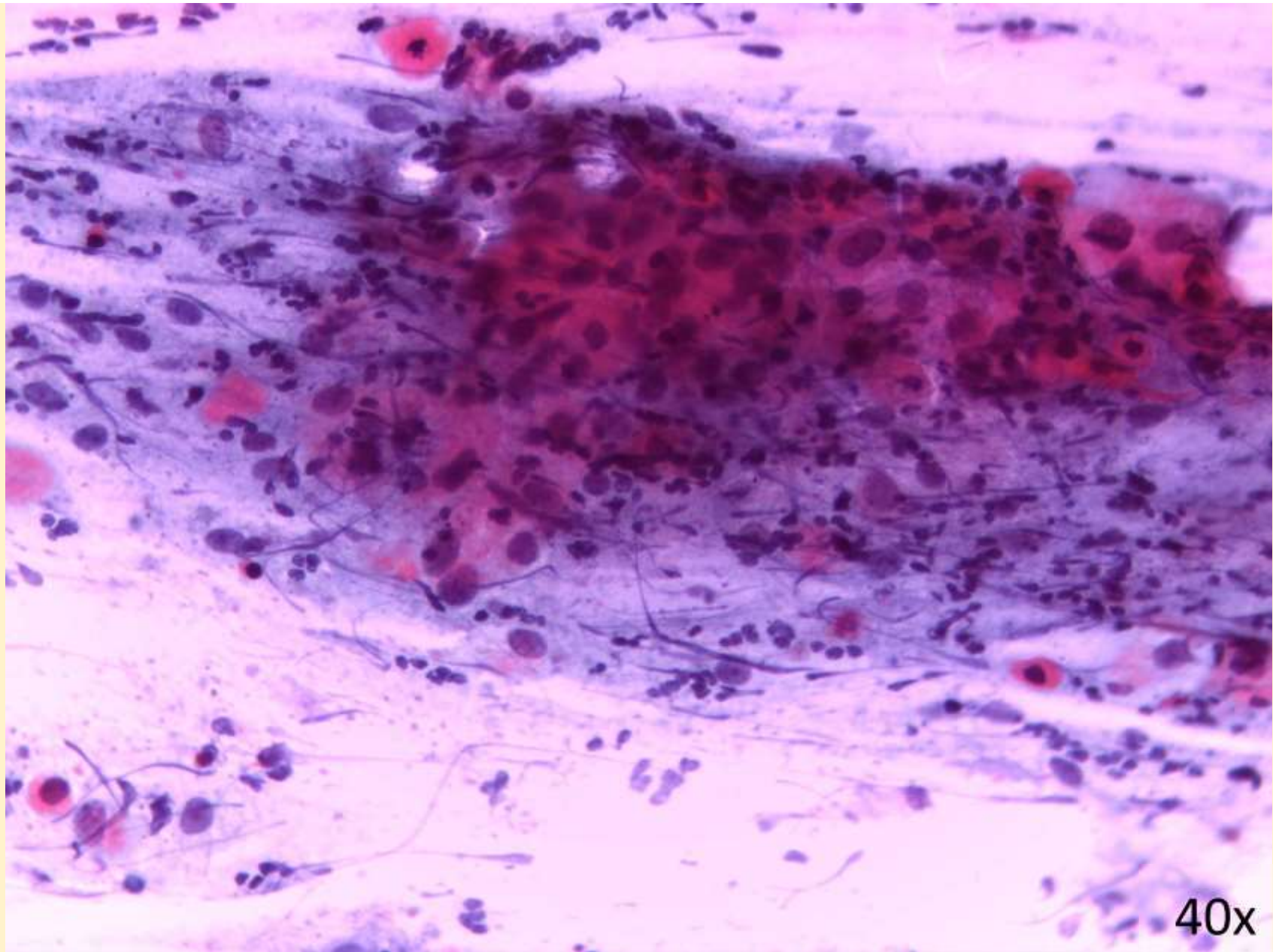

40x



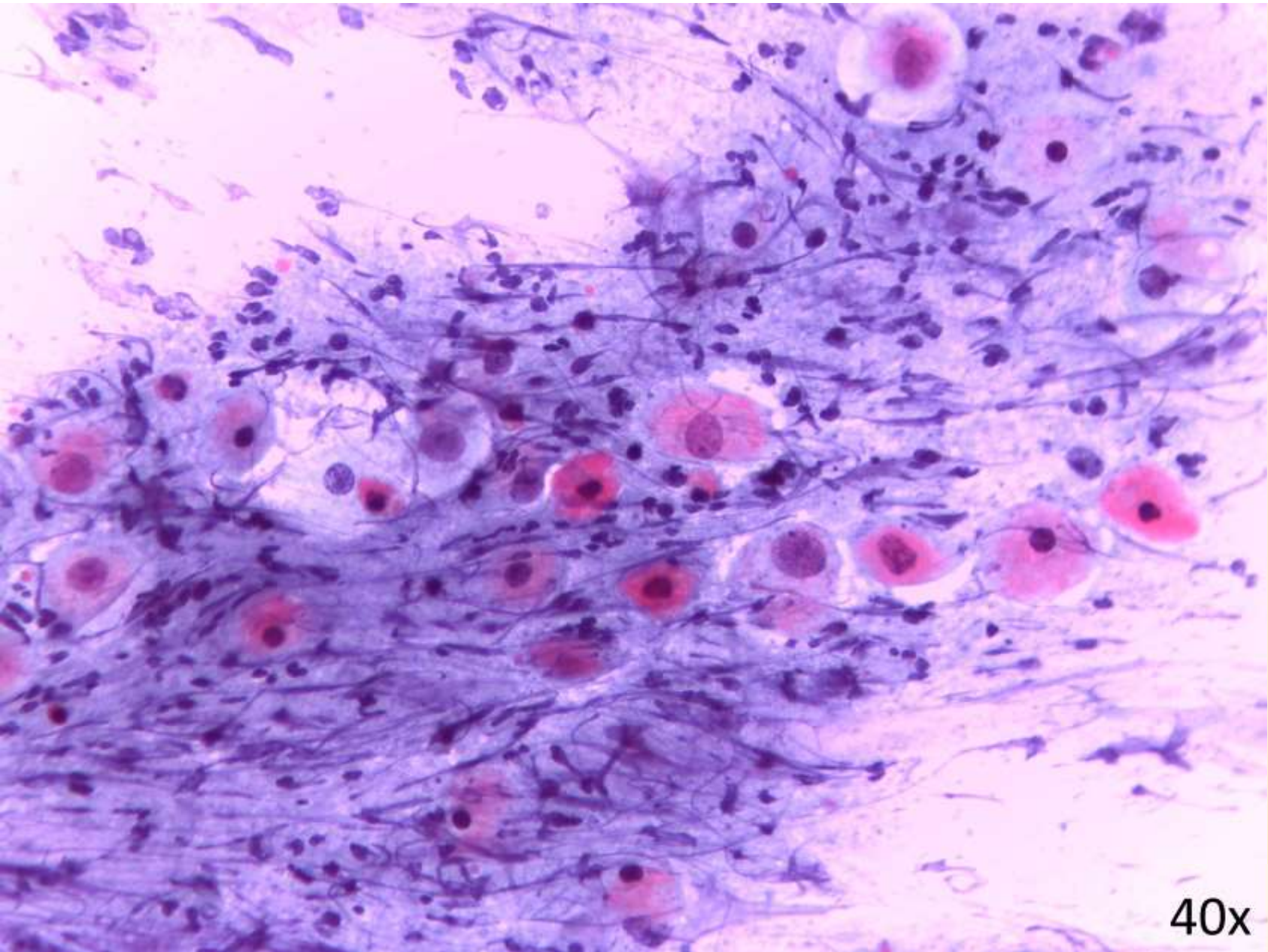

40x



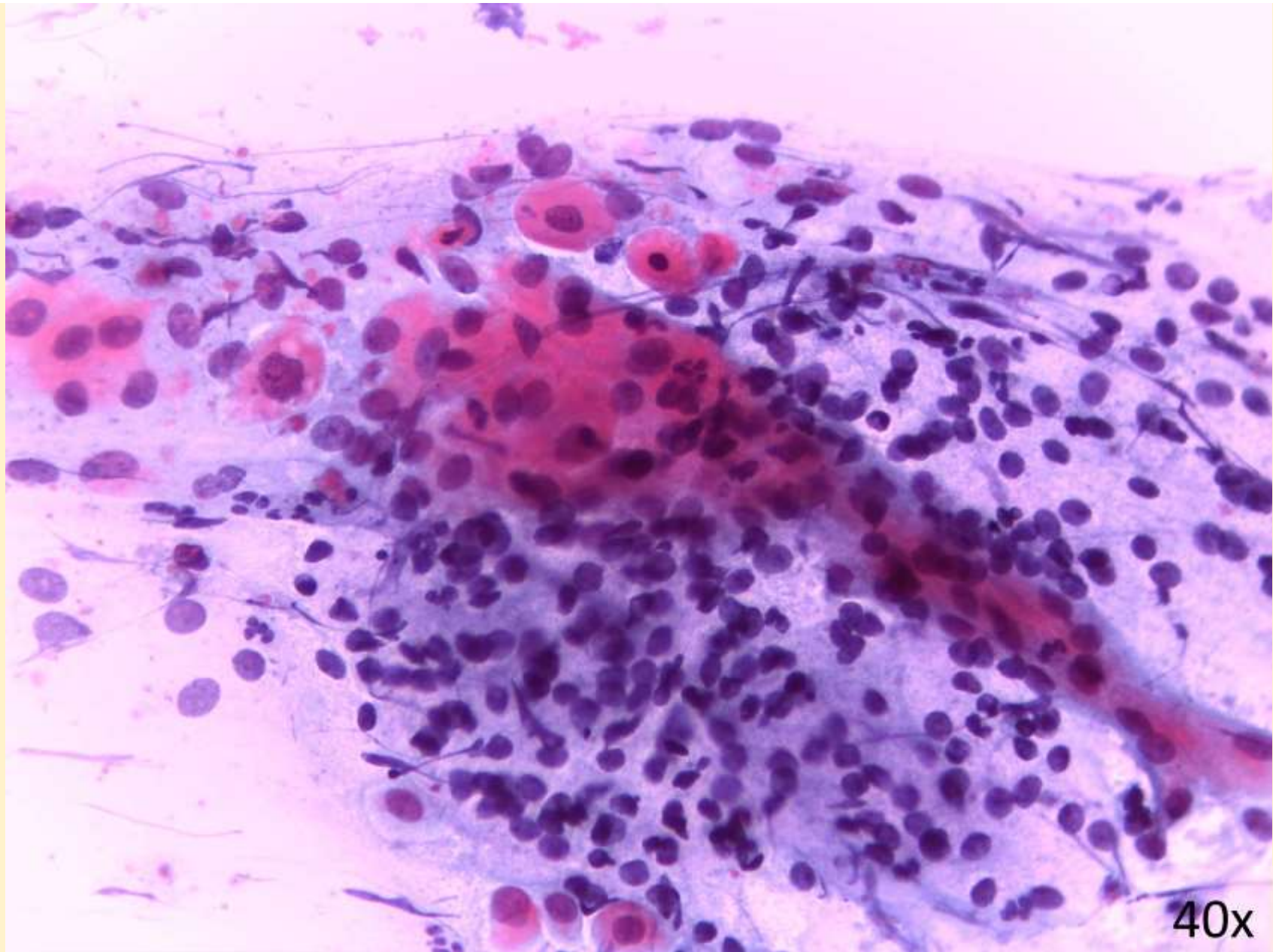

40x



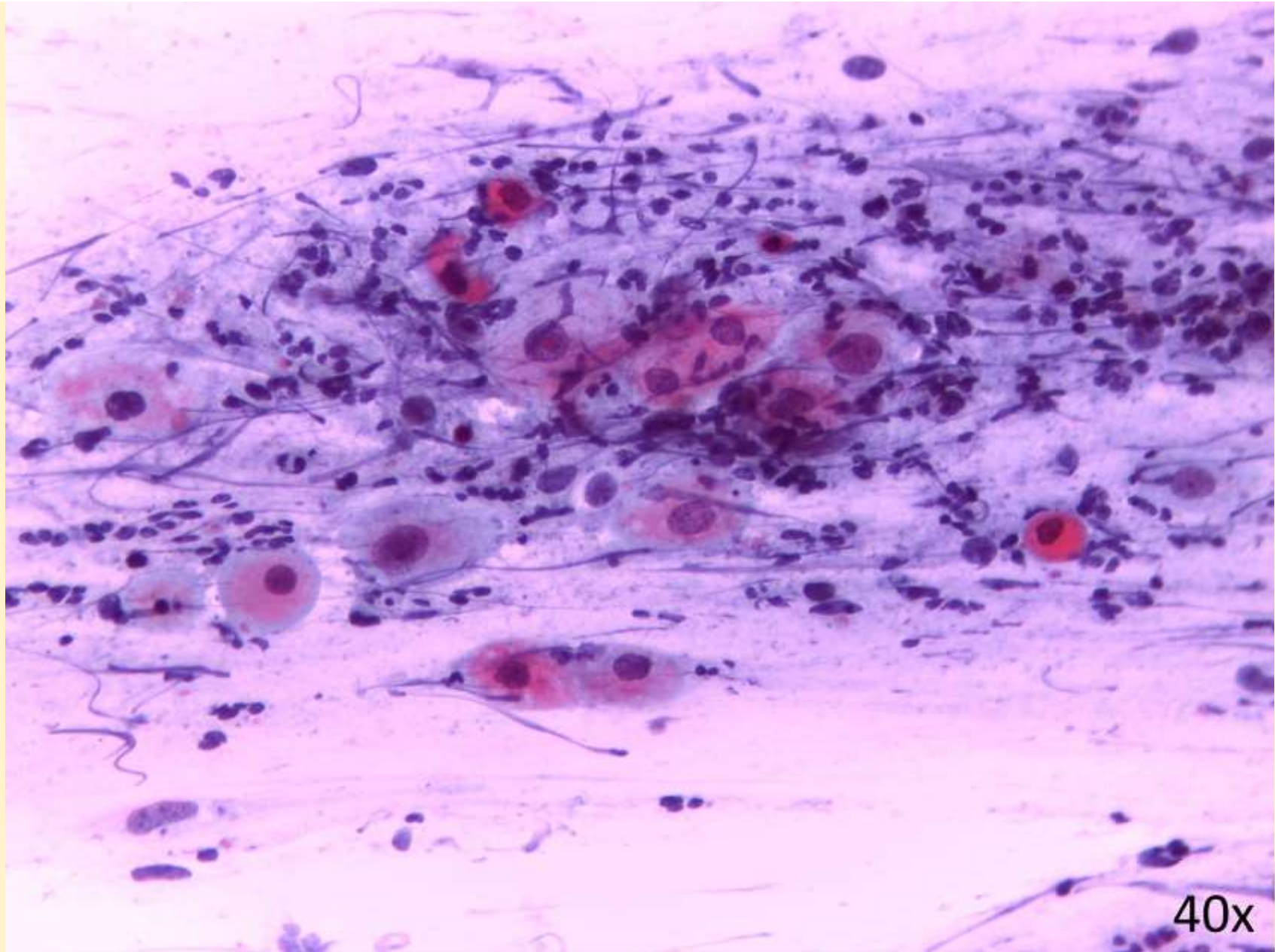

40x



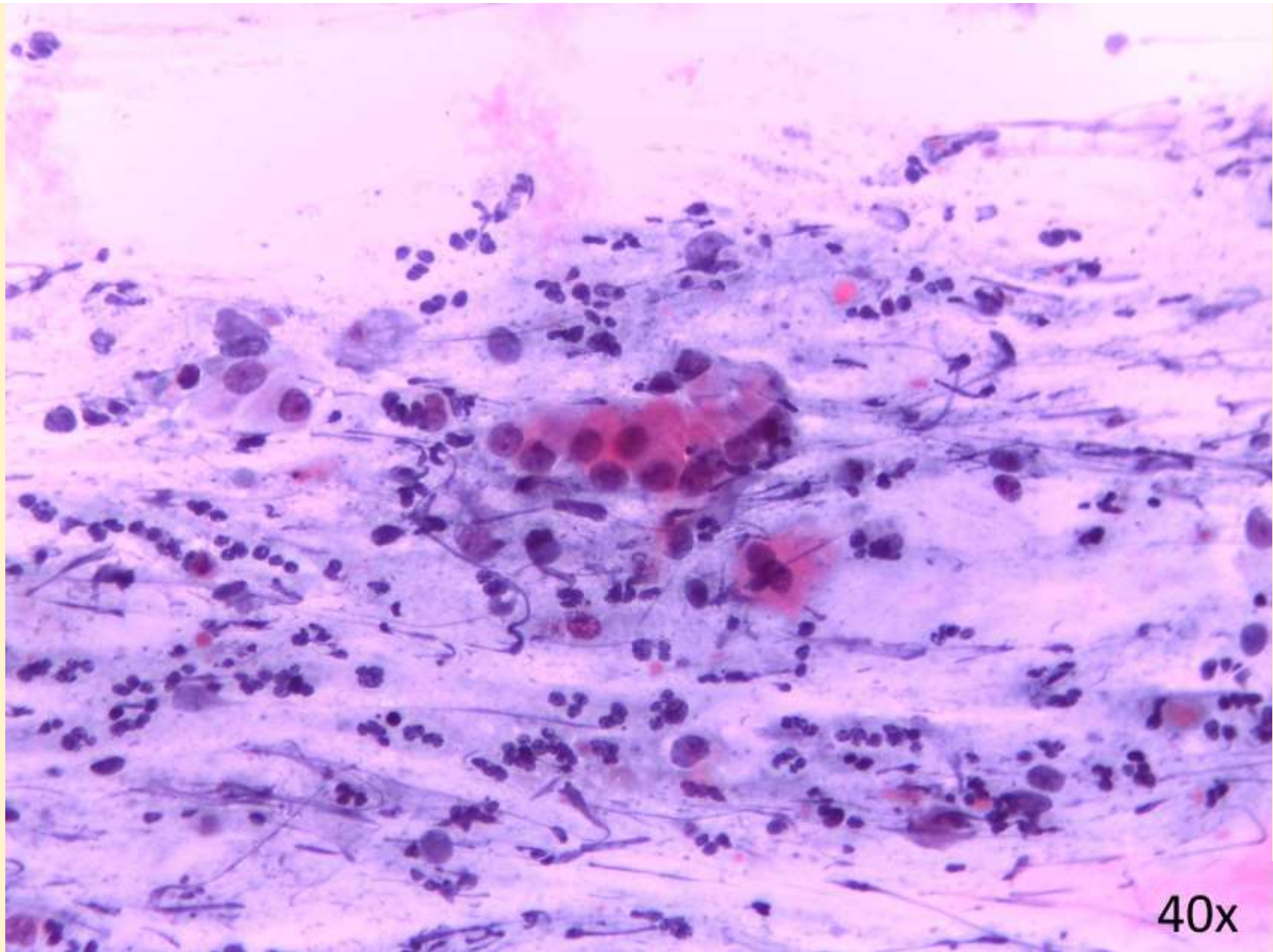

40x



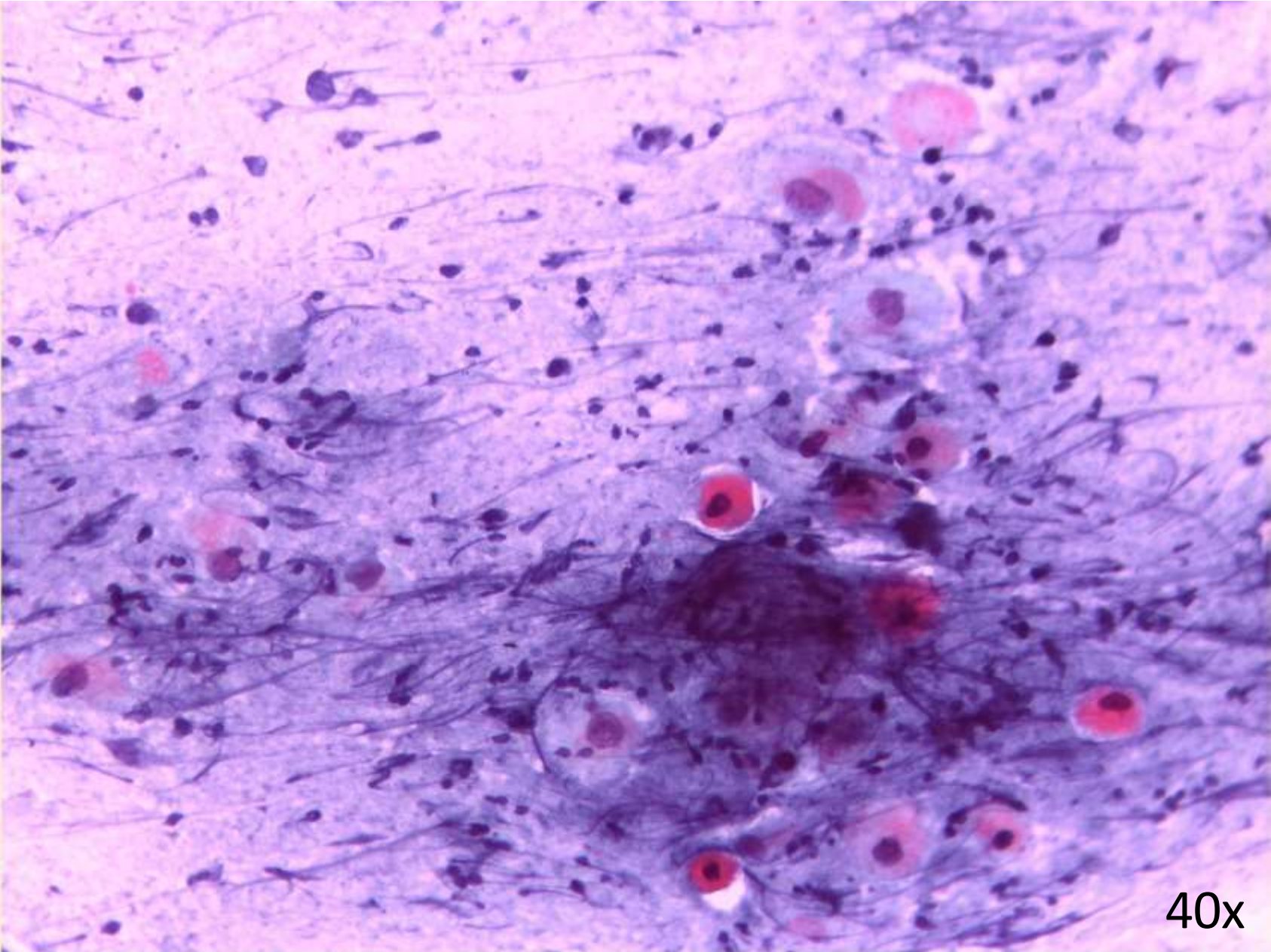

40x

Fall 5

Klinik: Pat. 50 Jahre

Aktuell: /

Vorbefunde: CIN I (Portio PE) vor 12 Monaten
HPV pos. (16) vor 12 Monaten

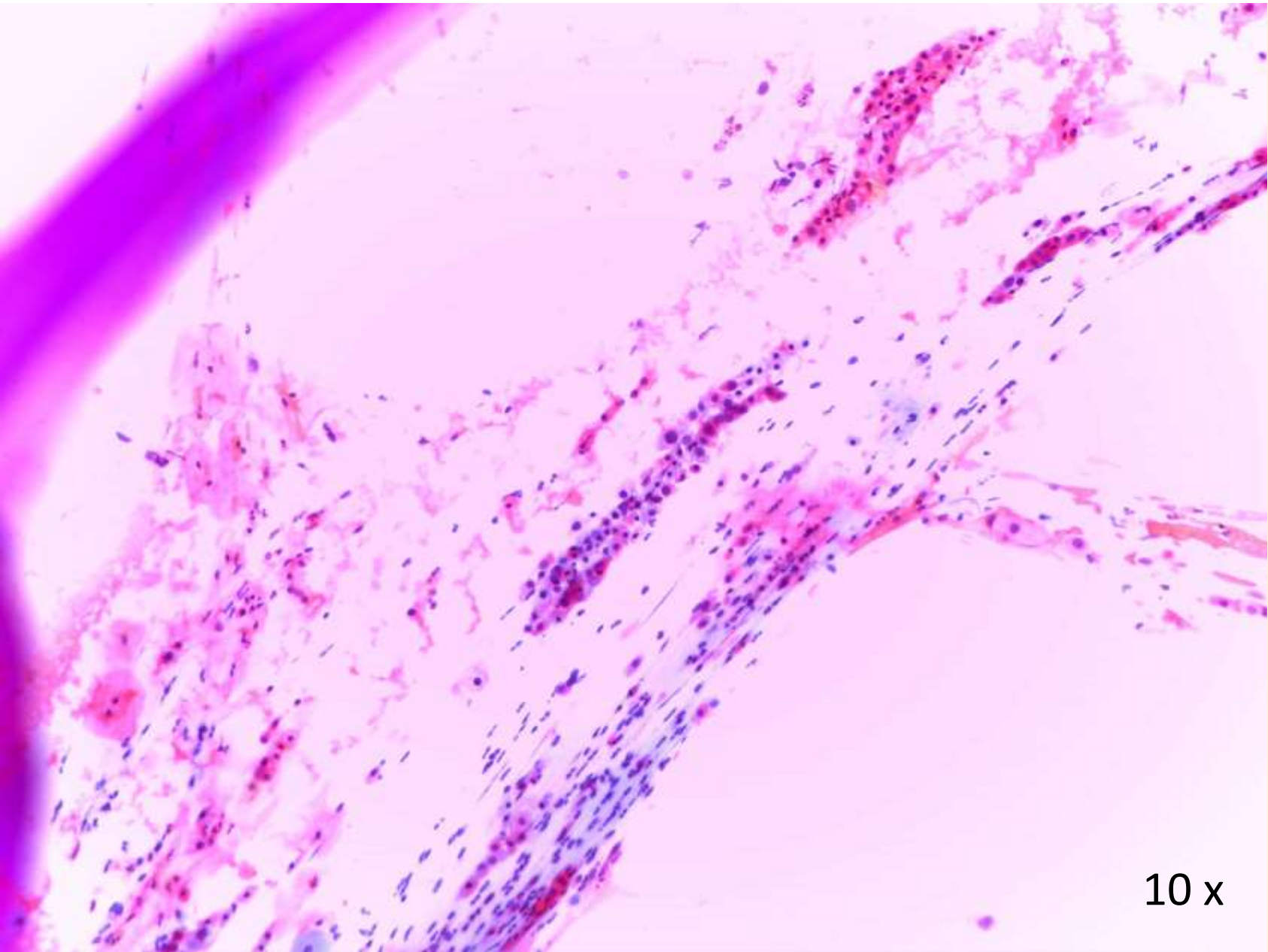

10 x

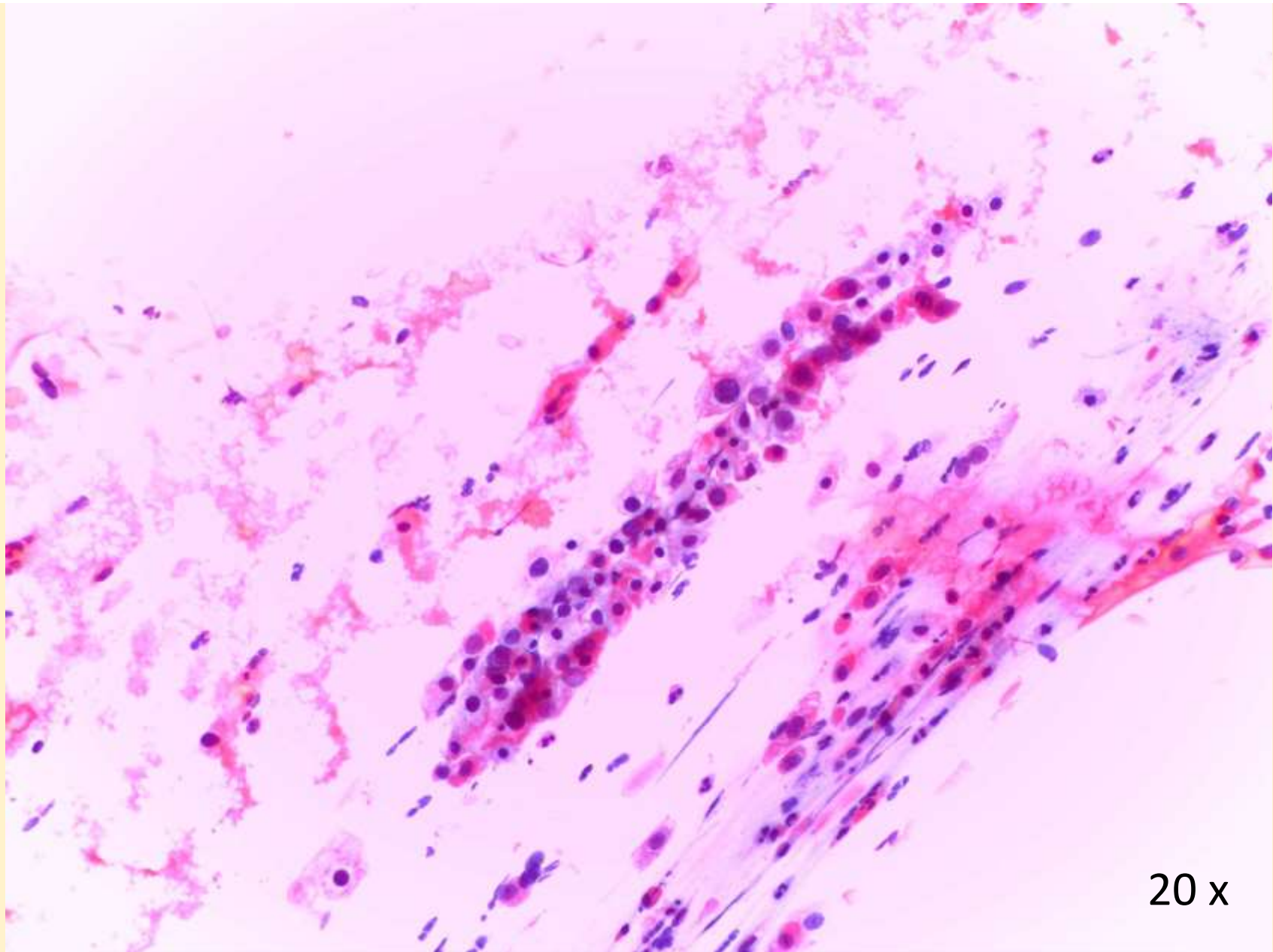

20 x

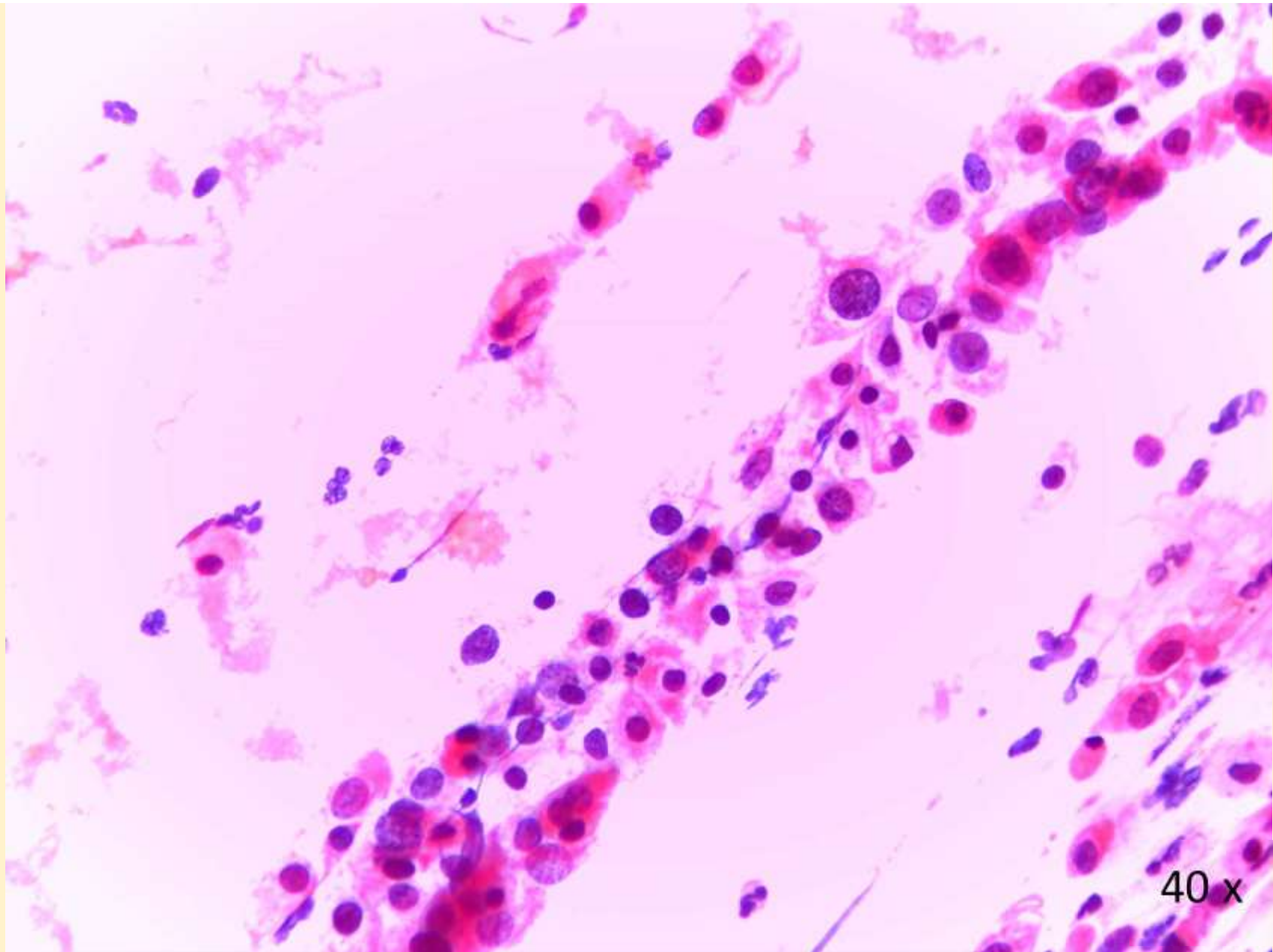

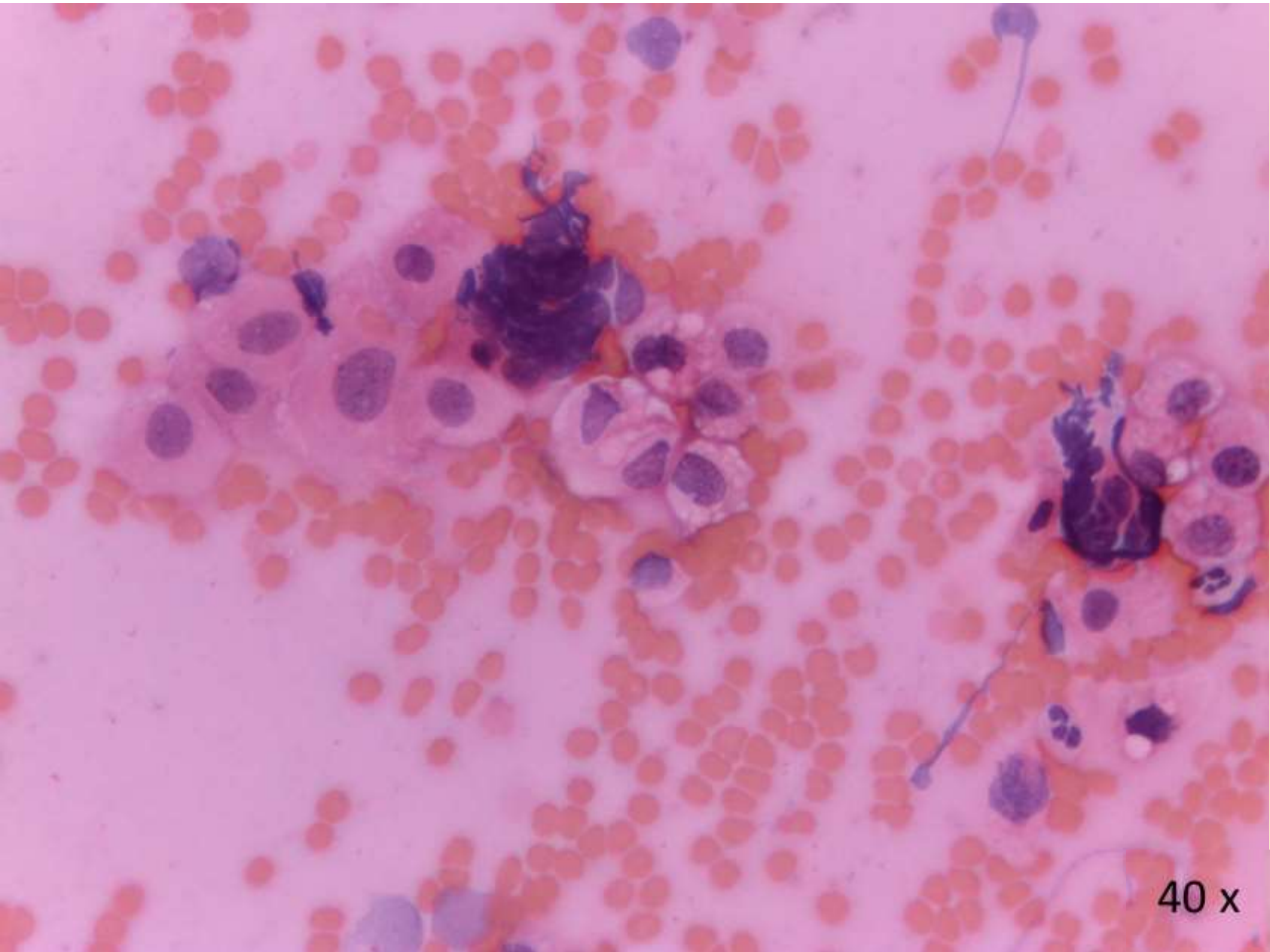

40 x



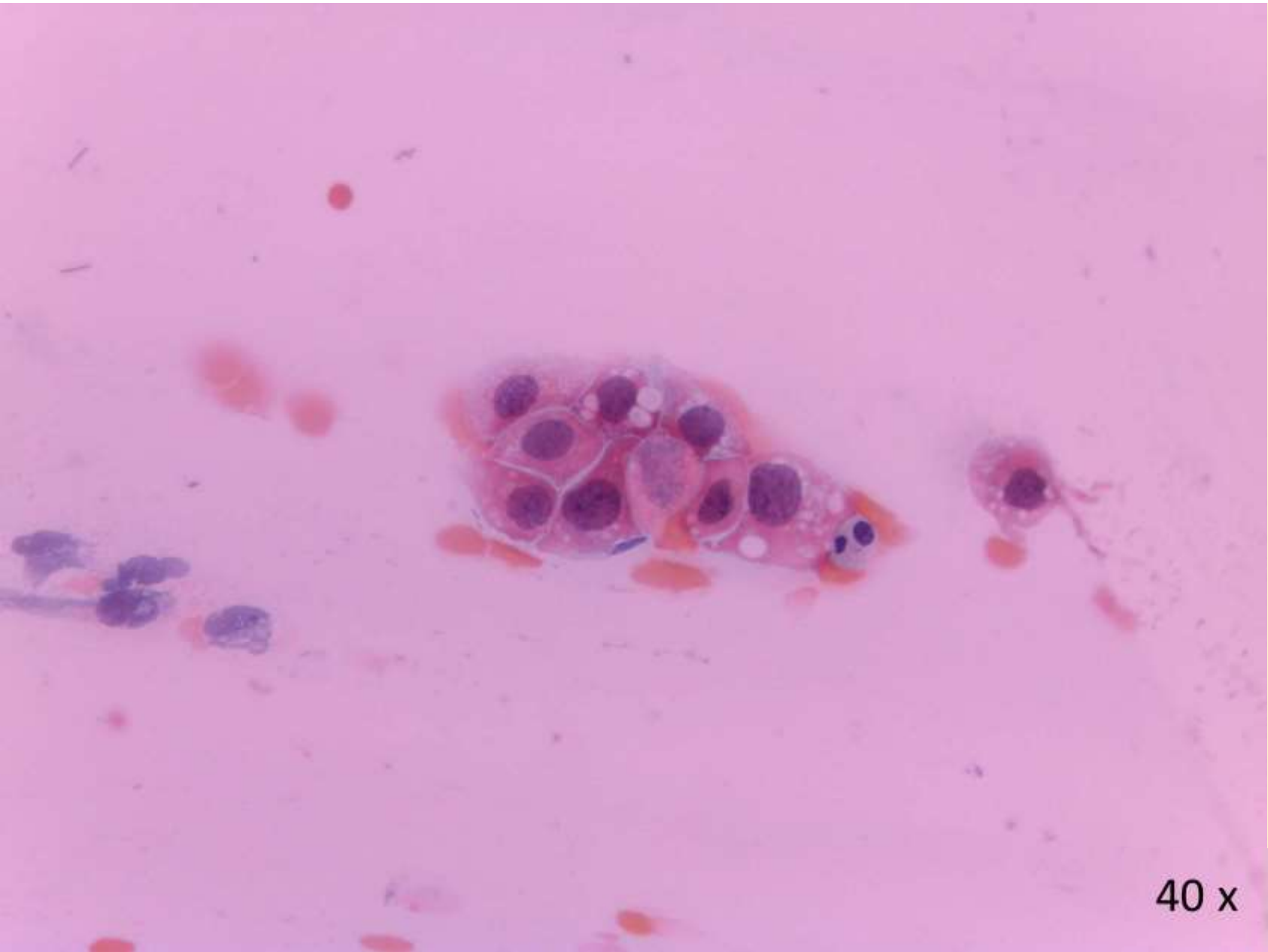

40 x



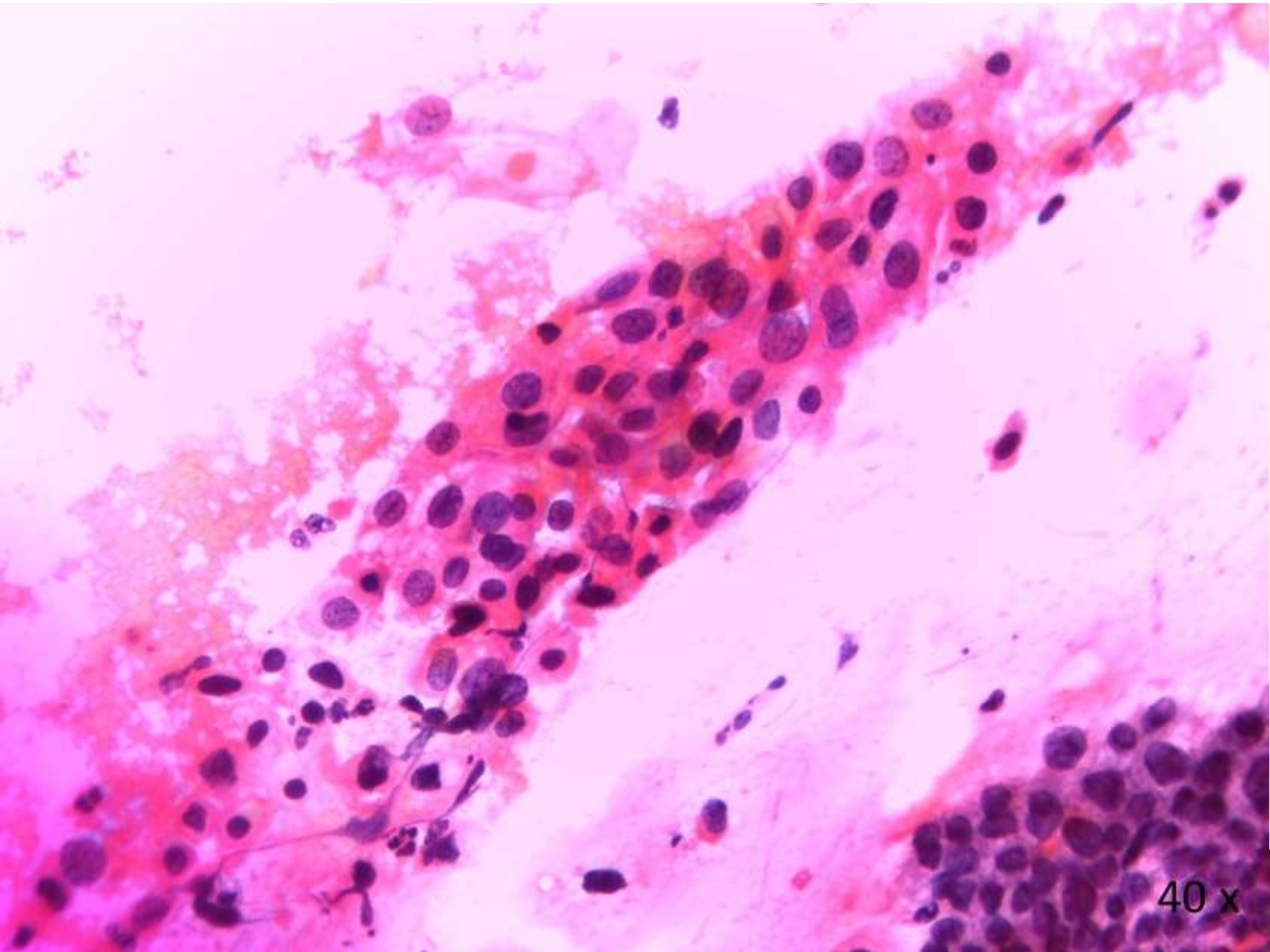

40 x



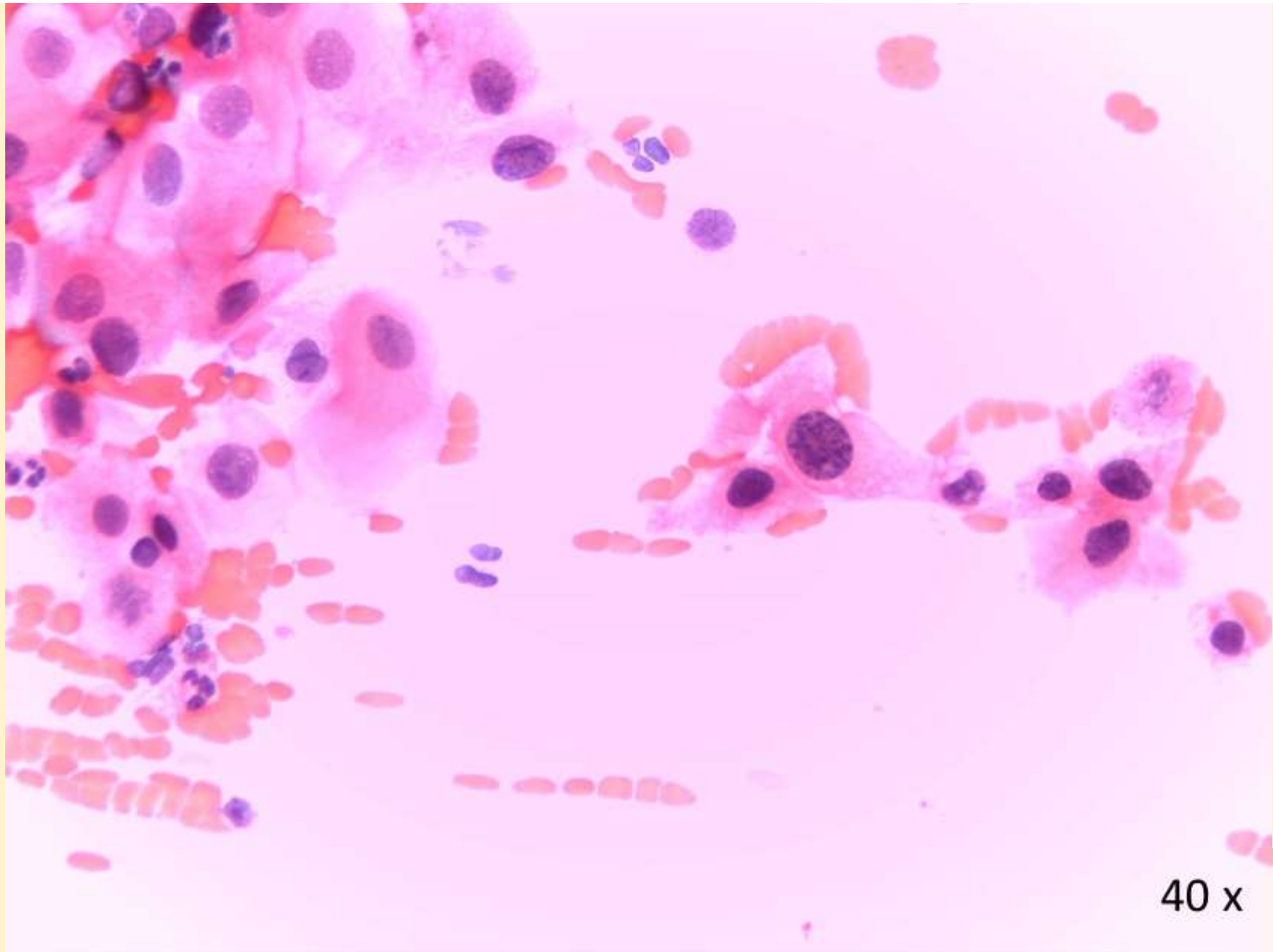

40 x



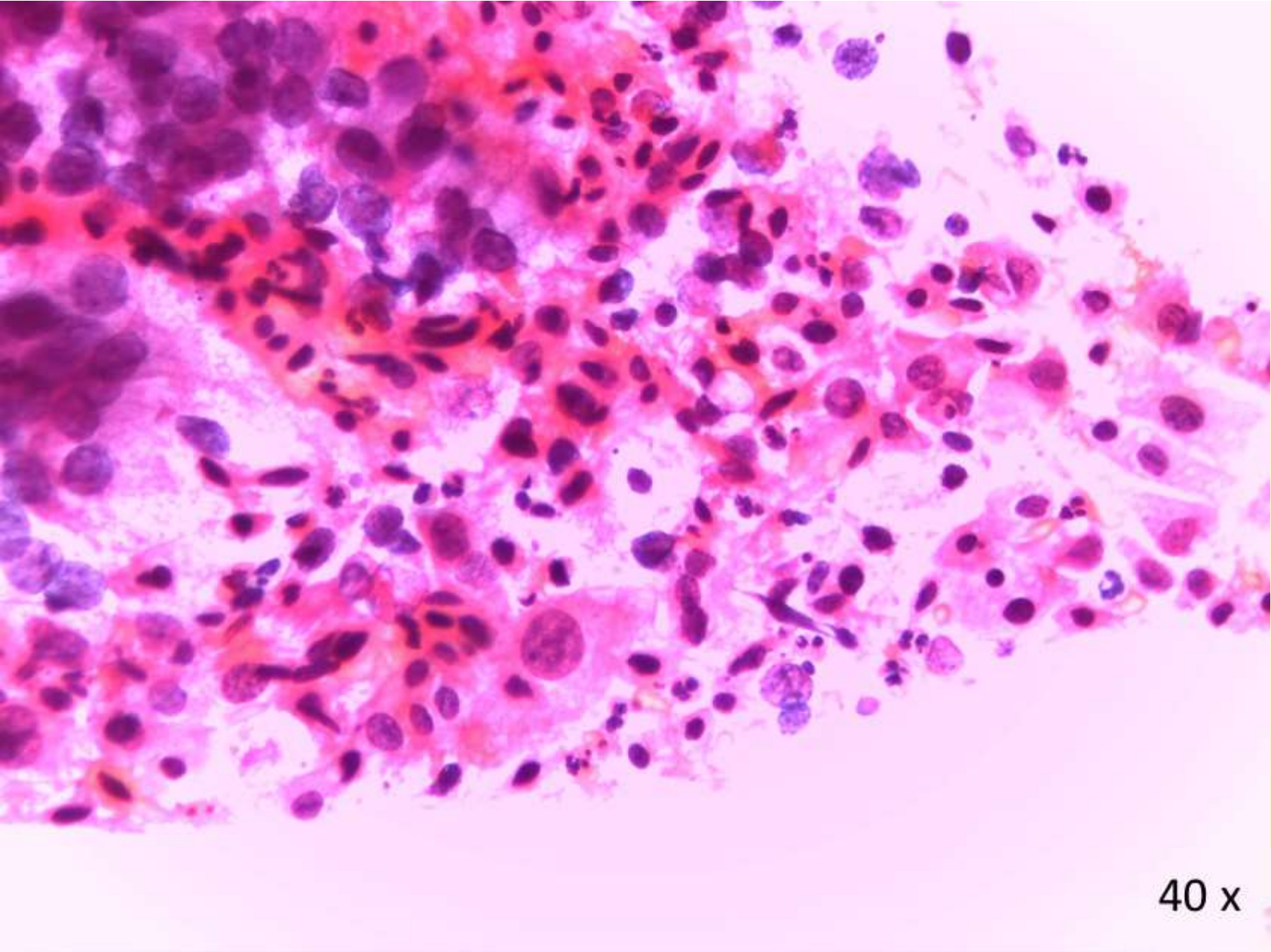

40 x



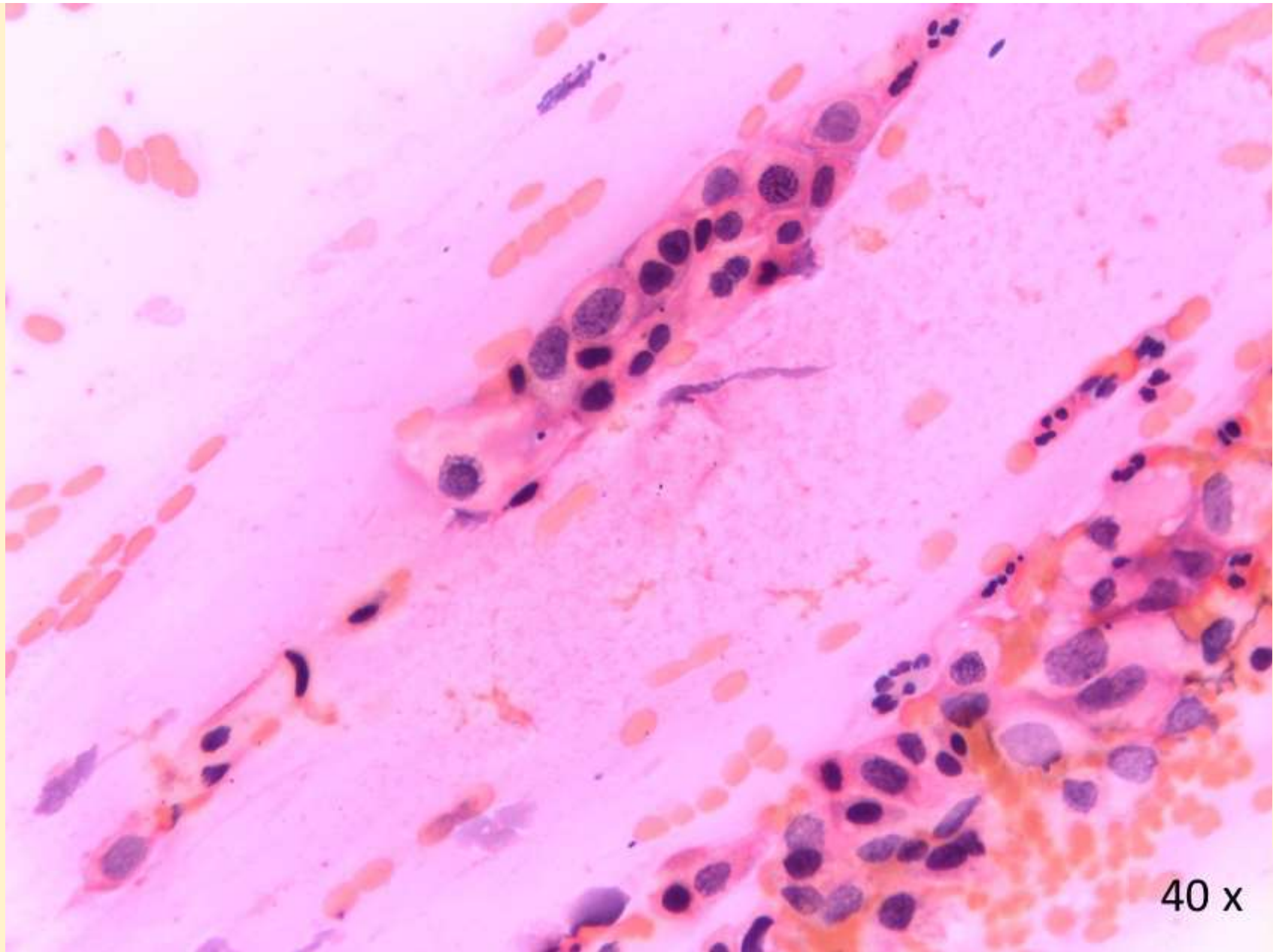

40 x



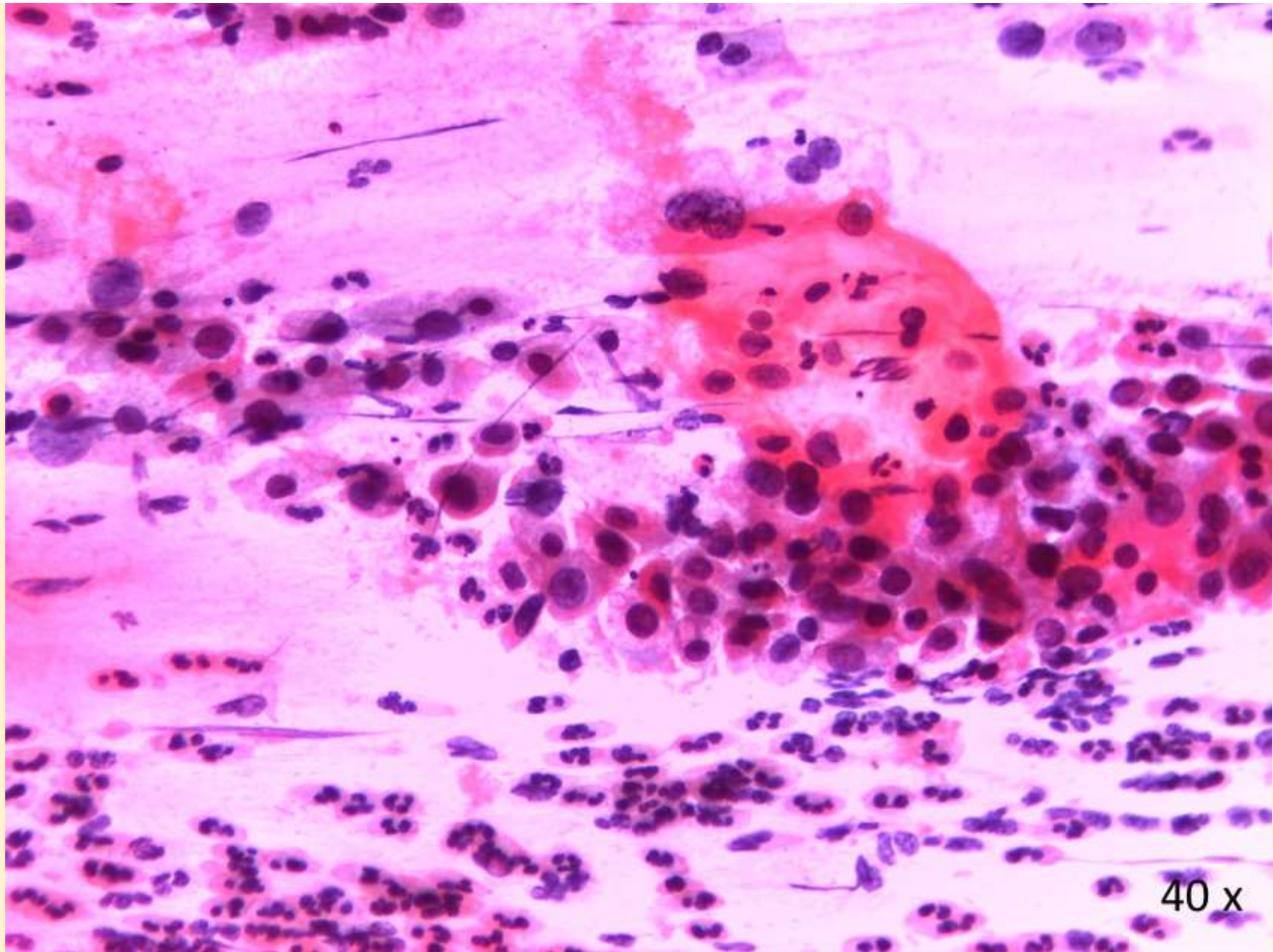

40 x

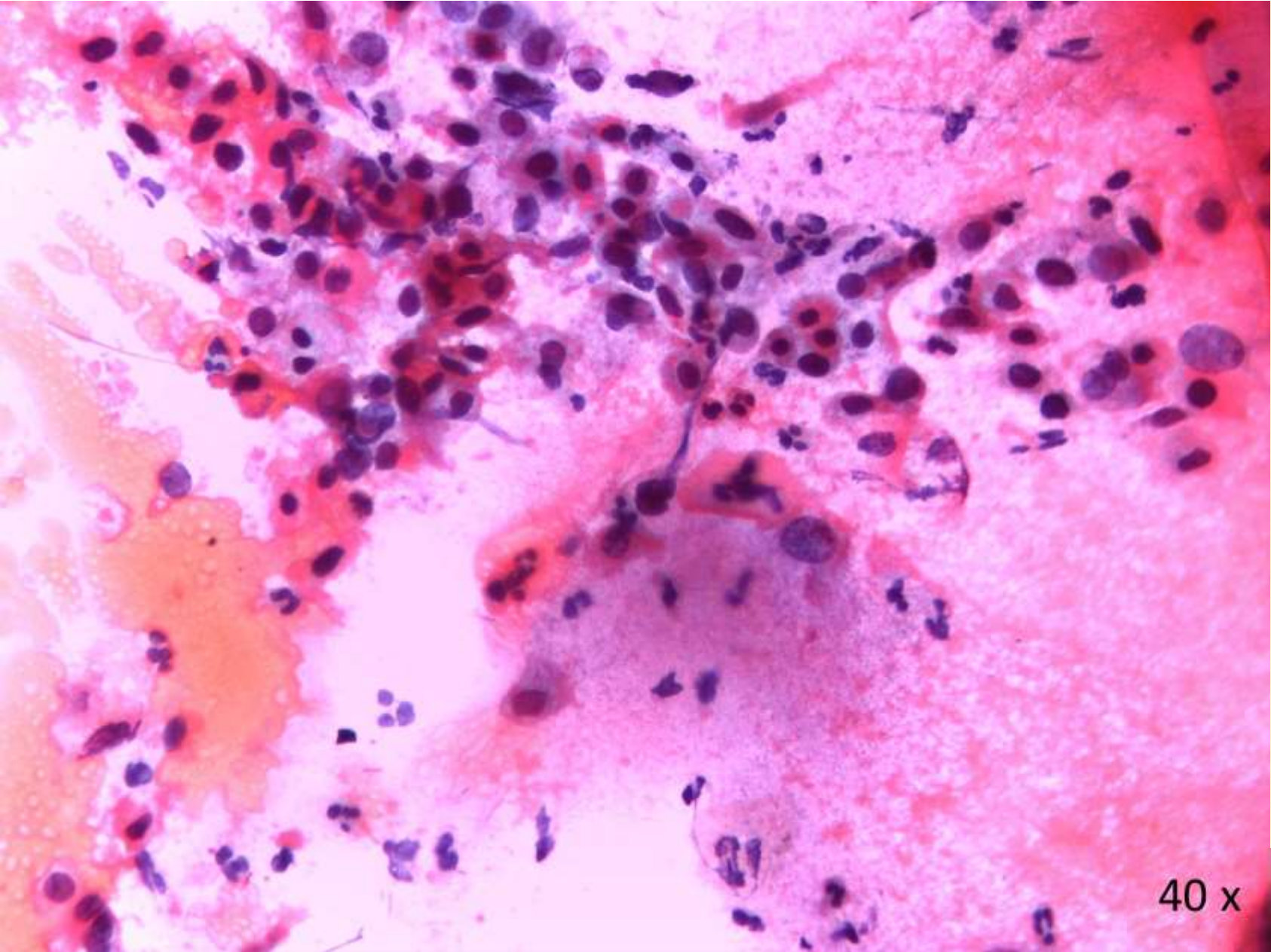

Fall 6

Klinik: Pat. 40 Jahre

Aktuell: /

Vorbefunde: HPV neg. vor 24 Monaten



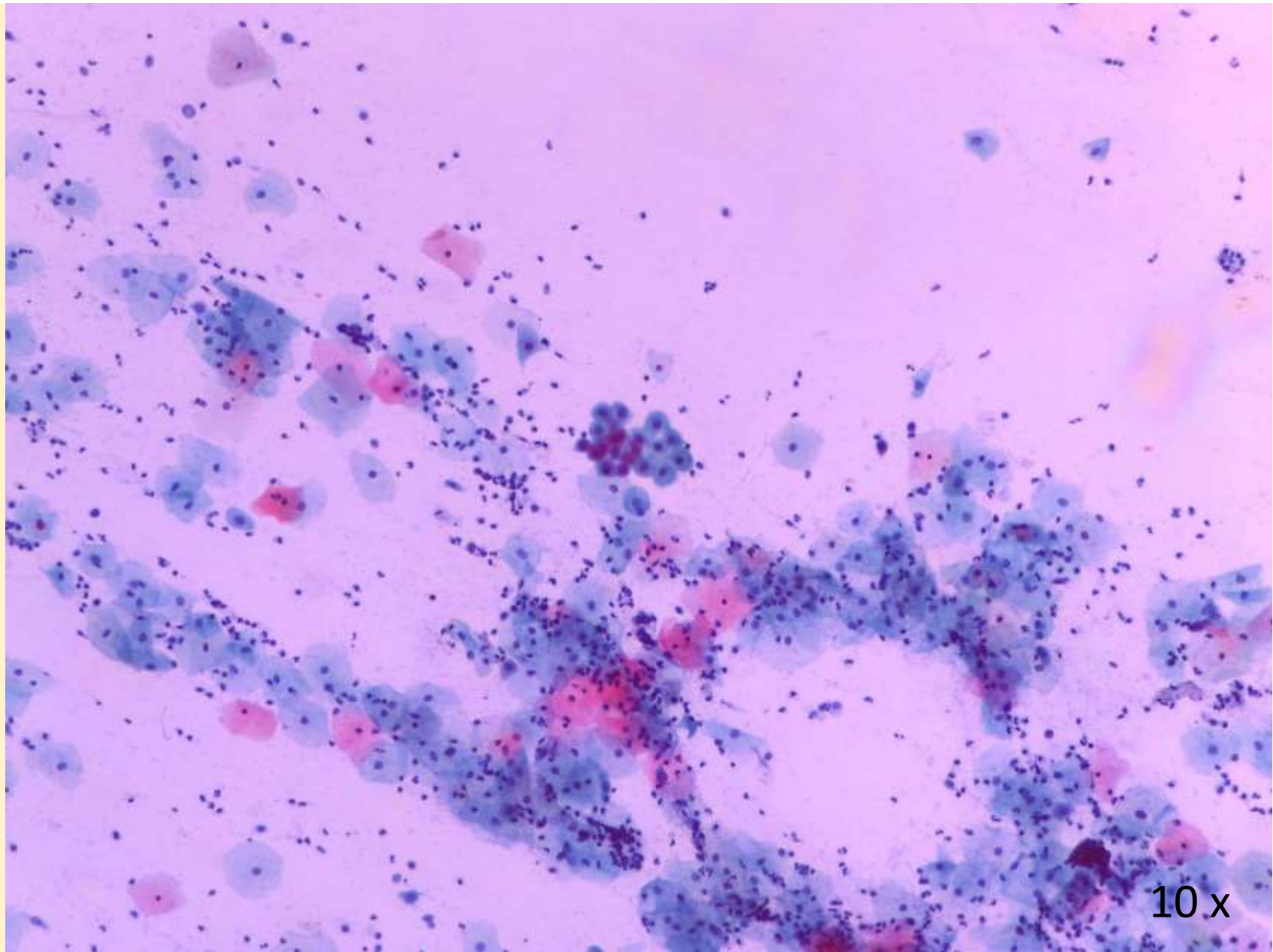

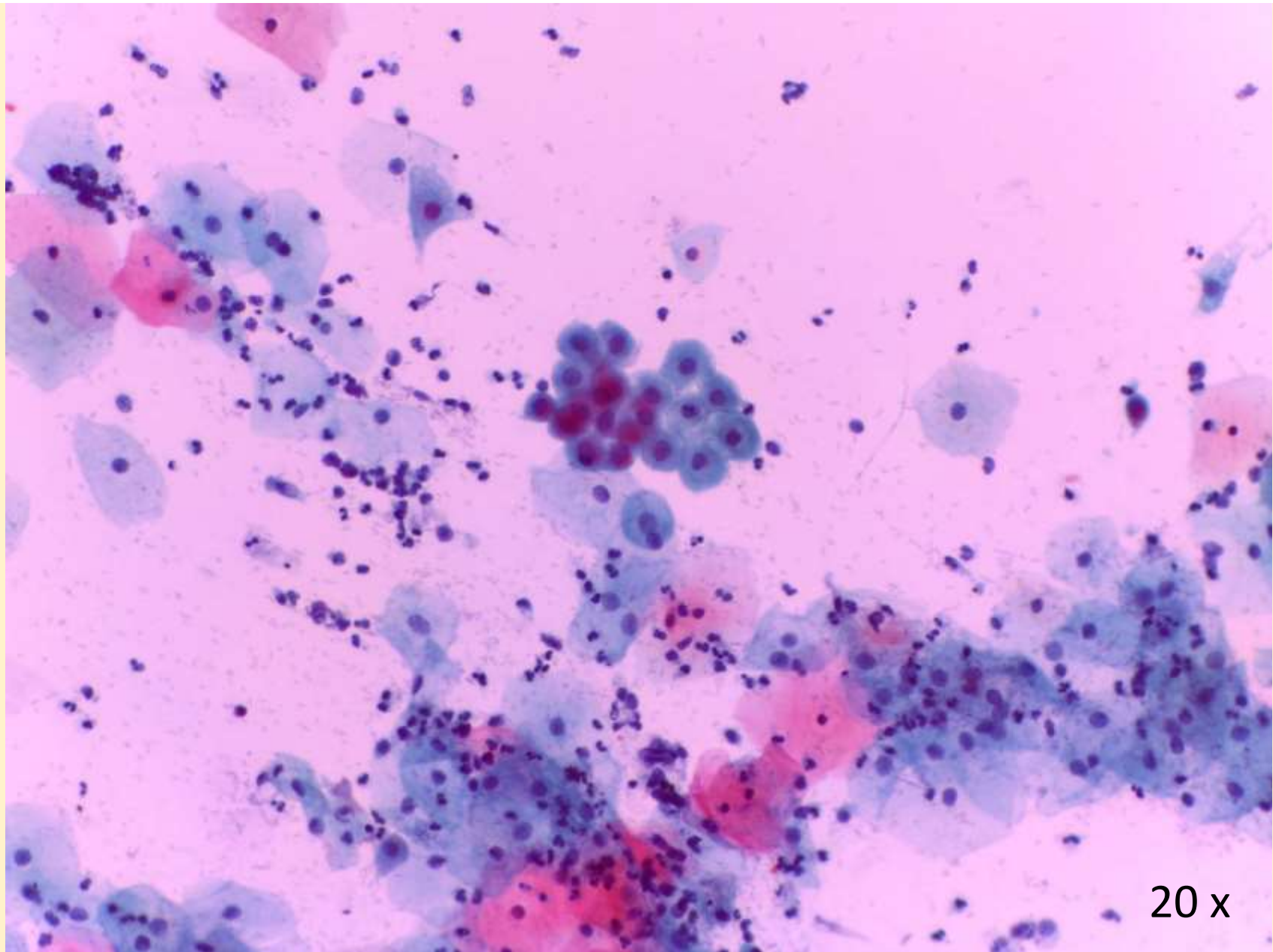

20 x

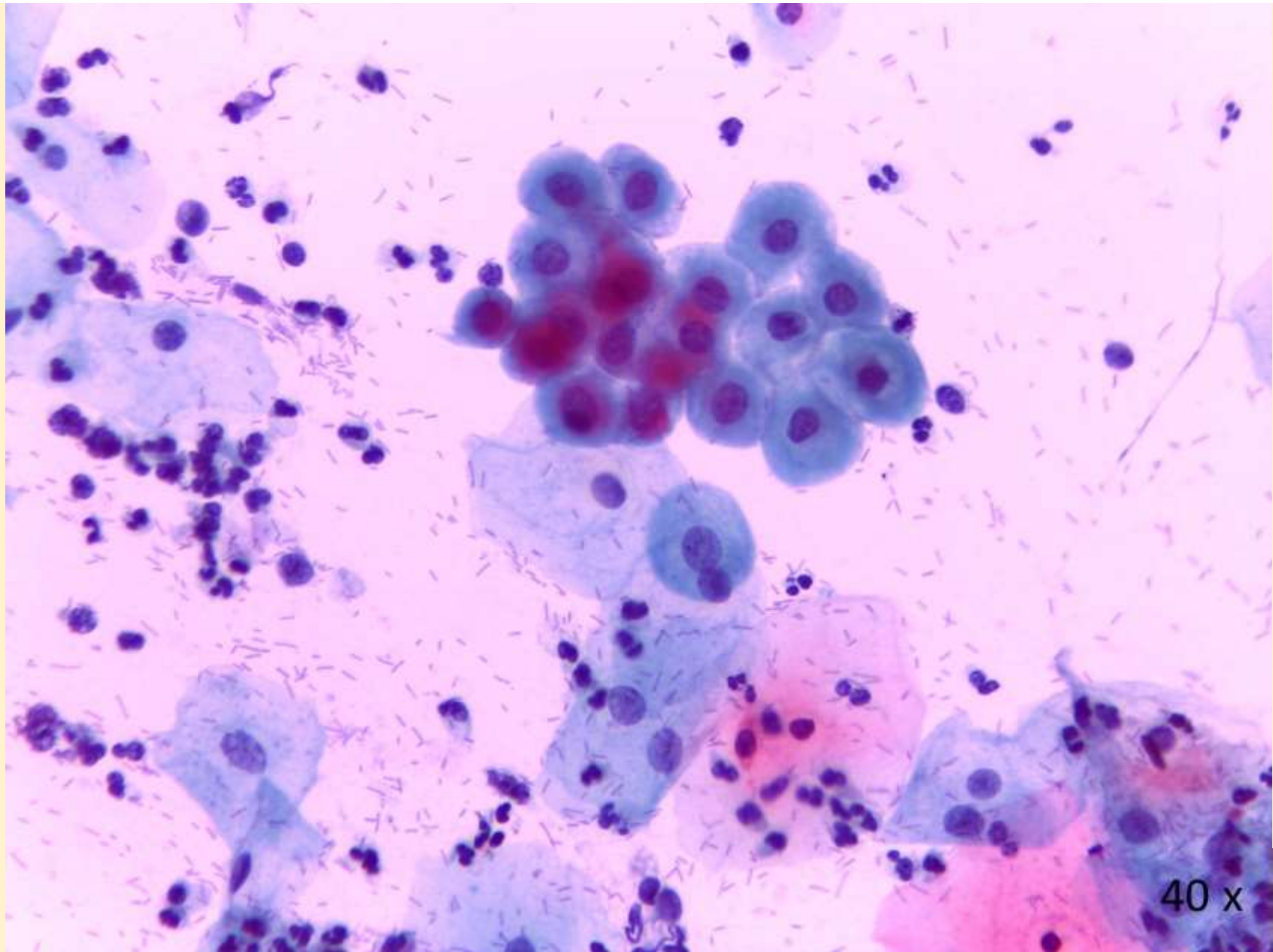

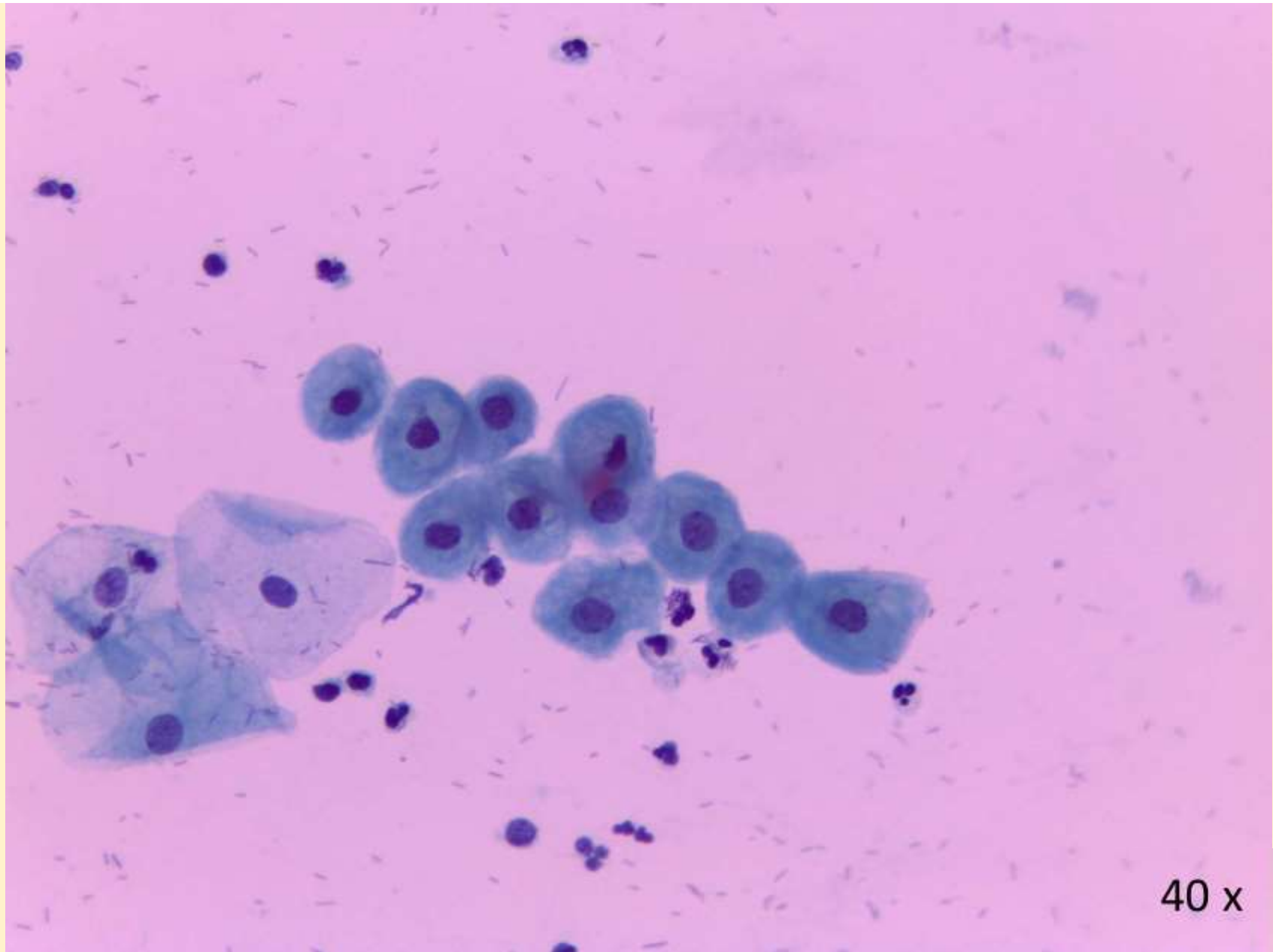

40 x



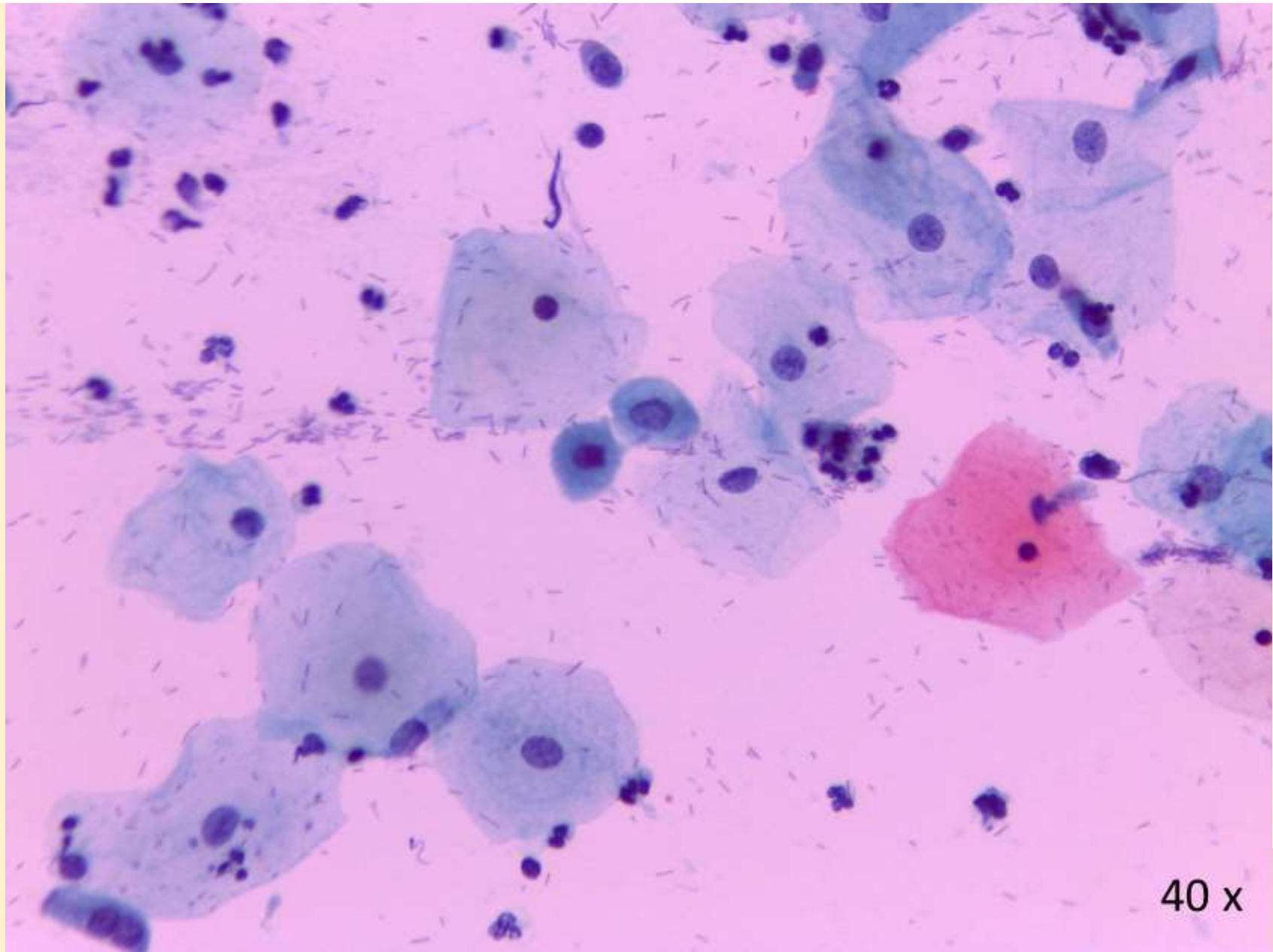

40 x



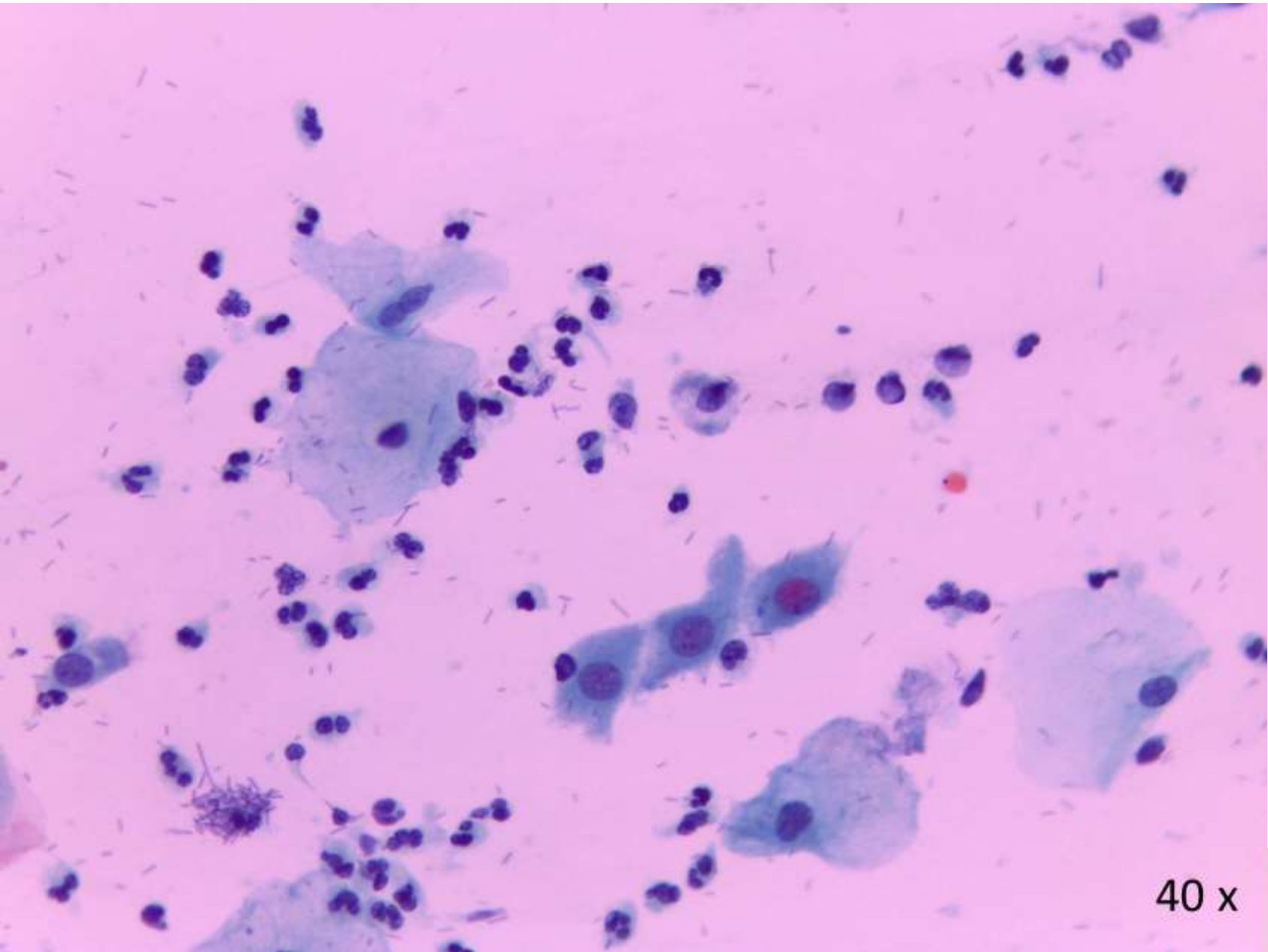

40 x



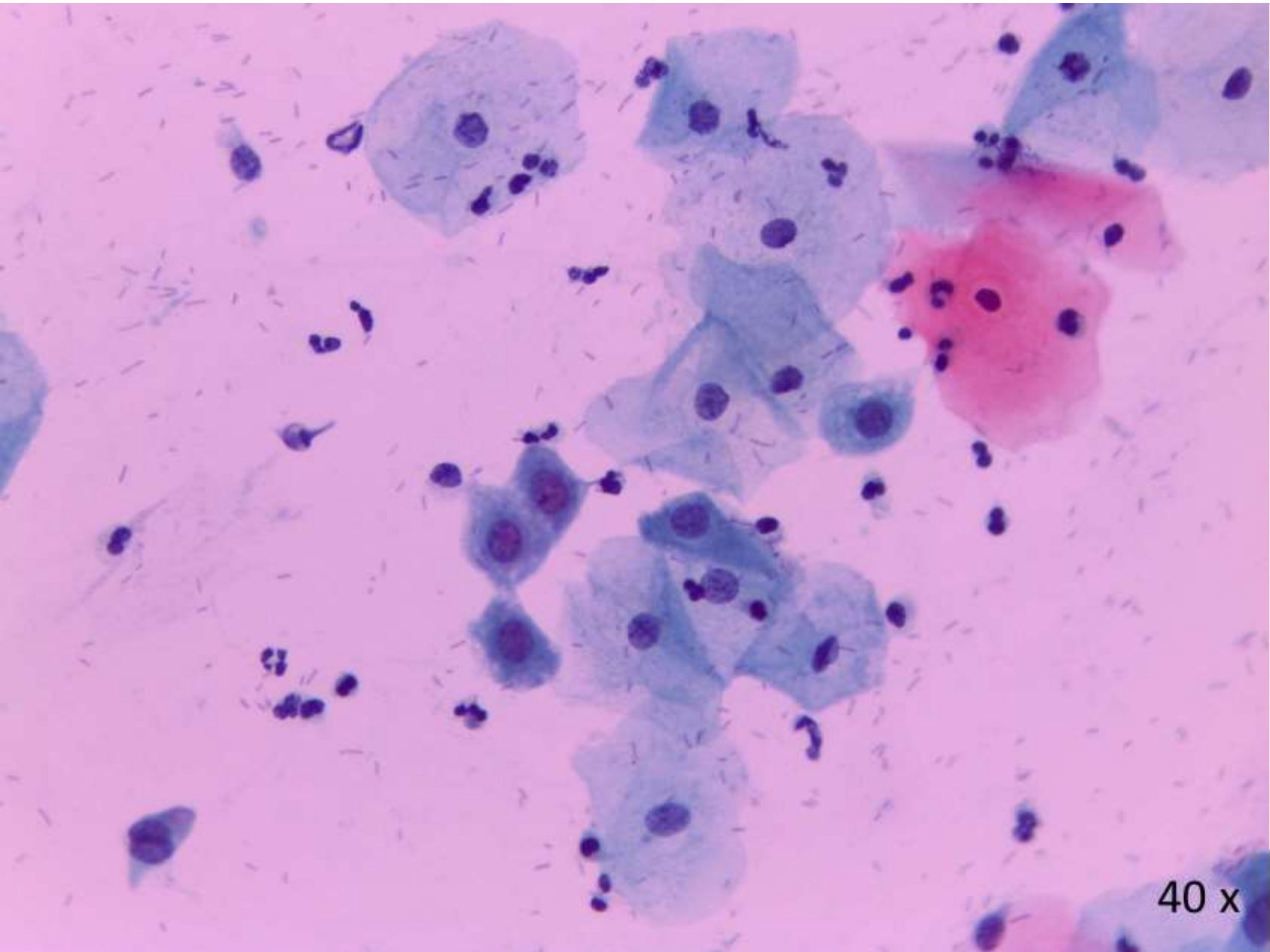

40 x



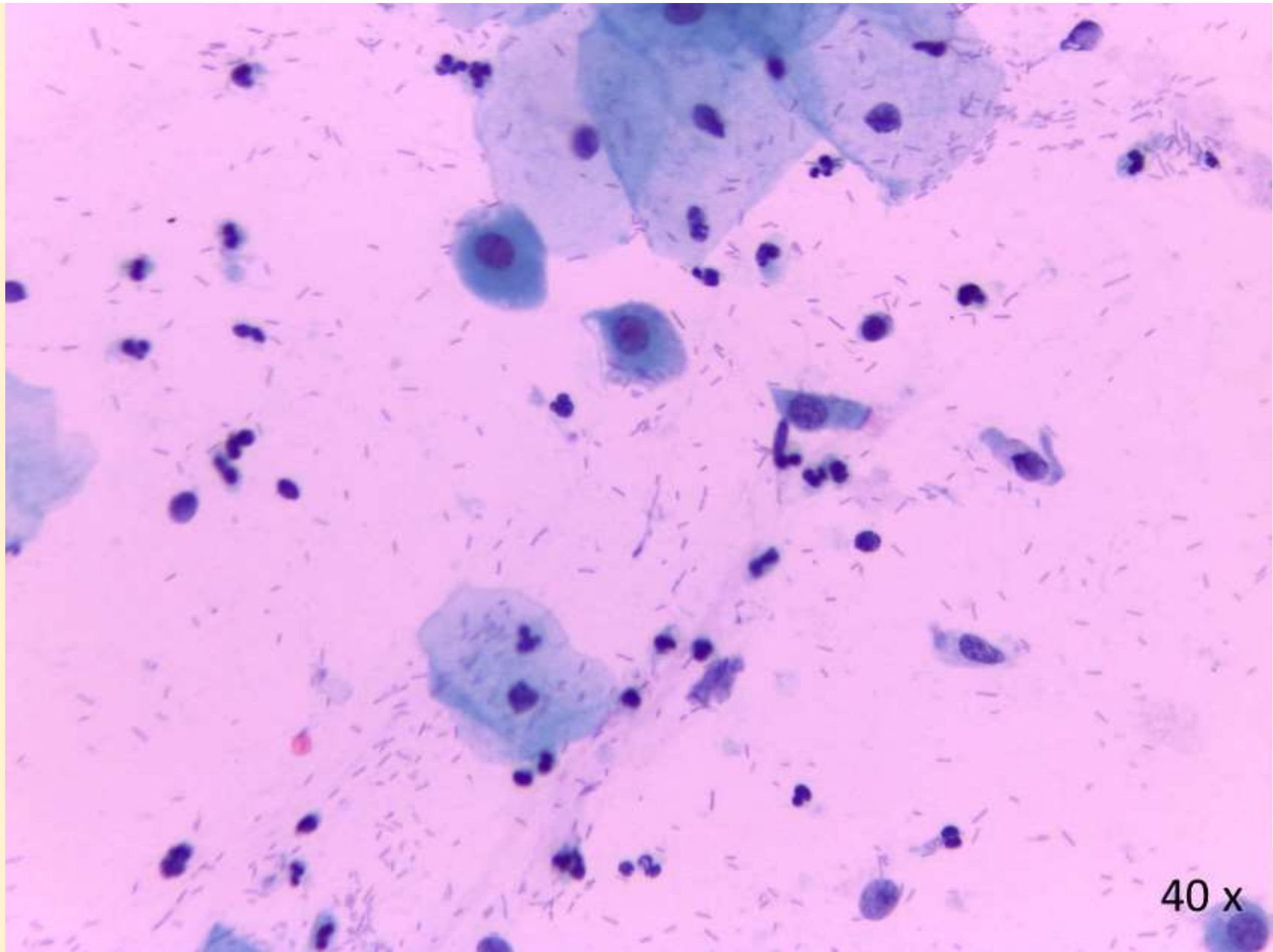

40 x



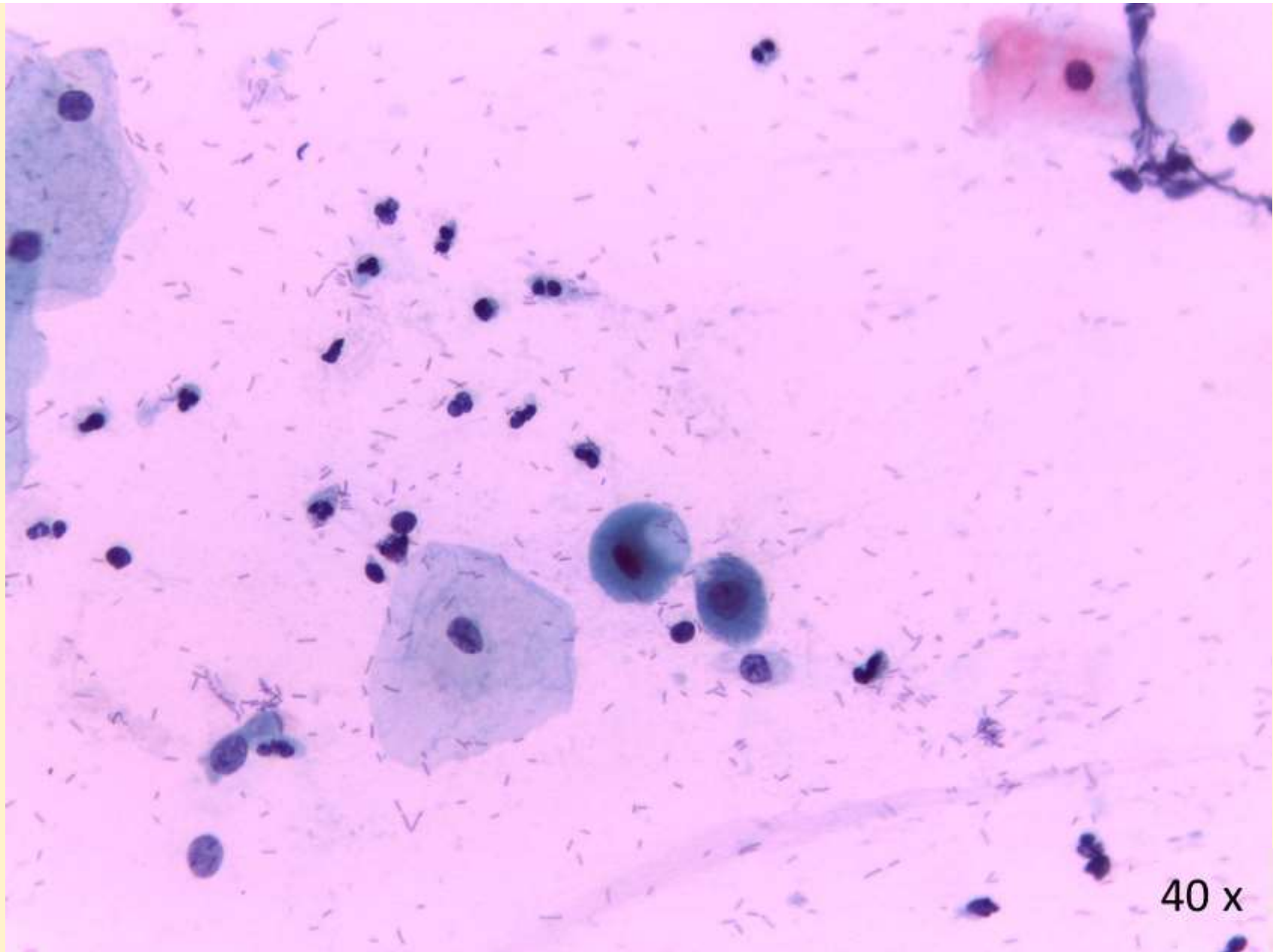

40 x



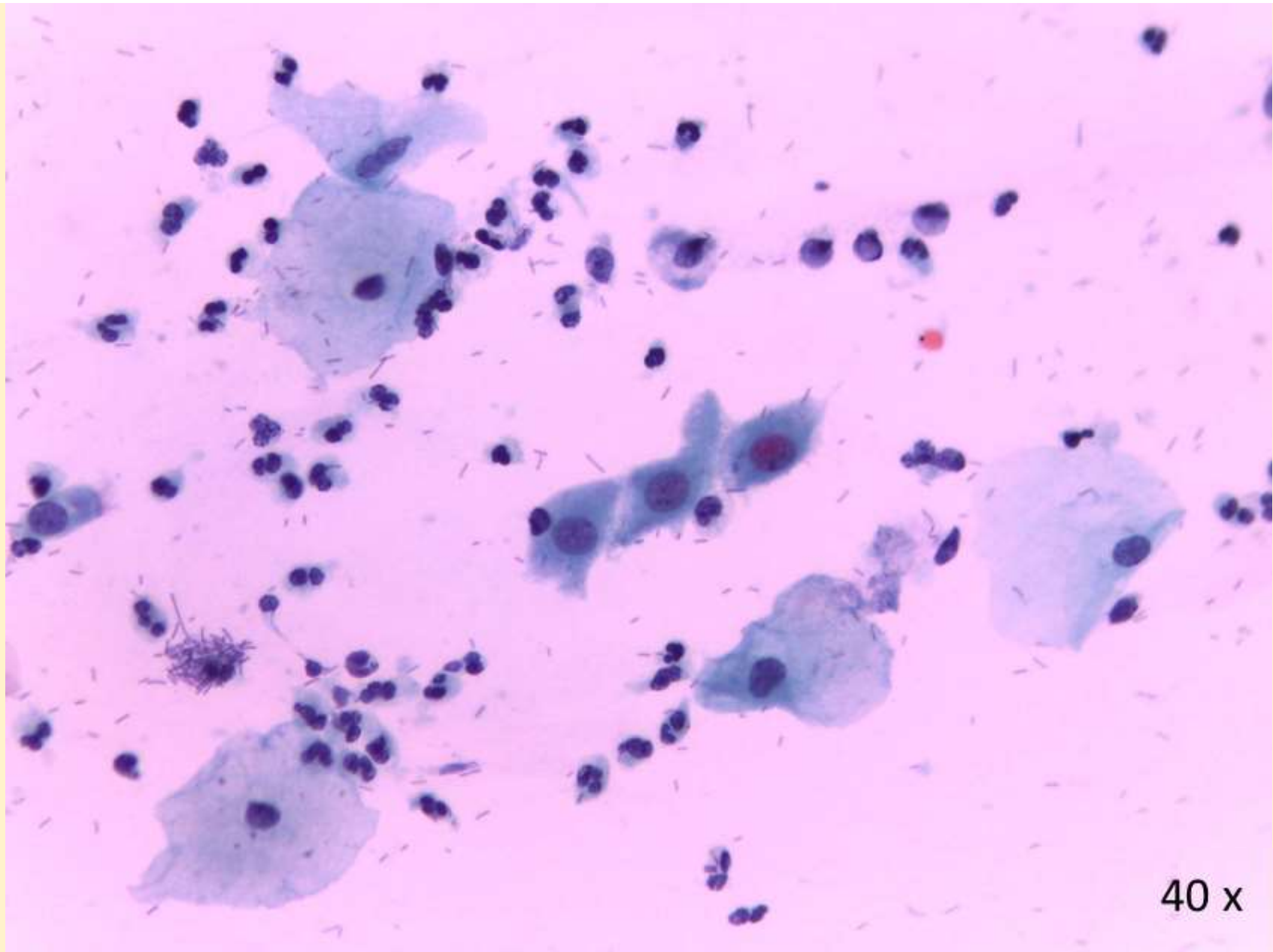

40 x



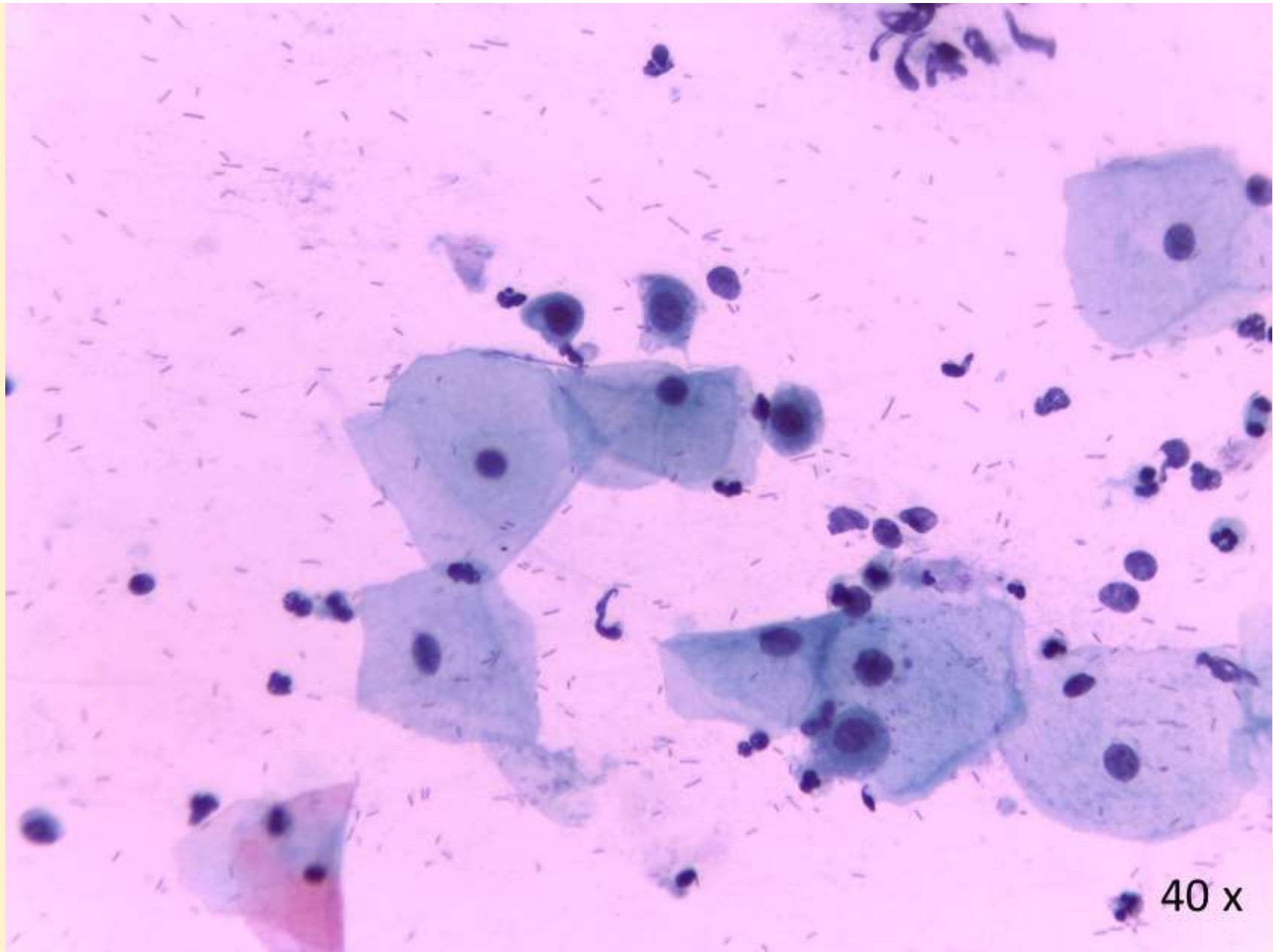

40 x



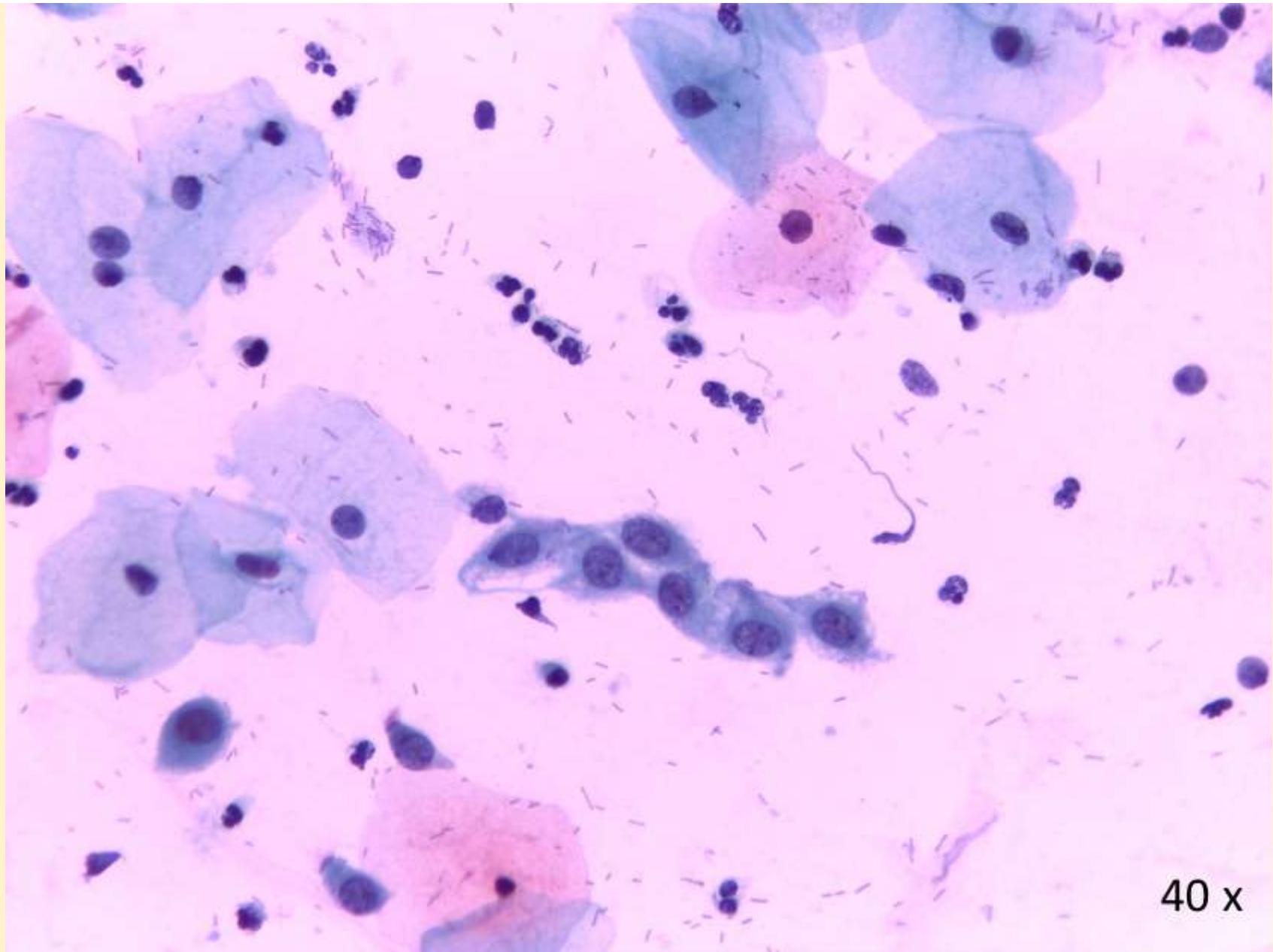

40 x

Fall 7

Klinik:

Pat. 91 Jahre

Aktuell:

/

Vorbefund:

HPV neg. vor 24 Monaten

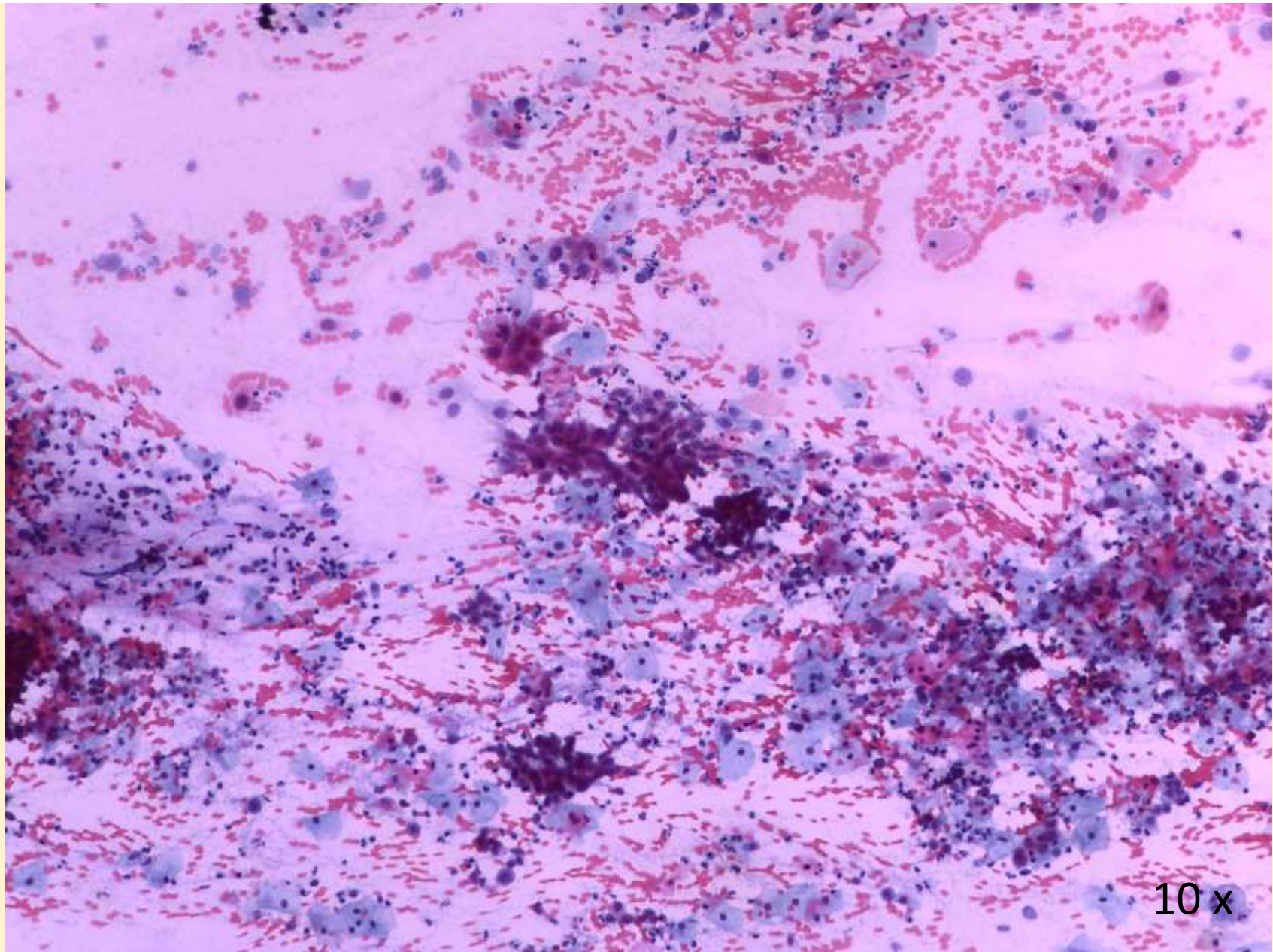

10 x



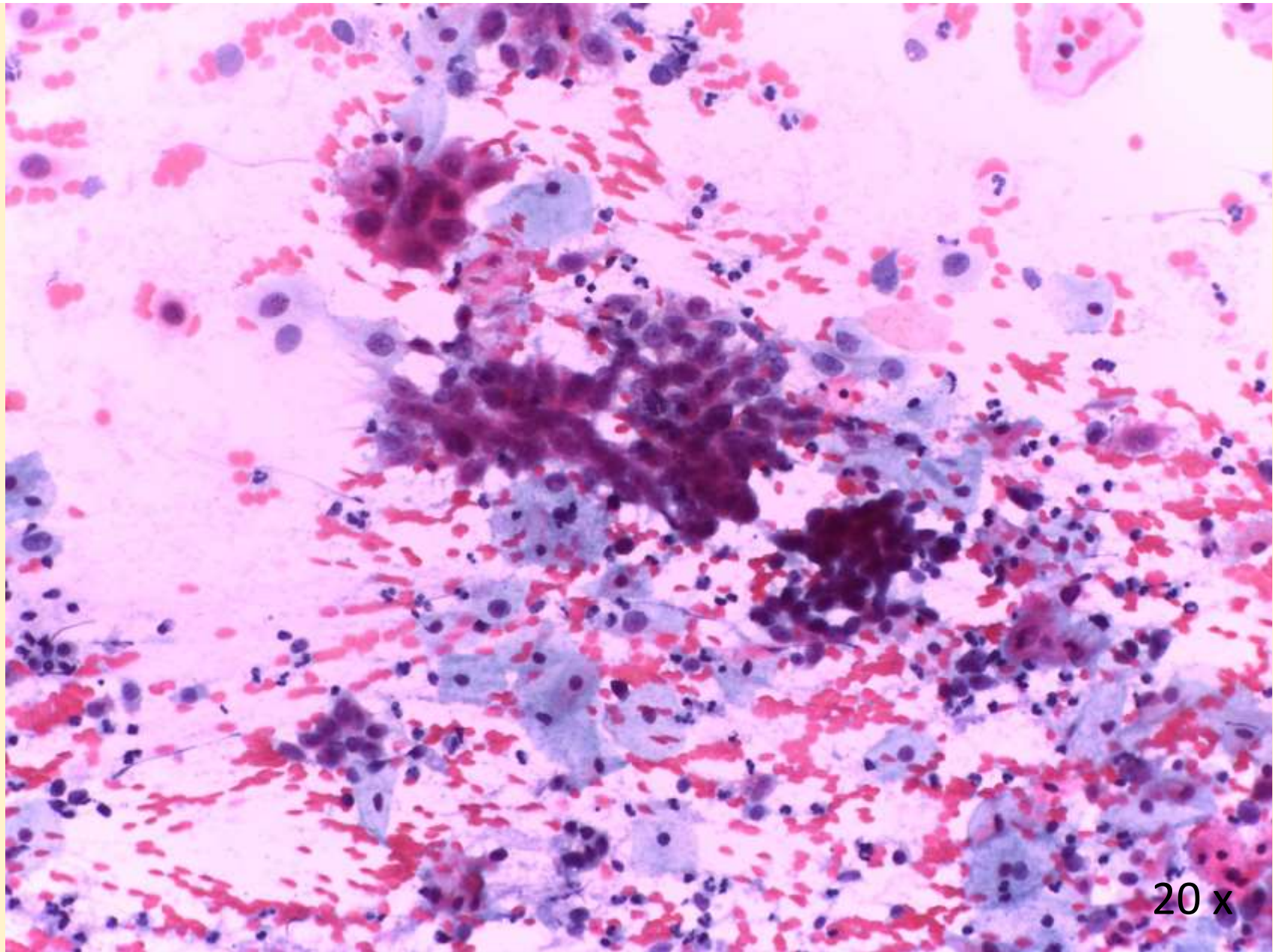

20 x

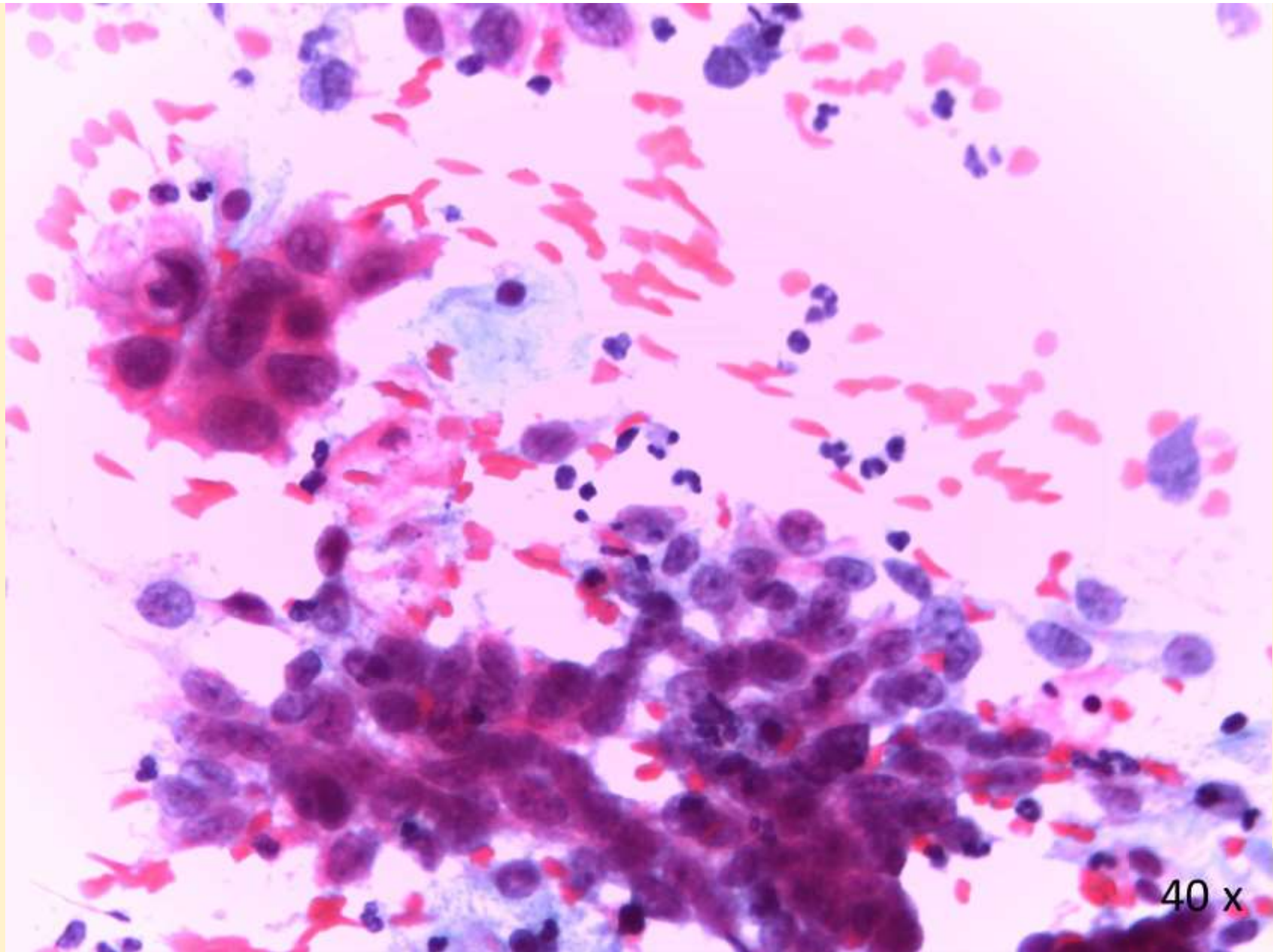

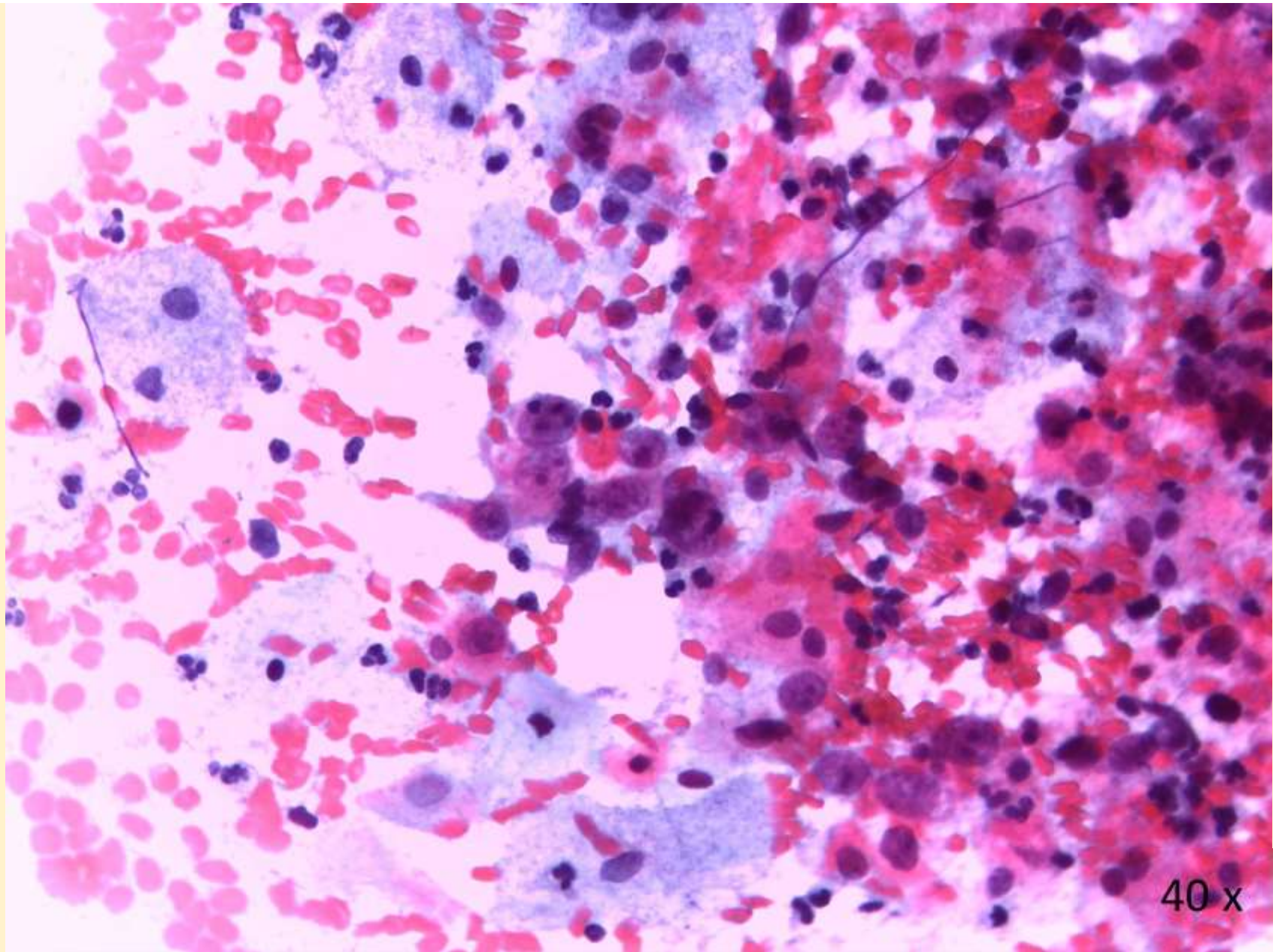

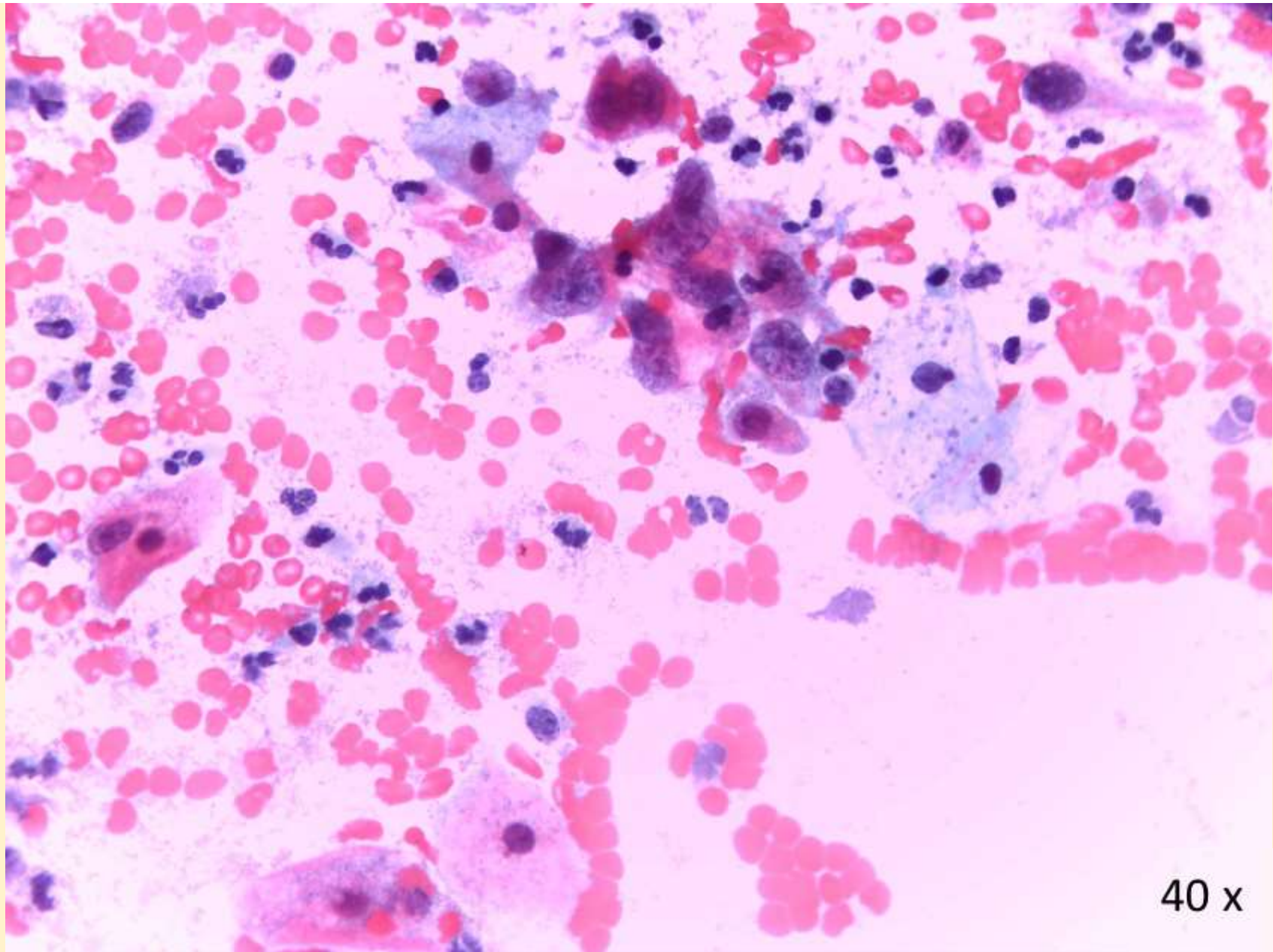

40 x

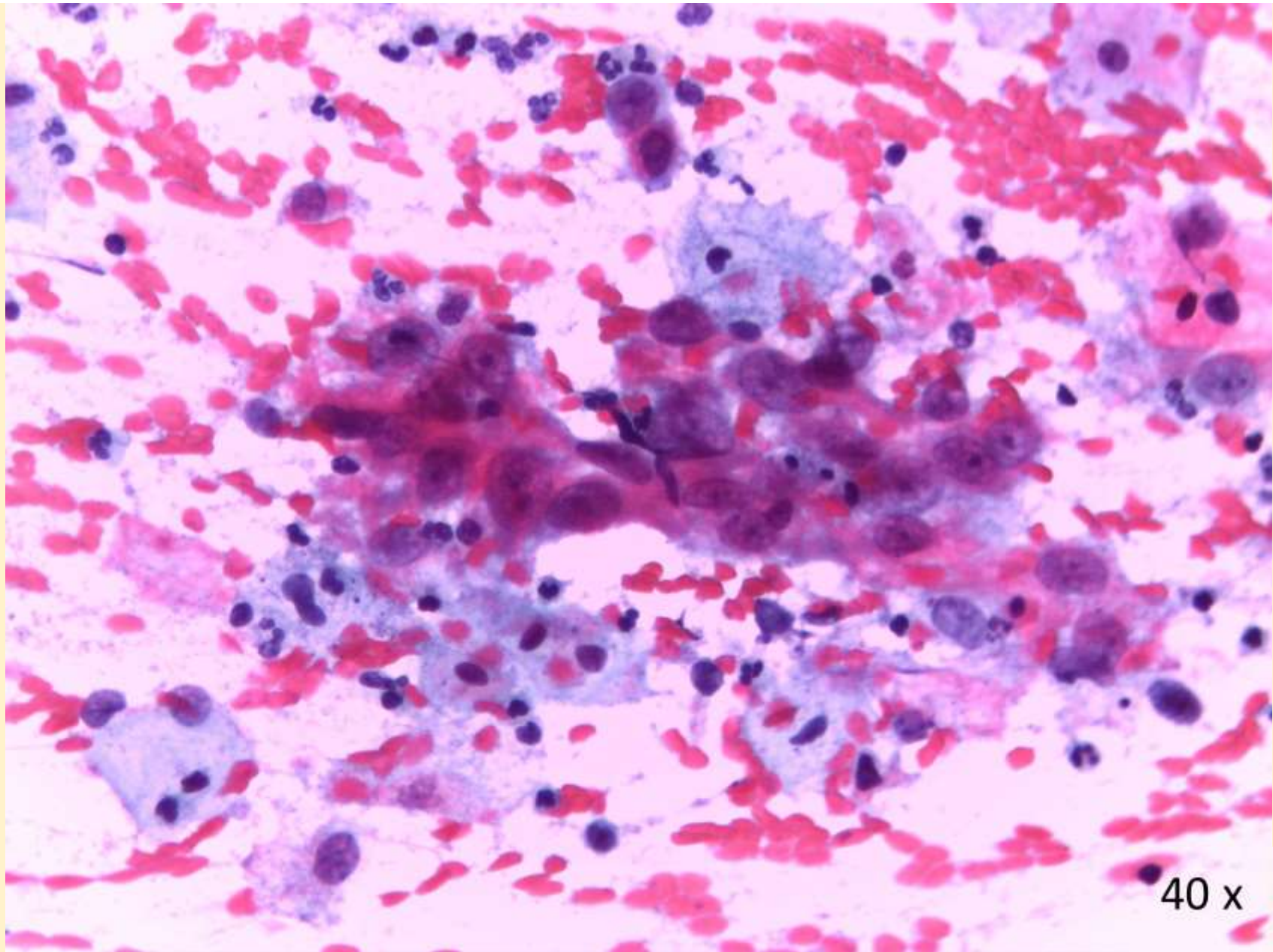

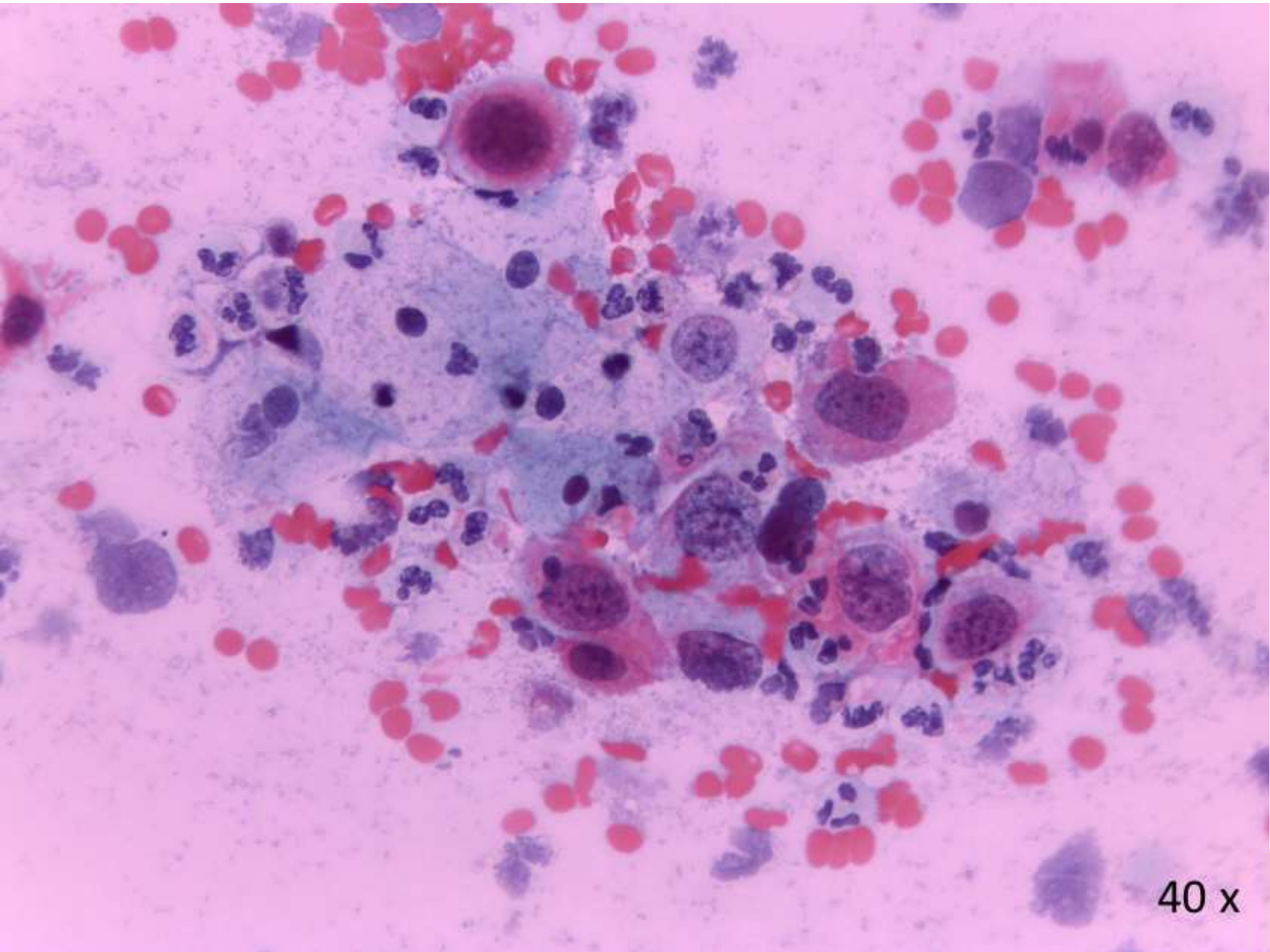

40 x



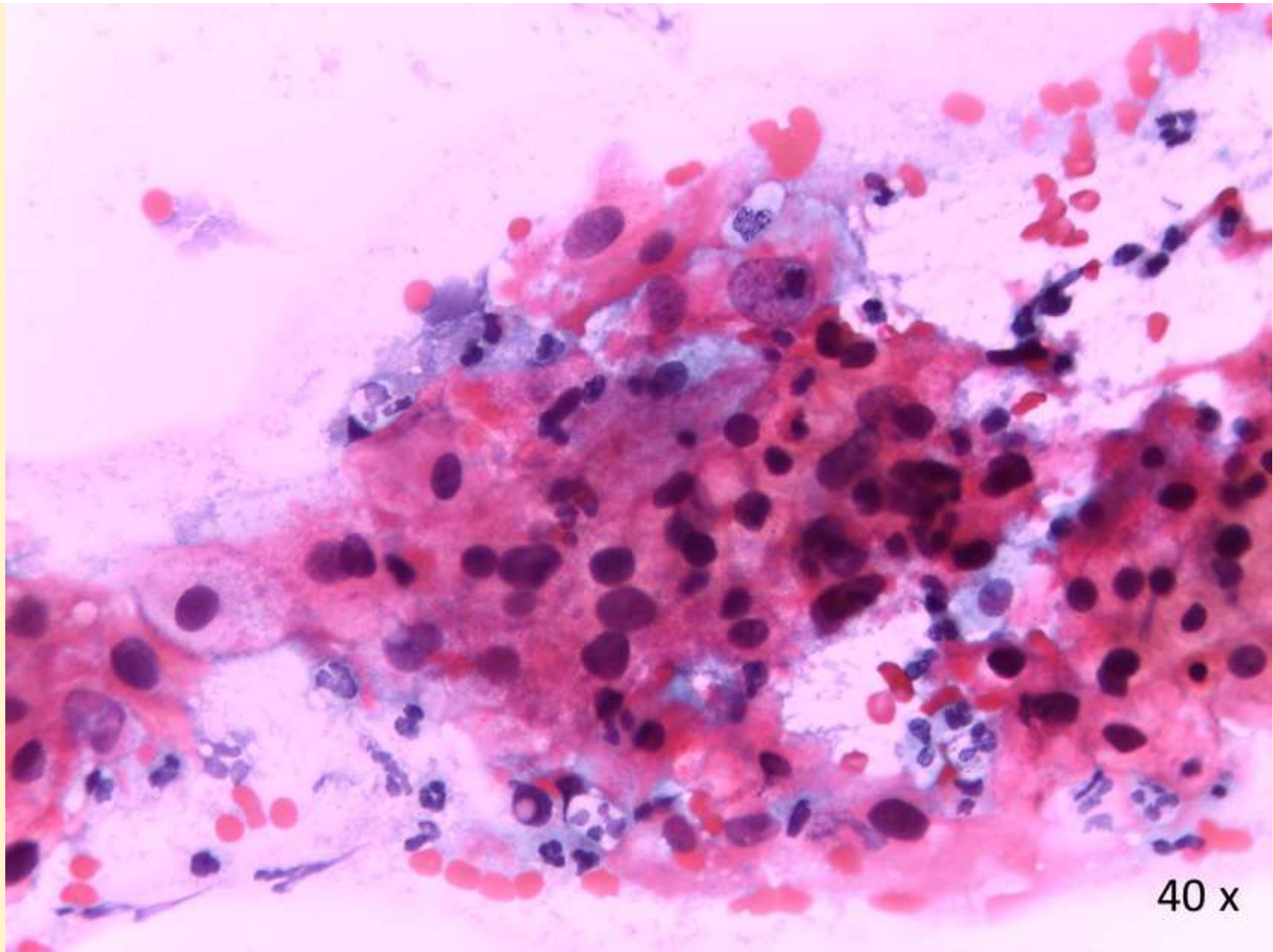

40 x



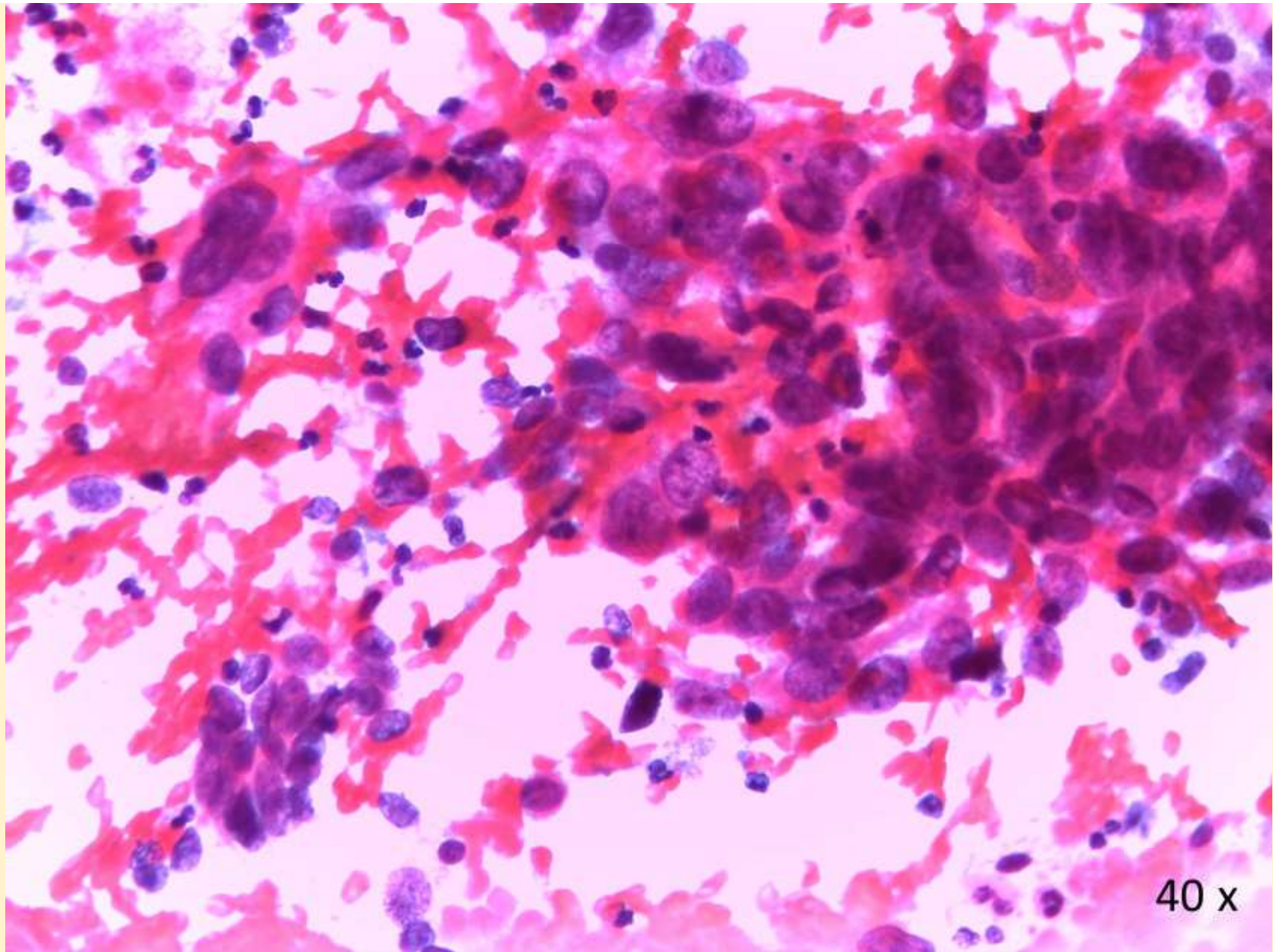

40 x



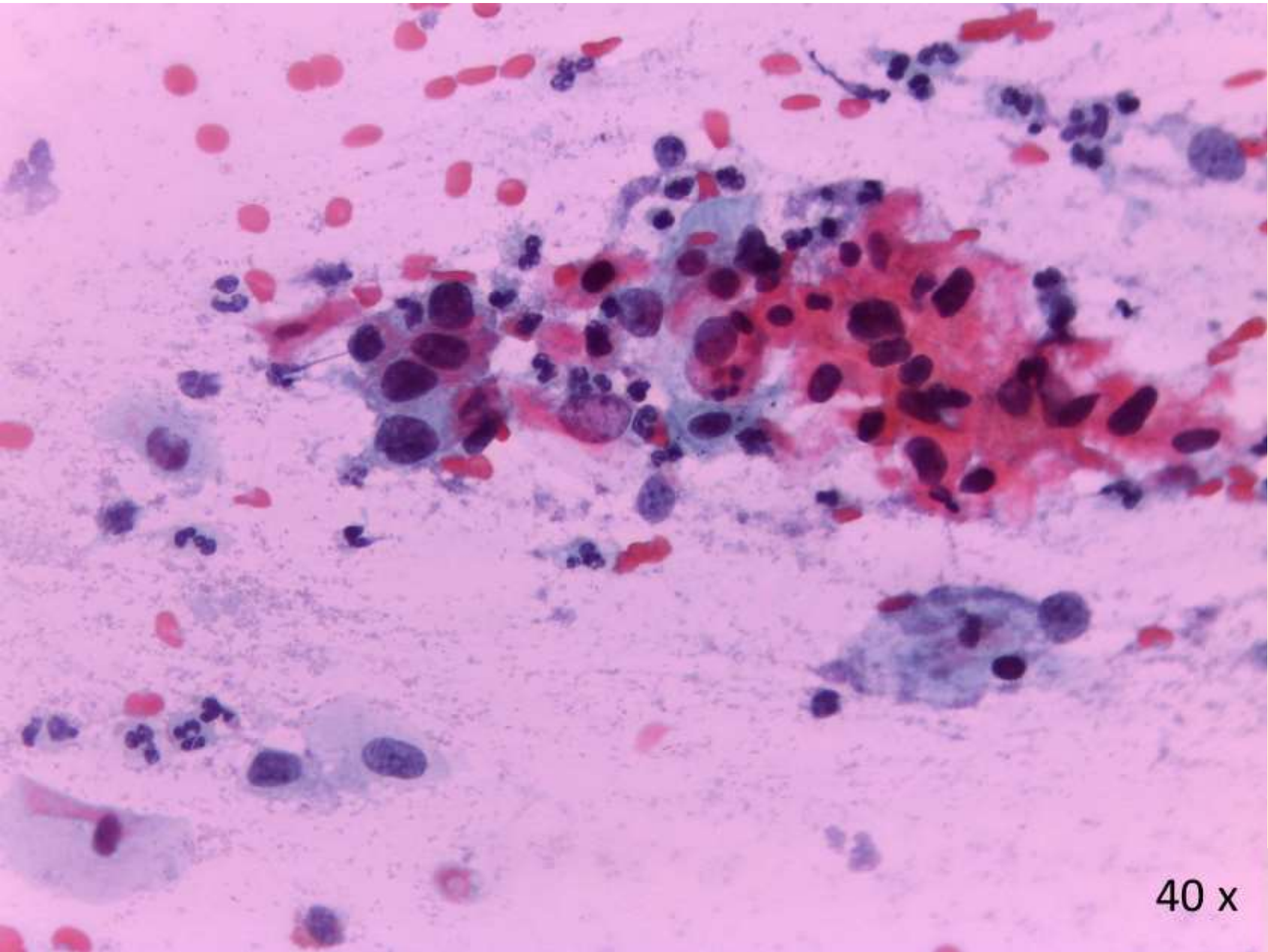

40 x



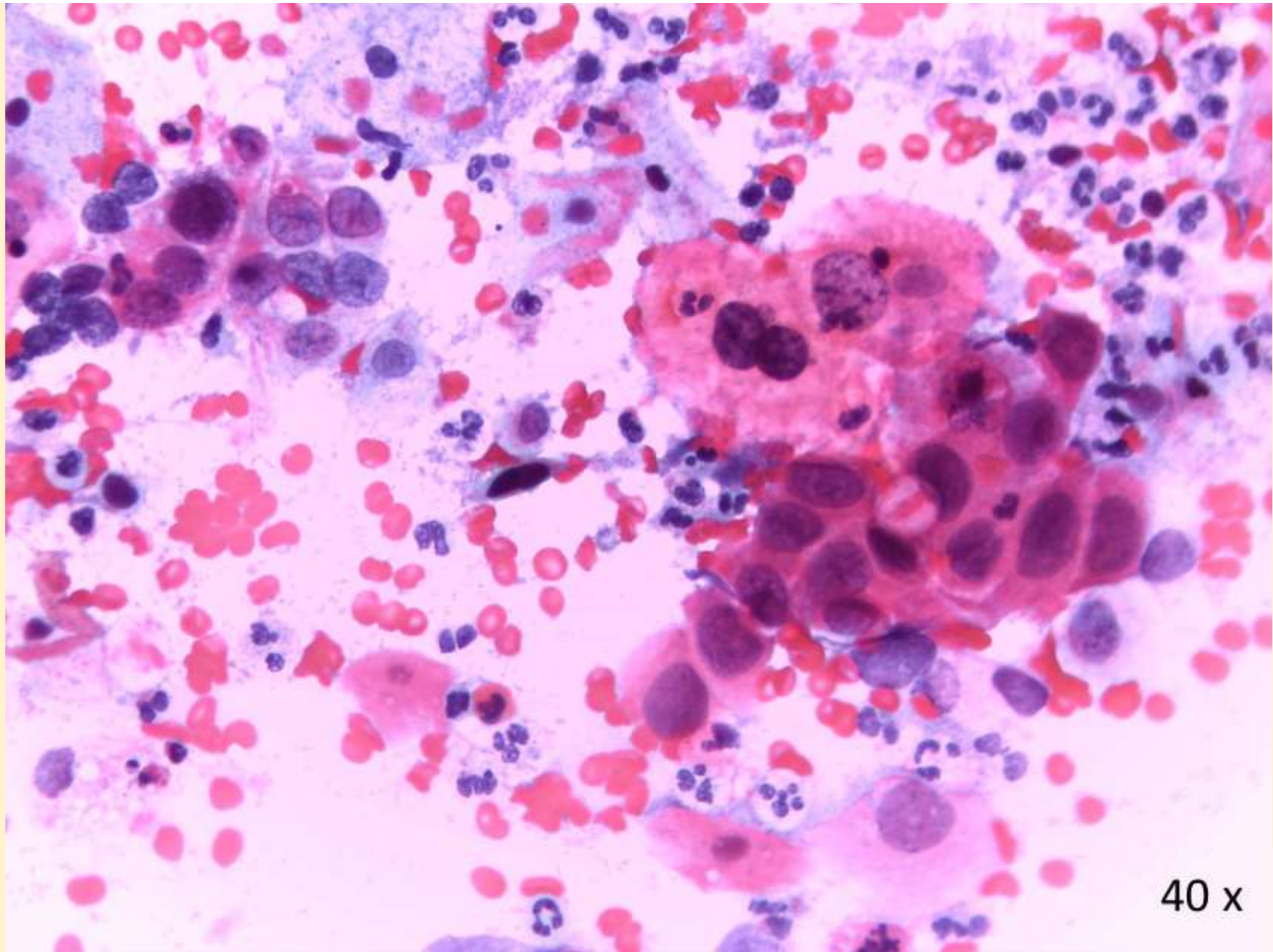

40 x



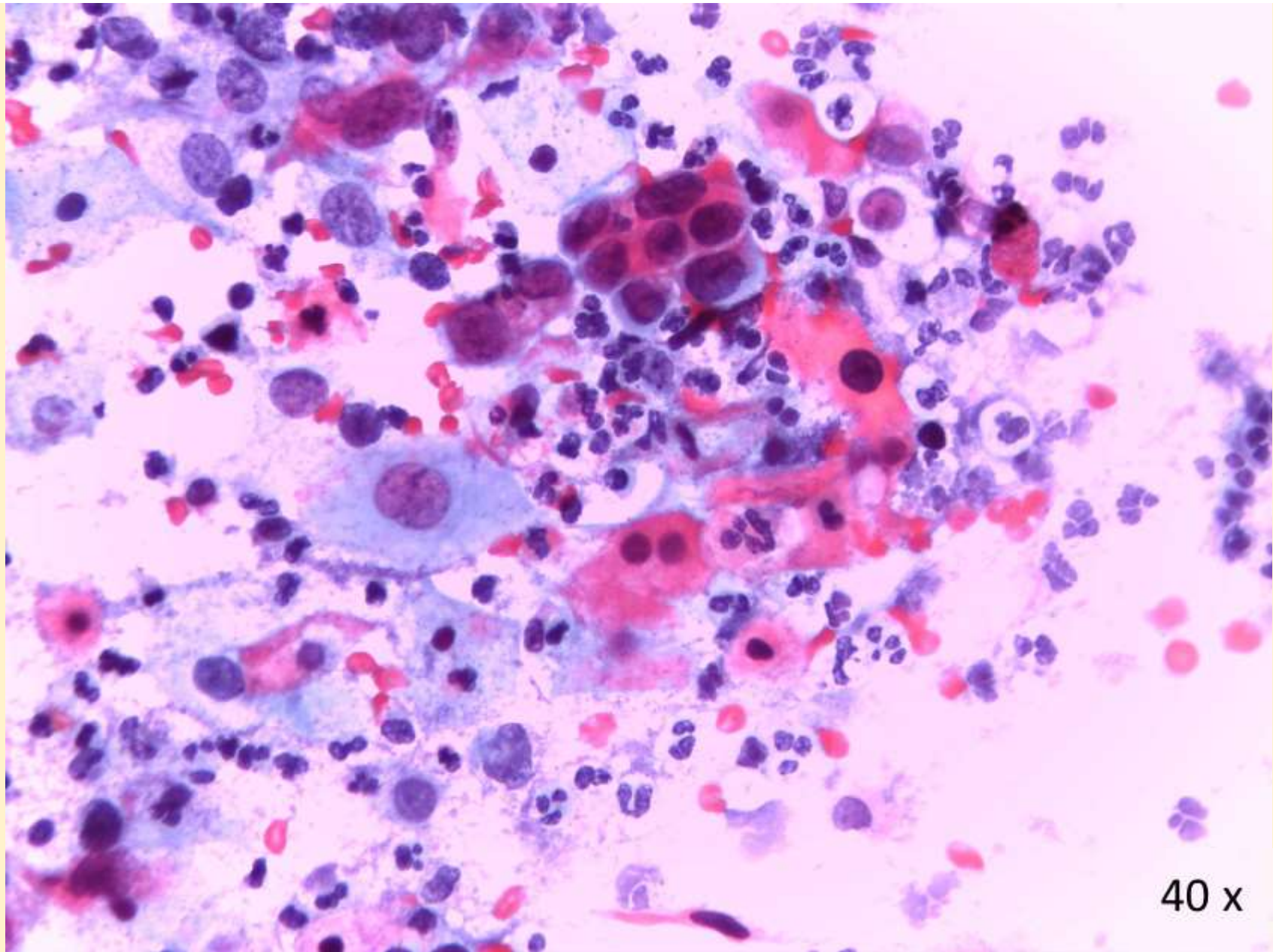

40 x

Fall 8

Klinik: Pat. 47 Jahre

Aktuell: HPV neg.

Vorbefund: CIN I 2016



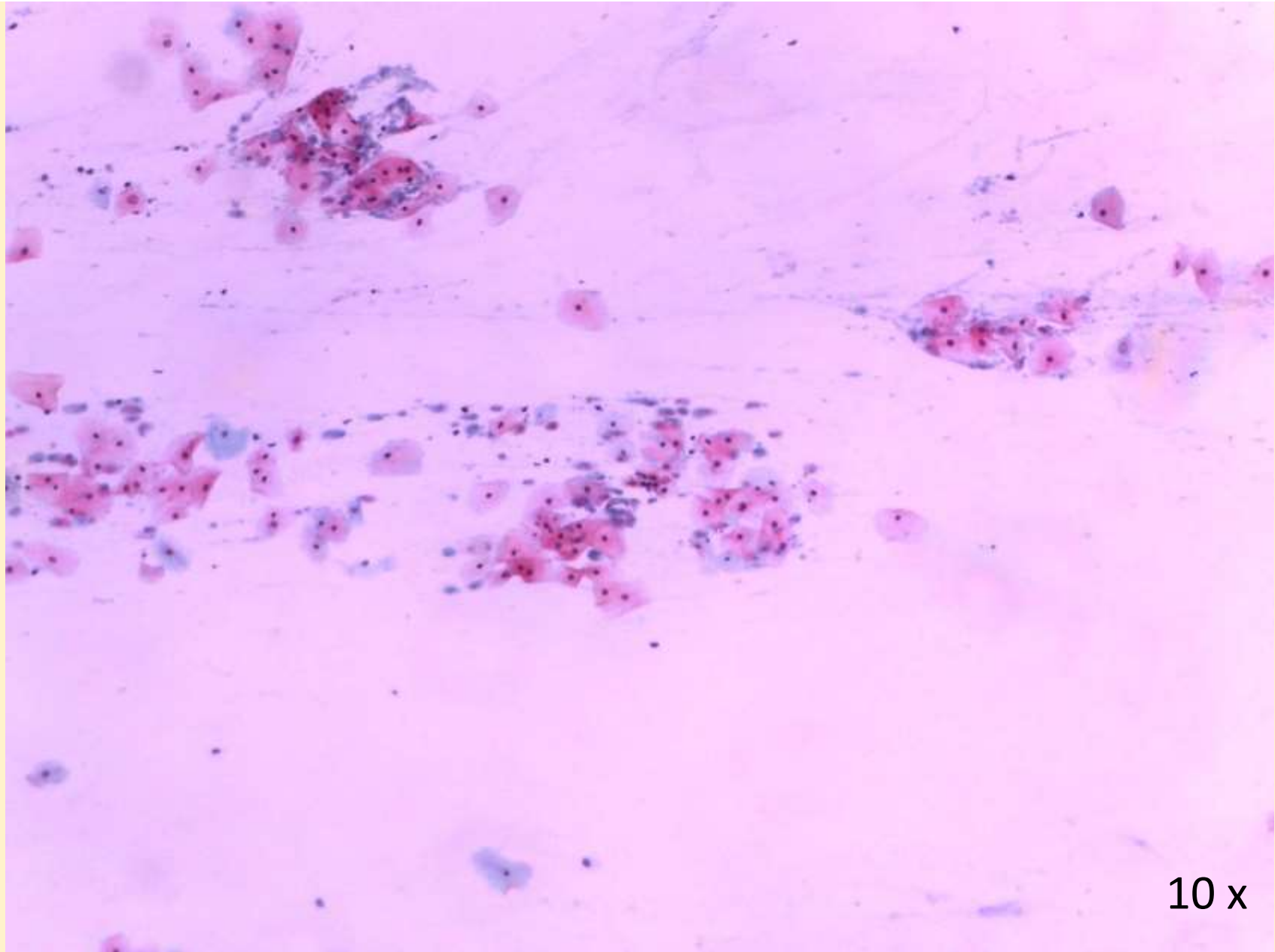

10 x



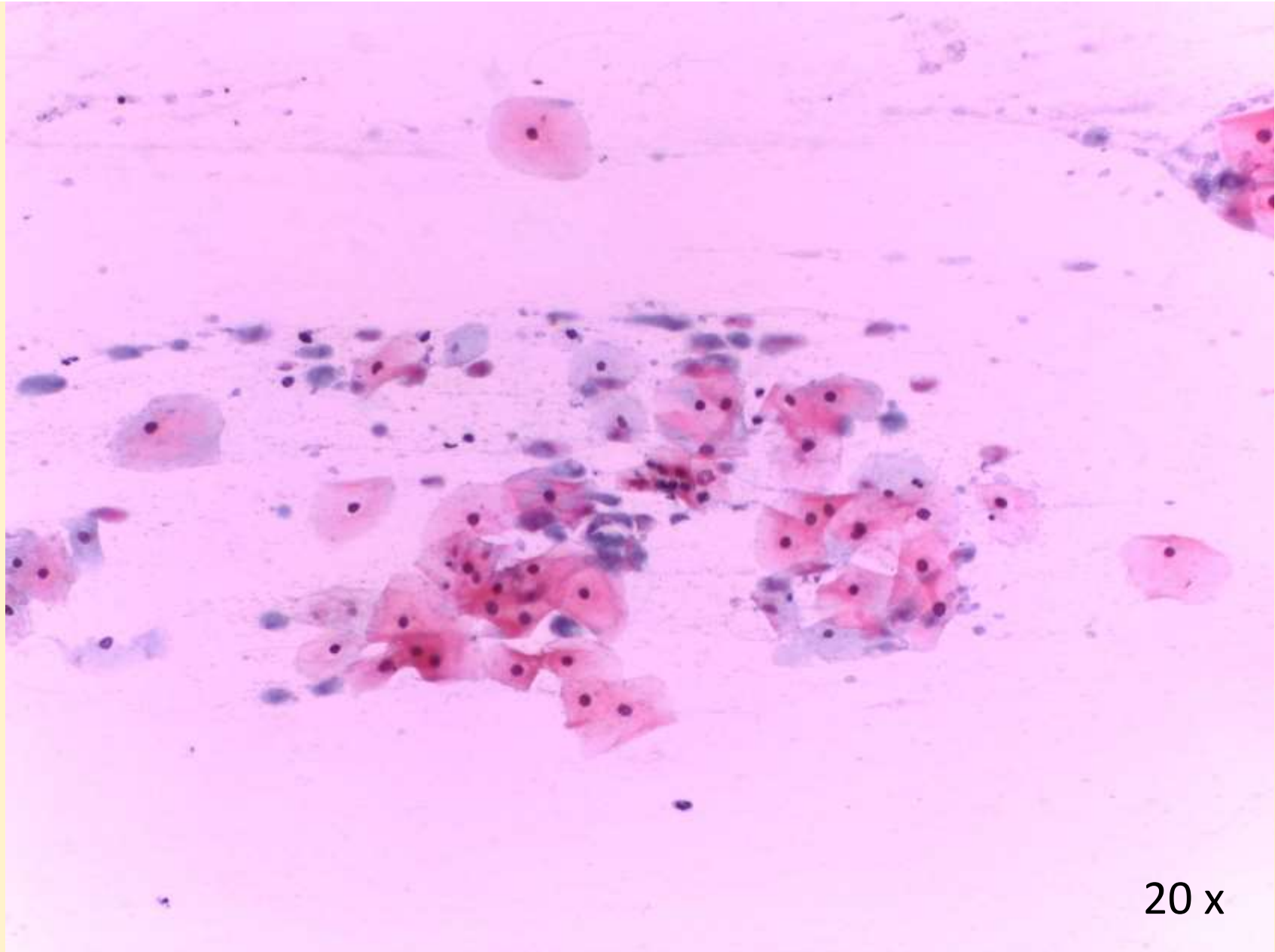

20 x



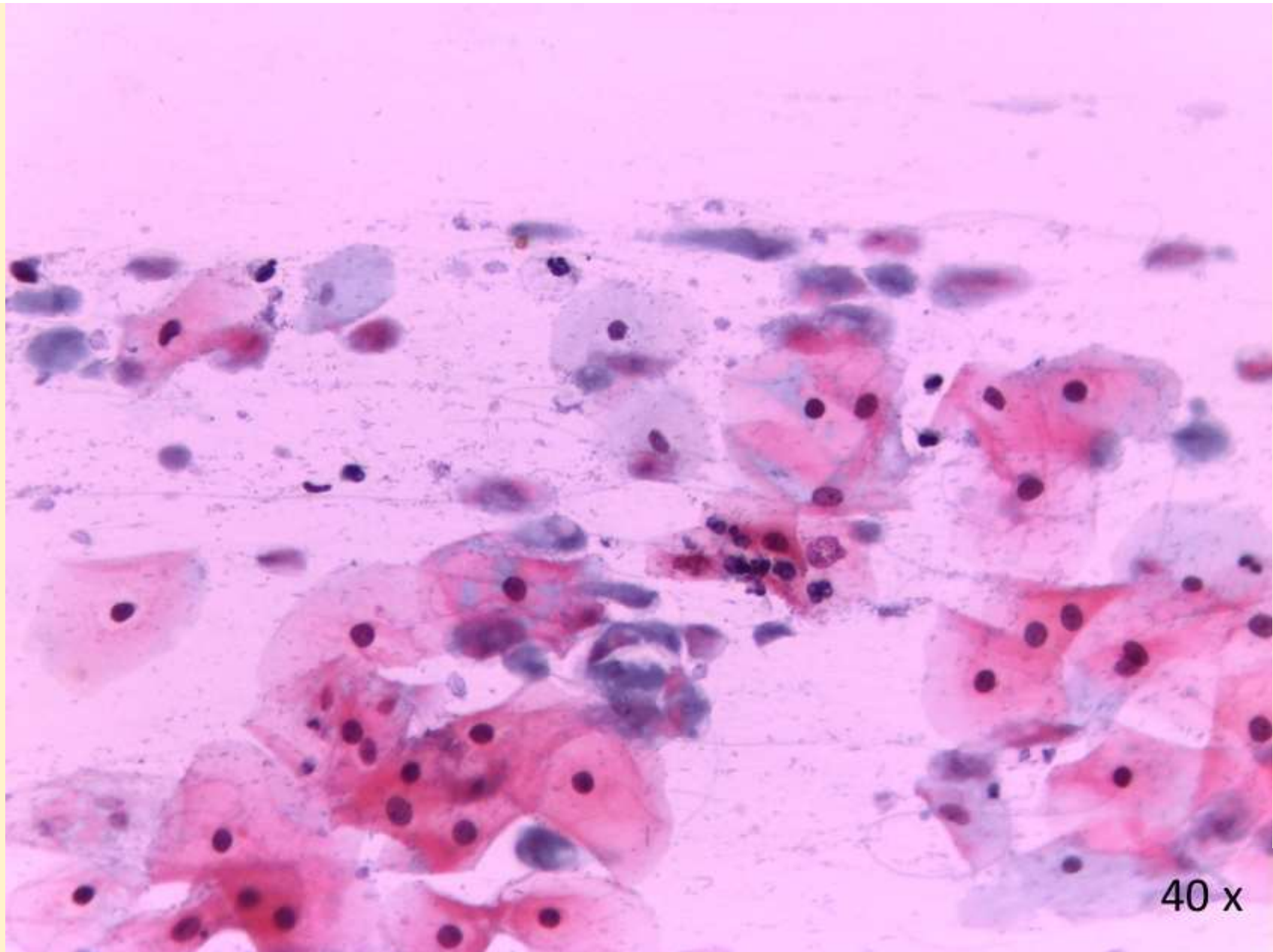

40 x



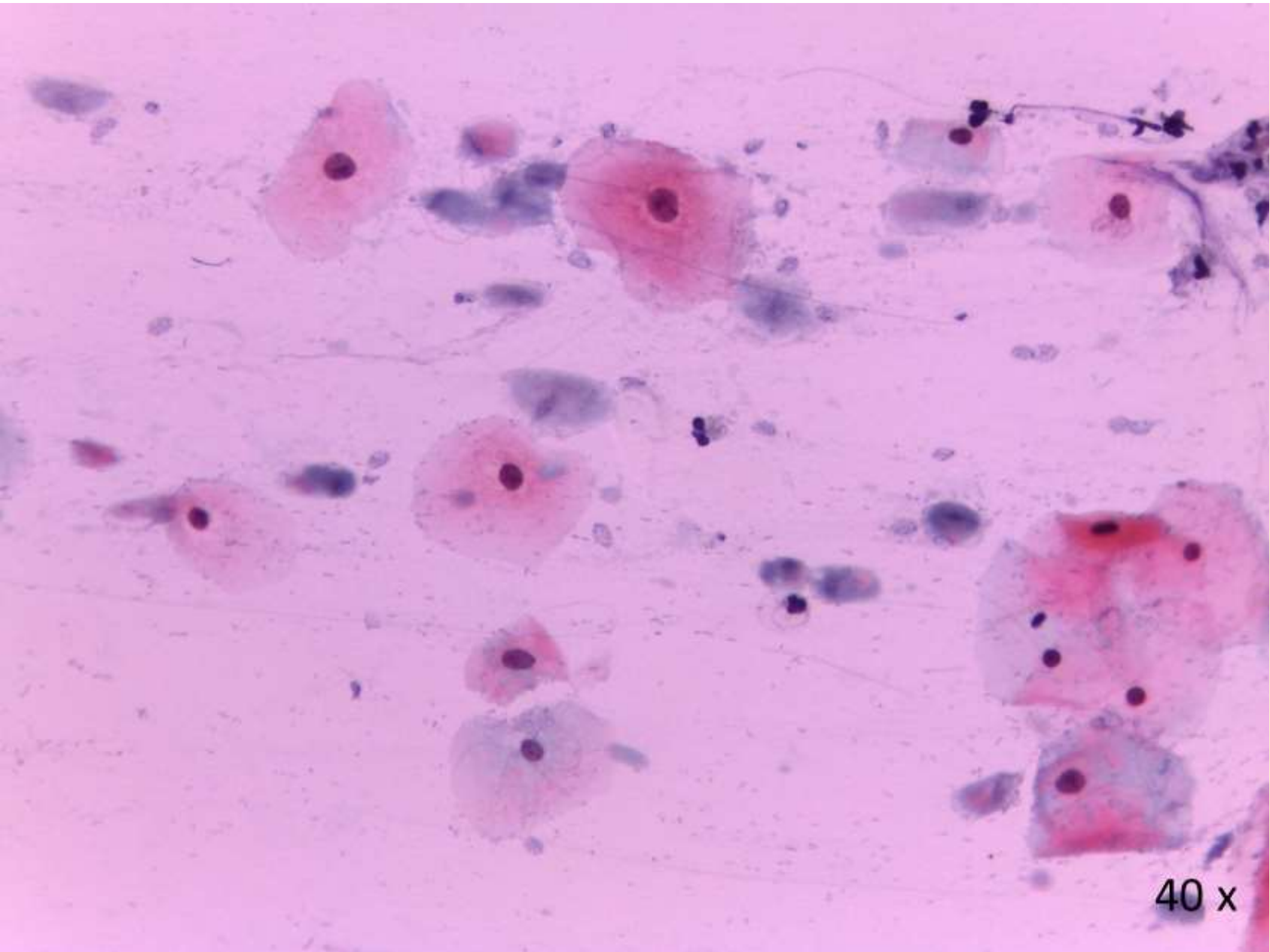

40 x

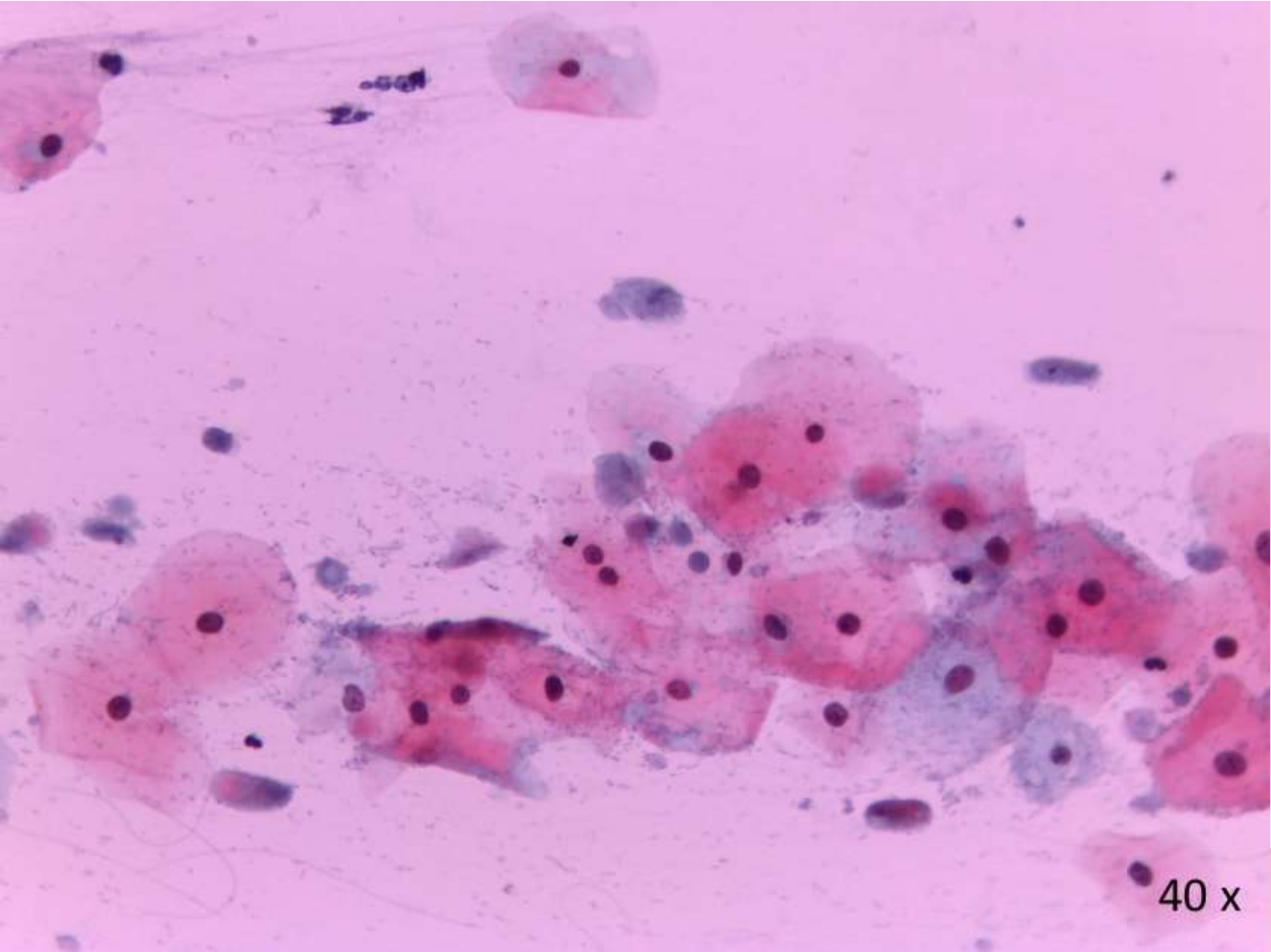

40 x

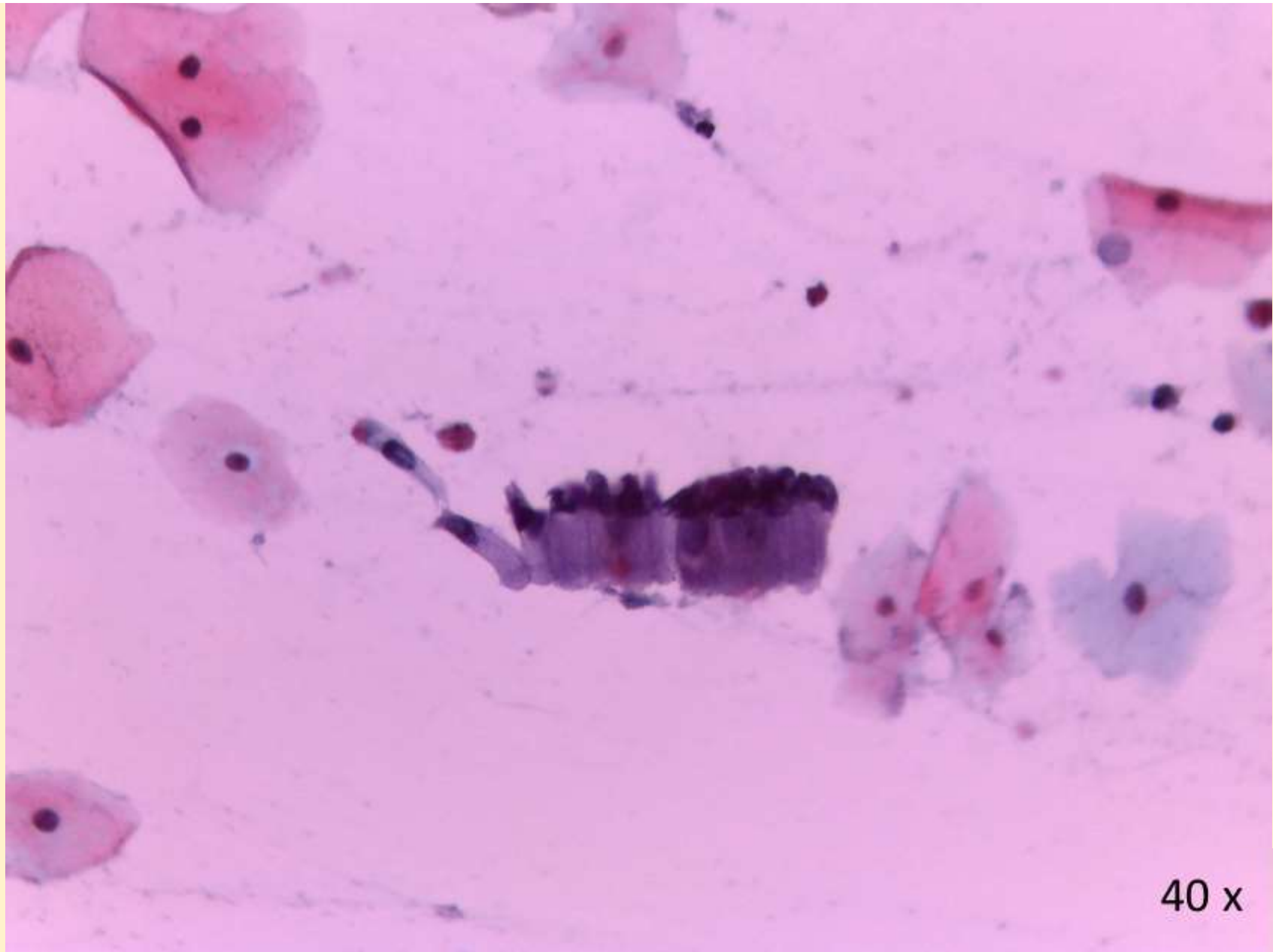

40 x

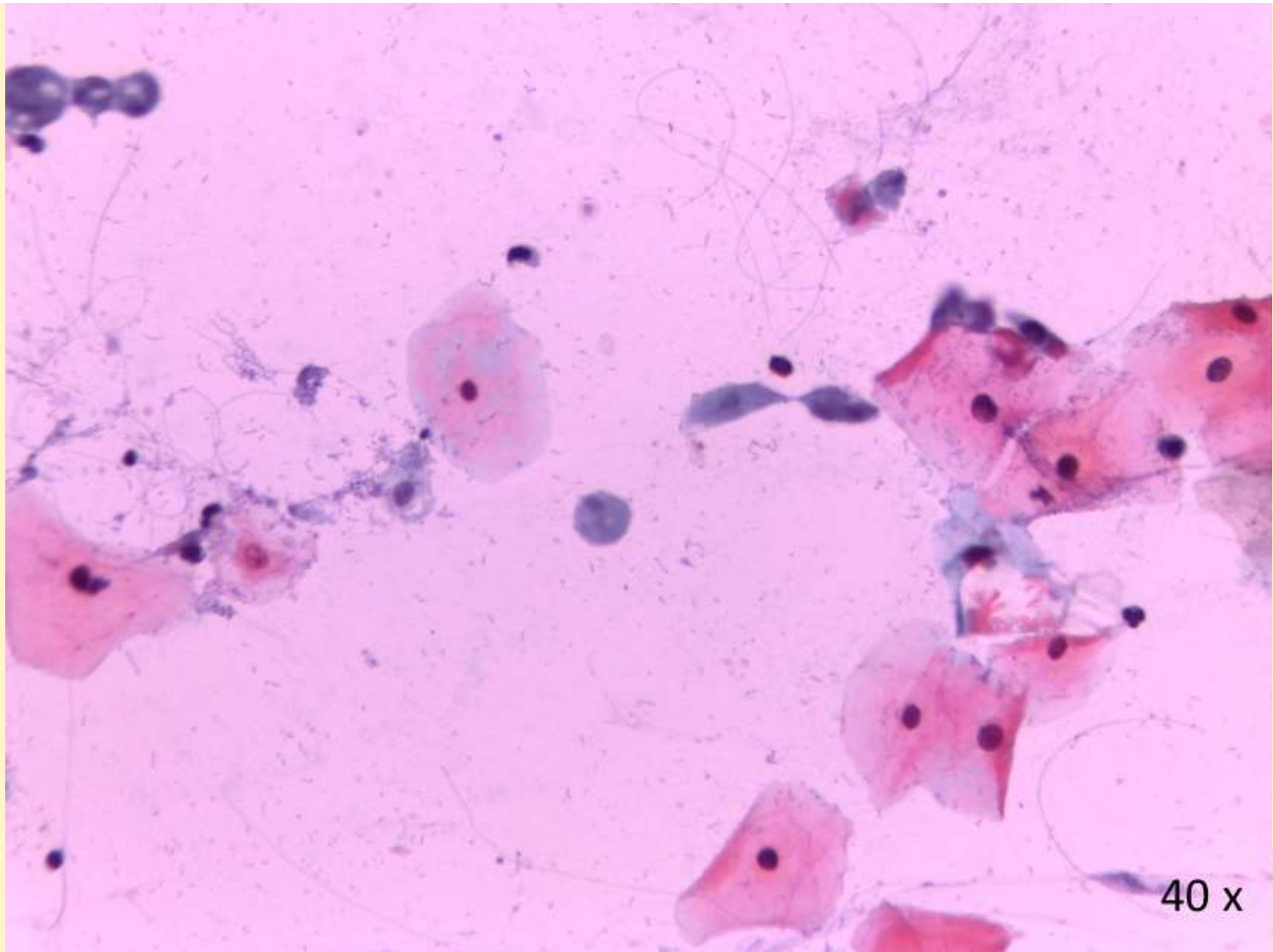

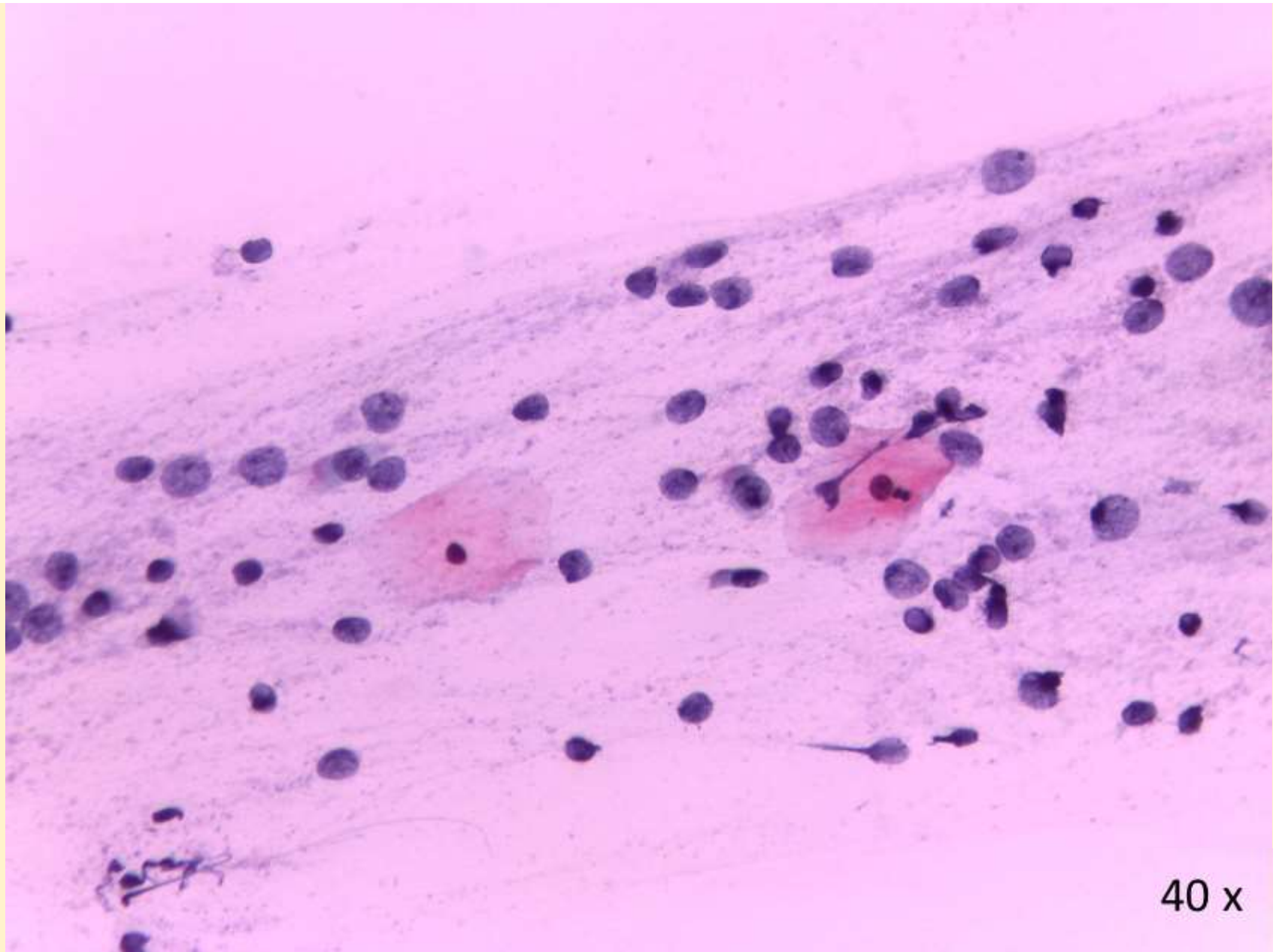

40 x



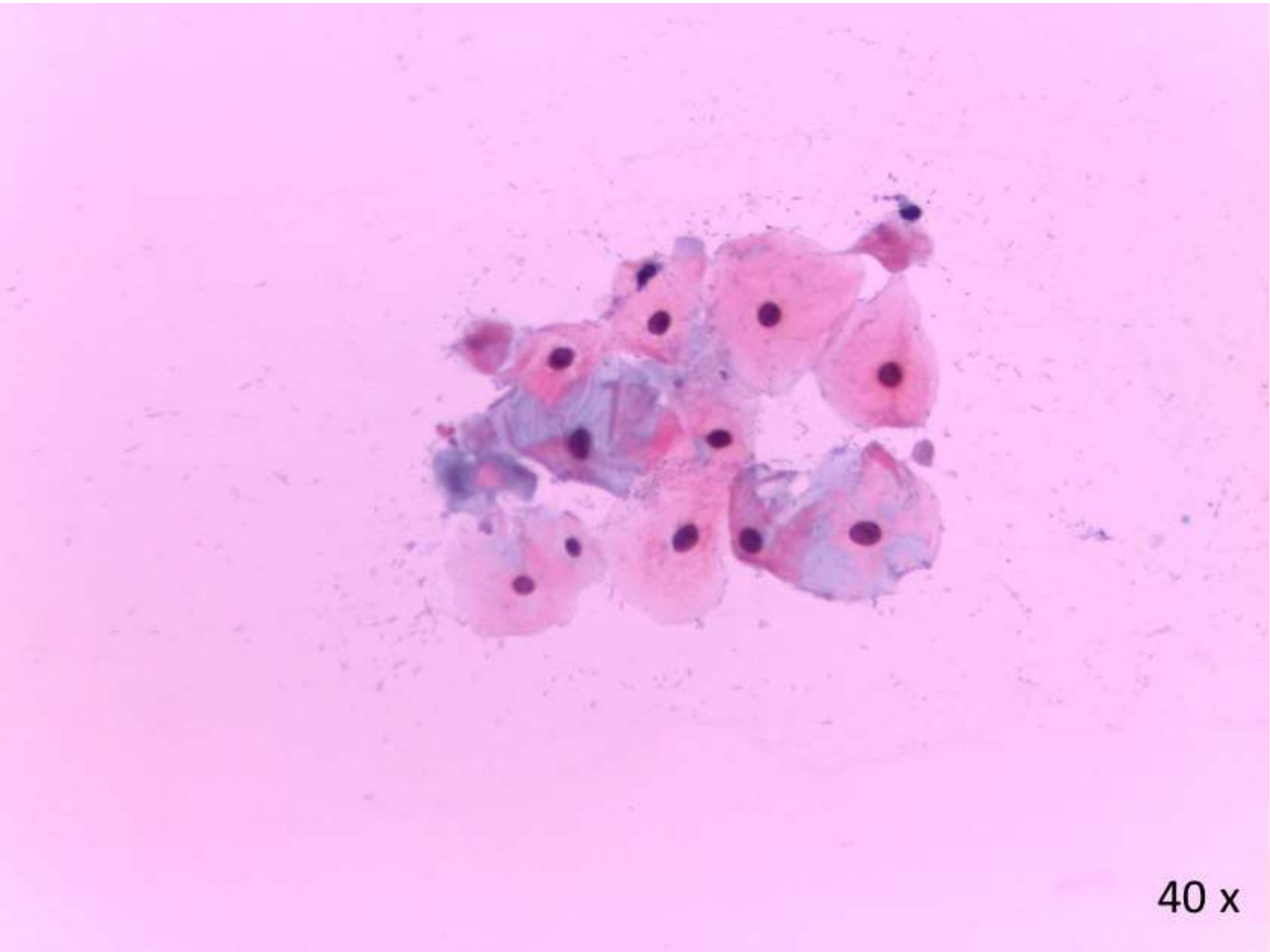

40 x



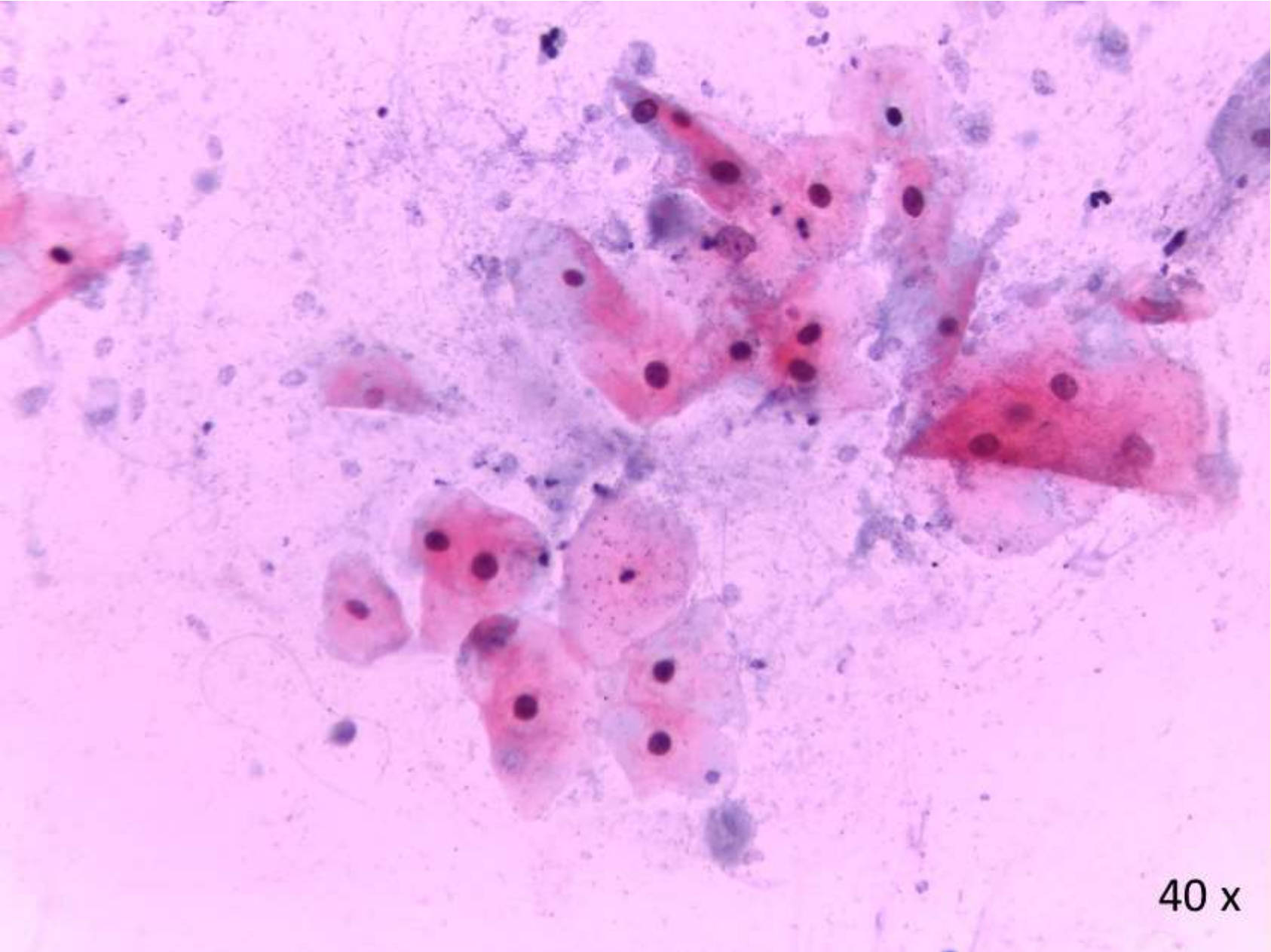

40 x



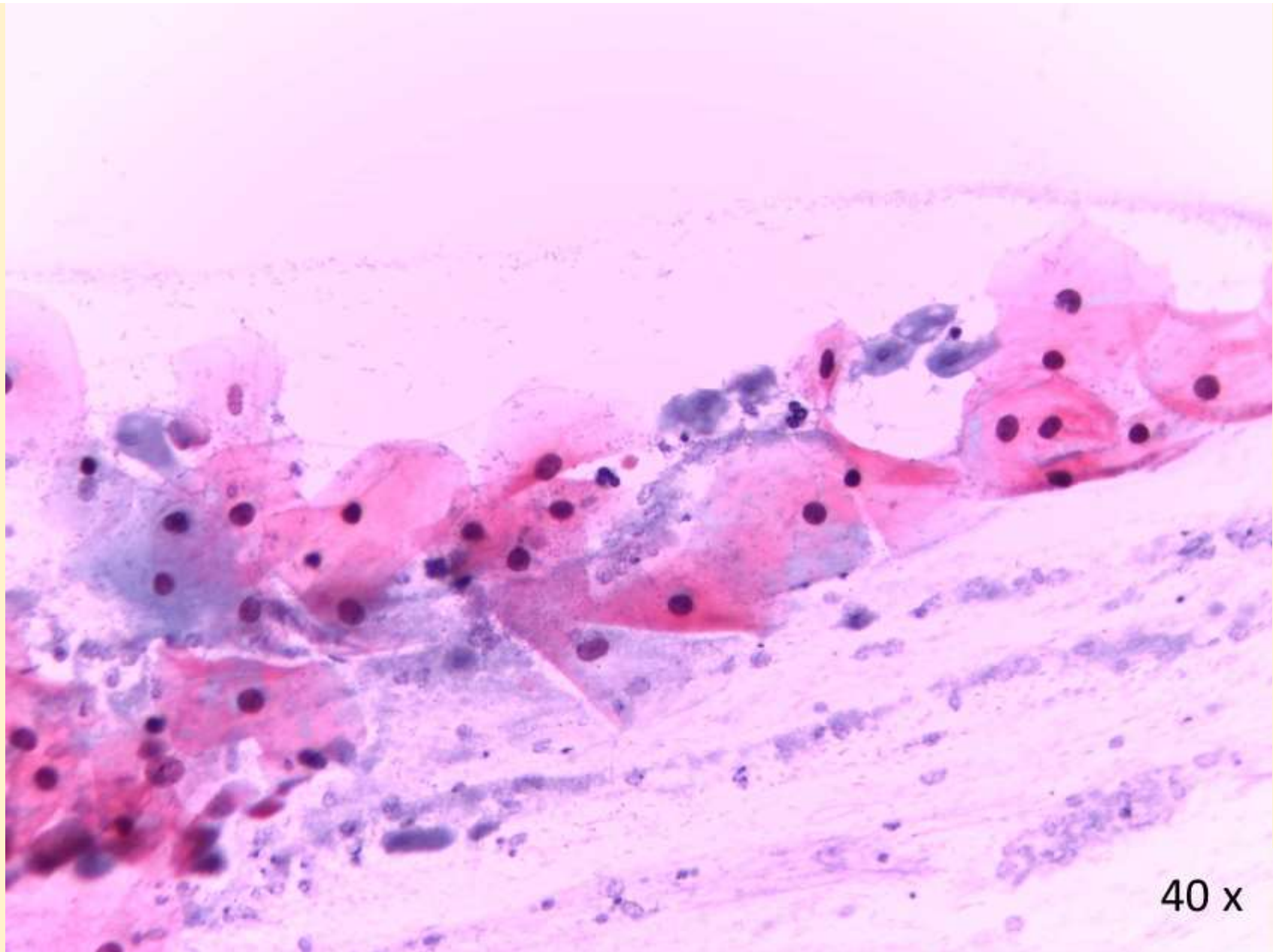

40 x



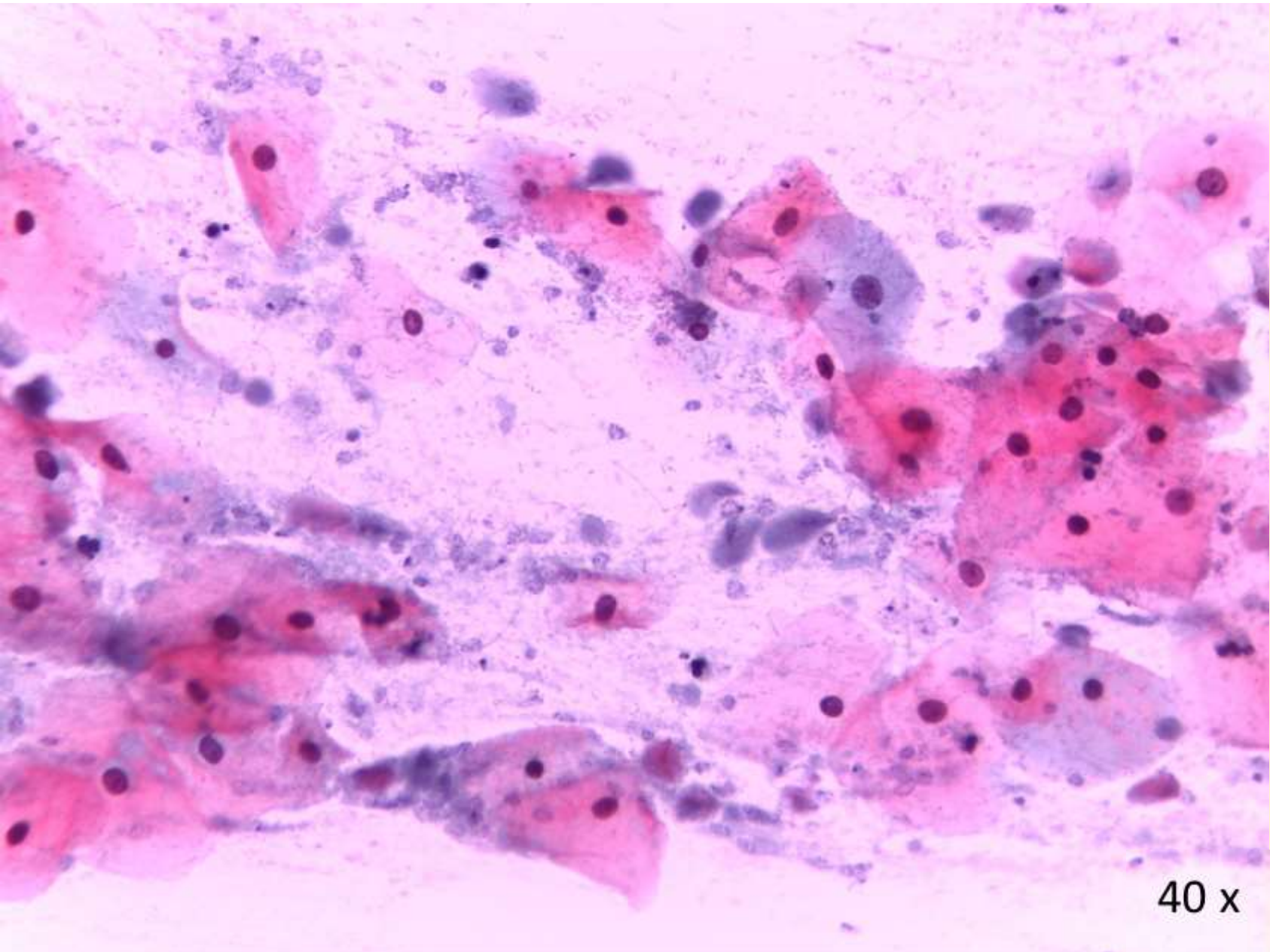

40 x

Fall 9

Klinik: Pat. 45 Jahre

Aktuell: /

Vorbefund: Pap IID2 vor 24 Monaten
HPV pos. vor 24 Monaten



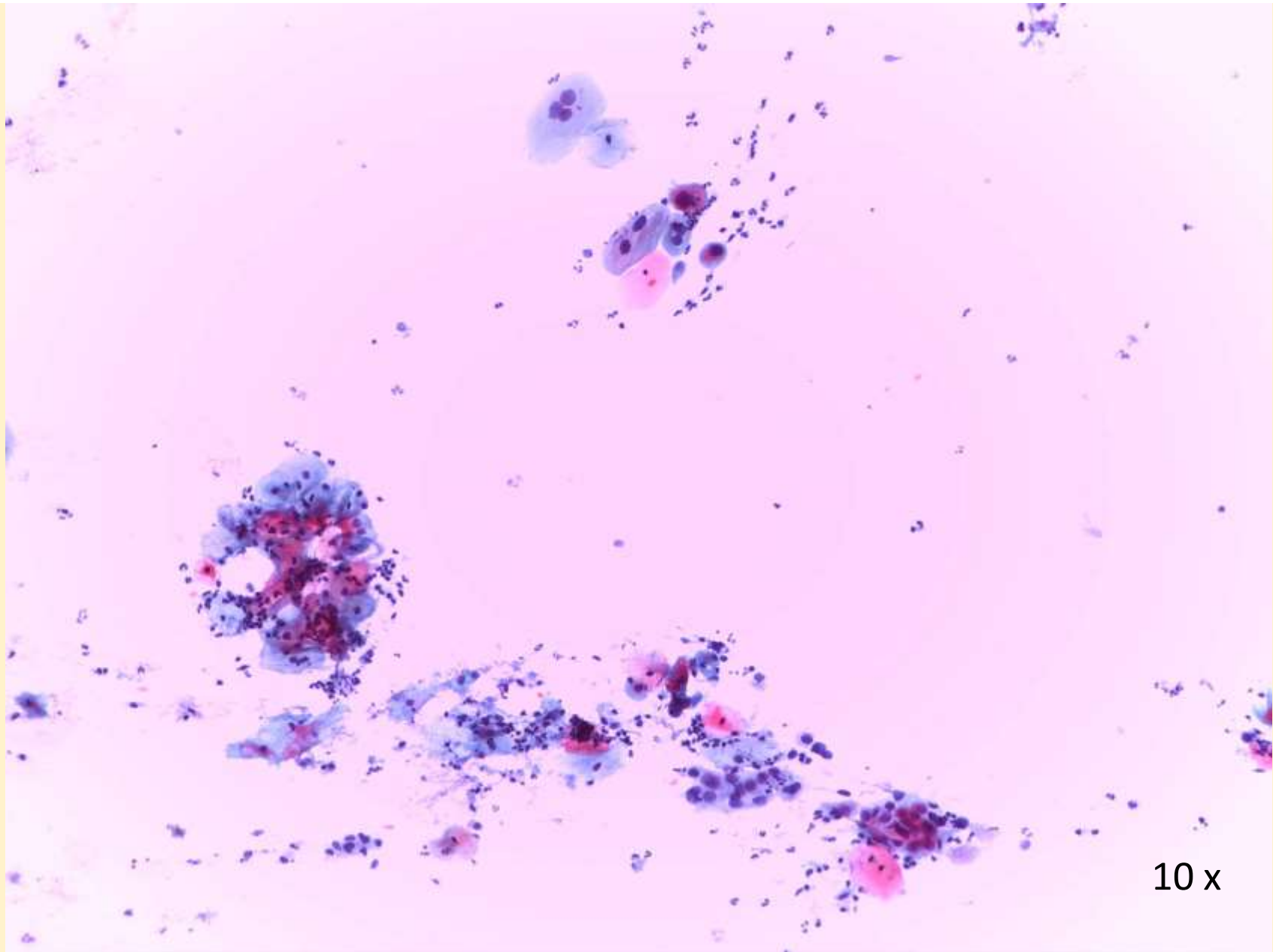

10 x



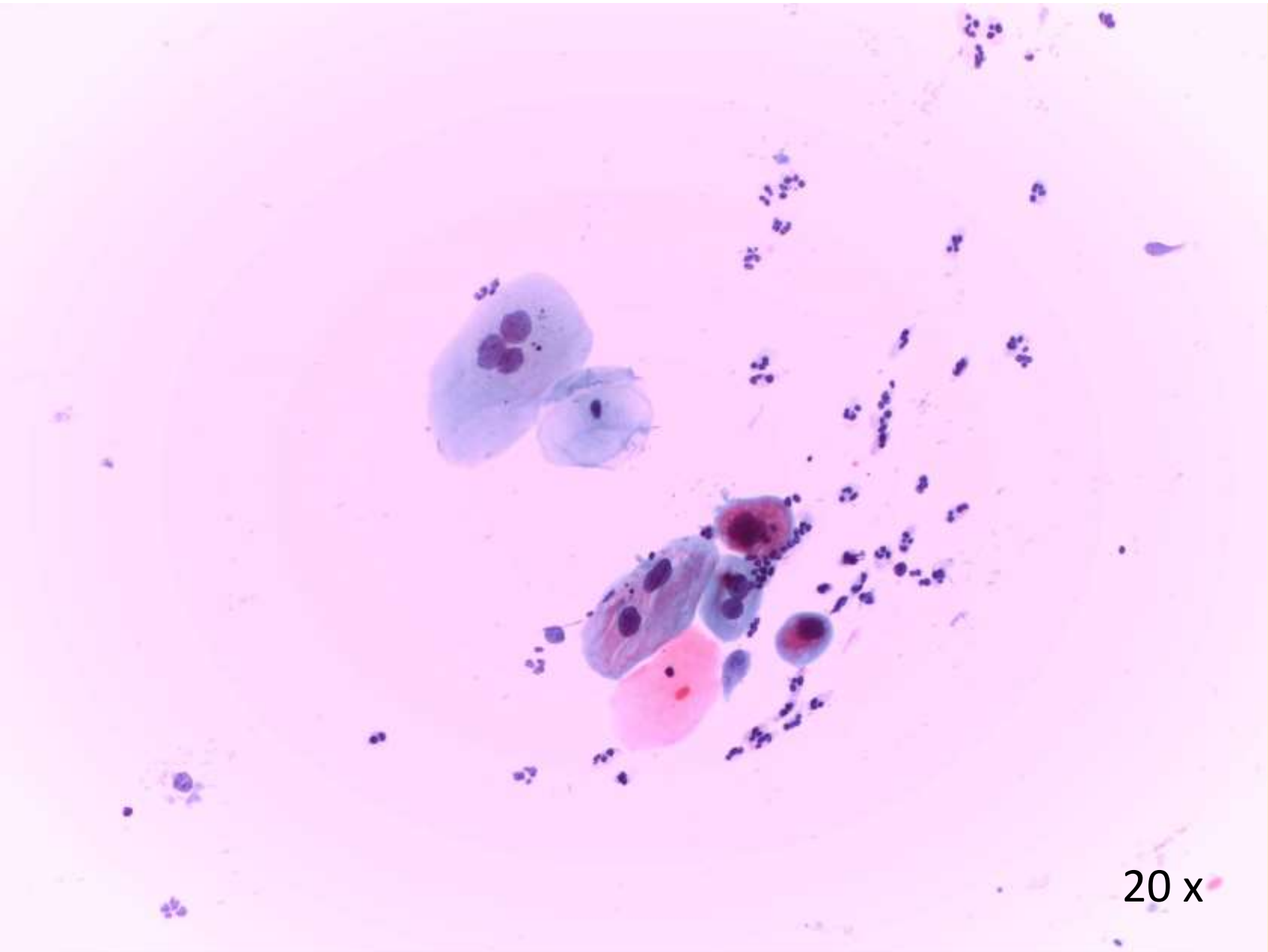

20 x



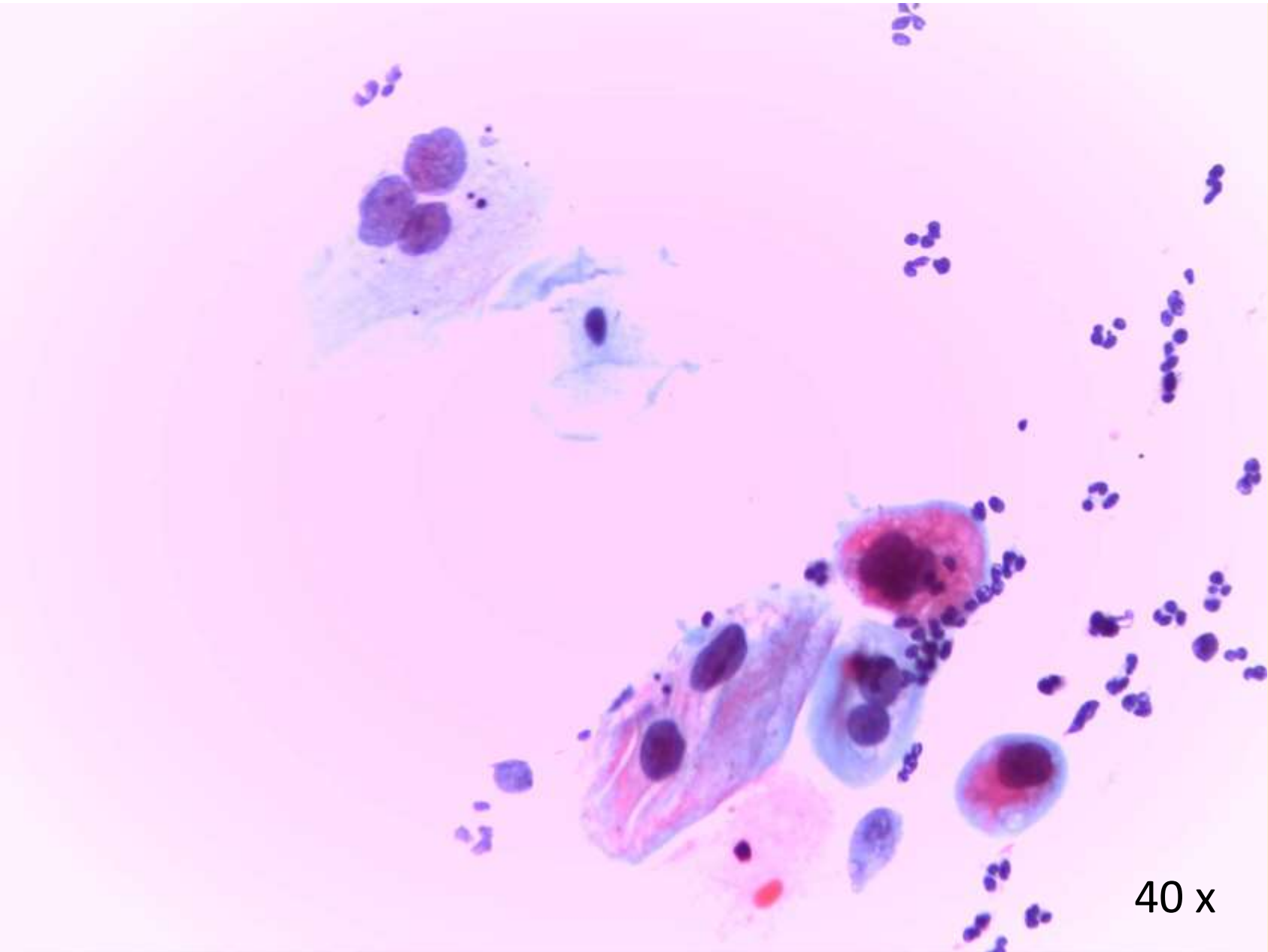

40 x



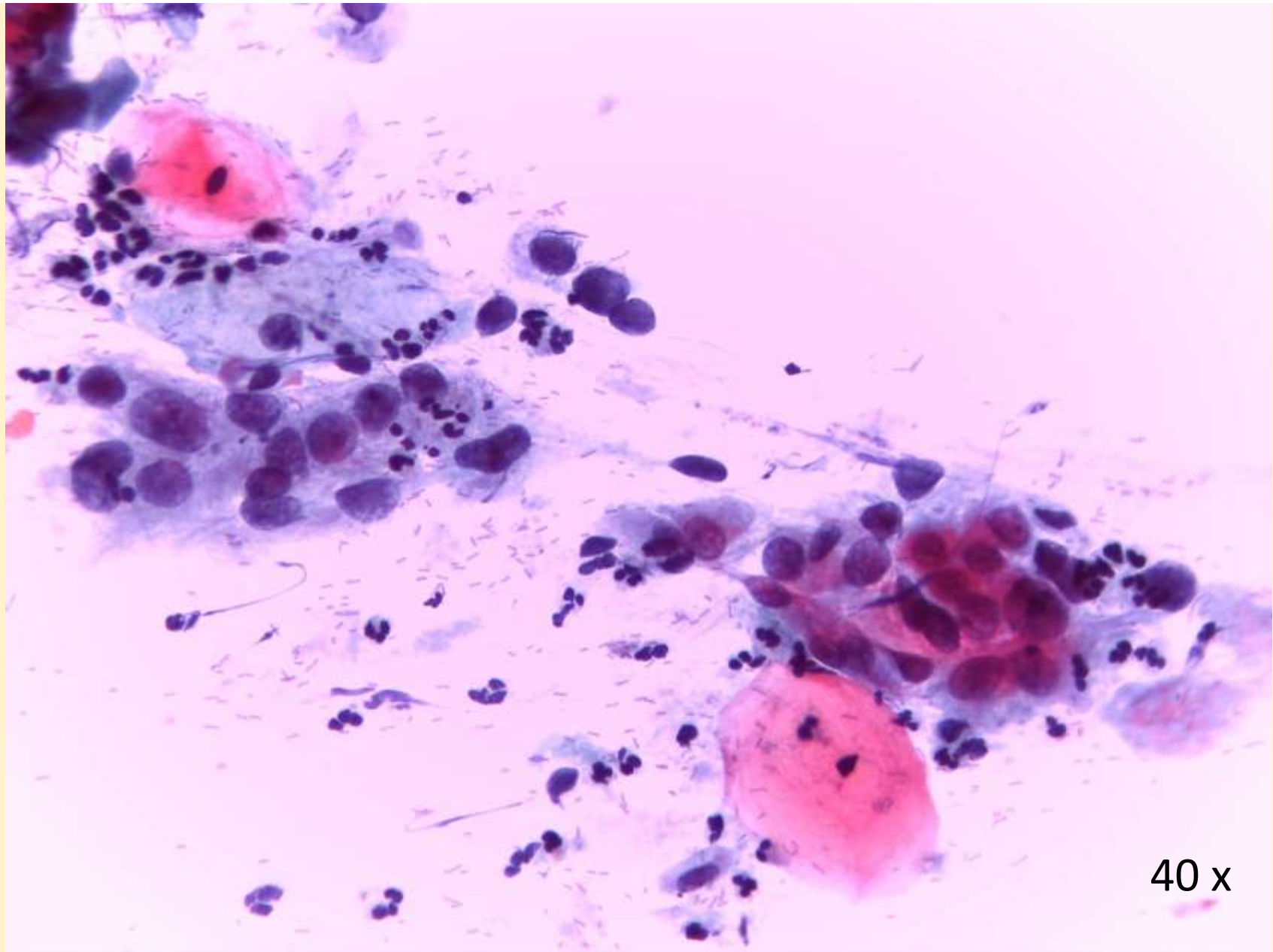

40 x



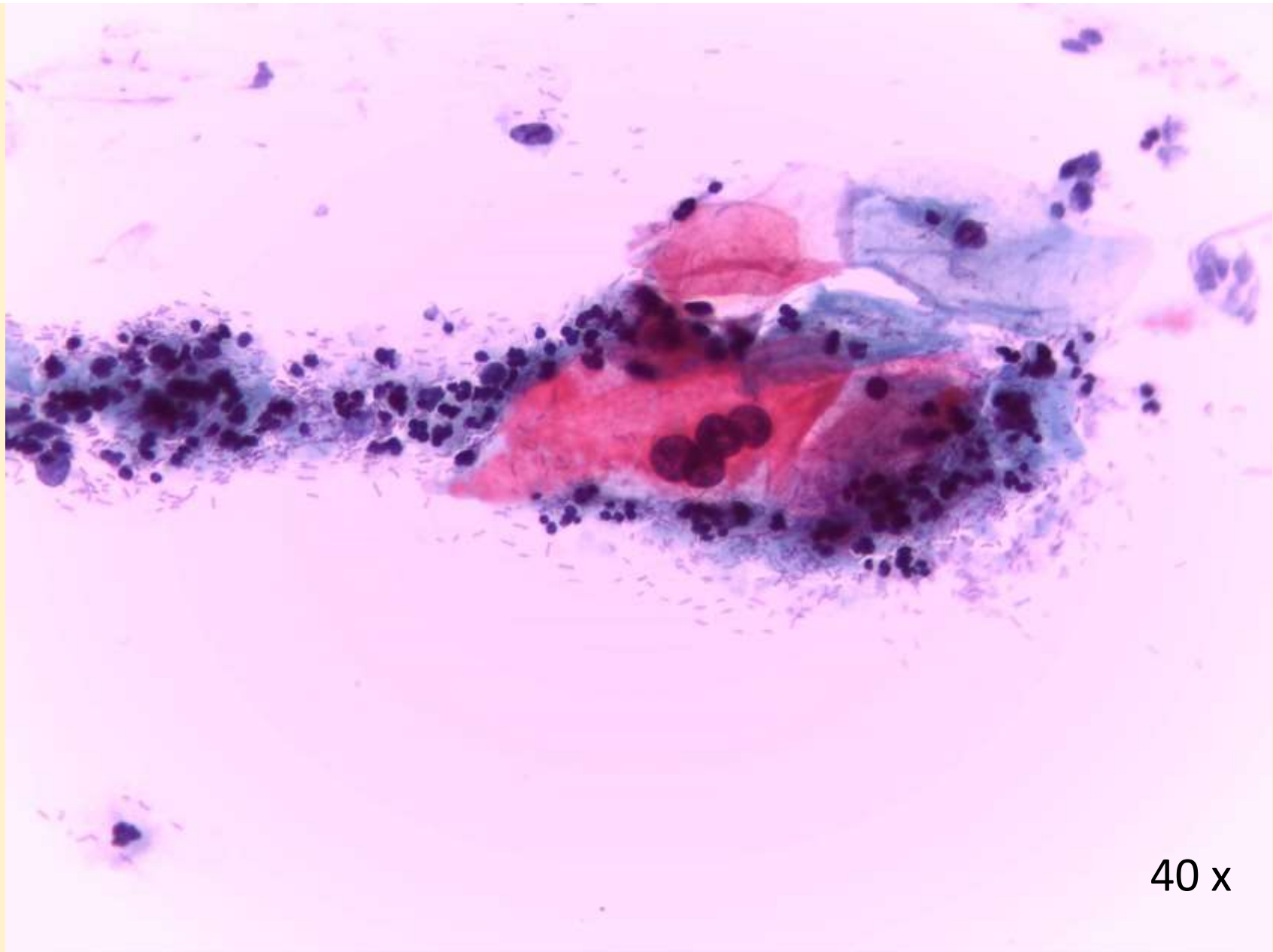

40 x



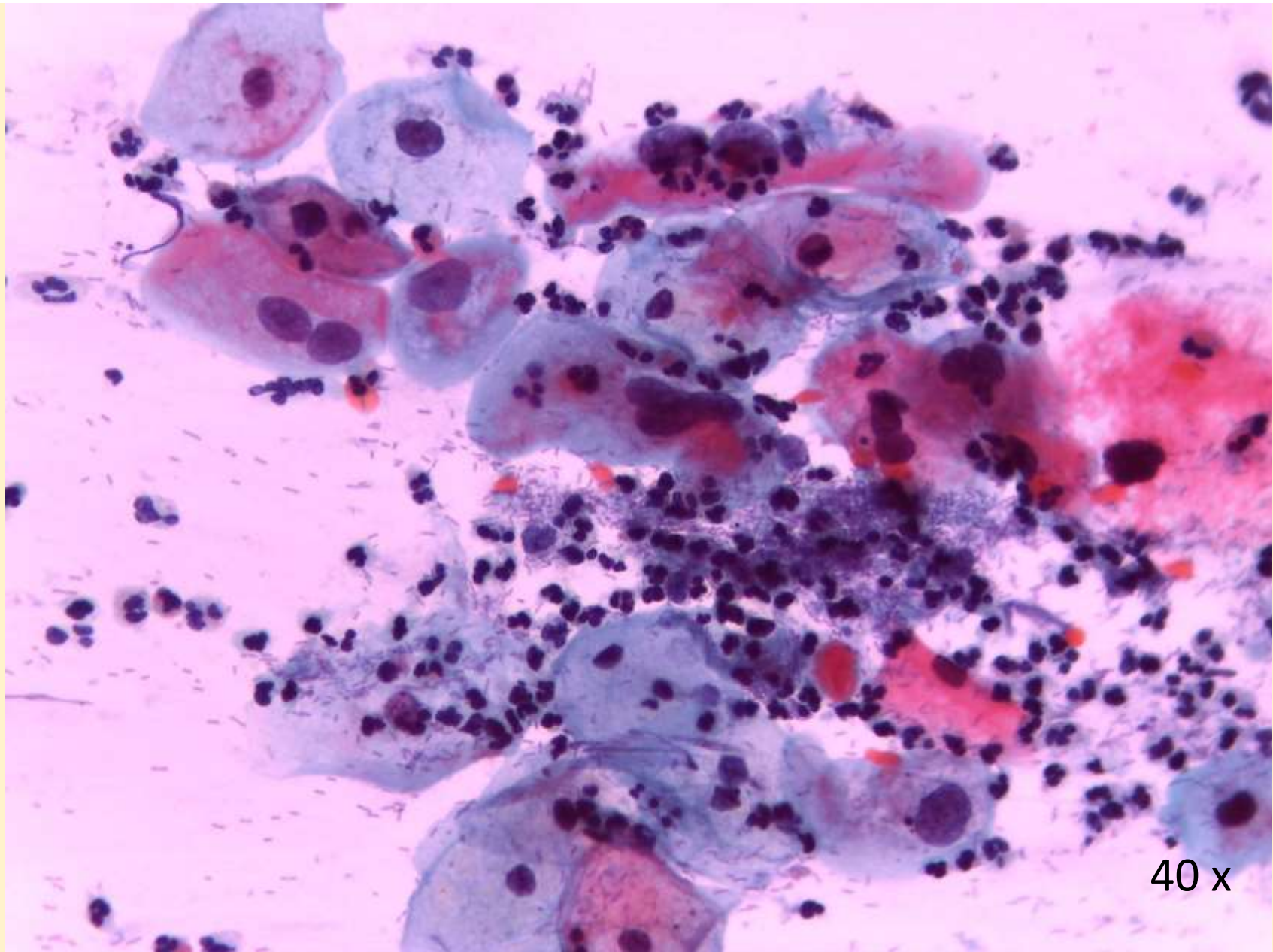

40 x



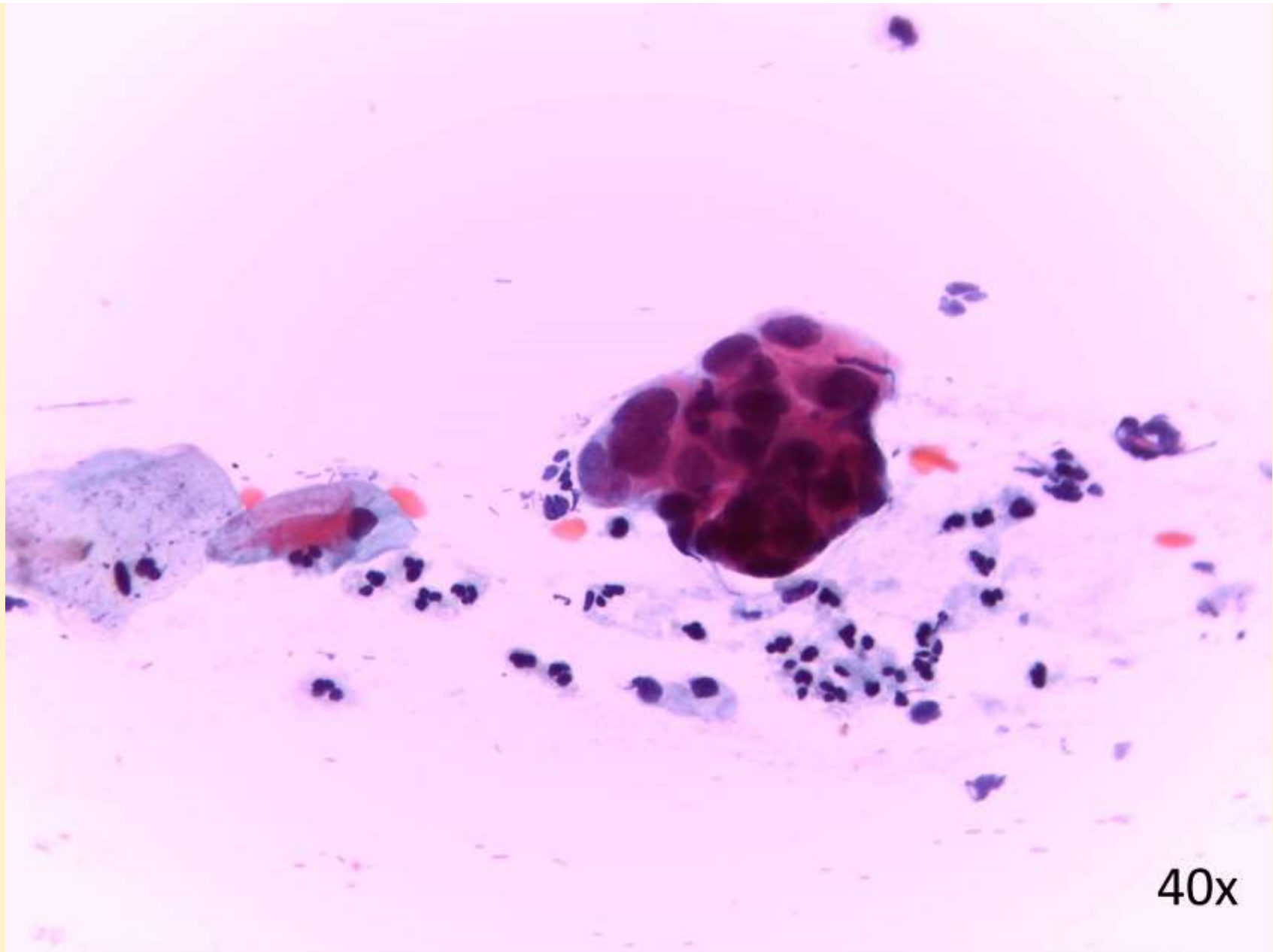

40x



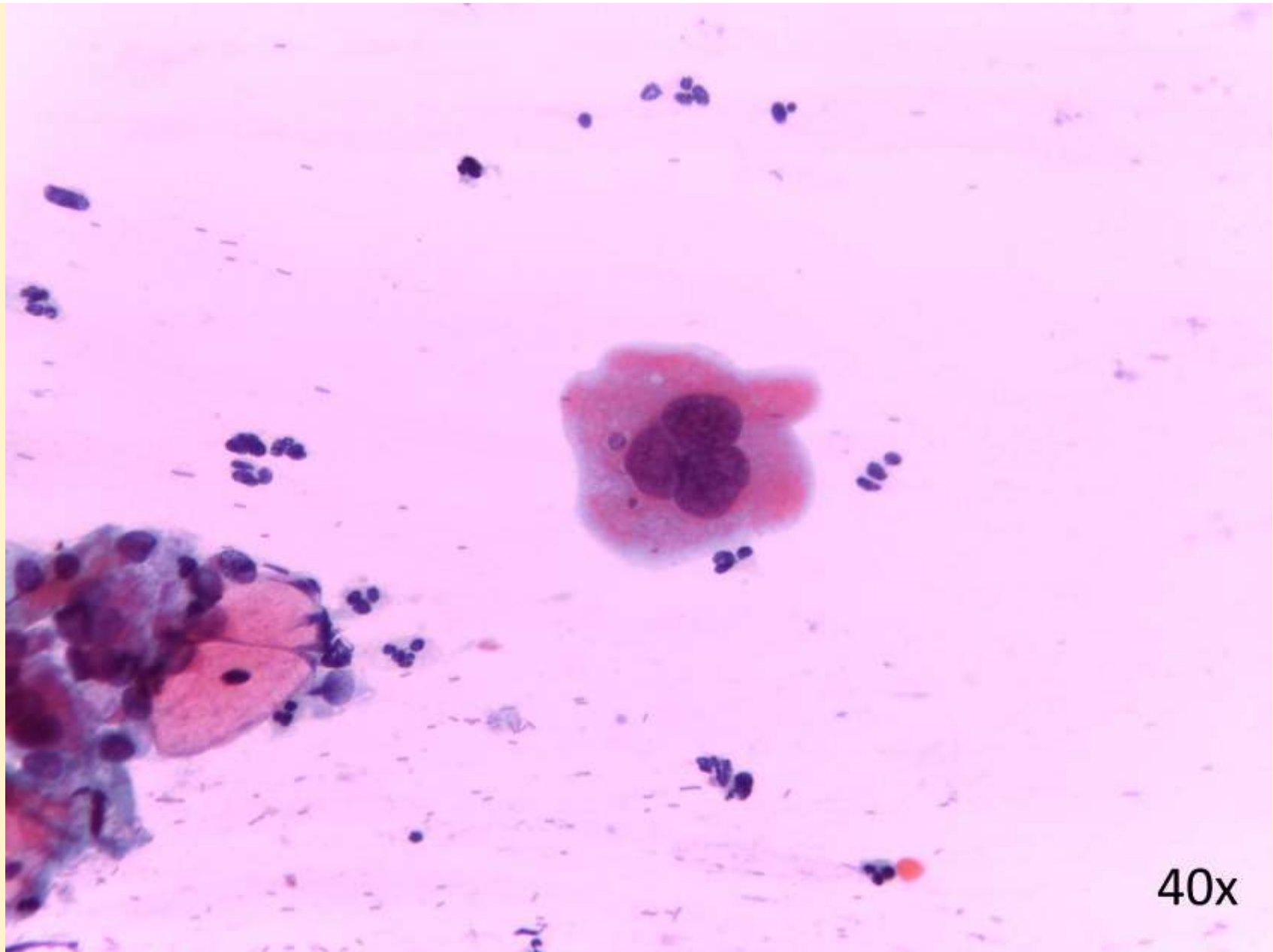

40x



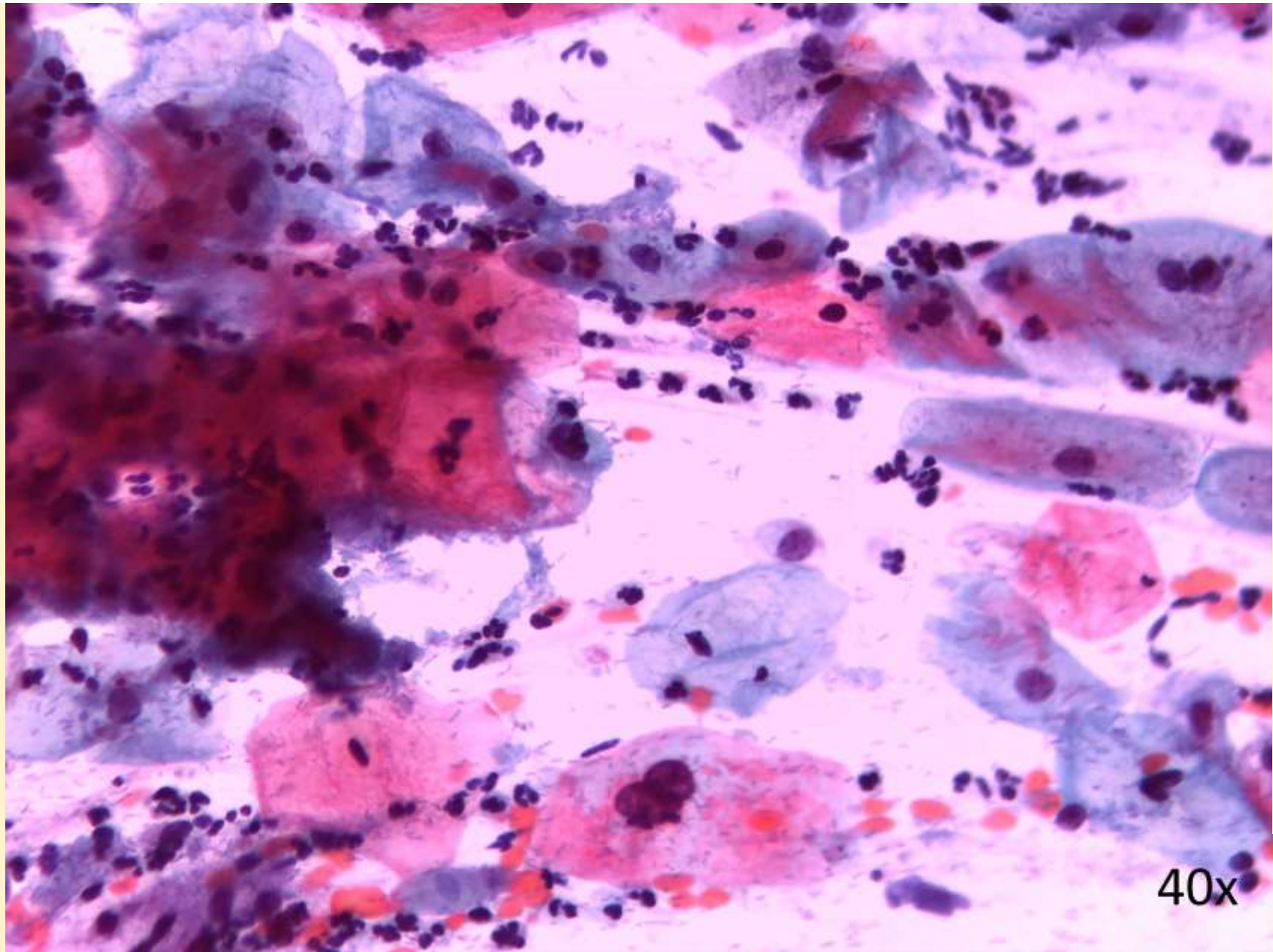

40x



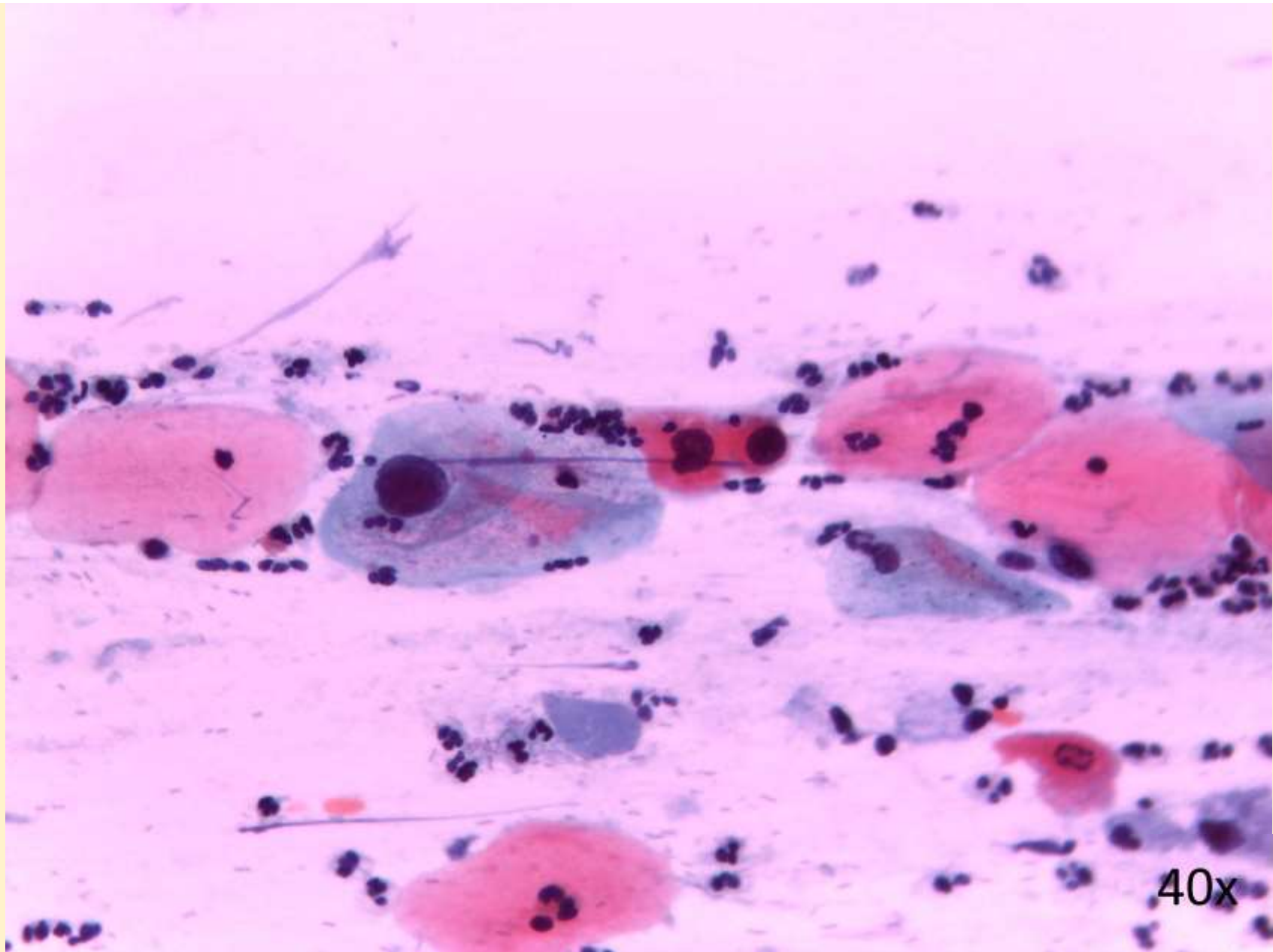

40x



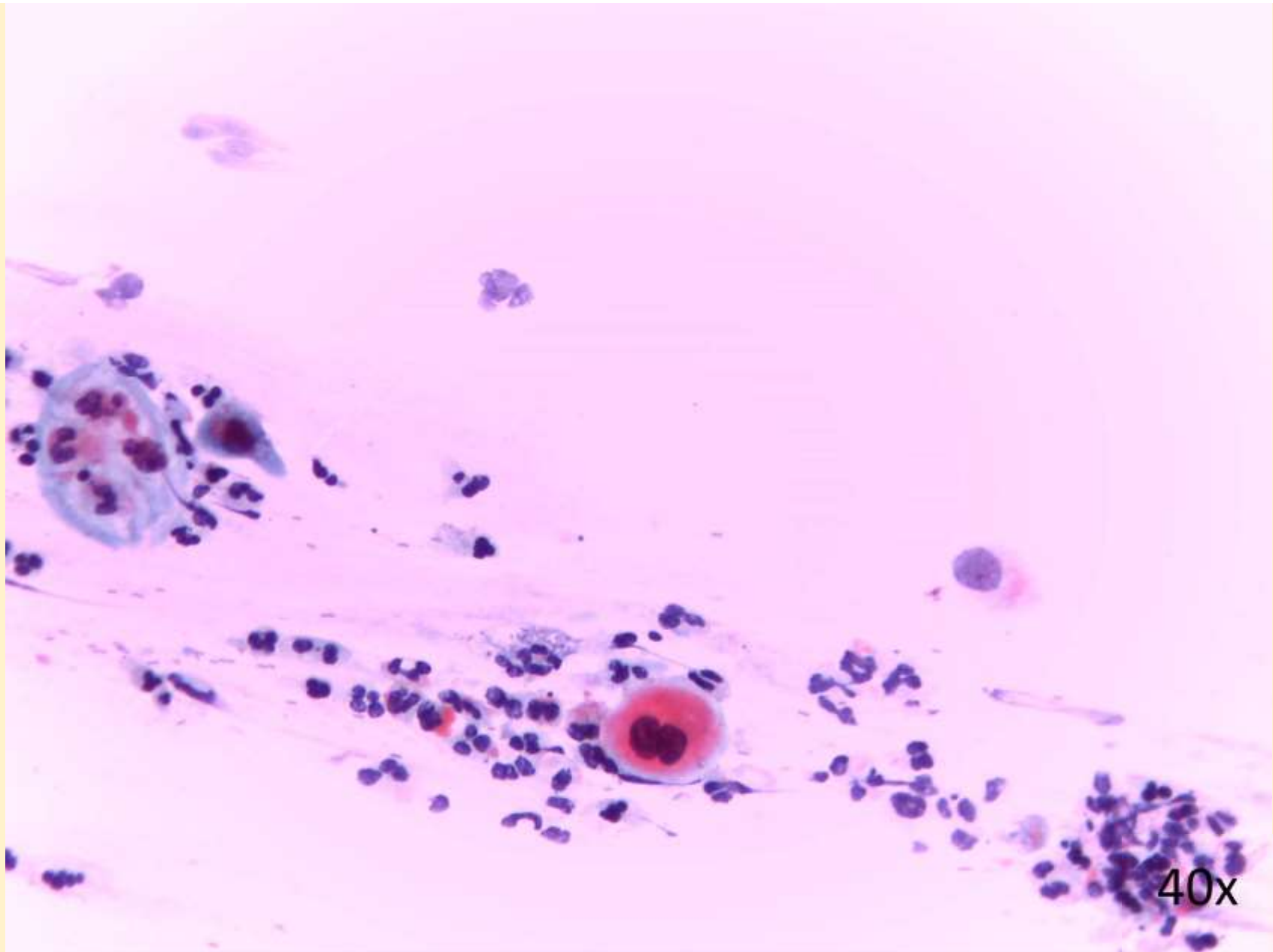

40x



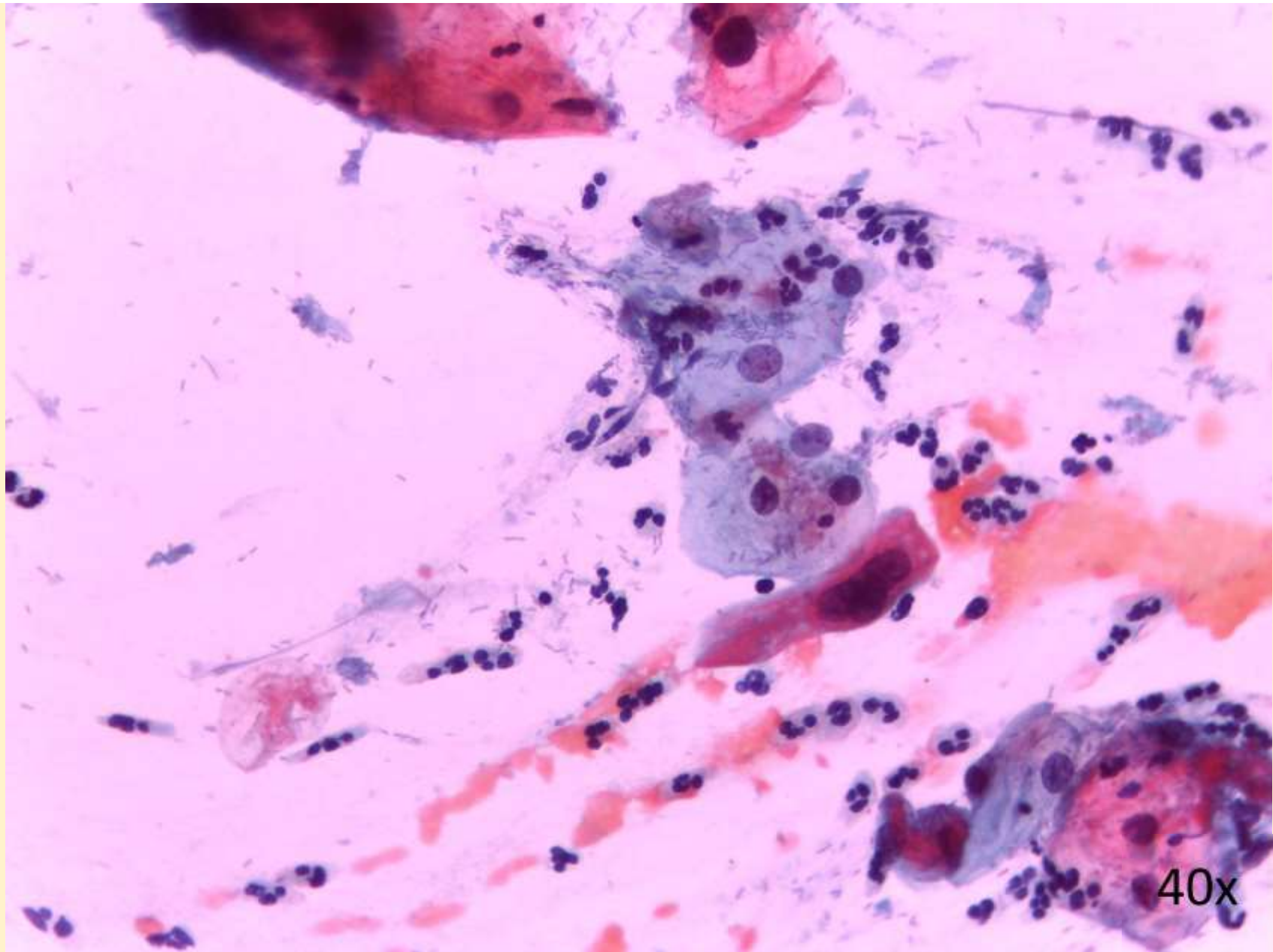

40x

Fall 10

Klinik:	Pat. 39 Jahre
Aktuell:	HPV pos
Vorbefund:	Pap I vor 5 Jahren

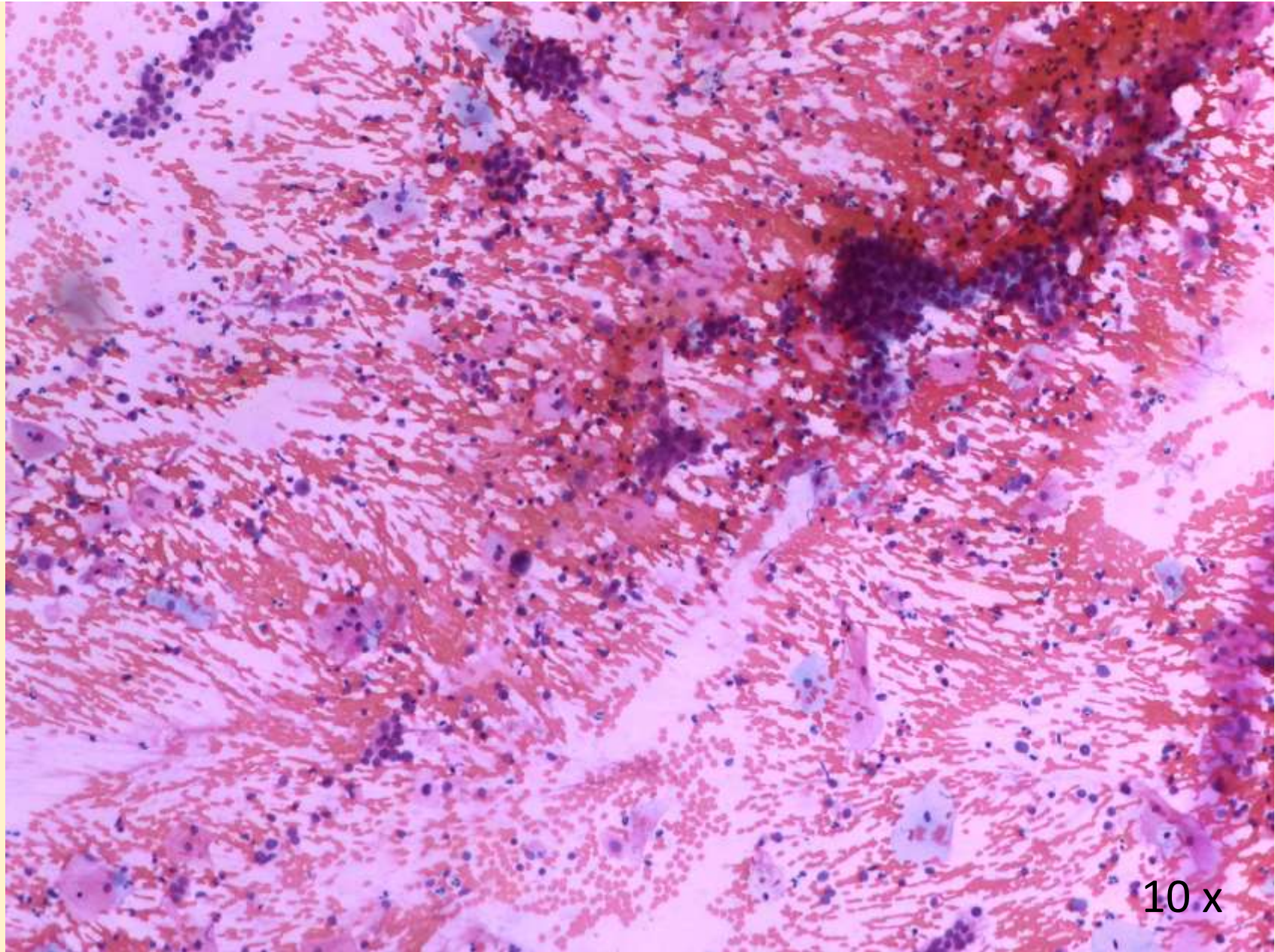

10 x

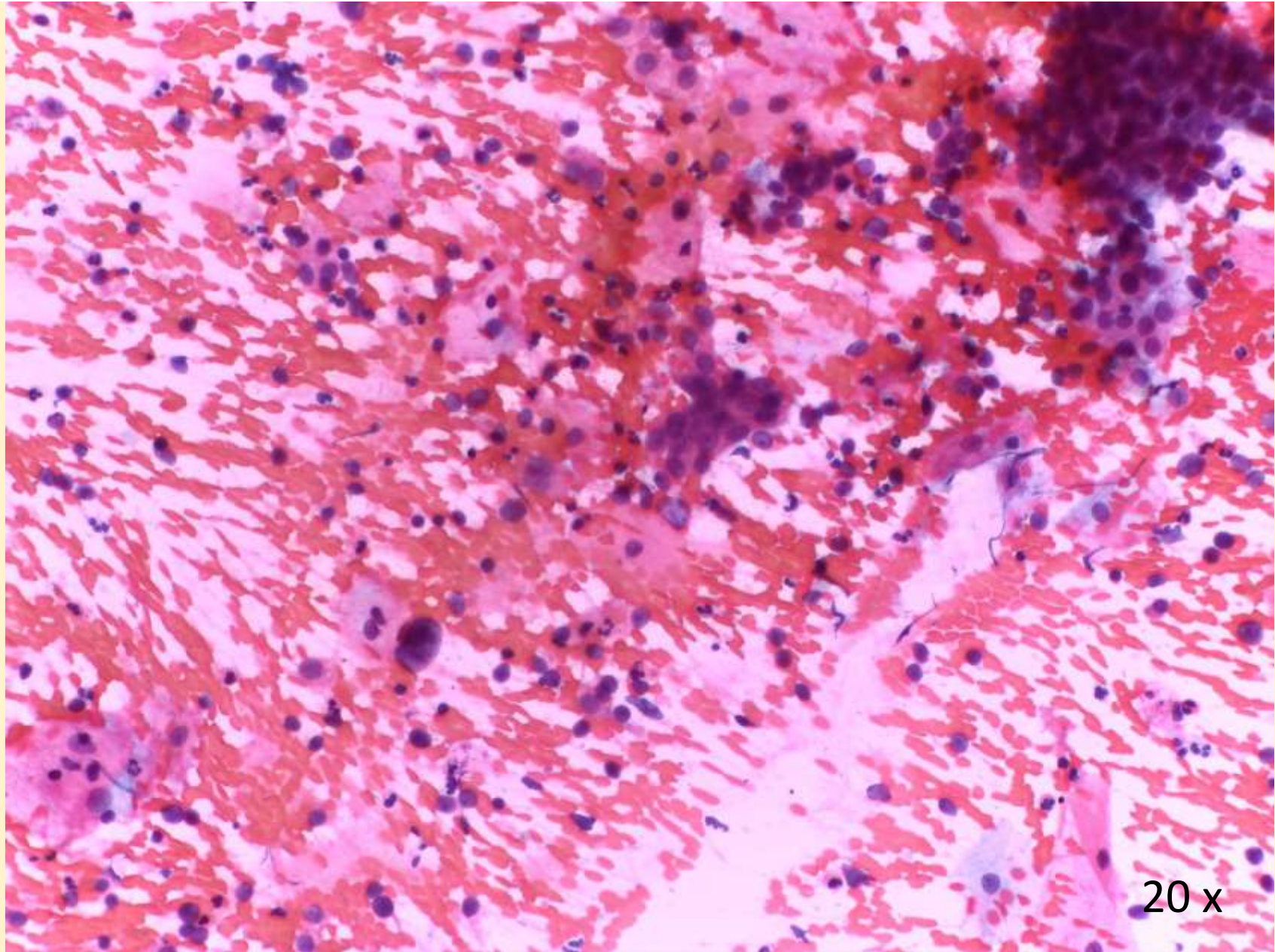

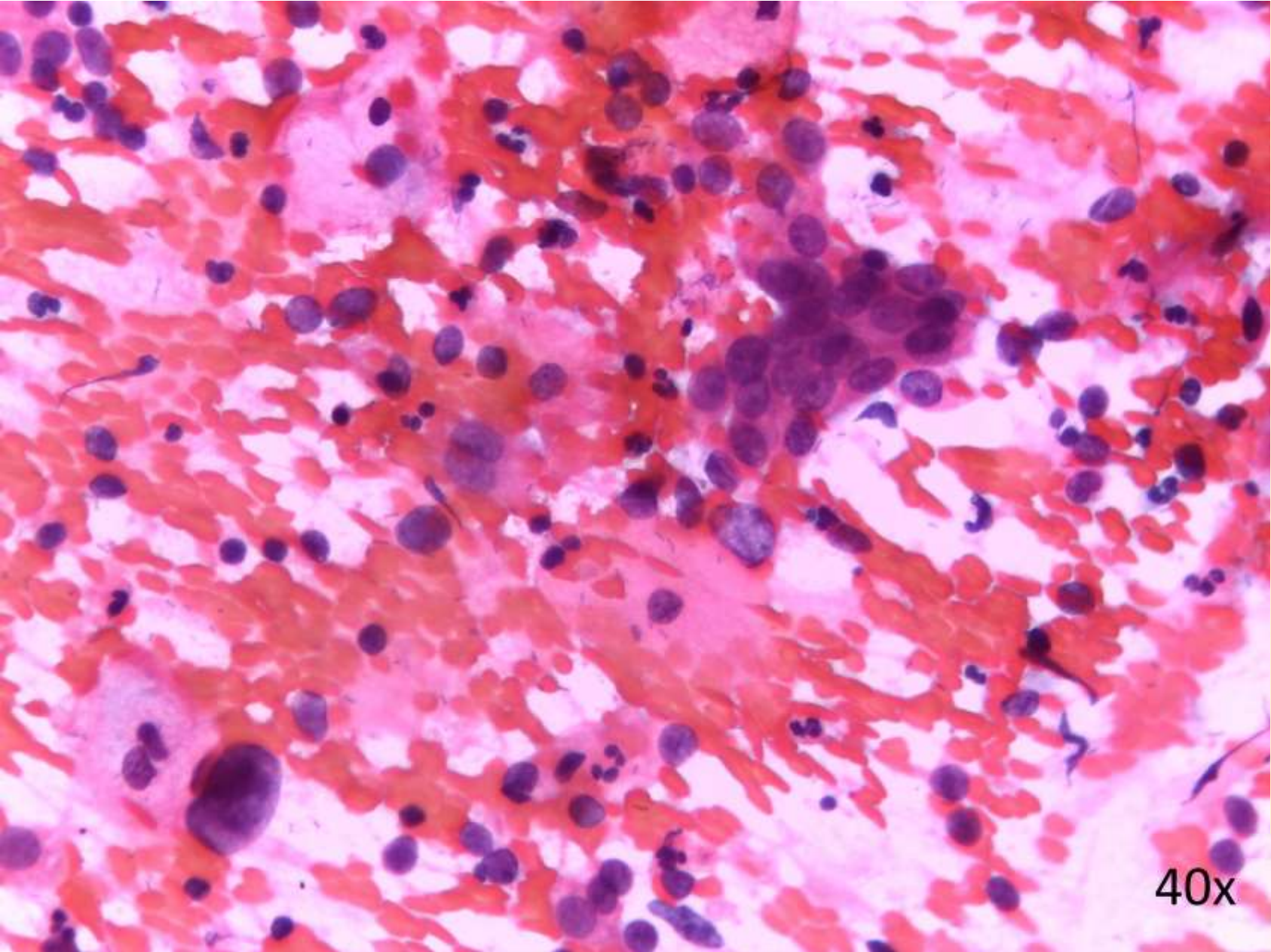

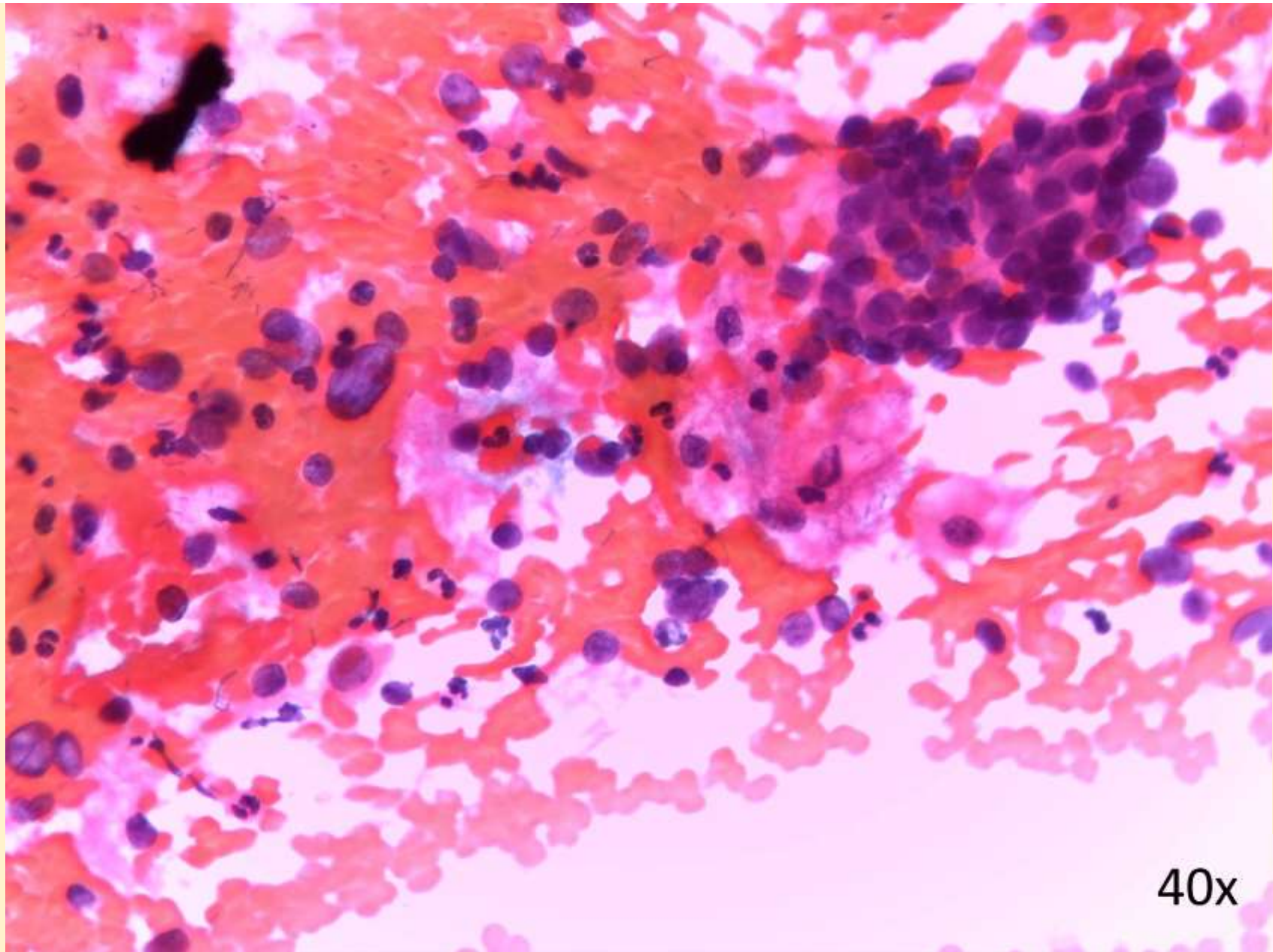

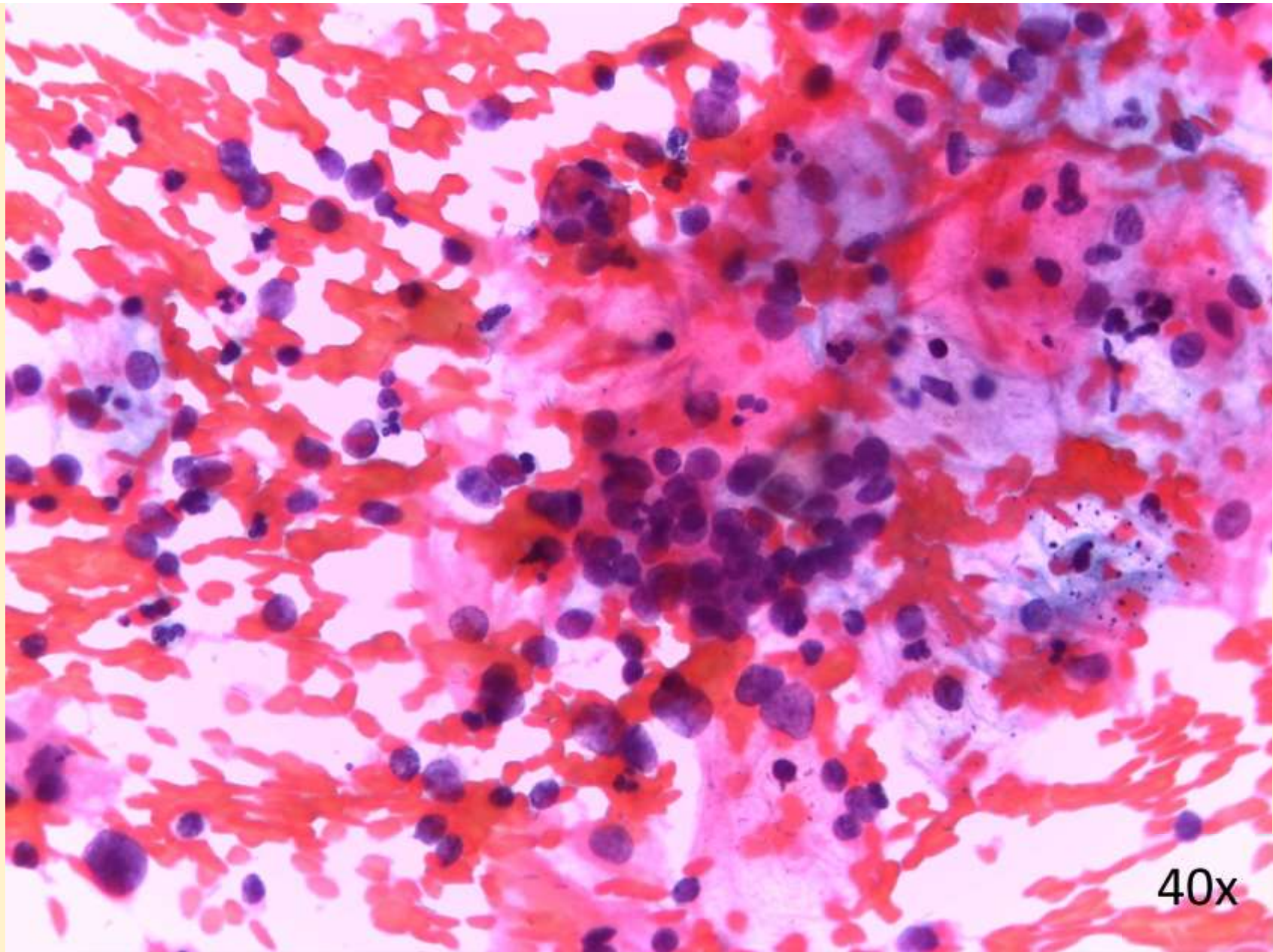

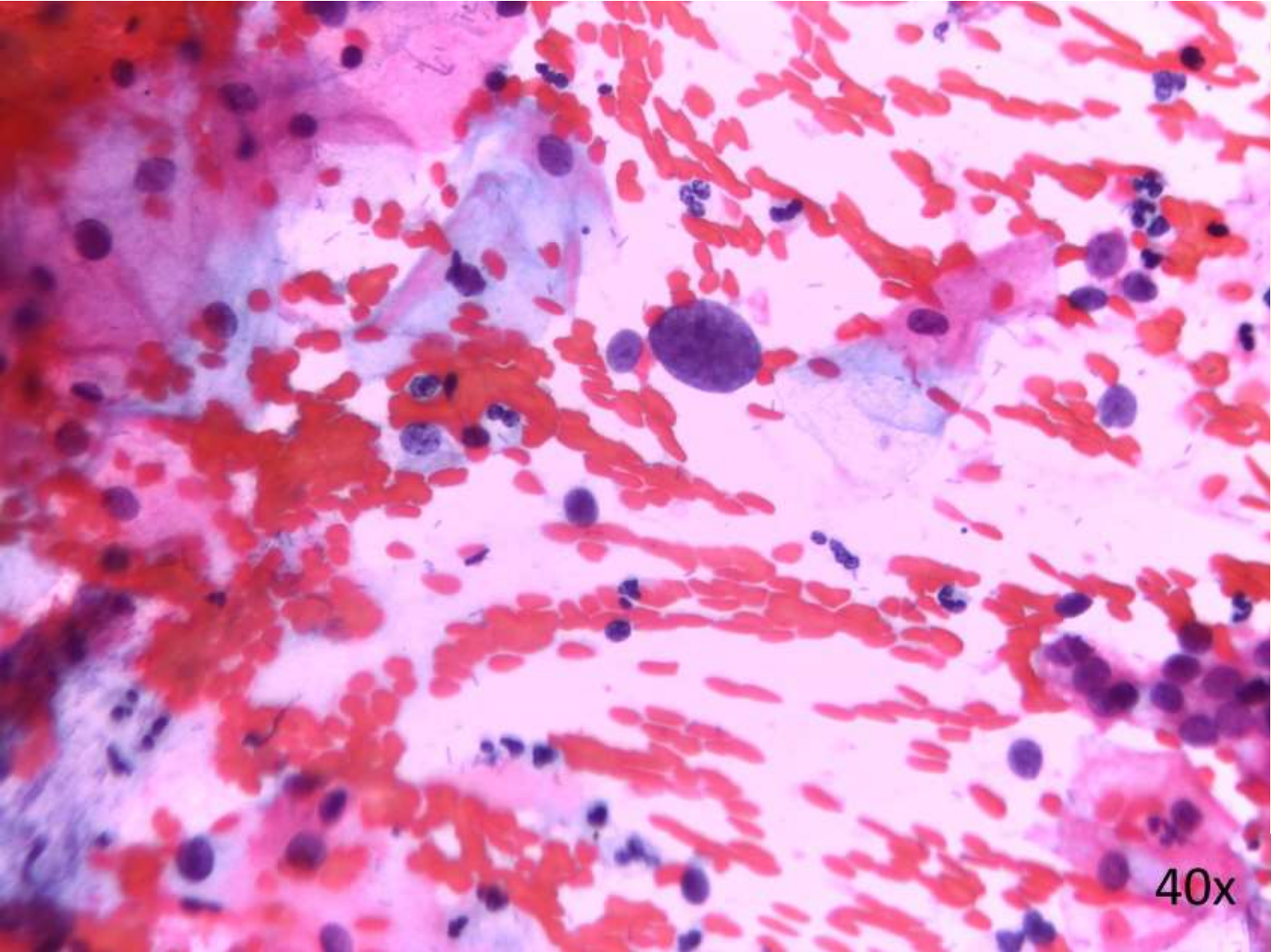

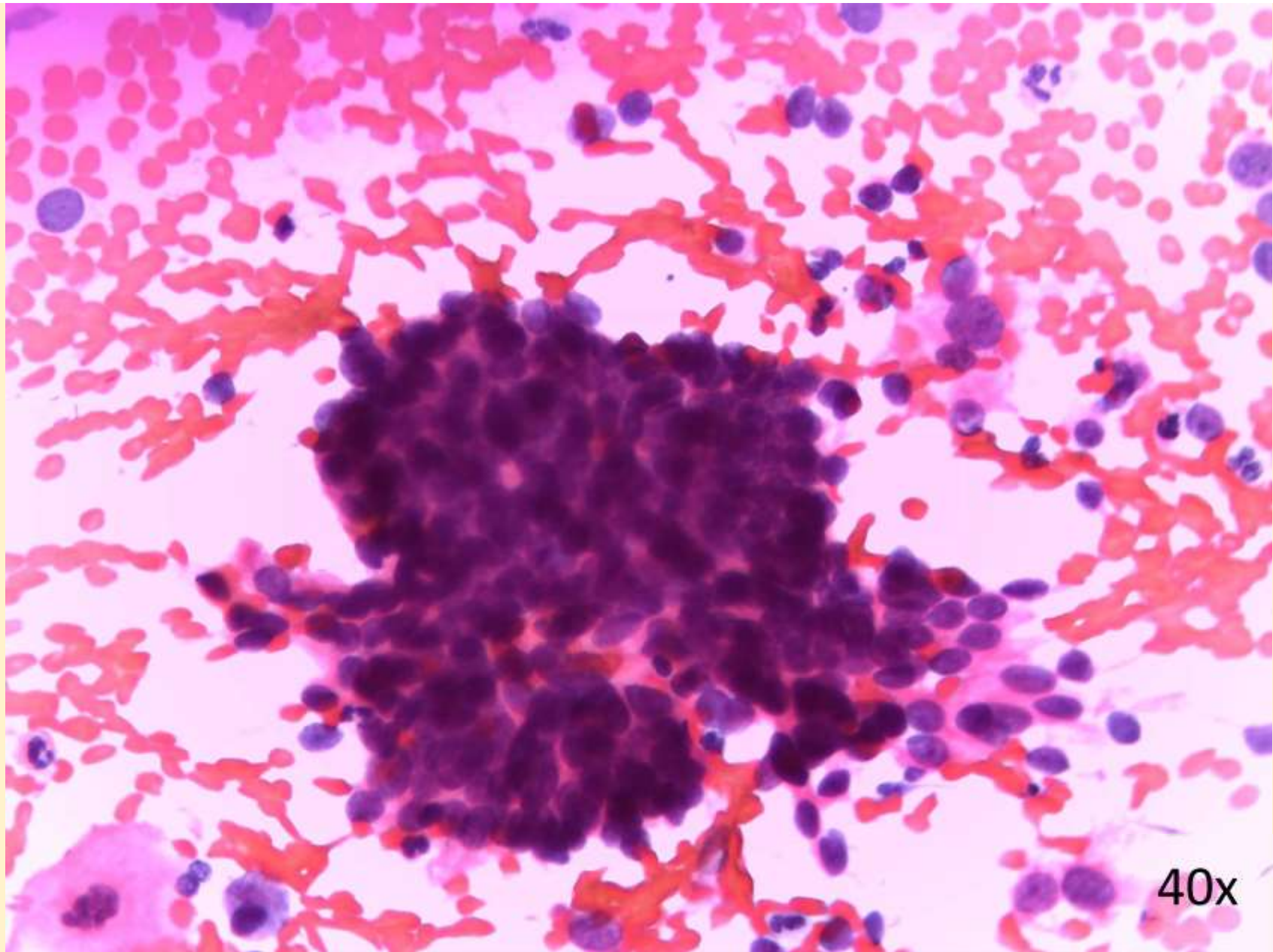

40x

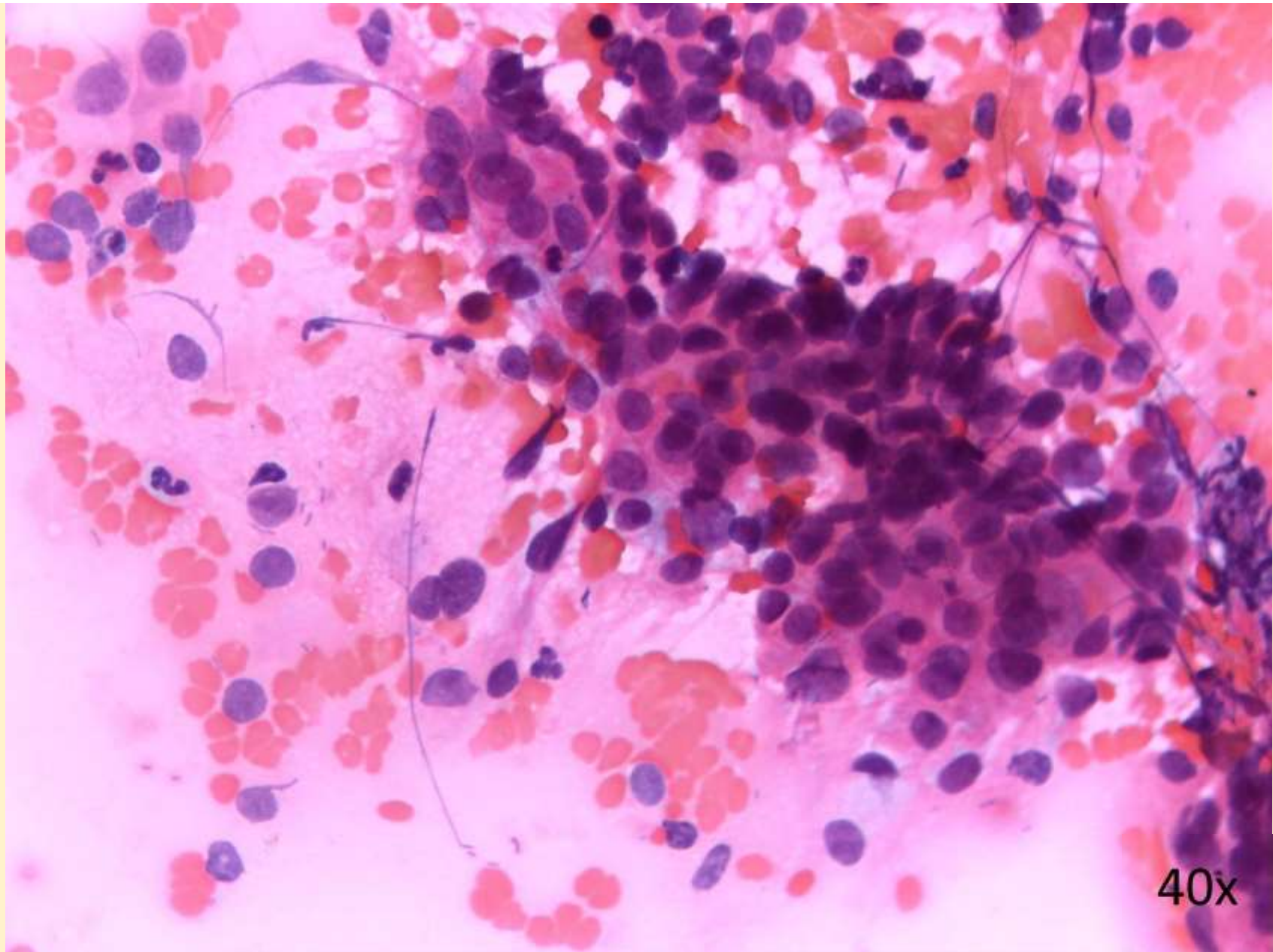

40x









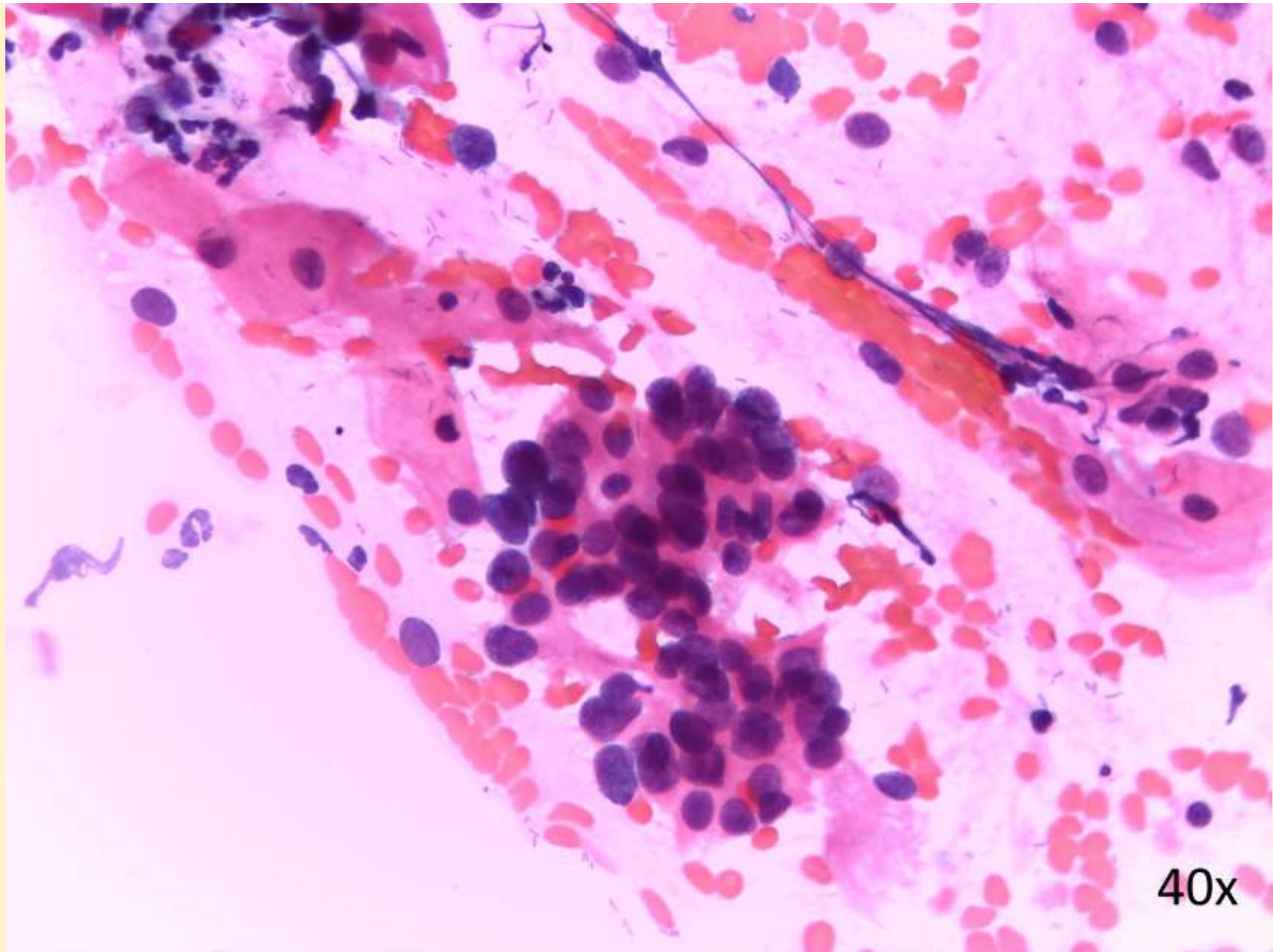

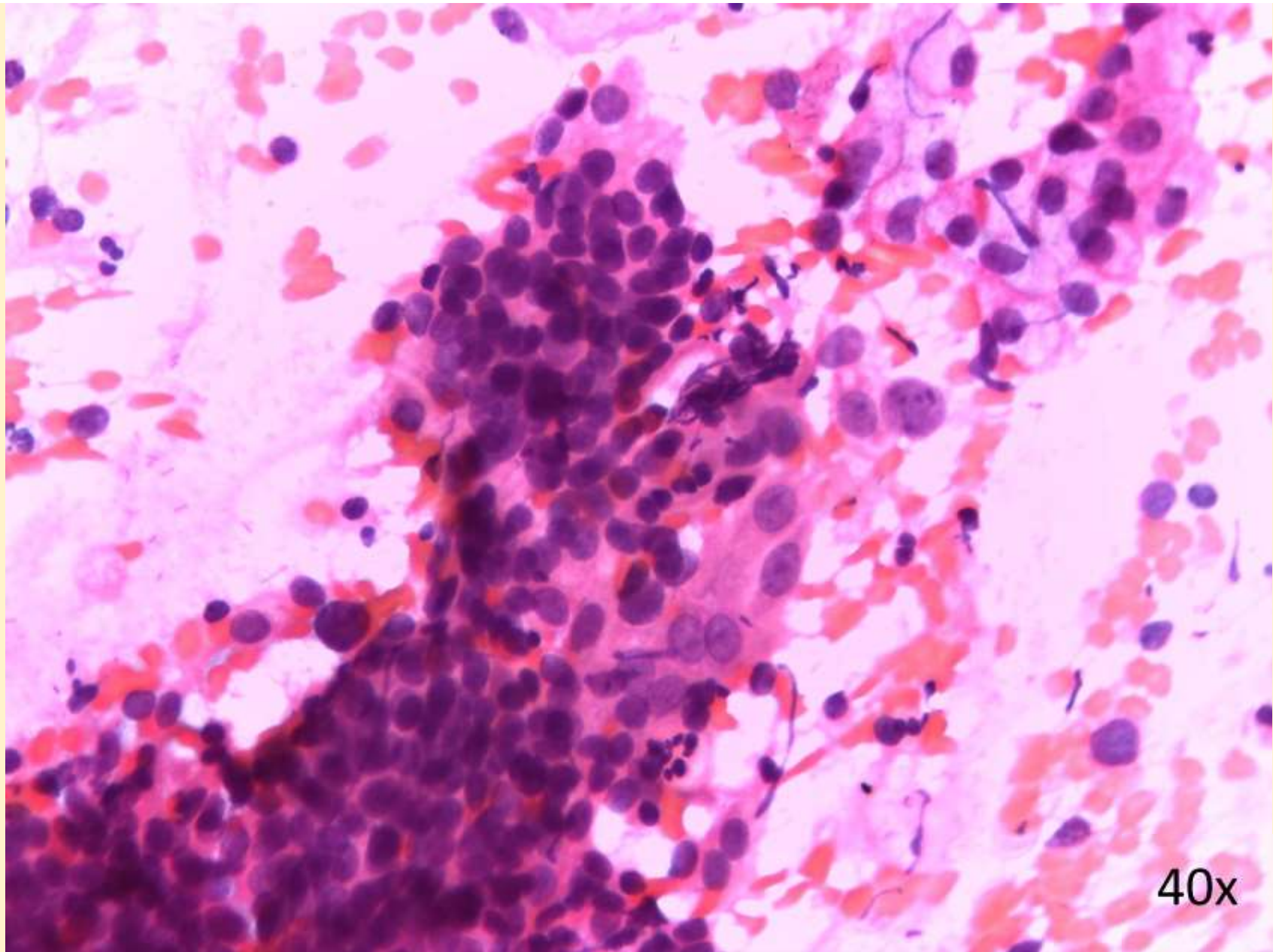

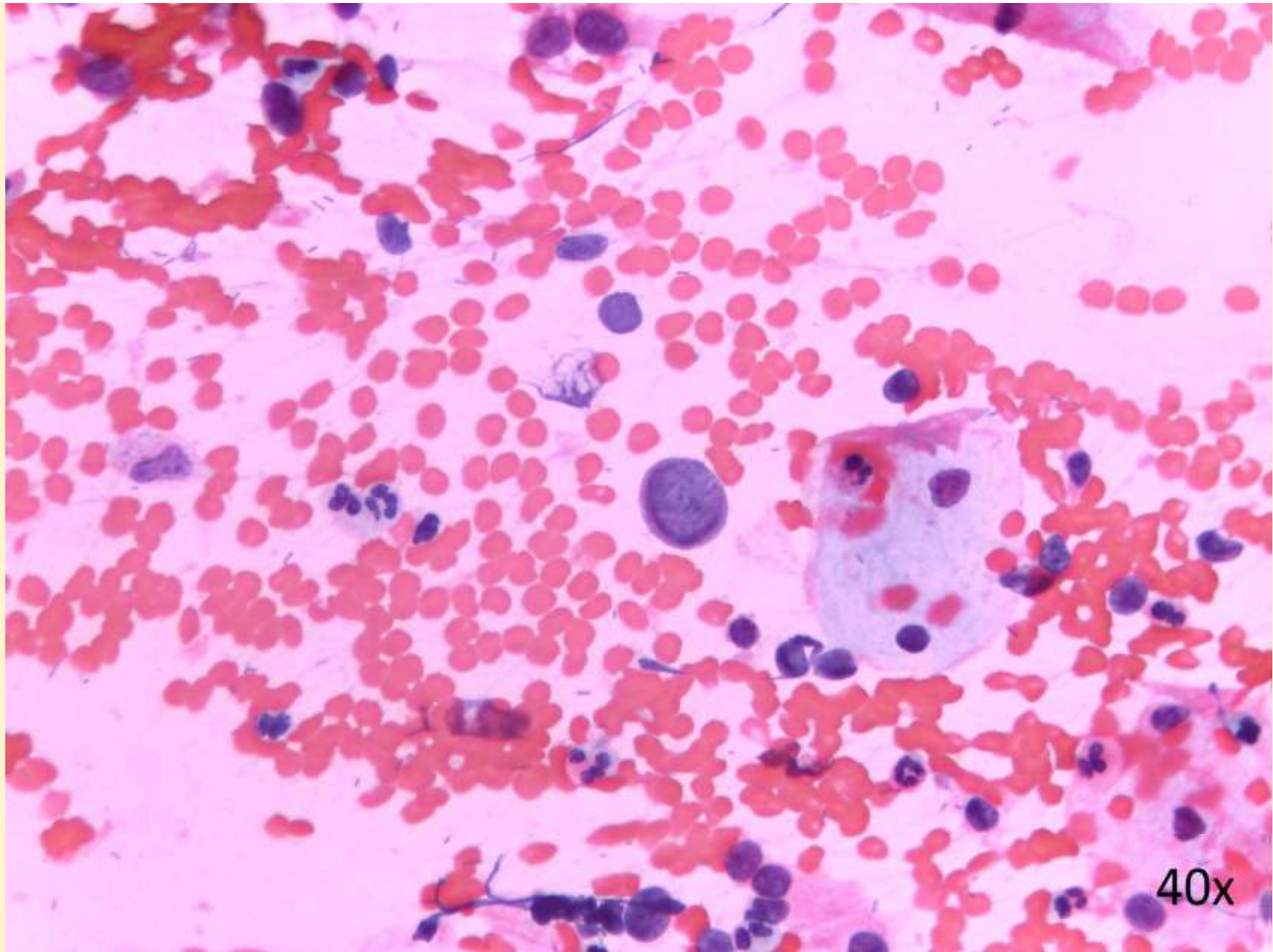

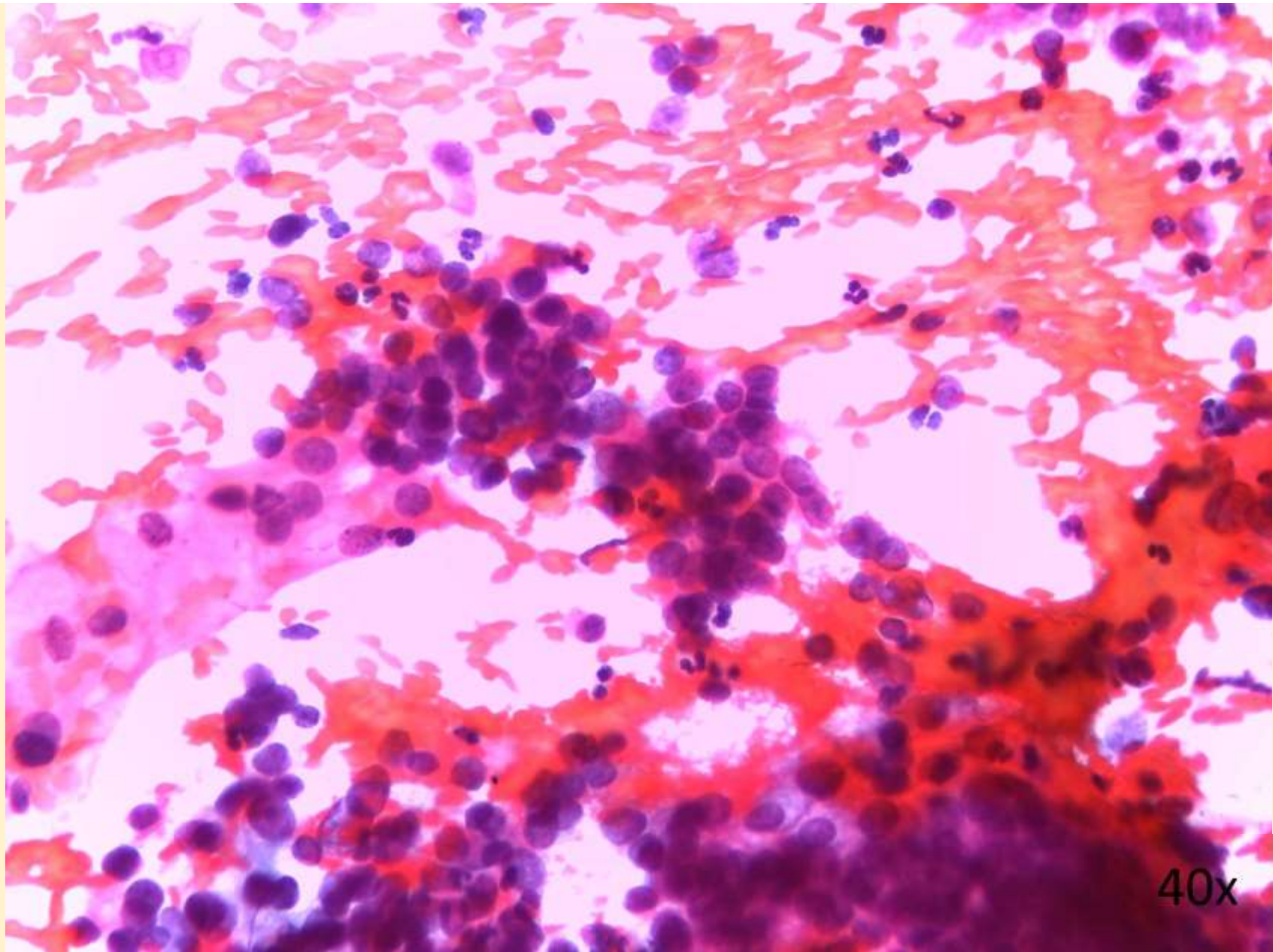

40x

Fall 11

Klinik: Pat. 46 Jahre

Aktuell: /

Vorbefund: /



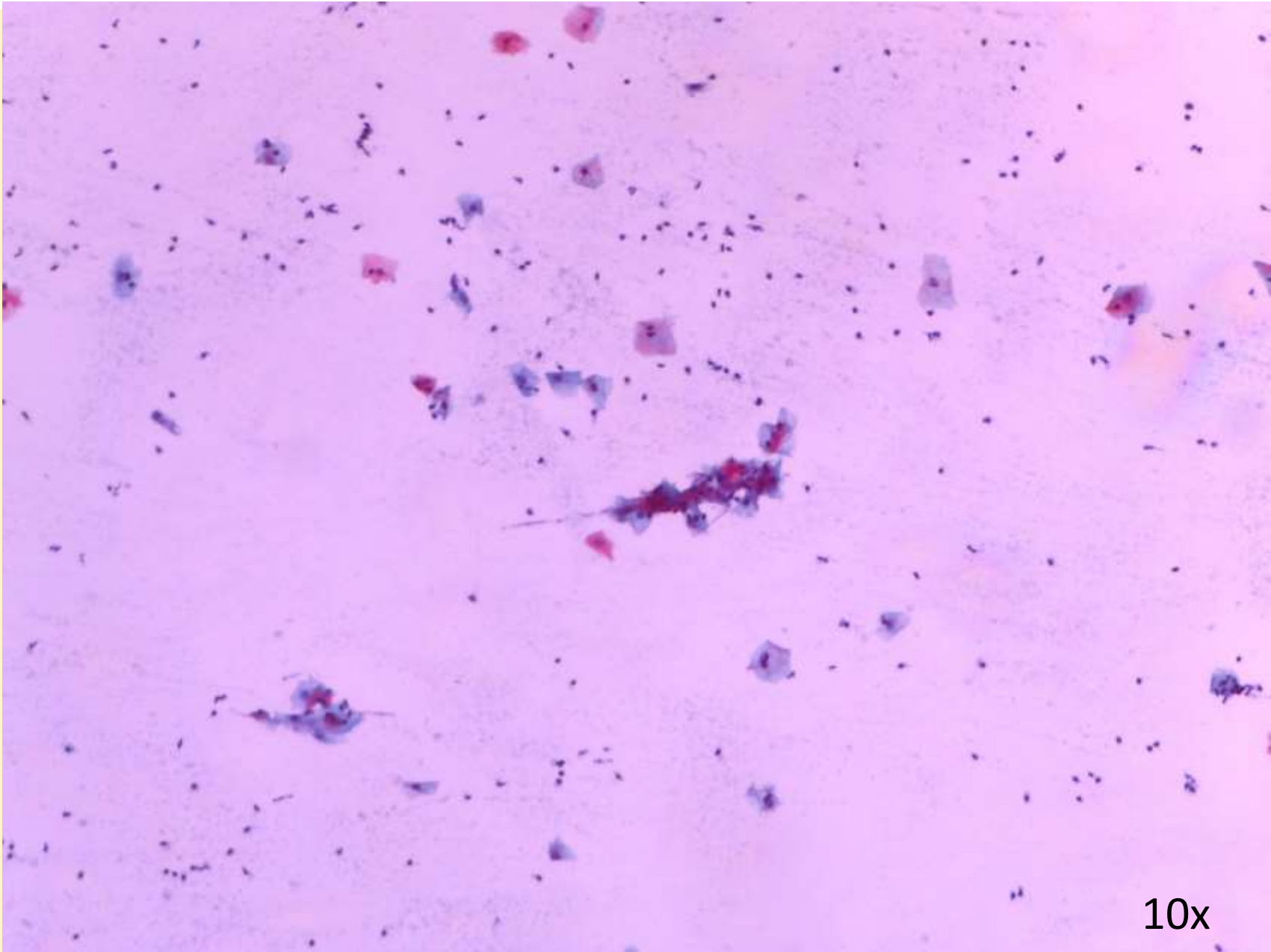

10x

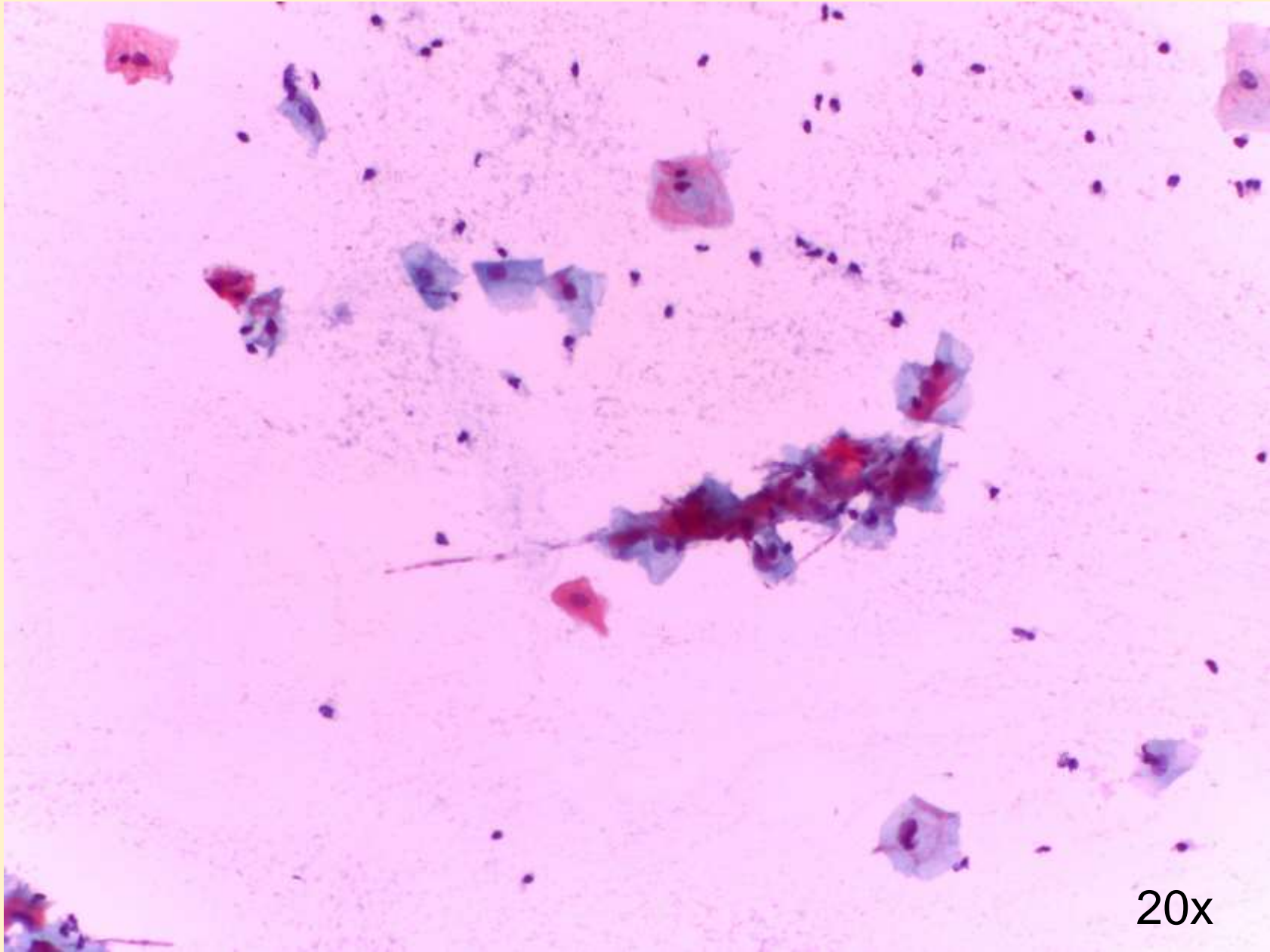

20x



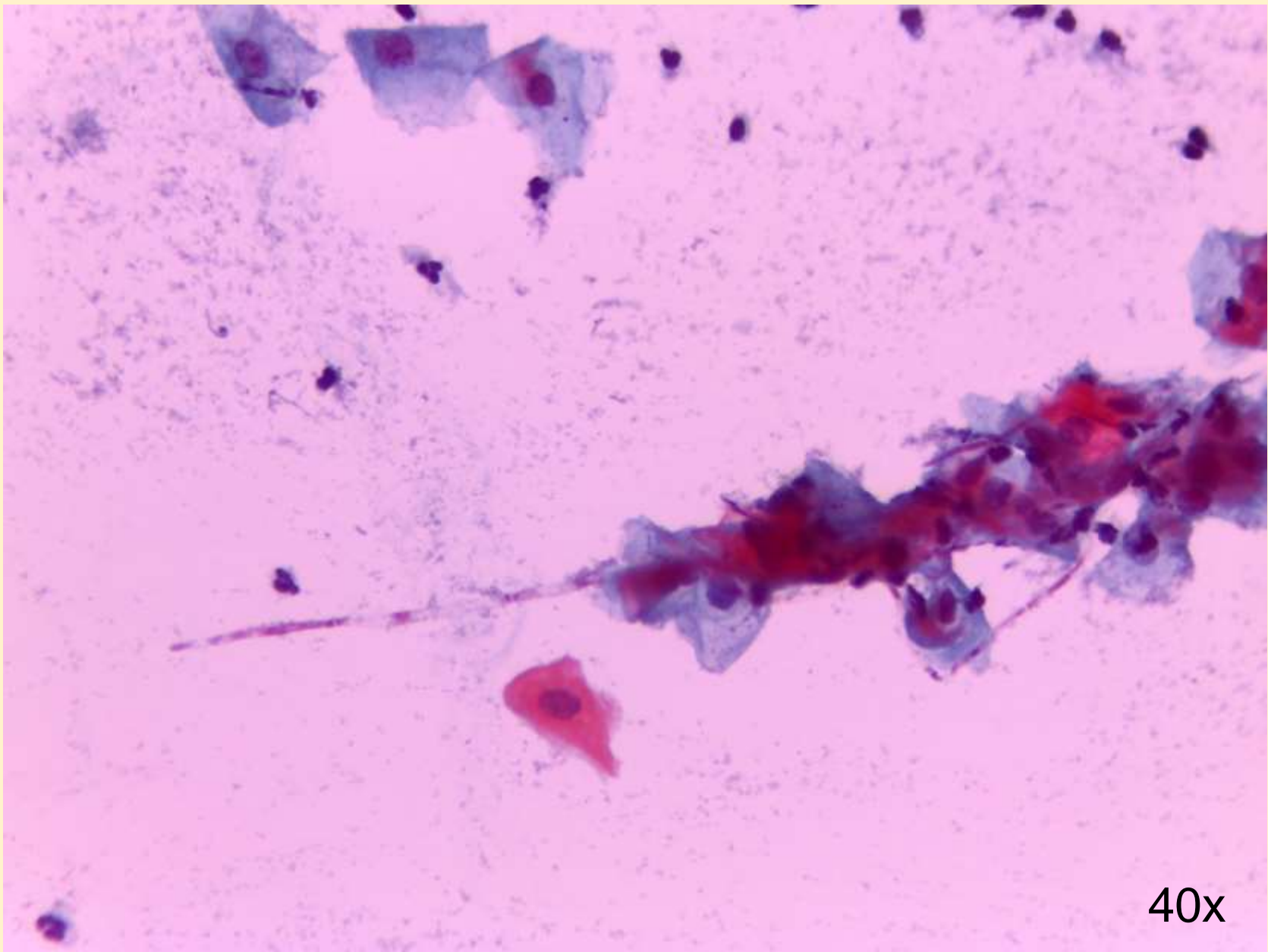

40x



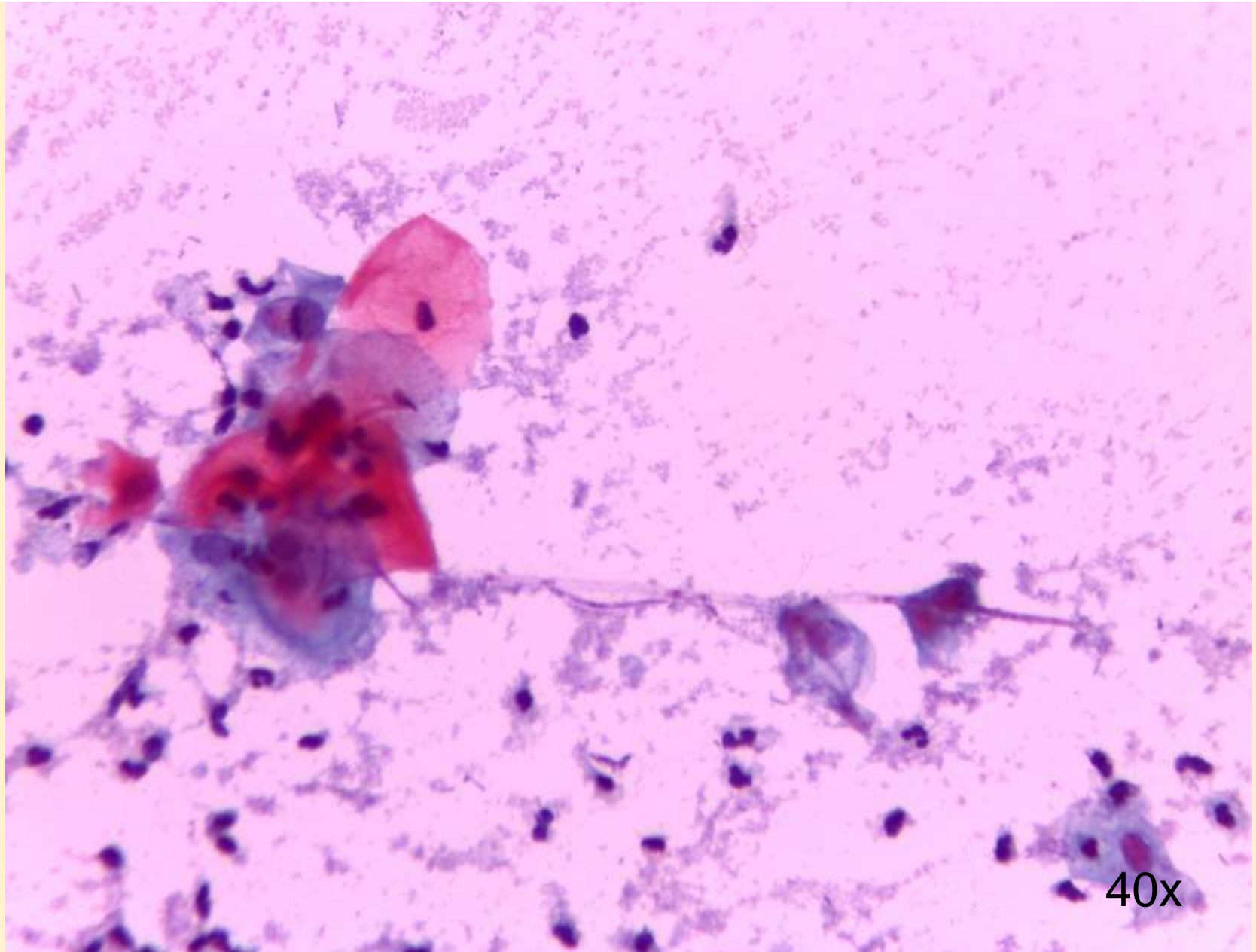

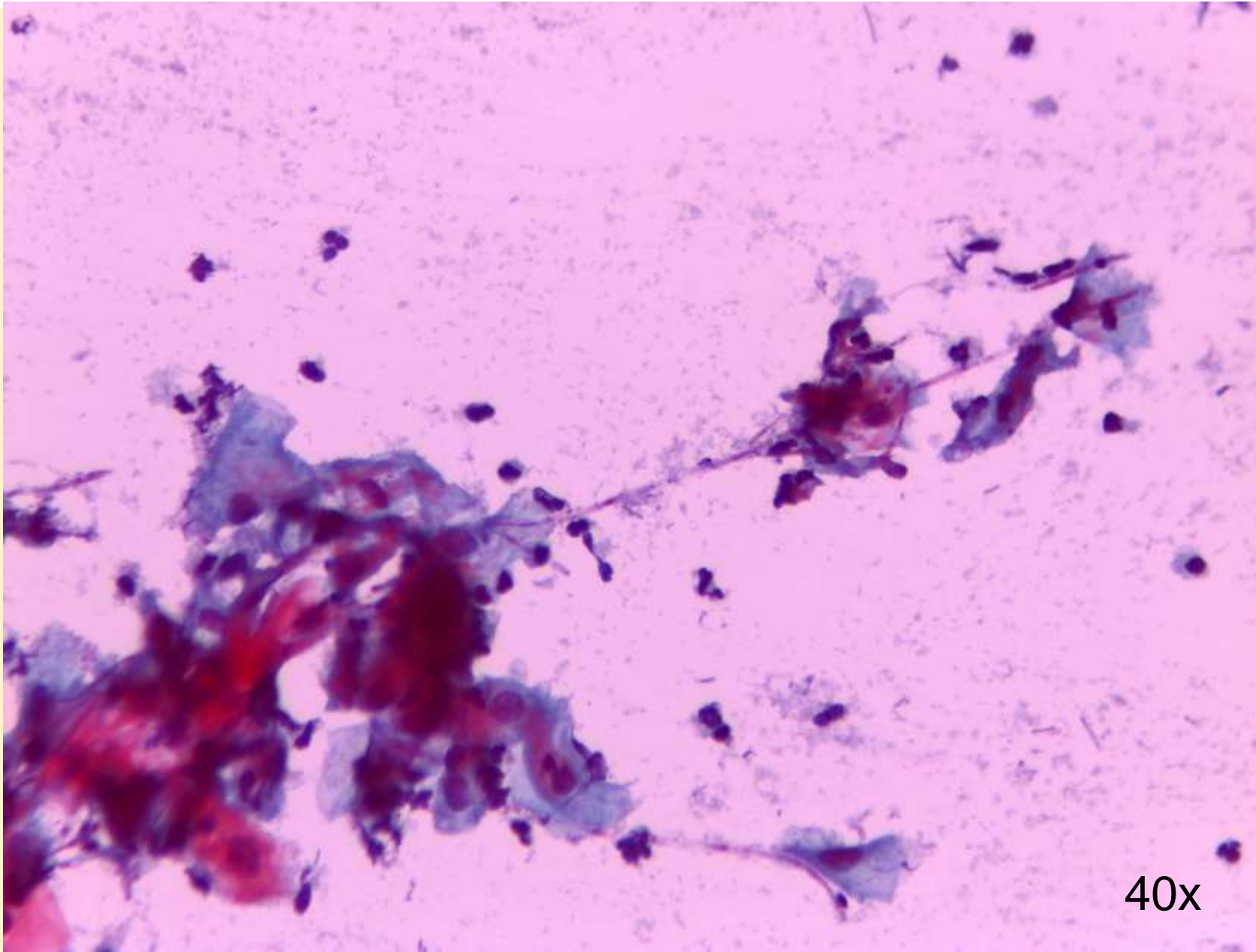

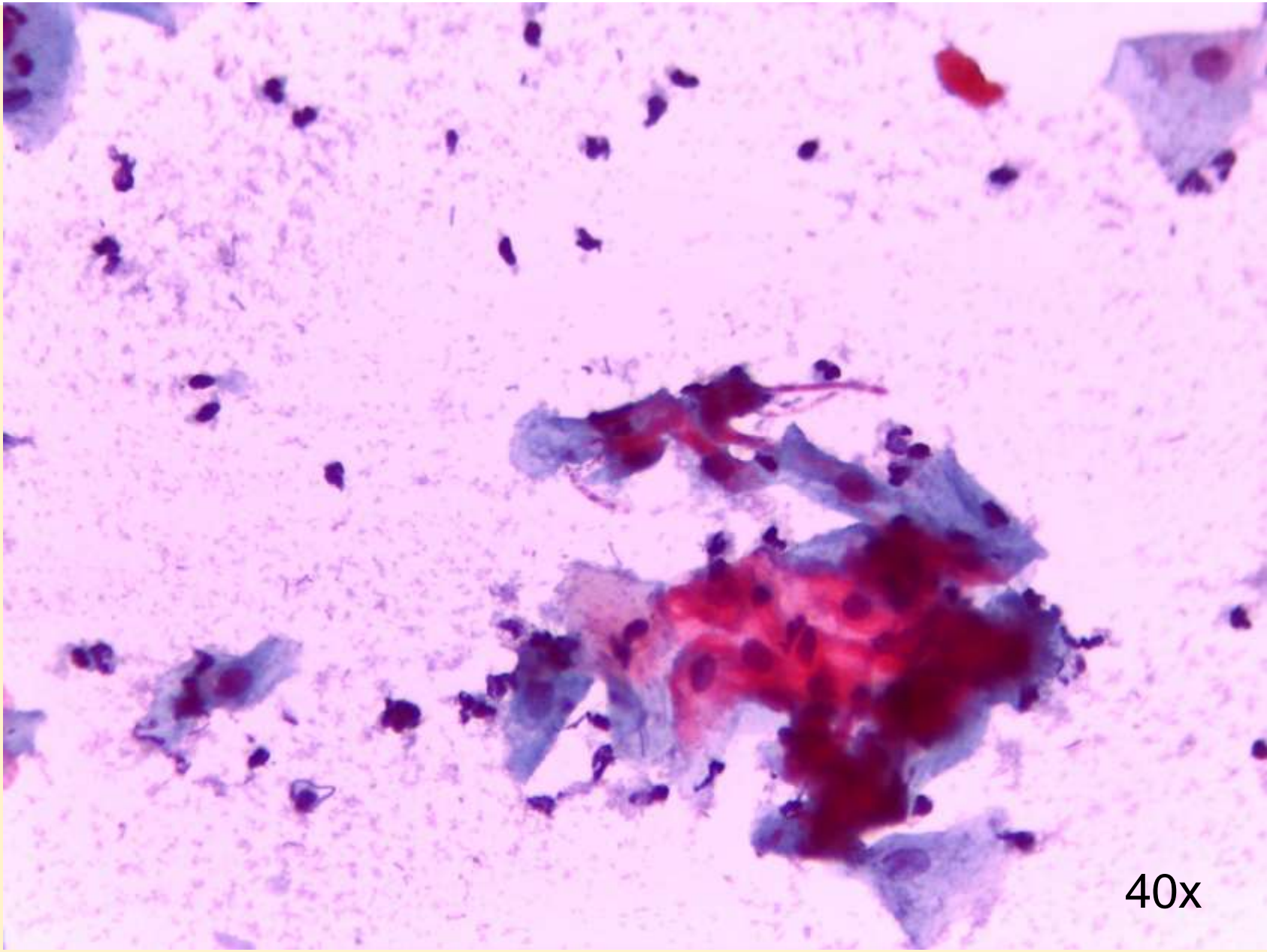

40x



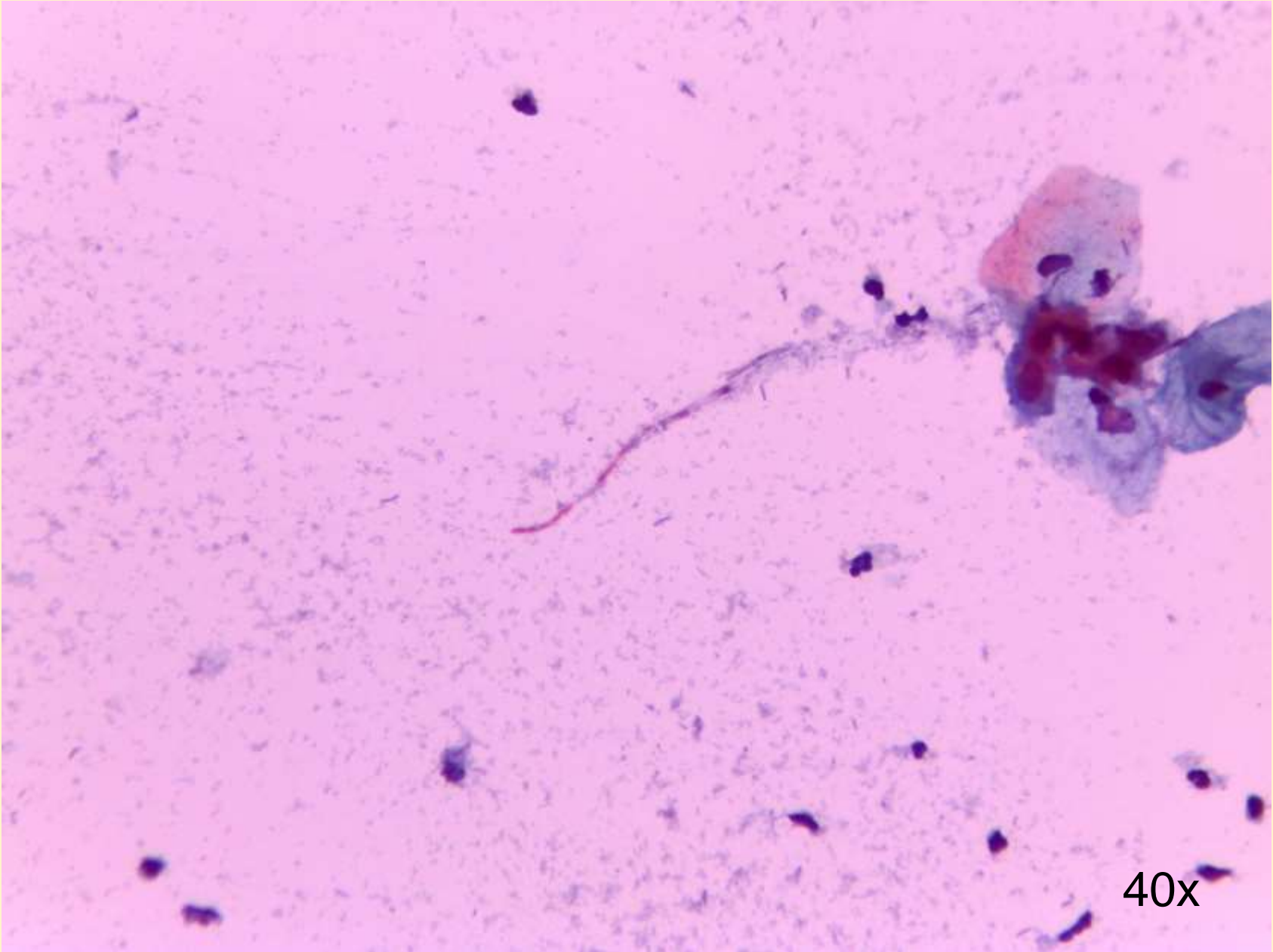

40x



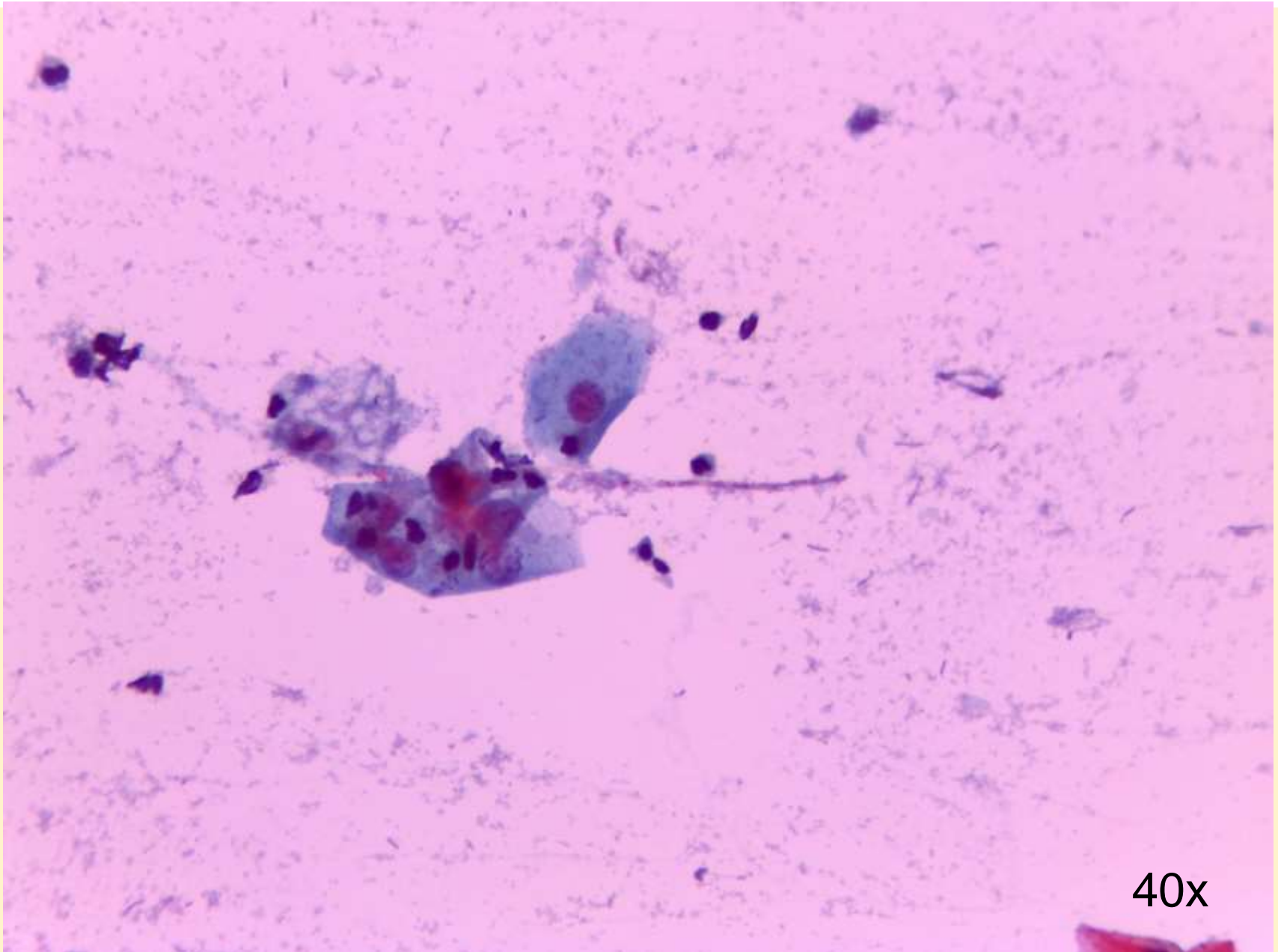

40x



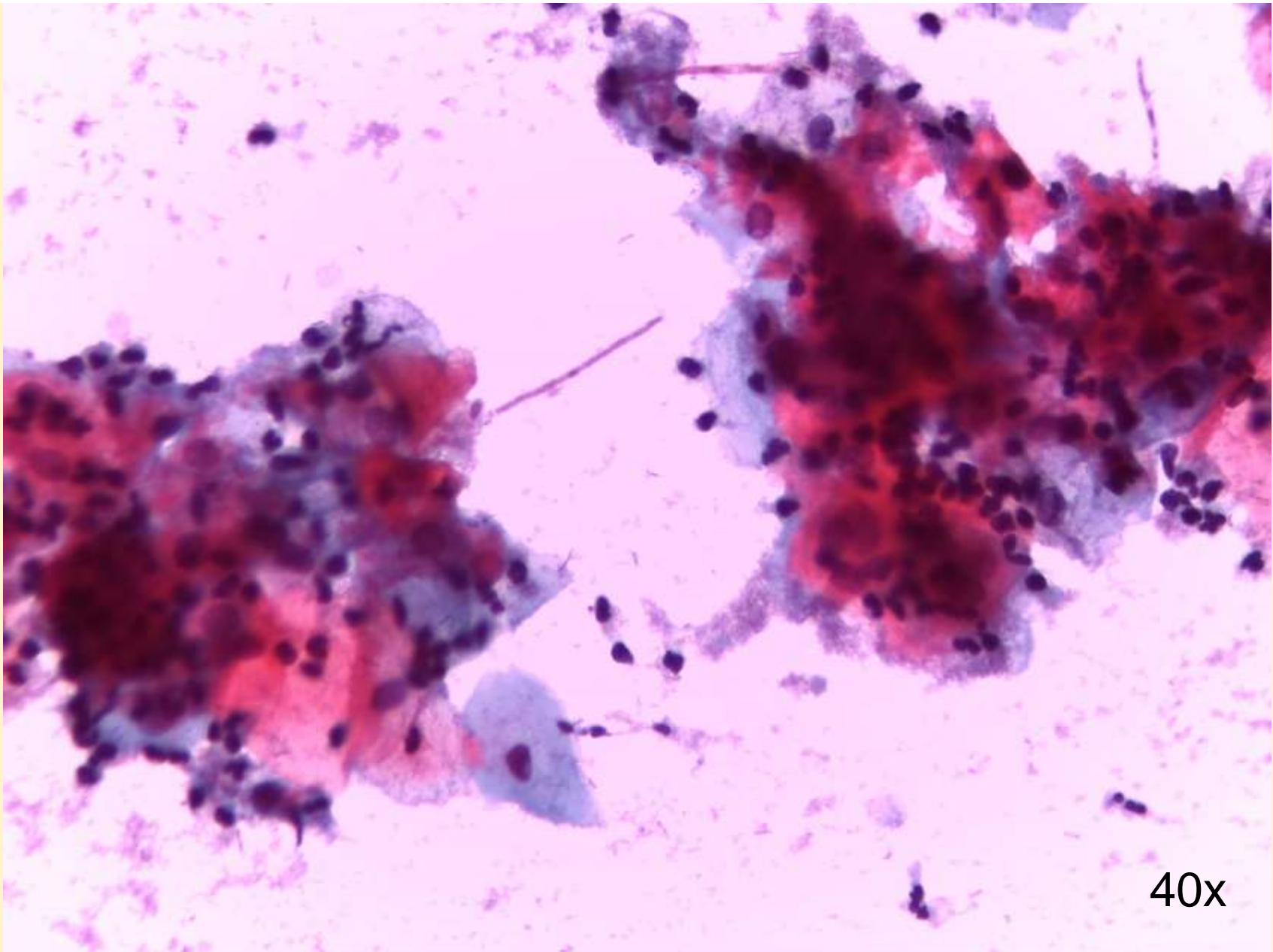

40x



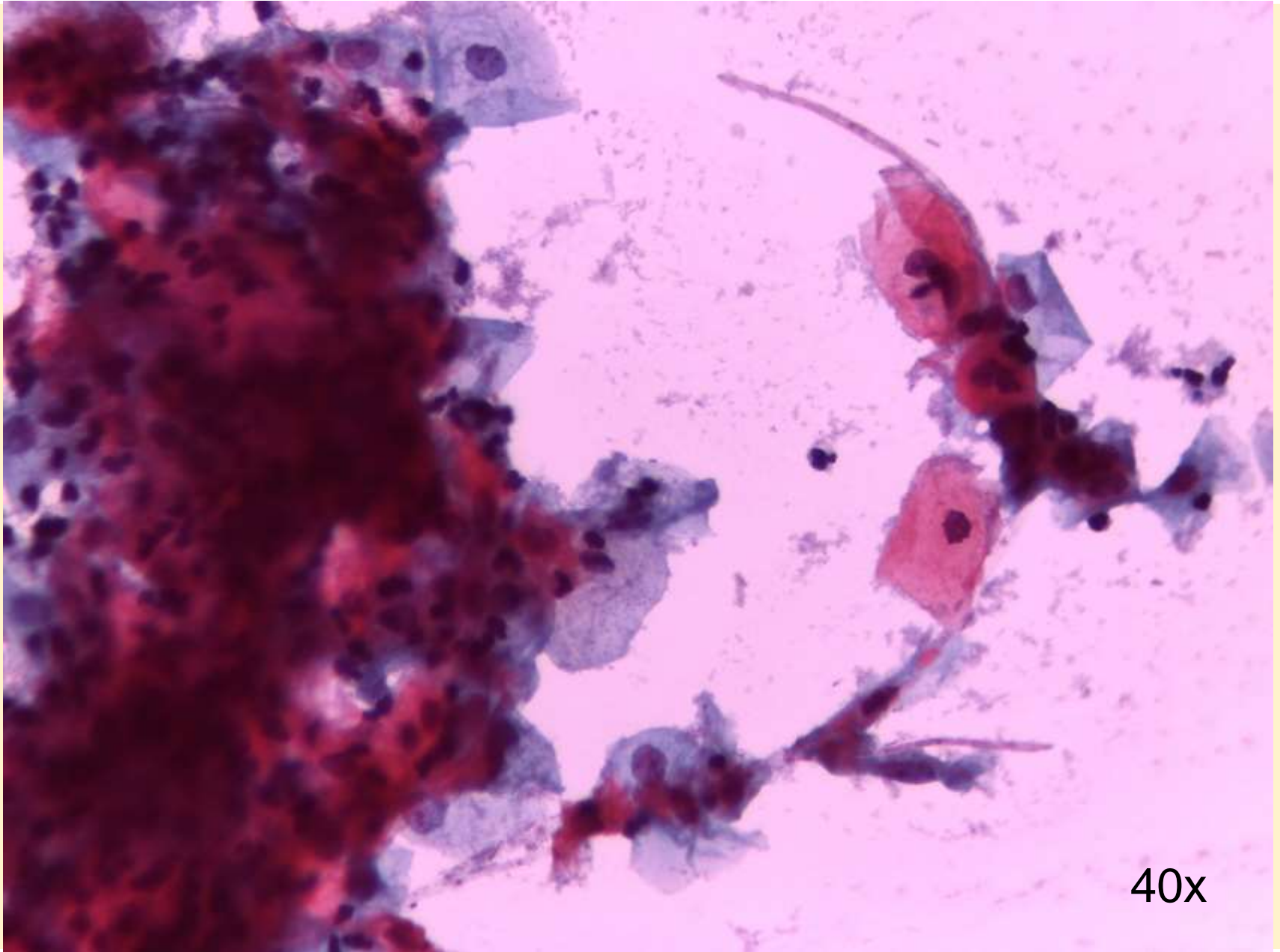

40x



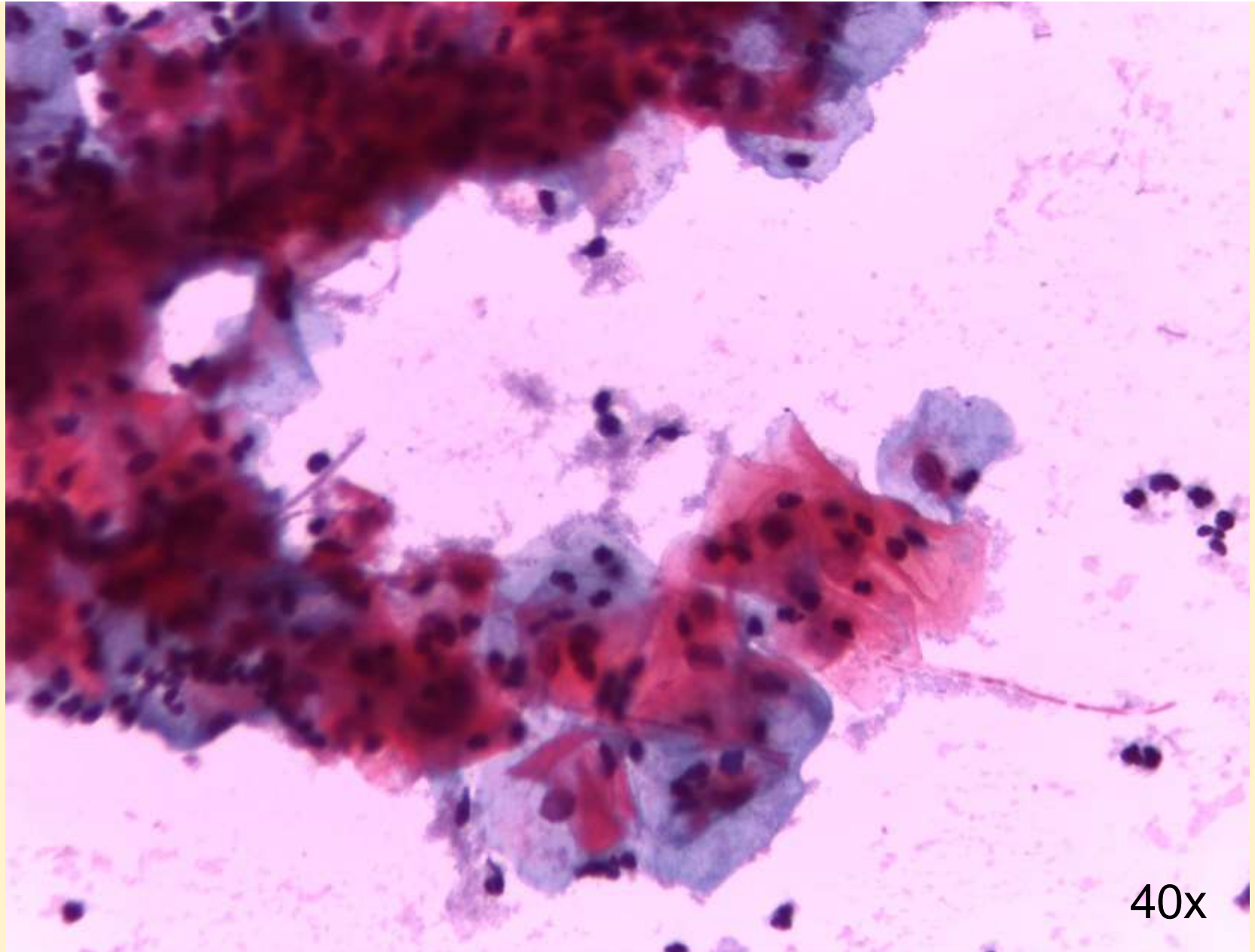

40x



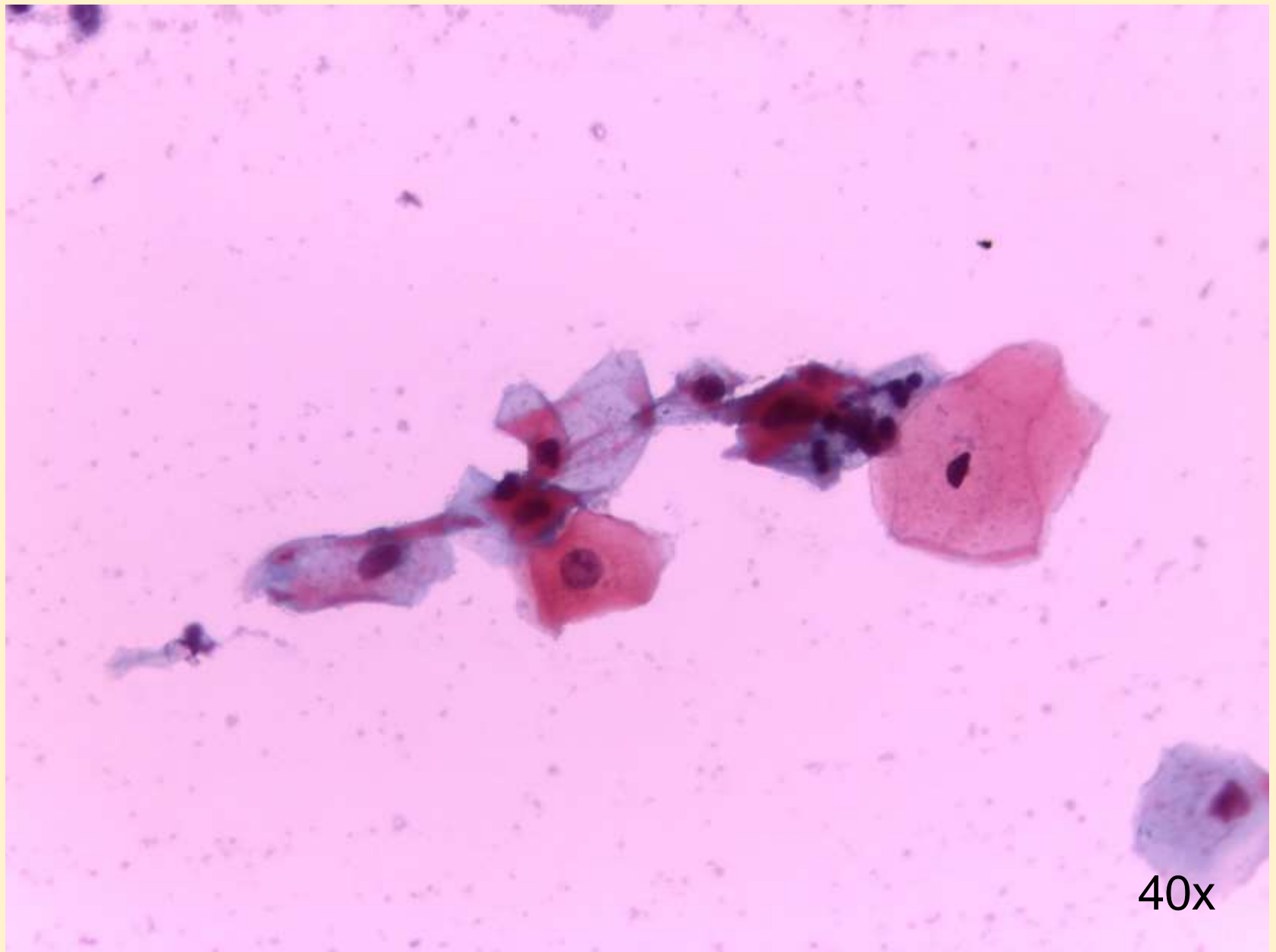

40x

Fall 12

Klinik: Pat. 34 Jahre, 4 Zyklustag

Aktuell: /

Vorbefund: /

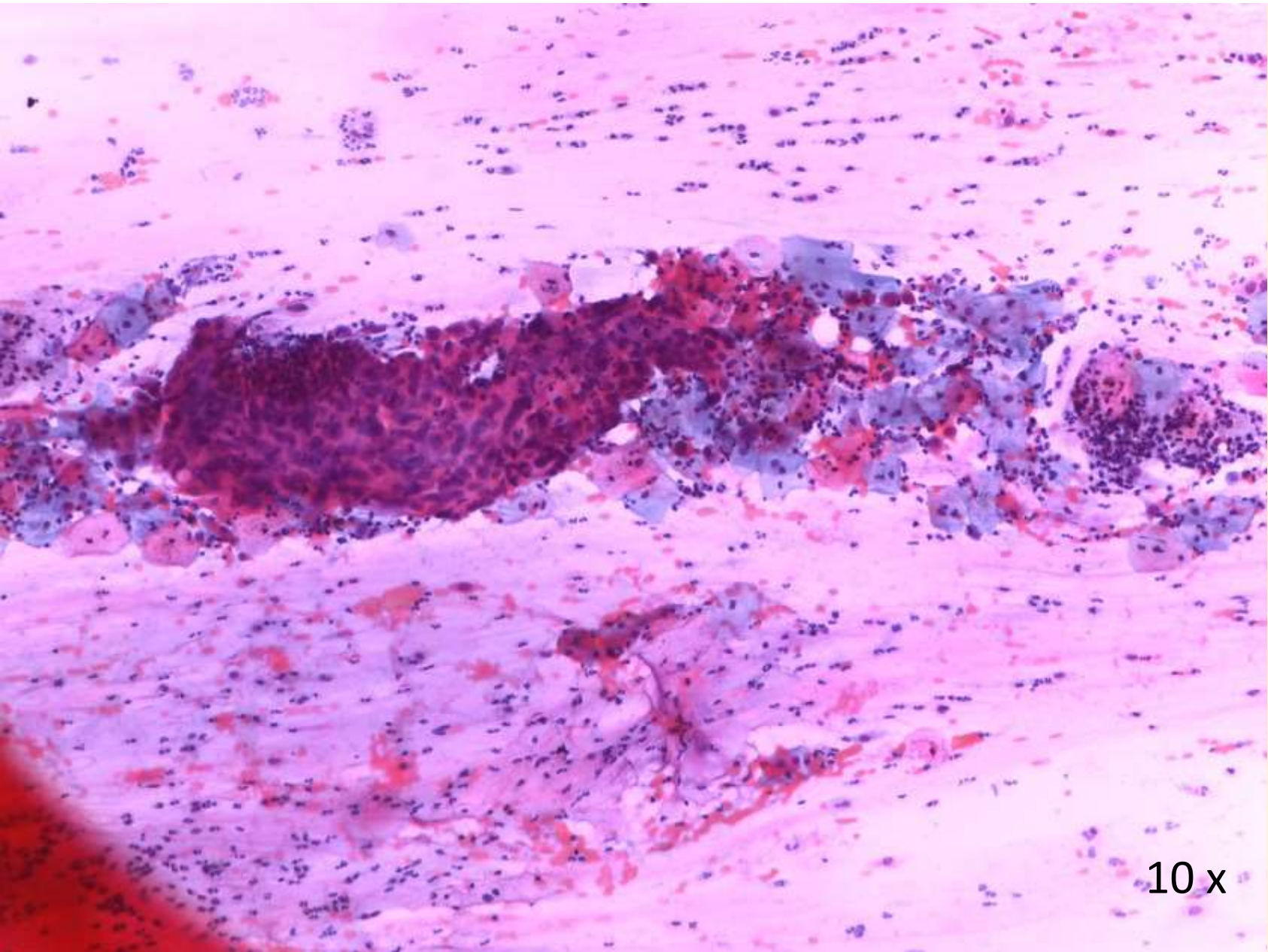

10 x

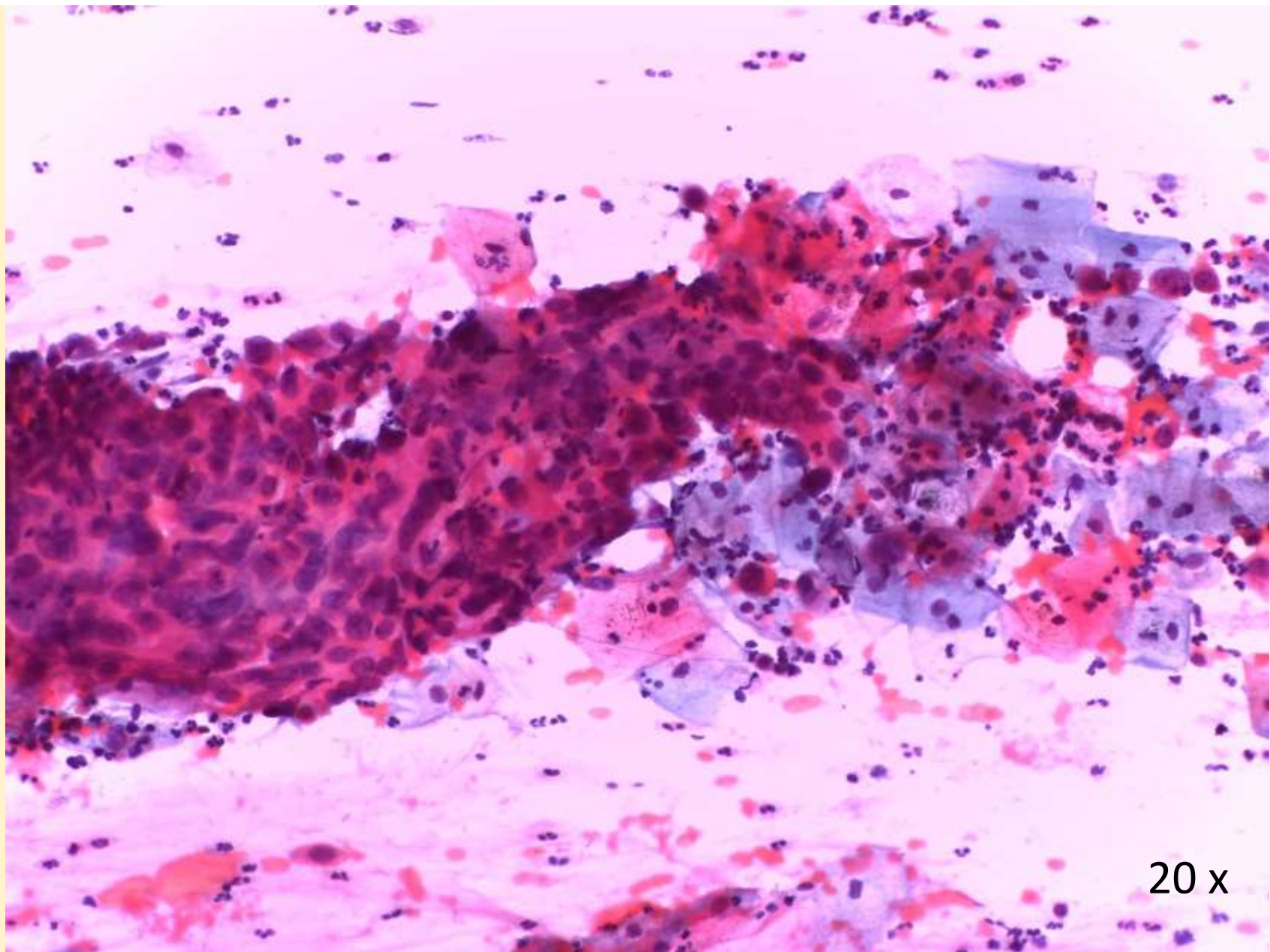

20 x

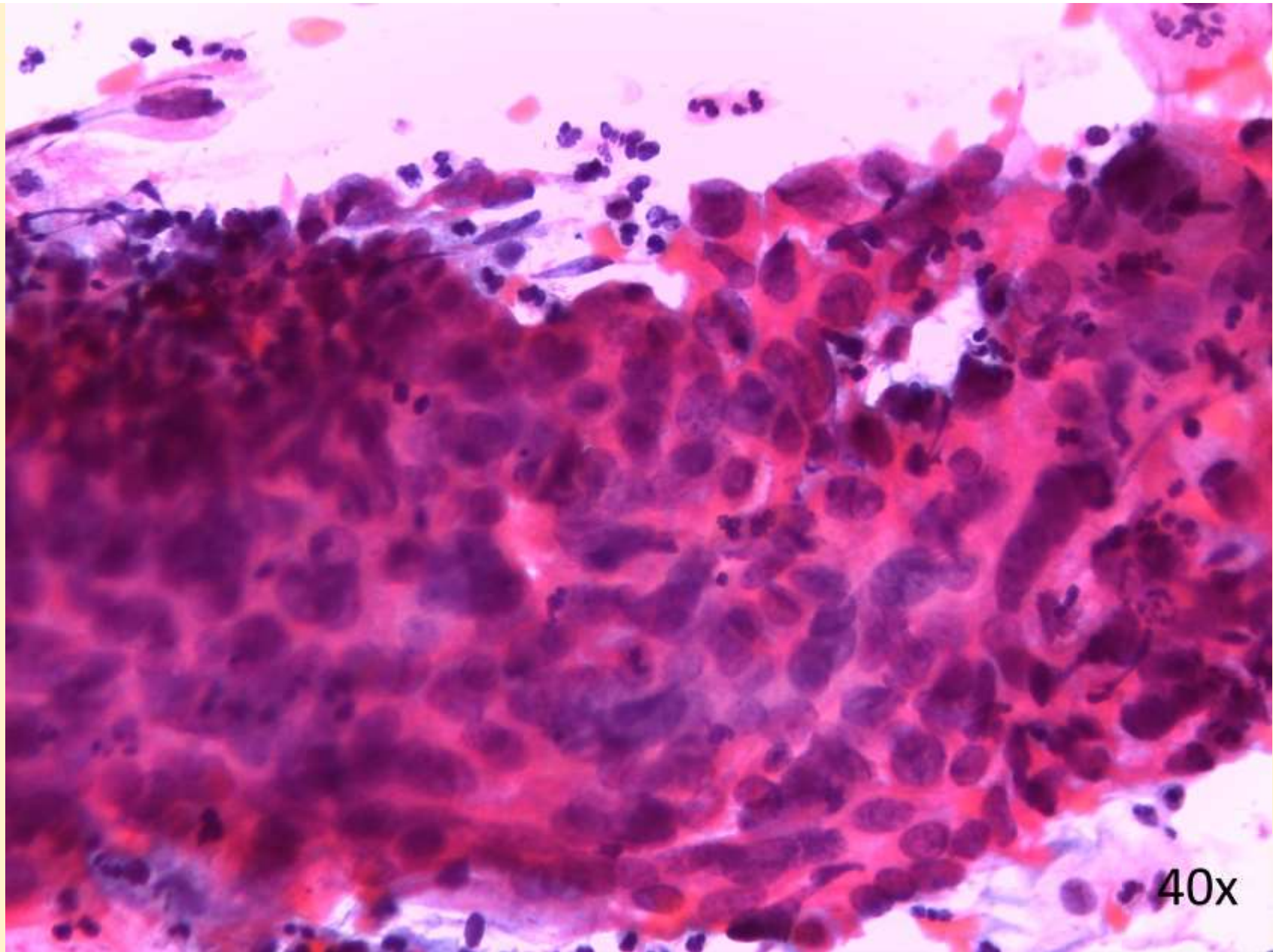

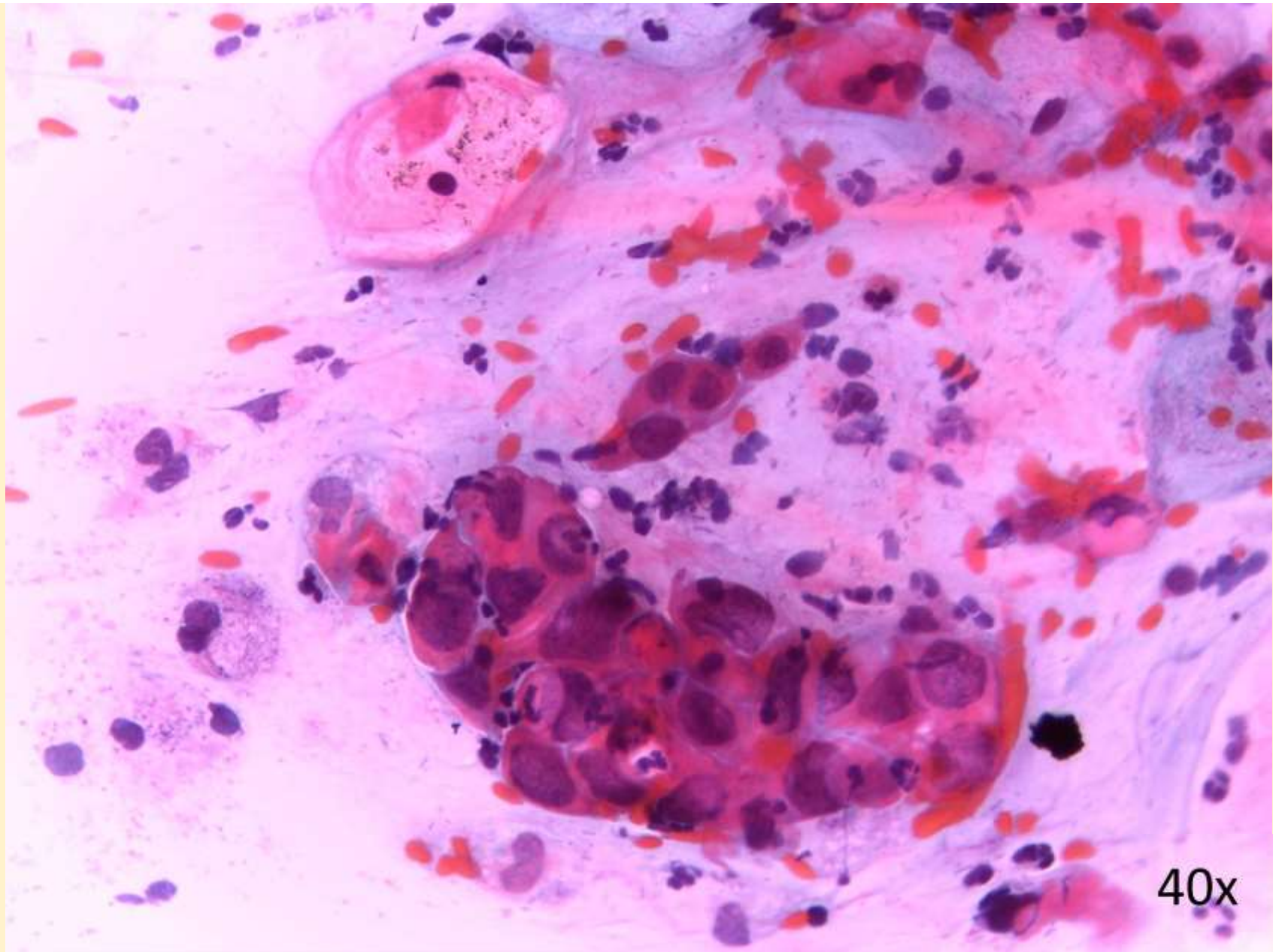

40x



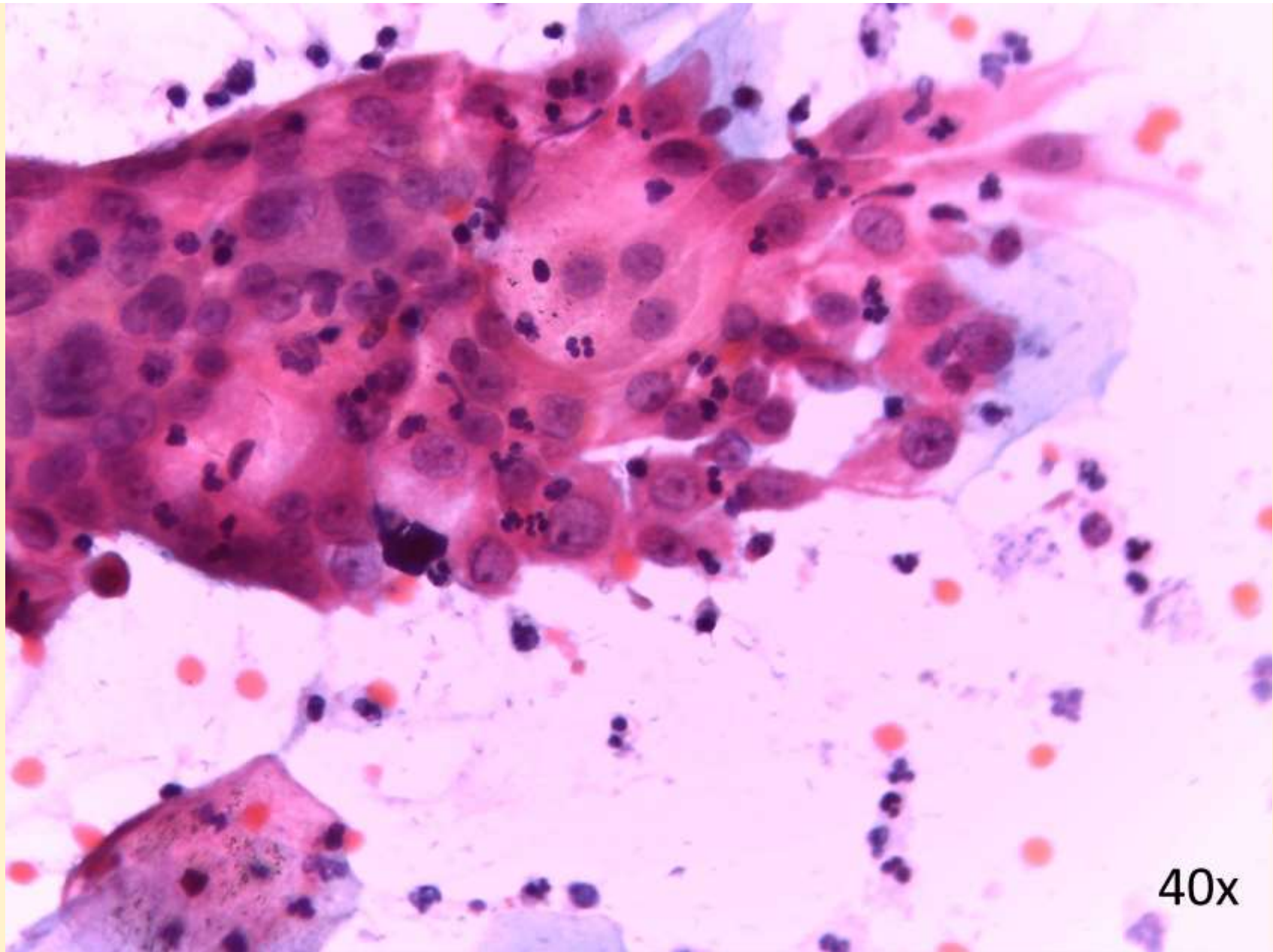

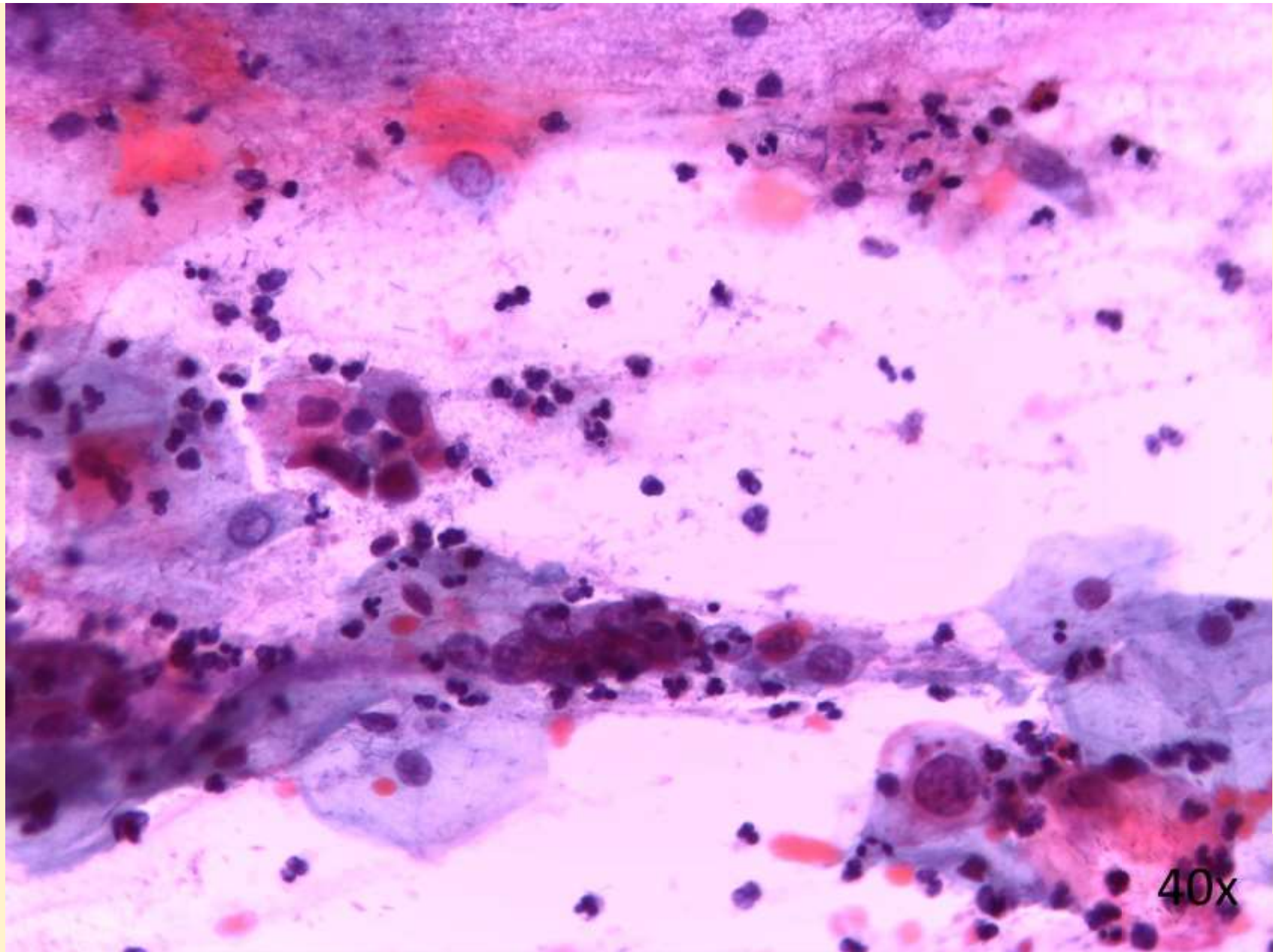

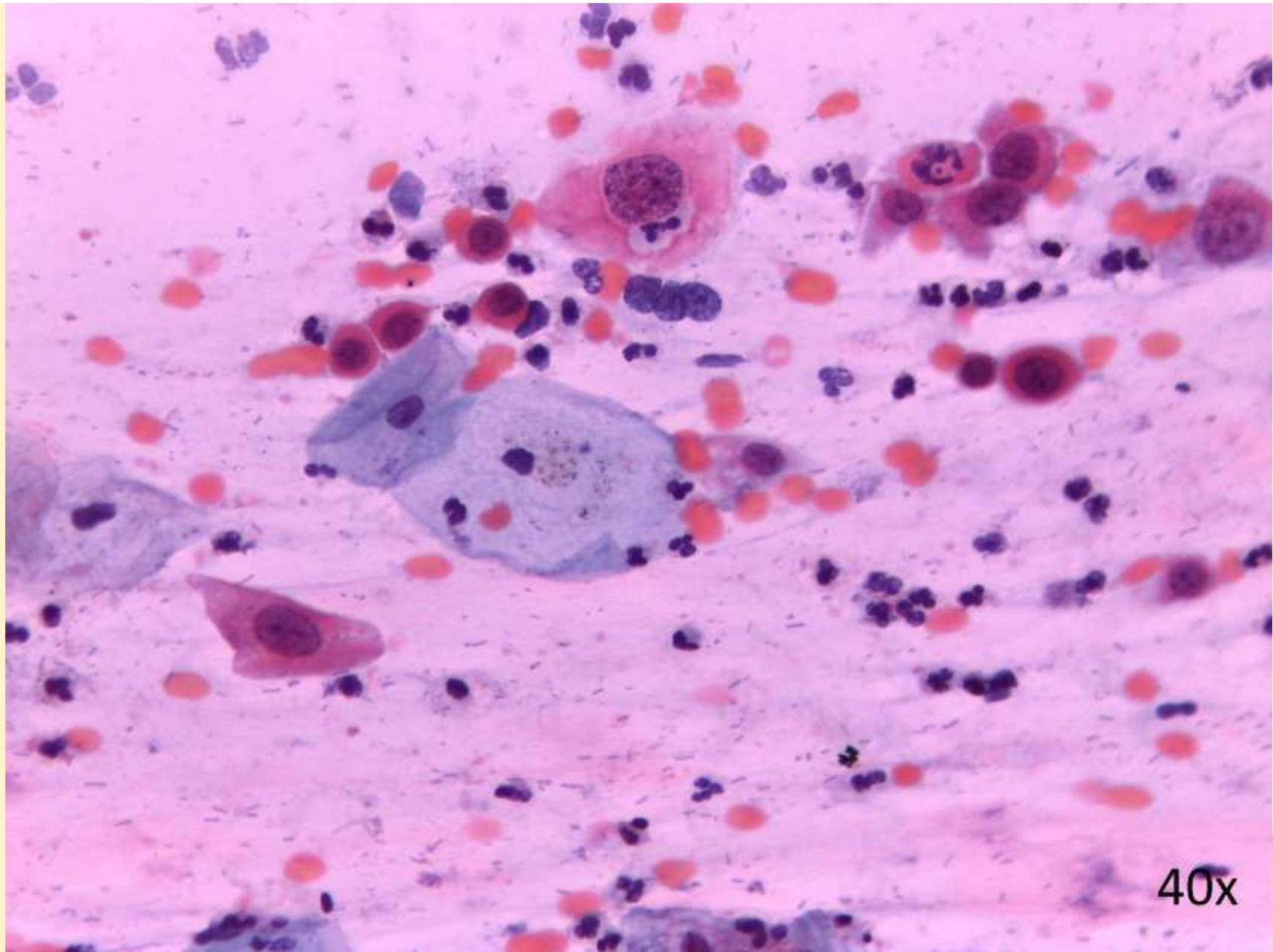

40x



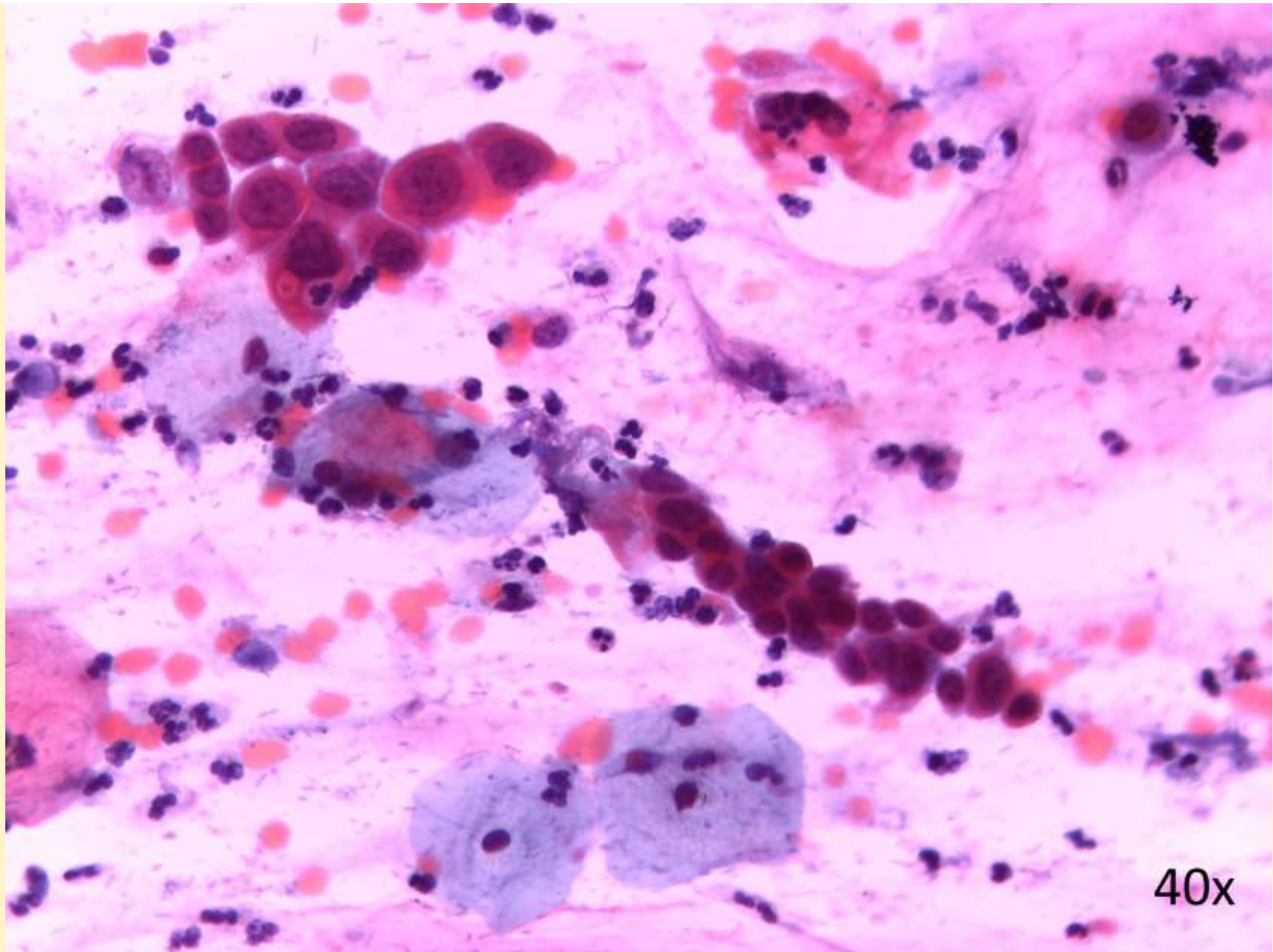

40x

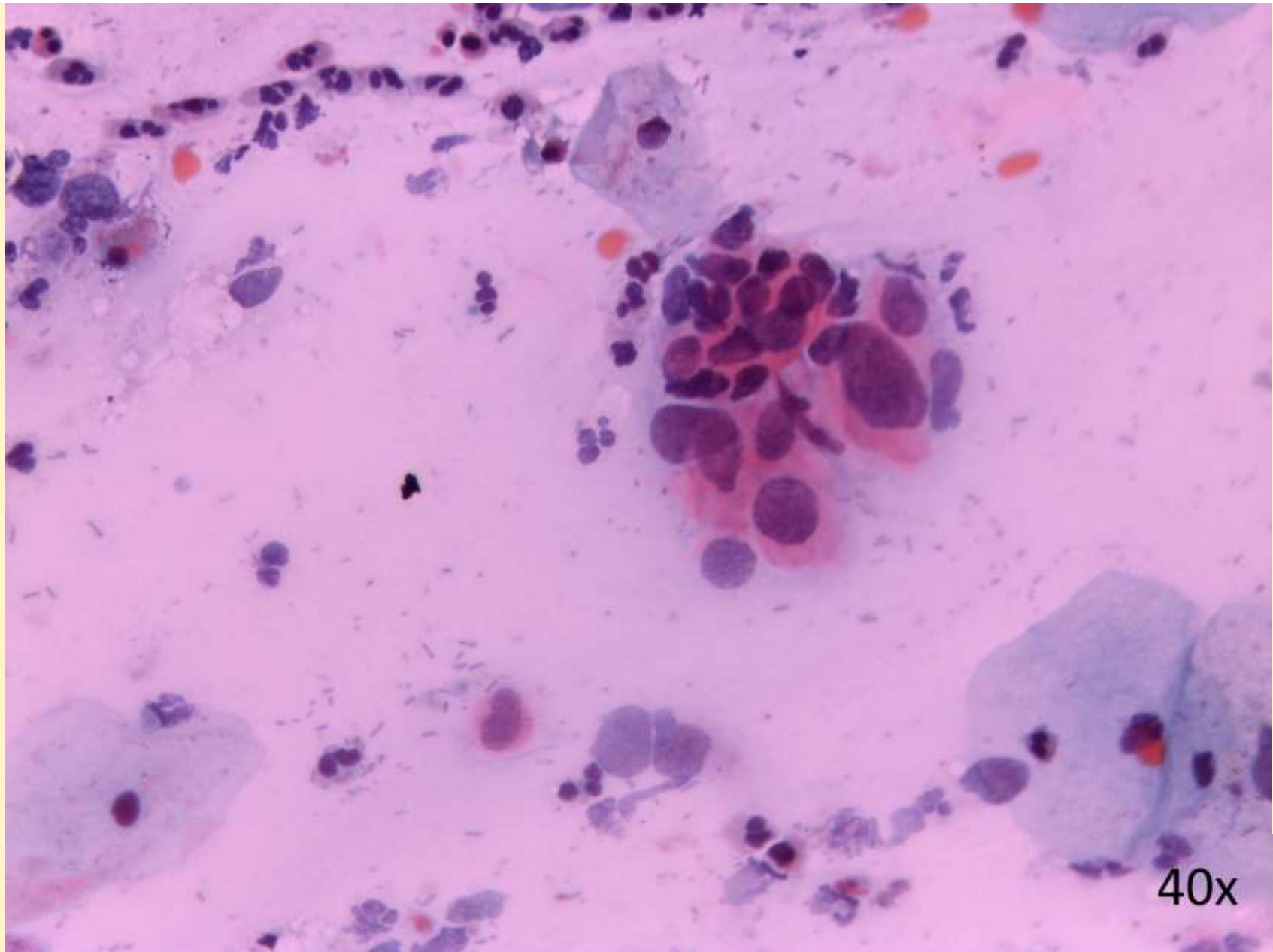

40x

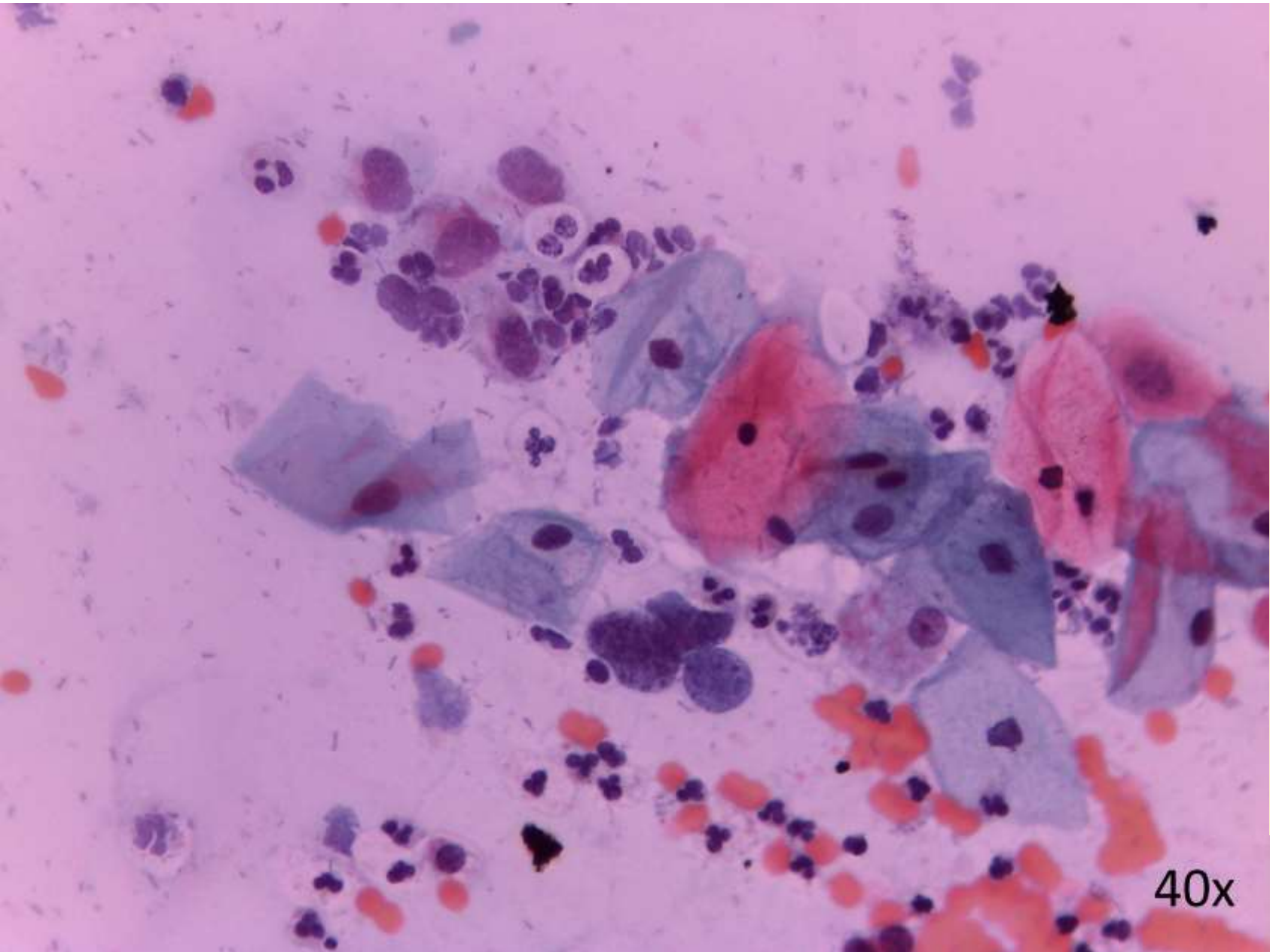

40x





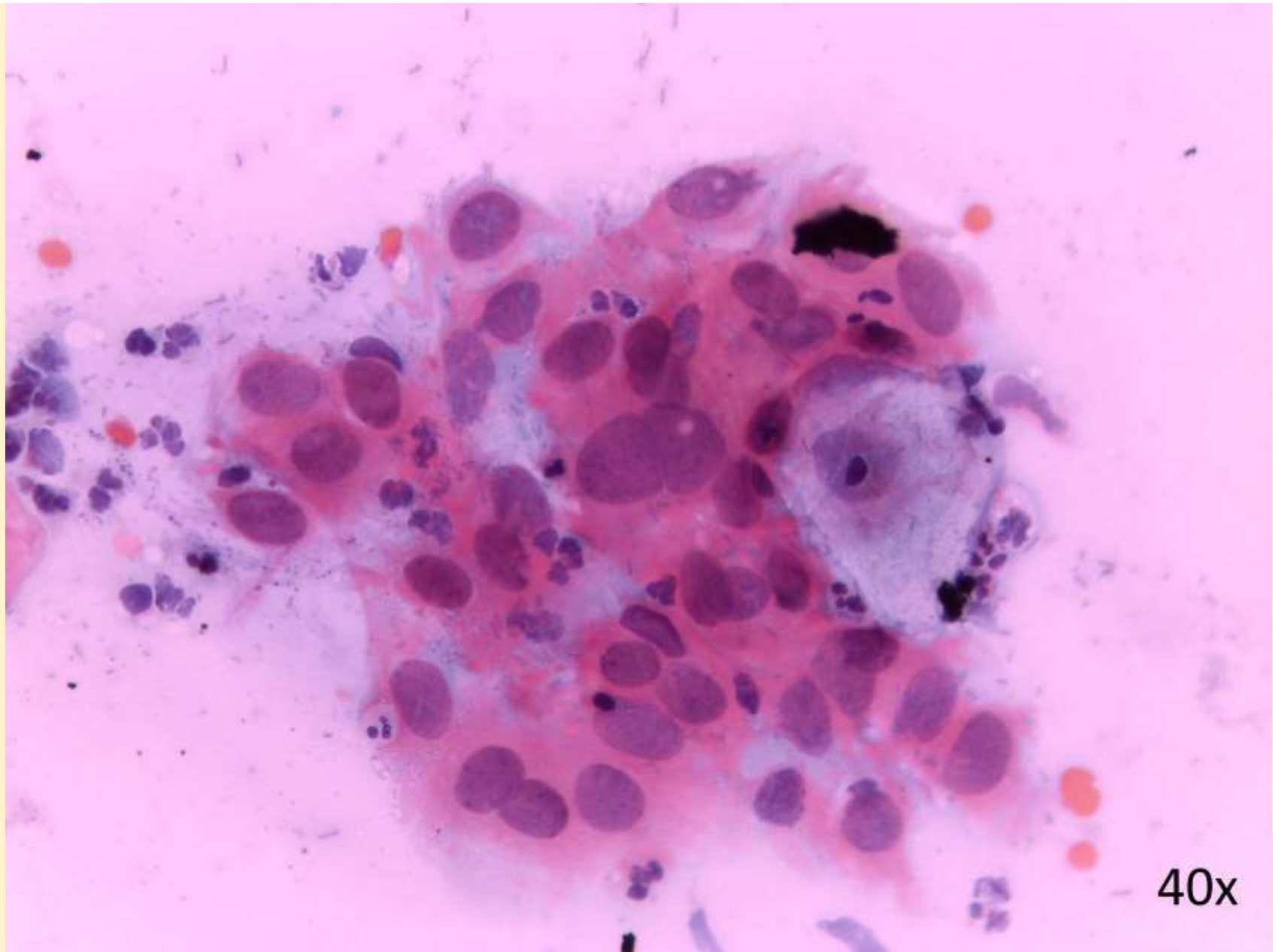

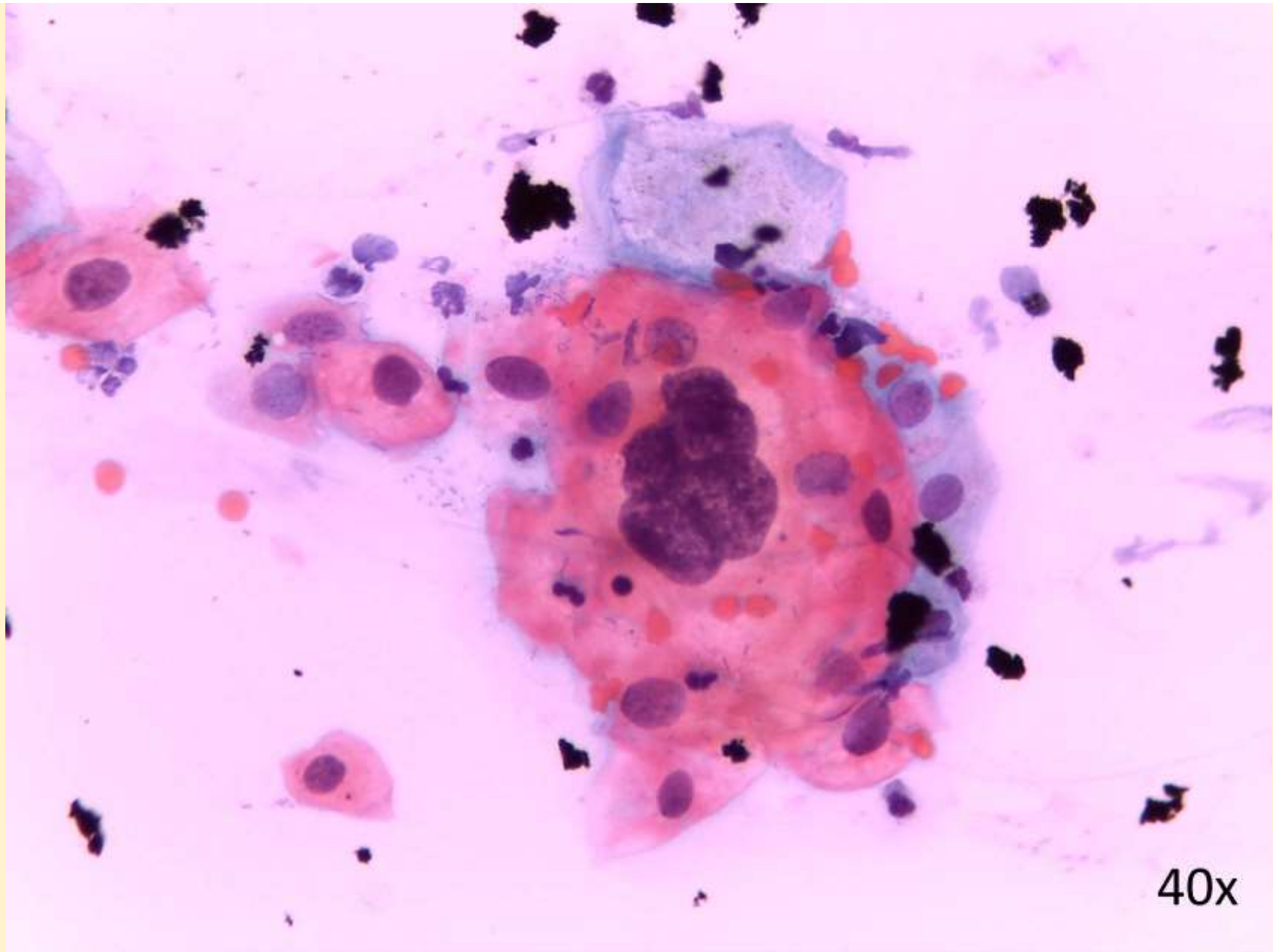

40x



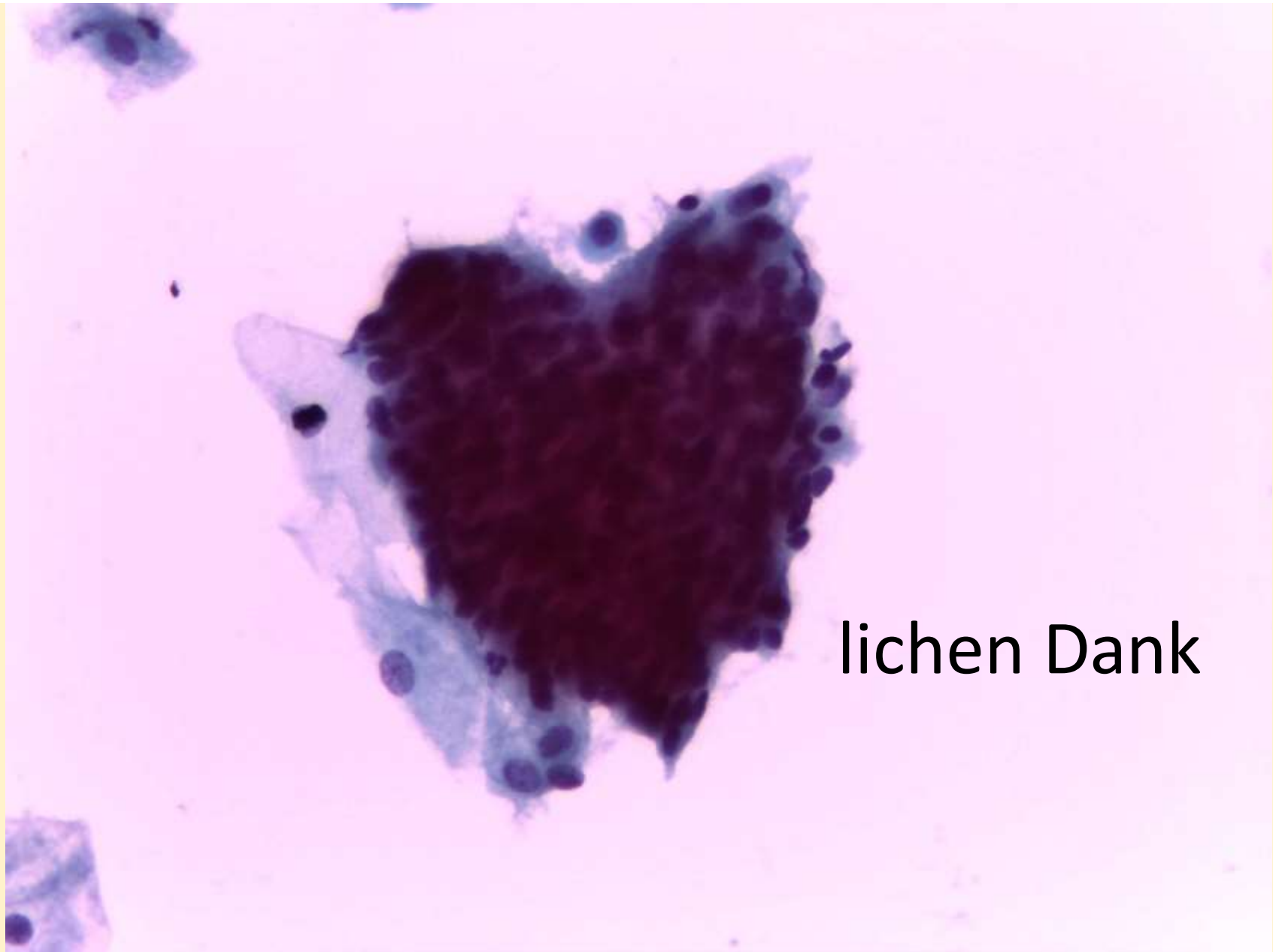

lichen Dank